



Discover Generics

Cost-Effective CT & MRI Contrast Agents



[VIEW CATALOG](#)

AJNR

This information is current as of September 4, 2025.

Positional Relationship between Recurrent Intracerebral Hemorrhage/Lacunar Infarction and Previously Detected Microbleeds

Y. Sueda, H. Naka, T. Ohtsuki, T. Kono, S. Aoki, T. Ohshita, E. Nomura, S. Wakabayashi, T. Kohriyama and M. Matsumoto

AJNR Am J Neuroradiol 2010, 31 (8) 1498-1503

doi: <https://doi.org/10.3174/ajnr.A2100>

<http://www.ajnr.org/content/31/8/1498>

ORIGINAL
RESEARCH

Y. Sueda
H. Naka
T. Ohtsuki
T. Kono
S. Aoki
T. Ohshita
E. Nomura
S. Wakabayashi
T. Kohriyama
M. Matsumoto



Positional Relationship between Recurrent Intracerebral Hemorrhage/Lacunar Infarction and Previously Detected Microbleeds

BACKGROUND AND PURPOSE: Although MBs, ICH, and LI are secondary to cerebral microangiopathy, it remains unclear whether the location of subsequent ICH/LI corresponds to the previous location of MBs. We performed this study to clarify the positional relationship between recurrent ICH/LI and previously detected MBs.

MATERIALS AND METHODS: We evaluated patients with recurrent ICH/LI who had MBs, as shown on prior T2*-weighted MR imaging. We assessed retrospectively whether the location of recurrent ICH/LI corresponded to that of the prior MB. Patients with ICH were divided into the deep ICH group and the lobar ICH group, and the positional relationship between hematoma and previously detected MBs was evaluated.

RESULTS: A total of 55 patients, including 34 with recurrent ICH and 21 with recurrent LI were evaluated. Although the location of the LI corresponded to prior MBs in only 1 patient (4.8%), the location of ICH corresponded to prior locations of MBs in 21 patients (61.8%) (OR, 32.3; 95% CI, 3.86–270.3; $P < .001$). Among the patients with ICH, the correspondence ratio was higher in the deep ICH group (19 of 24 patients, 79.2%) than in the lobar ICH group (2 of 10 patients, 20%) (OR, 15.2; 95% CI, 2.42–95.3; $P < .002$).

CONCLUSIONS: The close positional association between recurrent ICH and prior MBs suggests that MBs represent hemorrhage-prone microangiopathy. In addition, different correspondence ratios between the deep ICH group and the lobar ICH group may be attributable to their different pathogenesis.

ABBREVIATIONS: ATBI = atherothrombotic brain infarction; CAA = cerebral amyloid angiopathy; CE = cardioembolic infarction; CI = confidence interval; DWI = diffusion-weighted imaging; ICH = intracerebral hemorrhage; LI = lacunar infarction; MB = microbleed; OR = odds ratio

MBs present as homogeneous round lesions with signal-intensity loss on gradient-echo T2*-weighted MR images. Pathologically, they represent hemosiderin deposits,^{1,2} associated with small-vessel disease.

Previous studies have shown that MBs are observed more frequently in patients with ICH compared with patients with ischemic stroke.^{3,4} Among patients with ischemic stroke, they are observed more frequently in patients with LI, which is based on small-vessel disease, compared with patients with ATBI or CE.^{5,6} In addition, MBs are more prevalent among patients with recurrent stroke compared with patients with their first stroke.⁴ Previous studies have also shown that the presence of MBs is an important risk factor for the occurrence of subsequent stroke, particularly hemorrhagic stroke.⁷⁻⁹

The topologic association, however, between the location of MBs and that of subsequent stroke is poorly understood. Although previous reports described the association between

the hematoma and the distribution of MBs at the onset of ICH,^{10,11} a few case reports^{12,13} and several cases described in a prospective study that was performed for other purposes^{7,14} have reported that the subsequent ICH occurred in the same lesion in which prior MBs were detected. Moreover, to our knowledge, topologic association in patients with LI has not been reported.

This retrospective study was designed to clarify the positional association between recurrent ICH/LI and previously detected MBs in a relatively large number of patients.

Materials and Methods

Study Design and Patients

We evaluated consecutive patients with acute recurrent ICH/LI who were admitted to our hospital from June 2003 to June 2008. Among them, the patients who had asymptomatic MBs identified on 1.5T gradient-echo T2*-weighted MR imaging, which was performed at the time of the prior stroke event, were included in the study. Patients with CE, ATBI, or undetermined classification were excluded. The diagnosis of acute stroke was made on the basis of neurologic and neuroradiologic examinations. Recurrent stroke was classified into ischemic stroke and ICH, and ischemic stroke was further subclassified as ATBI, CE, and LI, according to the diagnostic criteria based on the National Institute of Neurologic Disorders and Stroke Ad Hoc Committee Classification of Cerebrovascular Disease III.¹⁵ Of the 55 patients included, 34 had recurrent ICH and 21 had recurrent LI.

The location of recurrent ICH was assessed by using CT, and the location of recurrent LI was assessed by DWI and apparent diffusion

Received October 28, 2009; accepted after revision February 12, 2010.

From the Department of Clinical Neuroscience and Therapeutics (Y.S., T.O., T.K., S.A., T.O., T.K., M.M.), Hiroshima University Graduate School of Biomedical Science, Hiroshima, Japan; and Departments of Neurology (H.N., E.N.) and Neurosurgery (S.W.), Suiseikai Kajikawa Hospital, Hiroshima, Japan.

Please address correspondence to Yoshimasa Sueda, MD, Department of Clinical Neuroscience and Therapeutics, Hiroshima University Graduate School of Biomedical Science, 1-2-3, Kasumi, Minami-ku, Hiroshima-shi, 734-8551, Japan; e-mail: sueda0323@hotmail.com



Indicates open access to non-subscribers at www.ajnr.org

DOI 10.3174/ajnr.A2100

Table 1: Characteristics of patients with ICH and LI

Characteristic	ICH (n = 34)	LI (n = 21)	P Value ^a
Demographic data			
Median age, (yr) (range)	69.5 (51–84)	72 (57–89)	.020
Male sex, No. (%)	25 (73.5)	13 (61.9)	.365
Vascular risk factors			
Hypertension (%)	97.0	100	1.000
Diabetes mellitus (%)	24.2	31.6	.746
Hyperlipidemia (%)	45.2	52.6	.608
Antithrombotic therapy (%)	56.3	78.9	.135
Prior stroke subtype, No. (%)			
ICH	13 (38.2)	2 (9.5)	.029
LI	12 (35.3)	18 (85.7)	.005
ATBI	4 (11.8)	1 (5.9)	.639
CE	5 (14.7)	0 (0)	.144
No. of MBs, median (range)	12.5 (1–73)	6 (1–83)	.070
Time from prior stroke, median day (range)	247.5 (14–1873)	179 (3–860)	.188
Correspondence to MBs, No. (%)	21 (61.8)	1 (4.8)	<.001

^a χ^2 test, Fisher exact test, Student *t* test, or Mann-Whitney *U* test were used.

coefficient maps. We assessed, retrospectively, whether the location of recurrent ICH/LI corresponded to that of the previously detected MBs. Furthermore, patients with ICH were divided into the deep ICH group (hematoma present in the thalamus, the putamen, the pons, and the cerebellum) and the lobar ICH group (hematoma in a subcortical location), and the positional relationship between the hematoma and previously detected MBs was evaluated. There were no patients with a recurrent caudate hemorrhage in the present study. Previous antithrombotic therapy, the number of previously detected MBs, and the duration from the prior stroke to the recurrence were also evaluated in each patient. In patients with recurrent ICH, the hemorrhage volume was also evaluated. The study protocol for the chart review was approved by our institutional review board.

Vascular Risk Factors

We assessed vascular risk factors such as history of previous stroke and the presence of hypertension, diabetes mellitus, or hyperlipidemia. “Hypertension” was defined as systolic blood pressure of ≥ 140 mm Hg or diastolic blood pressure of ≥ 90 mm Hg, which were measured with an automated cuff-oscillometric device at least 2 times in the outpatient department before recurrence of stroke, or current medical treatment for hypertension. “Diabetes mellitus” was defined as a glycosylated hemoglobin A_{1c} concentration of $\geq 6.5\%$ or current use of hypoglycemic agents. “Hyperlipidemia” was defined as a low-attenuation lipoprotein cholesterol level of ≥ 140 mg/dL or current cholesterol-lowering therapy. We also recorded the prevalence of antithrombotic therapy before occurrence of the recurrent stroke in each patient.

Neuroradiologic Examinations

All patients were examined by using a 1.5T clinical MR imaging unit (Magnetom Symphony; Siemens, Erlangen, Germany) with a section thickness of 5 mm and a 1.5-mm gap between sections. We used axial T2*-weighted gradient-echo sequences (TR/TE, 800/26 ms; flip angle, 20°; FOV, 230 × 230; matrix, 192 × 256) to detect MBs at the onset of the prior stroke. In addition, at the onset of the recurrent stroke, we also performed axial DWI with single-shot echo-planar spin-echo sequences (TR/TE, 5300/135 ms; FOV, 196 × 261; matrix, 80 × 128; b-values, 0 and 1000/mm²) to evaluate the location of recurrent LI, and we performed axial head CT to evaluate the location and the volume of recurrent ICH. MBs were defined as homogeneous round

lesions with a diameter of ≤ 5 mm characterized by signal-intensity loss on T2*-weighted MR images. Signal-intensity-loss lesions in the globus pallidum (which likely represented calcification) and the subarachnoid space (which likely represented adjacent pial vessels) were excluded. Intracerebral lesions were also excluded if they had a hemorrhagic component associated with tumor, arteriovenous malformation, cavernous hemangioma, or trauma.

“Corresponding” or “correspondence” was used if the location of MBs detected on prior T2*-weighted MR imaging was involved in the ICH detected on CT or the LI detected on DWI at the onset of recurrent stroke. Two of the authors (Y.S., H.N.) without detailed knowledge of the patients’ clinical profiles retrospectively compared the same section of each film and determined the correspondence of MBs with subsequent stroke. In addition, we calculated the hemorrhage volume with the ABC/2 method, in which A is the greatest diameter on the largest hemorrhage section, B is the diameter perpendicular to A, and C is the approximate number of axial sections with hemorrhage multiplied by the section thickness.¹⁶

Statistical Analysis

For the cases of recurrent ICH versus LI and deep brain versus lobar ICH, the χ^2 test or Fisher exact test for independence was used for comparison of sex ratio, hypertension, diabetes mellitus, hyperlipidemia, antithrombotic therapy, and correspondence between prior MBs and recurrent stroke for each group. The Student *t* test was used for comparison of age at the time of recurrent stroke. The Mann-Whitney *U* test was used for comparison of the hemorrhage volume, the number of previously detected MBs, and the time from prior stroke to the recurrence in each ICH group. *P* < .05 was considered significant. The Statistical Package for the Social Sciences, Version 16.0 for Windows (SPSS, Chicago, Illinois) was used for statistical analysis.

Results

Baseline Data

Of the 55 patients included in this study, 34 had recurrent ICH (25 men and 9 women) and 21 patients had recurrent LI (13 men and 8 women). The patients with ICH (median age, 69.5 years; range, 51–84 years) were younger compared with the patients with LI (median age, 72 years; range, 57–89 years;

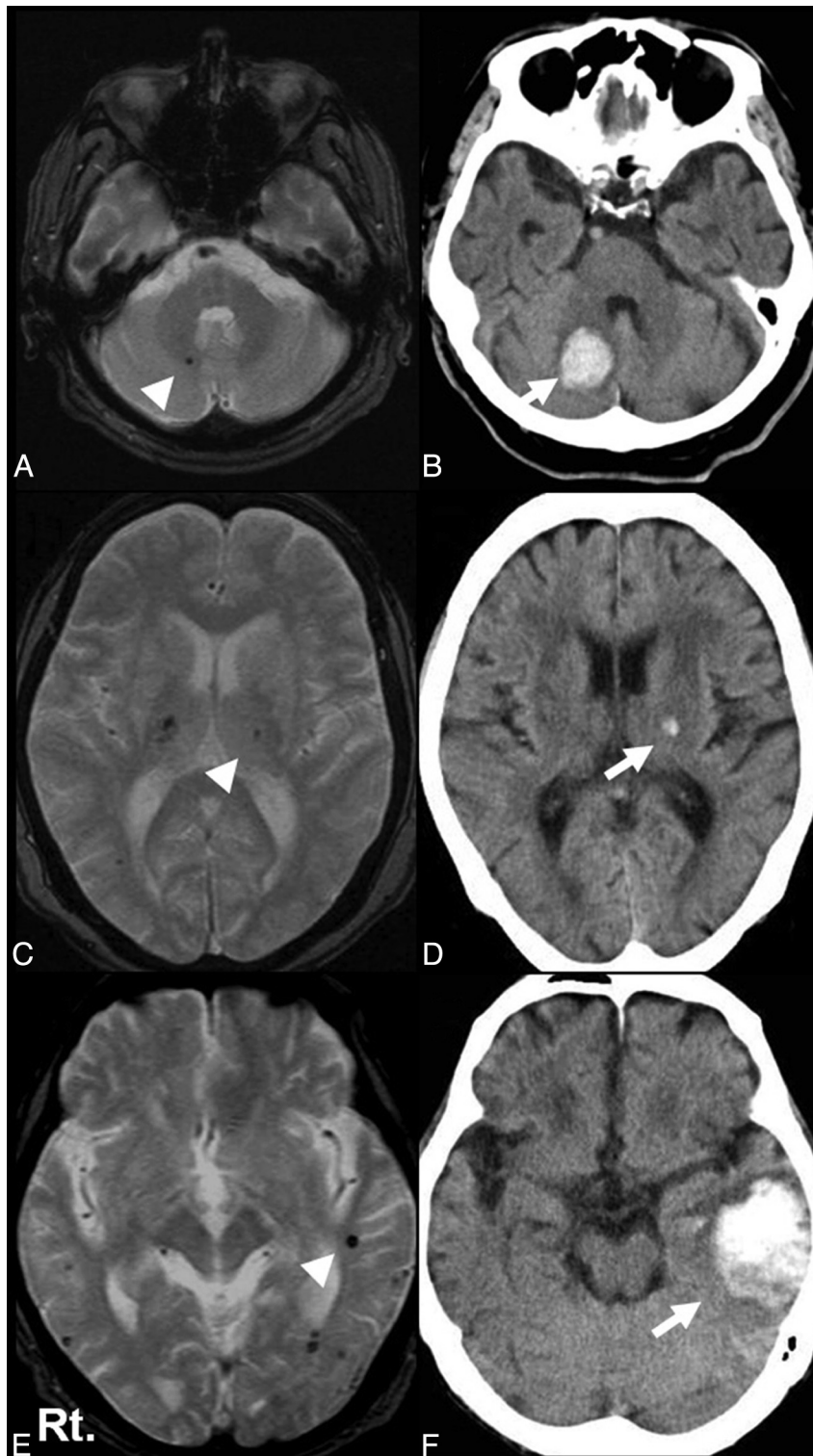

Fig 1. Representative cases. T2*-weighted MR image (A) and CT scan (B) in an 84-year-old patient. Recurrent right cerebellar hemorrhage (arrow) corresponds to the location of MBs detected 9 months before (arrowhead). T2*-weighted MR image (C) and CT scan (D) in an 80-year-old patient. Recurrent left thalamic hemorrhage (arrow) corresponds to the location of MBs detected 35 months before (arrowhead). T2*-weighted MR image (E) and CT scan (F) in an 85-year-old patient. Recurrent left lobar hemorrhage (arrow) corresponds to the location of MBs detected 3 months before (arrowhead).

$P = .020$). Other demographic and clinical data are shown in Table 1.

Positional Relationship between Recurrent ICH/LI and Previously Detected MBs. We evaluated the positional rela-

tionship between recurrent ICH/LI and previously detected MBs. In the recurrent ICH group, hematoma corresponded to the prior MBs in 21 of 34 patients (61.8%). Representative cases are shown in Fig 1. In contrast, LI corresponded to the

Table 2: Characteristics of corresponding and noncorresponding groups in patients with ICH

Characteristic	Corresponding (n = 21)	Noncorresponding (n = 13)	P Value ^a
Demographic data			
Median age, (yr) (range)	70 (51–84)	62 (55–78)	.188
Male sex, No. (%)	17 (81.0)	8 (61.5)	.151
Vascular risk factors			
Hypertension (%)	100	92.3	.934
Diabetes mellitus (%)	25.0	30.8	.681
Hypercholesterolemia (%)	26.3	61.5	.071
Antithrombotic therapy (%)	42.1	76.9	.075
Prior stroke subtype, No. (%)			
ICH	8 (38.1)	5 (35.7)	.886
LI	9 (42.9)	3 (21.4)	.282
ATBI	1 (4.8)	3 (21.4)	.279
CE	3 (14.3)	2 (14.3)	1.000
Hemorrhage volume, median (range) (cm ³)	15.1 (0.36–162)	3.43 (0.16–58.4)	.077
No. of MBs, median (range)	16 (4–73)	4 (1–49)	.014
Time from prior stroke, median day (range)	263 (58–1873)	150 (14–1407)	.748

^a χ^2 test, Fisher exact test, Student *t* test, or Mann-Whitney *U* test were used.

prior MBs in only 1 of 21 patients (4.8%) in the recurrent LI group. The correspondence ratio was, therefore, higher in the recurrent ICH group than in the recurrent LI group (OR, 32.3; 95% CI, 3.86–270.3; $P < .001$). The number of MBs and the time from prior stroke to the recurrent stroke were equivalent between the recurrent ICH group and the recurrent LI group (Table 1).

Among the ICH group, the number of MBs was higher in the “corresponding” group (median, 16; range, 4–73) than in the “noncorresponding” group (median, 4; range, 1–49; $P = .001$). The hemorrhage volume and the time from prior stroke were equivalent between both groups. Vascular risk factors, antithrombotic therapy, and prior stroke subtype were also equivalent between both groups (Table 2).

We also evaluated the association between the initial stroke subtype and correspondence between MB and stroke in the patients with recurrent ICH. Of the 34 patients in the recurrent ICH group, 13 patients had prior ICH and 21 had prior ischemic stroke. Among them, hematoma corresponded to the prior MBs in 8 of 13 patients with prior ICH (61.5%) and 13 of 21 patients with prior ischemic stroke (61.9%). The corresponding ratio was equivalent between the patients with prior ICH and the patients with prior ischemic stroke ($P = .98$).

Positional Relationship between Recurrent ICH and Previously Detected MBs in the Deep ICH Group versus the Lobar ICH Group. We evaluated the positional relationship between recurrent ICH and previously detected MBs for each type of hematoma (deep ICH versus lobar ICH). In the deep ICH group, hematoma corresponded to the prior MBs in 19 of 24 cases (79.2%) including 10 of 11 cases (90.0%) of thalamic hemorrhage, 6 of 7 cases (85.7%) of putaminal hemorrhage, 2 of 4 cases (50.0%) of cerebellar hemorrhage, and 1 of 2 cases (50.0%) of pontine hemorrhage (Fig 2). In contrast, in the lobar ICH group, hematoma corresponded to the prior MBs in only 2 of 10 patients (20.0%) (Fig 2). Among the patients with ICH, the correspondence ratio was higher in the deep ICH group than in the lobar ICH group (OR, 15.2; 95% CI, 2.42–95.3; $P < .002$). The hemorrhage volume, number of MBs, and the time from prior stroke to the recurrent ICH were equivalent between both groups (Table 3).

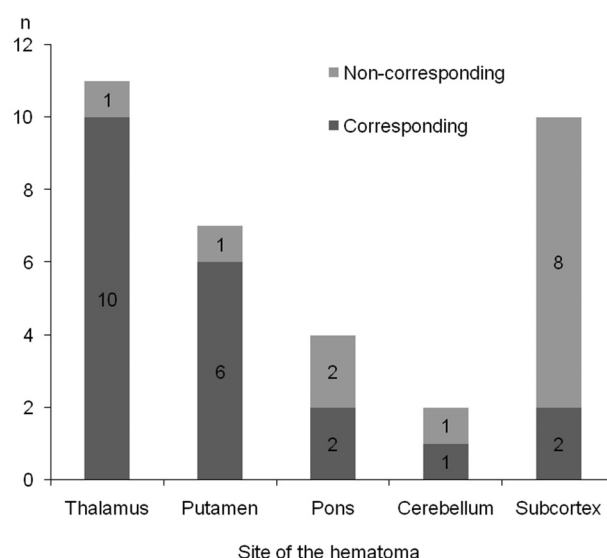

Fig 2. Correspondence of MBs in each part of the hematoma. The correspondence ratio was higher in the deep ICH group, particularly in thalamic and putaminal hemorrhage, than in the lobar ICH group.

Among the deep ICH group, the number of MBs in the whole brain and in the gray matter (thalamus, putamen, and caudate nucleus) was higher in the corresponding group (median, 16; range, 4–56; and median, 8; range, 3–28) than in the noncorresponding group (median, 4; range, 1–11; and median, 2; range, 1–8; $P = .003$ and $P = .015$). The time from prior stroke was equivalent between both groups. Vascular risk factors and prior stroke subtype were also equivalent between both groups. The rate of antithrombotic therapy was significantly higher in the noncorresponding group than in the corresponding group (Table 4).

Discussion

We found that the correspondence ratio was higher in patients with recurrent ICH than in patients with recurrent LI. In addition, among the patients with recurrent ICH, the correspondence ratio was higher in the deep ICH group, particularly in hemorrhage involving the putamen and thalamus, compared with the lobar ICH group.

Table 3: Characteristics of deep ICH and lobar ICH groups

Characteristic	Deep ICH (n = 24)	Lobar ICH (n = 10)	P Value ^a
Demographic data			
Median age (yr) (range)	69.5 (51–84)	66 (55–84)	.694
Male sex, No. (%)	17 (70.8)	8 (80.0)	.692
Vascular risk factors			
Hypertension (%)	100	90.0	.303
Diabetes mellitus (%)	26.1	20.0	1.000
Hyperlipidemia (%)	45.5	44.4	1.000
Antithrombotic therapy (%)	50.0	77.8	.237
Prior stroke subtype, No. (%)			
ICH	9 (37.5)	4 (40.0)	1.000
LI	11 (45.8)	1 (10.0)	.061
ATBI	1 (4.2)	3 (30.0)	.067
CE	3 (12.5)	2 (20.0)	.618
Hemorrhage volume, median (range) (cm ³)	6.92 (0.16–66.9)	30.3 (0.69–162)	.287
No. of MBs, median (range)	13 (1–56)	8 (1–73)	.304
Time from prior stroke, median day (range)	292.5 (14–1873)	187.5 (79–1033)	.696
Correspondence to MBs, No. (%)	19 (79.2)	2 (20.0)	.002

^a χ^2 test, Fisher exact test, Student *t* test, or Mann-Whitney *U* test were used.

Table 4: Characteristics of the corresponding and noncorresponding groups in the deep ICH group

Characteristic	Corresponding (n = 19)	Noncorresponding (n = 5)	P Value ^a
Demographic data			
Median age, (yr) (range)	70 (51–84)	67 (60–78)	.996
Male sex, No. (%)	15 (78.9)	2 (40.0)	.126
Vascular risk factors			
Hypertension (%)	100	100	-
Diabetes mellitus (%)	16.7	60.0	.078
Hypercholesterolemia (%)	29.4	60.0	.309
Antithrombotic therapy (%)	35.3	100	.035
Prior stroke subtype, No. (%)			
ICH	7 (36.8)	2 (40.0)	1.000
LI	9 (47.4)	2 (40.0)	1.000
ATBI	0 (0)	1 (20.0)	.208
CE	3 (15.8)	0 (0)	1.000
No. of MBs, median (range)			
In the whole brain	16 (4–56)	4 (1–11)	<.001
In the deep gray matter	8 (3–28)	2 (1–8)	.015
Time from prior stroke, median day (range)	322 (58–1873)	99 (14–1407)	.746

^a χ^2 test, Fisher exact test, Student *t* test, or Mann-Whitney *U* test were used.

Only a few case reports^{12,13} and several cases described in prospective studies performed other purposes^{7,14} found that the subsequent ICH occurred in the same lesion in which prior MBs were detected. The present study is the first report focusing on the positional relationship between the subsequent ICH and the prior detected MBs in a relatively large number of patients.

Pathologically, MBs represent hemosiderin deposits that result from the fragility of small vessels in conditions such as lipohyalinosis, CAA, or arteriosclerosis.^{1,2} The presence of MBs is closely associated with small-vessel diseases such as ICH and LI,^{5,6} and it has been reported to be an important risk factor for subsequent stroke, particularly hemorrhagic stroke.^{7–9}

The difference in correspondence ratios between ICH and LI may result from the difference in topology among ICH, LI, and MBs. Previous studies showed that MBs tend to be frequently present at the site of hypertensive ICH.^{17,18} In contrast, MBs are seldom detected in the posterior limb of the internal capsule or the corona radiata,¹⁸ which are the frequent sites of LI. This topographic difference may explain the

discrepancy of the correspondence ratios between ICH and LI. However, it remains unclear why MBs are seldom detected in the frequent sites of LI and, furthermore, why the locations of prior MBs and recurrent LI do not coincide in other brain regions, even though both MBs and LI are based on microangiopathy. The close topologic association between prior MBs and recurrent ICH but not recurrent LI indicates that MBs are a form of small-vessel disease that is bleeding-prone.

The present study also reveals that the correspondence ratio in the deep ICH group was higher than that in the lobar ICH group, though the hemorrhage volume and the number of MBs were equivalent between both groups. Our findings may support the results of the Rotterdam Scan Study that MBs in a deep or infratentorial location were associated with hypertensive or atherosclerotic microangiopathy, whereas lobar MBs were related to CAA.¹⁹ In the deep ICH group, close topologic association of prior MBs with subsequent ICH, particularly in the putamen and thalamus, suggests that subsequent hemorrhage may result from rerupture of microangiopathic vessels, such as those with lipohyalinosis in the deep brain area, which had been detected as MBs. In addition, the

higher number of MBs in the deep gray matter in the corresponding group suggests that MBs in this area may be a marker of the ongoing hypertensive microangiopathy and at risk for further subsequent ICH.

In contrast, the present study reveals the lower corresponding ratio between the prior MBs and subsequent ICH in the lobar ICH group. A recent pathologic study in patients with CAA suggested that the patients with many MBs demonstrated thicker amyloid-positive vessels than those with few MBs; therefore, CAA-related hemorrhage and MBs are based on different pathologies.²⁰ The CAA-related hemorrhage may result from rupture of amyloid-positive vessels, which are different from the vessels detected as MBs; the pathologic difference between ICH and MBs in CAA may result in the lower corresponding ratio in the lobar ICH group in the present study. However, we could not determine exactly whether the lobar hemorrhage resulted from CAA or hypertension because no patients enrolled in the present study were examined pathologically. This point is 1 of the limitations of the present study.

The other limitations should be noted. ICHs are often sizeable (particularly compared with LIs) and might, therefore, appear to coincide with a prior MBs simply because they cover a large volume of brain. It is even possible that deep ICHs, by occurring in a more confined anatomic territory than lobar ICHs, might be predisposed to coincide with prior MBs in the same territory. On the other hand, there was no difference in the hemorrhage volume between the corresponding group and the noncorresponding group overall in patients with ICH and between the deep ICH group and the lobar ICH group. Therefore, the effects of the hemorrhage volume for the corresponding ratio between the location of subsequent ICH and that of previously detected MBs may be excluded in the patients with ICH. In addition, although the corresponding ratio for patients with putamen/thalamic hemorrhages appeared to be higher than that in patients with pontine/cerebellar hemorrhages, this could be an aberration due to the small number of patients with pontine/cerebellar hemorrhage in our study. To clear up these limitations and confirm our results, we should perform prospective studies with a larger group of patients.

Conclusions

The close association between recurrent ICH and the location of previously detected MBs, especially in the putamen or thalamus, suggests that MBs represent hemorrhage-prone microangiopathy. In addition, the topologic distribution of MBs may be meaningful imaging information because the risk of subsequent ICH occurs in the same lesion in which MBs were previously detected. However, it still remains unclear whether the subsequent ICH in the location of previously detected MBs

could be prevented with strict hypertension treatment or careful antithrombotic therapy, and prospective studies are needed to clarify these points.

Acknowledgments

We thank Naohisa Hosomi, MD, and Kayoko Ishihara, MD, for their advice in the drafting the manuscript and the radiologic technicians of our hospital for their acquisition of imaging data.

References

1. Fazekas F, Kleinert R, Roob G, et al. Histopathologic analysis of foci of signal loss in gradient-echo T2*-weighted MR images in patients with spontaneous intracerebral hemorrhage: evidence of microangiopathy-related microbleeds. *AJNR Am J Neuroradiol* 1999;20:637–42
2. Tanaka A, Ueno Y, Nakayama Y, et al. Small chronic hemorrhages and ischemic lesions in association with spontaneous intracerebral hematomas. *Stroke* 1999;30:1637–42
3. Naka H, Nomura E, Wakabayashi S, et al. Frequency of asymptomatic microbleeds on T2*-weighted MR images of patients with recurrent stroke: association with combination of stroke subtypes and leukoaraiosis. *AJNR Am J Neuroradiol* 2004;25:714–19
4. Cordonnier C, Salman RA, Wardlaw J. Spontaneous brain microbleeds: systematic review, subgroup analysis and standards for study design and reporting. *Brain* 2007;130:1988–2003
5. Kato H, Izumiyama M, Izumiyama K, et al. Silent cerebral microbleeds on T2*-weighted MRI: correlation with stroke subtype, stroke recurrence, and leukoaraiosis. *Stroke* 2002;33:1536–40
6. Koennecke HC. Cerebral microbleeds on MRI: prevalence, associations, and potential clinical implications. *Neurology* 2006;66:165–71
7. Fan YH, Zhang L, Lam WW, et al. Cerebral microbleeds as a risk factor for subsequent acute ischemic stroke. *Stroke* 2003;34:2459–62
8. Imaizumi T, Horita Y, Hashimoto Y, et al. Dotlike hemosiderin spots on T2*-weighted magnetic resonance imaging as a predictor of stroke recurrence: a prospective study. *J Neurosurg* 2004;101:915–20
9. Naka H, Nomura E, Takahashi T, et al. Combinations of the presence or absence of cerebral microbleeds and advanced white matter hyperintensity as predictors of subsequent stroke types. *AJNR Am J Neuroradiol* 2006;27:830–35
10. Roob G, Lechner A, Schmidt R, et al. Frequency and location of microbleeds in patients with primary intracerebral hemorrhage. *Stroke* 2000;31:2665–69
11. Lee SH, Bae HJ, Kwon SJ, et al. Cerebral microbleeds are regionally associated with intracerebral hemorrhage. *Neurology* 2004;62:72–76
12. Kidwell CS, Saver JL, Villablanca JP, et al. Magnetic resonance imaging detection of microbleeds before thrombolysis: an emerging application. *Stroke* 2002;33:95–98
13. Vernooij MW, Heeringa J, de Jong GJ, et al. Cerebral microbleed preceding symptomatic intracerebral hemorrhage in a stroke-free person. *Neurology* 2009;72:763–65
14. Huang Y, Cheng Y, Wu J, et al. Cilostazol as an alternative to aspirin after ischaemic stroke: a randomised, double-blind, pilot study. *Lancet Neurol* 2008;7:494–99. Epub 2008 May 2
15. Special report from the National Institute of Neurological Disorders and Stroke: classification of cerebrovascular diseases III. *Stroke* 1990;21:637–76
16. Kothari RU, Brott T, Broderick JP, et al. The ABCs of measuring intracerebral hemorrhage volumes. *Stroke* 1996;27:1304–05
17. Lee SH, Kwon SJ, Kim KS, et al. Topographical distribution of pontocerebellar microbleeds. *AJNR Am J Neuroradiol* 2004;25:1337–41
18. Lee SH, Kwon SJ, Kim KS, et al. Cerebral microbleeds in patients with hypertensive stroke: topographical distribution in the supratentorial area. *J Neurol* 2004;251:1183–89
19. Vernooij MW, van der Lugt A, Ikram MA, et al. Prevalence and risk factors of cerebral microbleeds: the Rotterdam Scan Study. *Neurology* 2008;70:1208–14
20. Greenberg SM, Nandigam RN, Delgado P, et al. Microbleeds versus macrobleeds: evidence for distinct entities. *Stroke* 2009;40:2382–86