

Generic Contrast Agents

Our portfolio is growing to serve you better. Now you have a *choice*.



[VIEW CATALOG](#)

AJNR

Assessment of Maturational Changes in White Matter Anisotropy and Volume in Children: A DTI Study

G. Coll, E. de Schlichting, L. Sakka, J.-M. Garcier, H. Peyre and J.-J. Lemaire

This information is current as of May 30, 2025.

AJNR Am J Neuroradiol 2020, 41 (9) 1726-1732

doi: <https://doi.org/10.3174/ajnr.A6709>

<http://www.ajnr.org/content/41/9/1726>

Assessment of Maturation Changes in White Matter Anisotropy and Volume in Children: A DTI Study

 G. Coll,  E. de Schlichting,  L. Sakka,  J.-M. Garcier,  H. Peyre, and  J.-J. Lemaire



ABSTRACT

BACKGROUND AND PURPOSE: Anisotropy is a good indicator of white matter fascicle macrostructure and organization but the interpretation of its changes with age remains difficult. The increase of WM fascicle fractional anisotropy with time and its relationship with WM fascicle volume have never been examined during childhood. We studied the maturation of associative WM fascicles during childhood using MR imaging–based DTI. We explored whether the fractional anisotropy increase of the main WM fascicles persists beyond the period of brain growth and is related to WM fascicle volume increase.

MATERIALS AND METHODS: In a series of 25 healthy children, the fractional anisotropy and volume of 15 associative WM fascicles were calculated. Several regression linear mixed models were used to study maturation parameters (fractional anisotropy, volume, and total telencephalon volume) considered as dependent variables, while age and sex were independent variables (the variable identifying the different WM fascicles was considered as a repeated measure).

RESULTS: In children older than 8 years of age, WM fascicle fractional anisotropy increased with age (P value = .045) but not its volume (P value = .7) or the telencephalon volume (P value = .16). The time course of WM fascicle fractional anisotropy and volume suggested that each WM fascicle might follow a specific pattern of maturation.

CONCLUSIONS: The fractional anisotropy increase of several WM fascicles after 8 years of age may not result from an increase in WM fascicle volume. It might be the consequence of other developmental processes such as myelination.

ABBREVIATION: FA = fractional anisotropy

The maturation of human WM is a complex process that takes place from the fetal period to adulthood.¹ WM is made of fascicles, ie, bundles of neurons' axon of gray matter, which interconnect functional regions of the central nervous system. One can distinguish 3 types of bundles: 1) commissural fascicles that connect right and left cortices (eg, the forceps major), right and left nuclei (eg, the Forrel commissure), or both (eg, the anterior commissure); 2) projection fascicles that connect the cortex with


the deep brain (eg, the thalamic radiations that do not cross the midline) or the spinal cord (eg, the pyramidal fascicle crossing the midline); 3) associative fascicles that interconnect cortical areas or nuclei unilaterally (eg, the arcuate fascicle). The development of WM fascicles across time depends on 3 processes: fasciculation or organization in bundles, growth in volume, and myelination.² Axons are the main constituents of WM. The fasciculation is driven by pioneering axons growing under the control of their distally located cones and environmental signals, such as chemical agents, neurotransmitters, electrical signals, and growth factor.^{2,3} WM bundle growth, myelination, and functional maturation are asynchronous processes. Cortical sensory regions and related WM fascicles are known to mature earlier than associative regions, eg, frontal regions, which develop later and slowly until the end of adolescence.^{2,4}

Nevertheless, the relationship between myelination and brain function is complex because fiber myelination and functional maturation could be uncorrelated in different cerebral pathways. Indeed, the myelination of auditory pathways reaches maturity at 3 years of age, whereas the hearing function is effective since birth;² conversely the myelination of the corticospinal fascicle

Received April 6, 2020; accepted after revision June 7.

From the Service de Neurochirurgie (G.C., E.d.S., L.S., J.-J.L.) and Service de Radiologie Pédiatrique (J.-M.G.), Centre Hospitalier Universitaire Clermont-Ferrand, Clermont-Ferrand, France; Centre National de la Recherche Scientifique (G.C., J.-J.L.), SIGMA Clermont, Institut Pascal, Université Clermont Auvergne, Clermont-Ferrand, France; Laboratoire d'Anatomie et d'Organogénèse, Laboratoire de Biophysique Sensorielle (L.S., J.-M.G.) NeuroDol, Faculté de Médecine, Université Clermont Auvergne, Clermont-Ferrand, France; Service de Psychiatrie de l'Enfant et de l'Adolescent, Hôpital Robert Debré (H.P.), Assistance Publique–Hôpitaux de Paris, Paris, France.

Please address correspondence to Guillaume Coll, MD, Service de Neurochirurgie, Hôpital Gabriel-Montpied, 58 rue Montalembert, 63000 Clermont-Ferrand, France; e-mail: gcoll@chu-clermontferrand.fr

 Indicates article with supplemental on-line table.

<http://dx.doi.org/10.3174/ajnr.A6709>

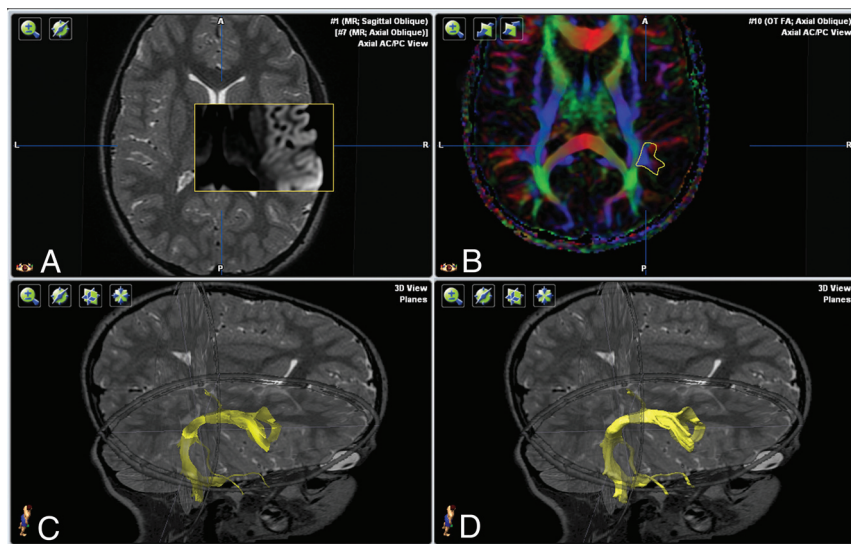

FIG 1. Image processing in a 7-year-old girl. Image datasets. A, Coregistration (mutual information algorithm) after anterior/posterior commissure alignment using iPlan Stereotaxy 3.0. T2-3D-weighted sequence. FA color-coded fiber-direction maps. B, Positioning of the ROI on the FA color-coded map to track the right arcuate fasciculus. C, Generating the right arcuate fasciculus. D, Generating the volume corresponding to the tractogram on a T2-weighted 3D dataset.

starts before birth, yet neonate motor capacities are limited.² Moreover, myelination is associated with the development of cognitive functions because it induces a dramatic increase in the conduction velocity of the action potential,^{2,5} improving the functional efficiency of neural networks.^{2,6} Myelination has been explored in vivo by MR imaging since the early 2000s, using T1- and T2-weighted MR imaging sequences^{2,4} and DTI.⁷ DTI provides insight into WM architecture, notably the fascicles, probing water diffusion within each voxel.

A parameter derived from DTI computing, fractional anisotropy (FA), ranging from 0, isotropic diffusion, to 1, anisotropic diffusion, features fasciculation and myelination characteristics of WM fibers.^{2,8,9} FA value increases with age as myelination and bundling take place.^{2,8,9} Most interesting, bundling increases anisotropy even in the absence of myelin,^{2,10,11} and myelination increases anisotropy, ensheathing axons with oligodendroglial processes, further decreasing both membrane permeability and extracellular distance.² In childhood, the whole volume of WM of the brain increases with age.^{12,13} Indeed, the growth of brain volume is rapid because 80% of brain volume is reached during the first 1.5 years of life.¹² The growth of WM and the GM follow different patterns because 80% of the volume of GM is reached at the end of the first year of life, while the volume of WM grows initially rapidly and thereafter at a lower rate.¹² The total GM volume peaks during childhood/adolescence and decreases thereafter, whereas total WM volume increases up to young adulthood.¹²

In summary, WM volume increases at a higher rate than GM volume throughout childhood.¹³ Few studies, to our knowledge, have specifically studied the growth of fascicles.¹⁴⁻¹⁶ The increase in the volume of fascicles slows down from 6 to 12 years of age,¹⁴⁻¹⁶ and the increase of fiber density and the volume of fascicles could explain the increase in FA with age,¹⁷ yet the

chronologic sequence of simultaneous modifications of FA and the volume of fascicles has not been specifically examined. Thus, we aimed to analyze WM fascicle features (volume and mean FA value) by age, in a sample of 25 subjects from 1 to 17 years of age, hypothesizing that the increase in FA of the main WM fascicles could surpass the period of increase in total brain volume. Fifteen main fascicles were studied by DTI tractography, enabling 3D reconstruction and measurements of volume and mean FA value.

MATERIALS AND METHODS

Subjects

We retrospectively included MR imaging datasets of 25 children scanned in our institution following a medical request between November 2015 and November 2016. This retrospective study was approved by our institutional review board (Comité

de protection des personnes VI CHU G. MONTPIED) and did not raise ethical issue and fell outside the scope of the rules governing biomedical research (articles L.1121-1-1 and R1121-3 of the Code of Public Health). The indication of all MR imaging was headache. MR imaging was included if no cerebral pathology was suspected on MR imaging and clinical records and if informed consent was signed by the patient's legal representative.

MR Imaging Datasets

MR imaging was performed following rectal injection of pento-barbital, 3–5 mg/kg (maximum dose of 100 mg), and oral intake of alimemazine (4% drop, 1 drop/kg, ie, 1.25 mg/kg) if required for children younger than 4 years of age, enabling movement-free imaging.

Examinations were performed on a 1.5T machine (Optima MR450w; GE Healthcare).

T2-weighted sequences were used for anatomic reference: TR = 2400 ms, TE = 88.32 ms, flip angle = 90°, B_0 = 600 s/mm², 272 joined axial slices, matrix = 512 × 512, voxel size = 0.47 × 0.47 × 0.6 mm³, total acquisition time = 6 minutes.

DTI acquisition used a single-shot echo-planar dual spin-echo sequence: TR = 7719 ms, TE = 81.7 ms, flip angle = 90°, 20 diffusion gradients, B_0 = 600 s/mm², 34 joined axial slices, matrix = 256 × 256, voxel size = 0.98 × 0.98 × 4 mm³, total acquisition time = 6 minutes.

Image Processing

DTI and related computed maps (FA and color-coded direction of diffusion tensors) were coregistered (mutual information algorithm) with T2 images after anterior/posterior commissure alignment and correction of eddy currents (iPlan Stereotaxy 3.0; Brainlab) (Fig 1A).¹⁸ Accuracy of automatic registration was

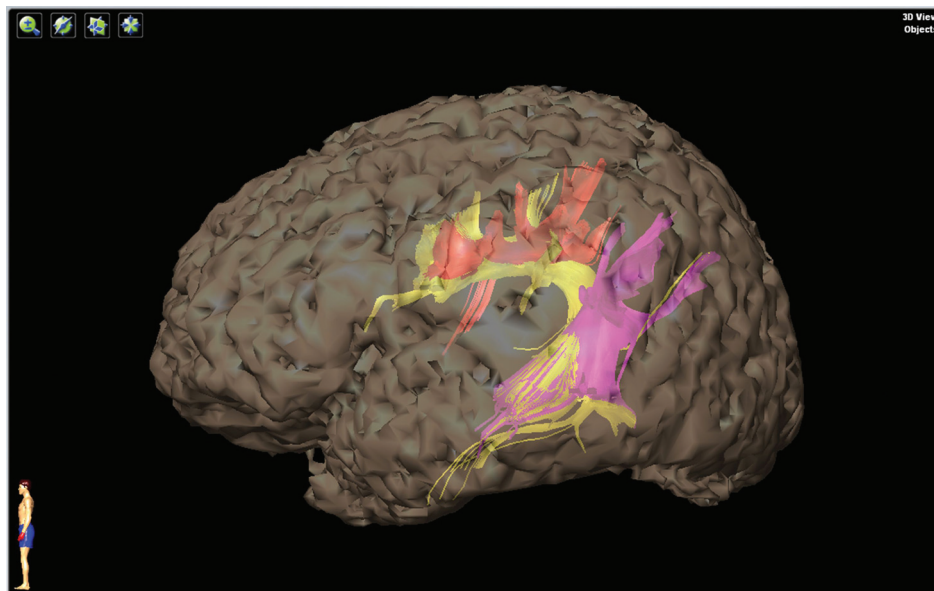

FIG 2. 3D surface renderings of the telencephalon in a 7-year-old girl from T2-weighted MR images used to map the left superior longitudinal fasciculus (anterior part in red, arcuate part in yellow, and posterior part in pink).

carefully reviewed (visual analysis of merged images; test-retests) according to anatomic landmarks: putamen, pallidum, corpus callosum (body, major and minor forceps), anterior and posterior limbs of the internal capsule, cerebellum, cerebellar tentorium, Sylvian region, upper brain stem, ventricles (frontal horns and trigone), interhemispheric fissure, and main cerebral gyrations.

WM fascicle fiber tracking within the right and left hemispheres was performed by 2 trained clinical neuroanatomists (G.C. and E.d.S.) with the clinical software (iPlan Stereotaxy 3.0), relying on 2 methods of fiber assignment, continuous tracking¹⁹ and tensor deflection.²⁰ The FA threshold was set to 0.20, meaning that only FA values superior to 0.20 were considered by voxel. This minimal FA threshold was selected because it allowed eliminating the values of the fraction of anisotropy corresponding to the free water or the cerebral cortex while keeping as much fiber as possible.^{19,21} In a previous study, the FA threshold was 0.13 for performing the tracking of an area containing both gray and white matter.²² The threshold of 0.15 was used in another study for brain stem fiber tracking,²³ and the 0.10 threshold, for gray matter.²⁴ Our interest in highly myelinated fibers caused us to increase this threshold to 0.20 to perform the tractography of white matter fibers exclusively. The minimum fiber length for tracking was set fascicle by fascicle: 35 mm for the superior longitudinal fasciculus (parietofrontal or anterior part, frontotemporal or arcuate part, parietotemporal or posterior part); the inferior fronto-occipital fasciculus; 16 mm for the uncinate fasciculus and the corpus callosum; and 5 mm for the cingulum. Seed ROIs were placed in WM regions of “obligatory passages” along the path of each WM fascicle, tracing streamlines of each WM fascicle irrespective of cortical terminations, which can vary from hemisphere to hemisphere and from subject to subject (Fig 1B) (intra- and interindividual variability).¹⁸

Each fascicle was generated as follows:¹⁸ 1) guided by color-coded direction maps, positioning of 2 seed ROIs on FA maps within WM voxels where the fascicle fibers were easily identifiable (Fig 1B); 2) iterative test-retests, changing the size and shape of the ROIs, checking that no fibers belonging to the fascicle were missed; 3) use of a “fiber exclusion” tool (iPlan Stereotaxy 3.0) when the on-line reconstruction produced aberrant fibers (eg, the presence of a frontoparietal fiber when tracking the arcuate fasciculus (AF)); and 4) generation of the tractogram (Fig 1C). Each tractogram of a WM fascicle was reviewed (G.C.) before generating its envelope by automatic wrapping (iPlan Stereotaxy 3.0) (Fig 1D). Fifty WM fascicles were analyzed.^{25–27} Seven were associative and intrahemispheric: the superior longitudinal fasciculus (parietofrontal or anterior part, frontotemporal or arcuate part, parietotemporal or posterior part), the inferior longitudinal fasciculus, the fronto-occipital fasciculus, the uncinate fasciculus, and the cingulum; and 1 was commissural, the corpus callosum. For each child, the 3D surface of the supratentorial brain (telencephalon) was automatically generated from T2-weighted MR images, an atlas-based automatic segmentation (iPlan Stereotaxy 3.0), enabling retrieving its volume (telencephalon volume in cubic millimeters) for further analysis (Fig 2). The telencephalon volume included supratentorial white and gray matter and excluded the CSF signal (on the T2 sequences that corresponded to the subarachnoid and the ventricular spaces). We retrieved the volume and the mean FA value of voxels within the envelope for each fascicle of both hemispheres. The fascicle volume and mean FA of voxels within the envelope were standardized (*z* score) as follows:

$$\frac{(\text{Mean Value of WM-Fascicle Parameters of the Sample} - \text{Mean Value of WM-Fascicle Parameters of the Sample})}{\text{The SD of WM-Fascicle Parameters of the Sample}}$$

The telencephalon volume was standardized as well.

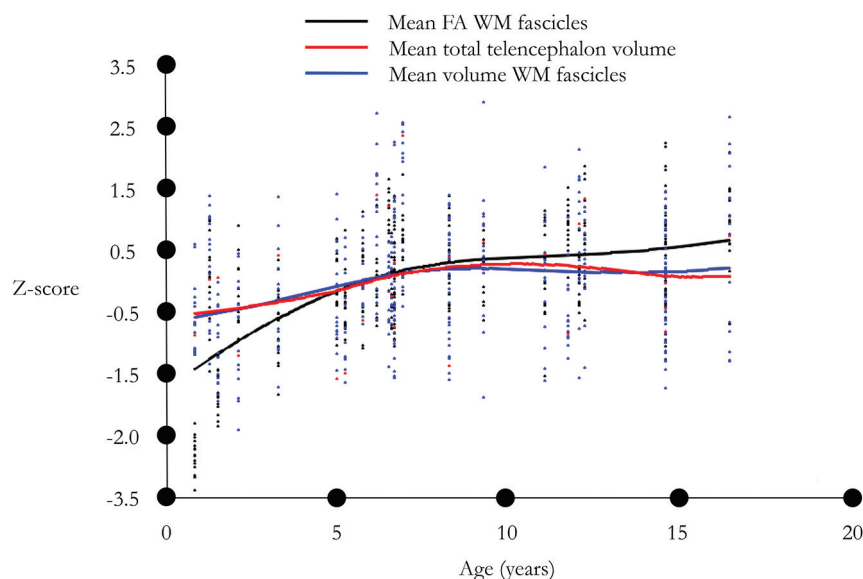

FIG 3. Lowess smoothing curve with a bandwidth of 0.8. Standardized. Black indicates mean WM fascicle FA; red, mean total telencephalon volume; blue, mean WM fascicle volume.

Data Analyses

We graphically examined the distribution of standardized WM fascicle parameters by age using locally weighted scatterplot smoothing (ie, Lowess smoothing curve; bandwidth = 0.8). A first graph (Fig 3) was performed using all the WM fascicles. On the basis of the graphic inspection of Fig 3, we identified an age threshold at 8 years of age corresponding to a slowdown of the increase of the total telencephalon volume. This age threshold was thought to mark the end of the period of increase in total telencephalon volume. We subsequently used this age threshold in regression analyses to test the changes with age in FA, volume of the WM fascicles, and total telencephalon volume in the subsamples of participants with ages below and above this threshold separately. Linear regression mixed models were used with standardized WM fascicle FA and volume and total telencephalon volume as dependent variables and age and sex as independent variables. The variable identifying the different WM fascicles was considered as a repeated measure (except for the model of total telencephalon volume). In the subsamples of participants with ages younger than 8 years, we also examined more closely each WM fascicle to determine the effects of age on WM fascicle FA and volume and to test the difference in slope between the effect of age on WM fascicle FA and the effect of age on WM fascicle volume. These models were also adjusted for sex. Statistical analysis (SAS 9.4 software; SAS Institute) was conducted on the basis of a 2-sided type I error of 5%. This study is exploratory in nature; hence no adjustment for multiple testing was performed.

RESULTS

In our sample of 25 participants (10 males, 15 females), the mean age was 8.81 ± 4.47 years (On-line Table). Non-normalized mean values of WM fascicle FA, WM fascicle volume, and total telencephalon volume are shown in the On-line Table. The total

telencephalon volume reached a plateau from 8 years of age (Fig 3). This was also true for WM fascicle volume.

In the subsample of participants younger than 8 years of age ($n = 14$), our regression linear mixed models indicated an increase with age of FA (β standardized = 0.29 ± 0.03 , P value < .001) and volume of the WM fascicles (β standardized = 0.15 ± 0.03 , P value < .001), as well as volume of the telencephalon (β standardized = $0.17 \pm .03$, P value < .001). However, in the subsample of participants older than 8 years of age ($n = 11$), our linear regression mixed models indicated an increase of FA with age (β standardized = 0.05 ± 0.02 , P value = .045) and no increase of the volume of the WM fascicles (β standardized = -0.01 ± 0.03 , P value = .7)

or the volume of the telencephalon (β standardized = -0.03 ± 0.02 , P value = .16).

We then further examined each fascicle separately in the subsample of participants older than 8 years of age. The FA of the right (β standardized = 0.13 ± 0.05 , P value = .043) and left (β standardized = 0.14 ± 0.07 , P value = .083) inferior fronto-occipital fascicles tended to increase with age (Table), whereas the volume of these fascicles did not (right: β standardized = -0.10 ± 0.09 , P value = .3; left: β standardized = -0.16 ± 0.07 , P value = .062). Thus, we found a significant interaction between the effects of age and the parameter considered (FA versus volume) for the left (P value = .017) and a marginally significant one for the right (P value = .072) inferior fronto-occipital fascicles.

The FA of the arcuate part of the right superior longitudinal fasciculus (β standardized = 0.15 ± 0.06 , P value = .042) increases with age as well as the volume of this fascicle (β standardized = 0.17 ± 0.10 , P value = .11); thus, no interaction ($P = .5$) between the effect of age on FA and fascicles volume was found. An inspection of the evolution of the FA and volume of each WM fascicle also suggested different patterns of maturation processes according to the fasciculus (Fig 4).

DISCUSSION

After 8 years of age, the age at which the total telencephalon volume reaches a plateau, we found a global increase of FA of the WM fascicles with age without an associated increase in the volume of the WM fascicles. The evolution of the FA and volume of each WM fascicle revealed differences in the pattern of maturation processes of fascicles. For the right and left inferior fronto-occipital fascicles, the FA increased in correlation to age, and no correlation was found between age and fascicle volume. However, both the FA and volume of the arcuate part of the superior right longitudinal fasciculus were found to increase with age. Altogether, one could speculate that the increase in FA after

Effect of age on WM fascicle FA and volume, and test for difference in slope between the effect of age on WM fascicle FA and the effect of age on WM fascicle volume, in the subsamples of participants older than 8 years of age

	Effect of Age on WM Fascicle FA			Effect of Age on WM Fascicle Volume			Interaction between the Effect of Age on WM Fascicle FA and WM Fascicle Volume
	β	SD	P Value	β	SD	P Value	P Value
F1, corpus callosum	0.05	0.06	.447	−0.01	0.09	.901	.770
F2, right cingulum	0.02	0.08	.822	0.02	0.12	.847	.734
F3, left cingulum	0.03	0.09	.736	−0.10	0.11	.396	.459
F4, superior longitudinal fasciculus, right anterior part	0.03	0.08	.718	0.19	0.09	.060	.175
F5, superior longitudinal fasciculus, left anterior part	0.07	0.11	.514	0.01	0.13	.925	.852
F6, superior longitudinal fasciculus, right arcuate part	0.15 ^a	0.06 ^a	.042 ^a	0.17	0.10	.111	.506
F7, superior longitudinal fasciculus, left arcuate part	0.10	0.06	.142	0.01	0.07	.860	.308
F8, superior longitudinal fasciculus, right posterior part	0.01	0.07	.868	−0.13	0.14	.360	.434
F9, superior longitudinal fasciculus, left posterior part	0.02 ^a	0.09 ^a	.842 ^a	−0.22	0.12	.109	.547
F10, right inferior fronto-occipital fasciculus	0.13	0.05	.043	−0.10	0.09	.296	.072
F11, left inferior fronto-occipital fasciculus	0.14	0.07	.083	−0.16	0.07	.062	.017
F12, right inferior longitudinal fasciculus	0.06	0.08	.480	0.09	0.12	.471	.802
F13, left inferior longitudinal fasciculus	0.01	0.10	.951	0.01	0.10	.900	.983
F14, right uncinate fasciculus	0.00	0.07	.963	0.06	0.09	.533	.521
F15, left uncinate fasciculus	−0.03	0.09	.731	−0.06	0.07	.431	.641

^a P value < .05, without correction for multiple testing.

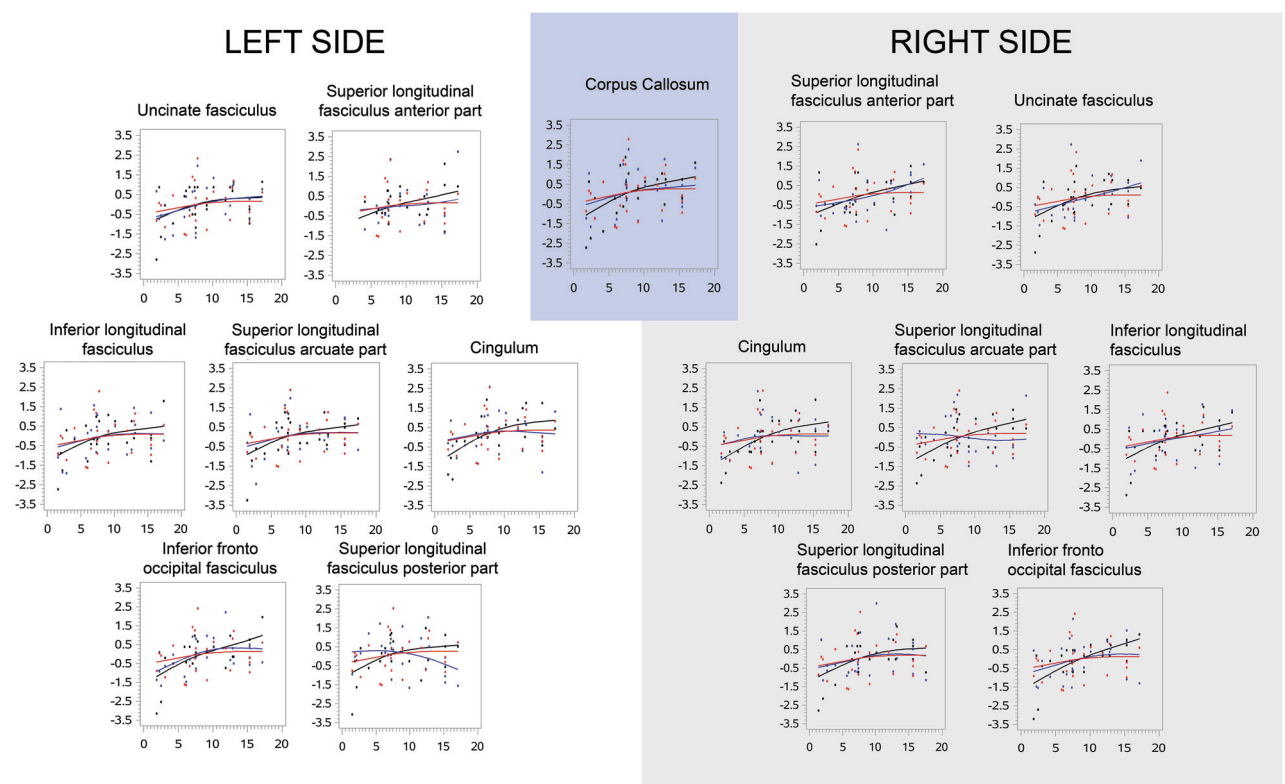

FIG 4. Lowess smoothing curve for each WM bundle with a bandwidth of 0.8. Standardized. Black indicates mean WM bundle FA; red, mean telencephalon volume; blue, mean WM bundle volume.

8 years of age may not be the consequence of an increase in the volume of the fascicles but rather the consequence of other processes, such as myelination. Our methodologic approach allowed us to better understand the development of the WM fascicles from infancy to adulthood, even though our analyses were based on a small sample ($n = 25$).

Methodologic Implications

FA is described as the most sensitive marker for evaluating changes in the organization of different fascicles.^{17,28} To assess the evolution of FA with age, we used the already published original quantification approach, which quantifies the 3D-tracked fascicles, rather than the conventional ROI approach.¹⁷ Although

few references concerning the evolution of the anisotropy fraction for the whole WM bundle are available, some publications consider that the average value of the FA of the whole bundle should be preferred. Indeed FA SDs in the fascicles across infants were smaller with the tract approach than with the ROI approach.¹⁷ It should be kept in mind that maturation differs along the same bundle since the myelination progresses in the direction of the conduction of the action potential.^{17,29} The approach of using the average value of the FA in whole fascicles is therefore questionable.¹⁷ We preferred to use a manual method for generating the tractograms of the fascicles of each patient. Although automatic methods using atlases are more commonly used because they save time, they can induce a bias in the measurement of FA with values 20 (per cent) lower than the average values calculated by the manual method.³⁰

Increases in FA Values Are Not Only Due to the Bundle Growth

Once the white matter is organized into a network of fibers, the connections become progressively functionally mature due to the myelination, which improves the conduction of the action potential.^{2,5,29} Myelination (deposit of myelin around the axons) constitutes the last stage of the development of the WM, which covers the period from the second part of pregnancy to the end of adolescence.^{2,31-38} It occurs earlier and faster under the following conditions: 1) in proximal pathways rather than in distal ones, 2) in sensory pathways (somatosensory, vision, auditory) rather than in motor ones, 3) in projection fibers rather than in associative ones, 4) in central regions rather than in polar ones, and 5) in the occipital pole rather than in the posterior parietal WM and the temporal and frontal poles.² This asynchrony in the maturation sequence is supposed to depend on the hierarchy of connections between cortical areas: The early maturation of receptive sensory areas (responsible for low-level processing) would enable a stabilization of the information used by integrative areas (involved in high-level processing), which develops later on.^{2,36}

Regarding the evolution of the FA and the volume of all the fascicles as well as the evolution of the volume of the telencephalon (gray and white matter) in our study, we found an increase in FA and volume with age. However, there is a slowdown in the volume growth of the fascicles at 8 years of age, which corresponds to a slowdown in volume growth of the telencephalon. It can then be assumed that the increase in FA of some fascicles after 8 years of age is not the consequence of an increase in the volume of the fascicles but probably the consequence of the myelination. Such discrepancy may be explained by the necessity to maintain similar latencies between brain regions since myelination compensates the delay of latencies caused by brain growth.^{2,37} In the visual system, for example, the latency of the first positive wave of response to a stimulus reaches the adult latency (100 ms) at around 4 postnatal months, whereas the distance between the retina and the calcarine fissures still increases by around 6 cm until adulthood.^{2,37}

DTI studies and a postmortem series have shown that myelination increases, respectively, earlier in projection fibers than in associative fibers during childhood,^{2,38} and earlier in

commissural and projection fibers than in the associative fibers, just as it begins earlier in the occipital and temporal regions than in the frontal regions,³³ in agreement with our results on associative fascicles and a single commissural bundle.

The results of the present study must be interpreted with caution given the small sample. In particular, analyses aiming to determine the effect of age on each WM fascicle FA and volume and those testing the difference in slope between the effect of age on WM fascicle FA and the effect of age on WM fascicle volume were largely underpowered. Further studies conducted on larger samples are warranted to examine more closely the different patterns of maturation processes according to the fasciculus.

CONCLUSIONS

After 8 years, the age at which the total volume of the telencephalon does not increase any longer, we observed an overall increase in the FA of the WM fascicles but not of their volume. The evolution of the FA and the volume of each fascicle follows a maturation process specific to each fascicle. For right and left inferior fronto-occipital fascicles, our analyses indicated an increase in FA with age but not an increase in volume with age. However, the FA and volume of the arcuate part of the superior right longitudinal fasciculus increased with age. Together, these results show that in some fascicles, the augmentation of the FA after 8 years of age may not be the consequence of an increase in the volume of the fascicles but rather the consequence of other processes, such as myelination. Our methodologic approach allows us to shed new light on the development of the WM fascicles between infancy and adulthood, even if our analyses concerned small samples.

REFERENCES

1. Geng X, Gouttard S, Sharma A, et al. **Quantitative tract-based white matter development from birth to age 2 years.** *Neuroimage* 2012; 61:542–57 [CrossRef Medline](#)
2. Dubois J, Dehaene-Lambertz G, Kulikova S, et al. **The early development of brain white matter: a review of imaging studies in fetuses, newborns and infants.** *Neuroscience* 2014;276:48–71 [CrossRef Medline](#)
3. Huttenlocher PR, Bonnier C. **Effects of changes in the periphery on development of the corticospinal motor system in the rat.** *Brain Res Dev Brain Res* 1991;60:253–60 [CrossRef Medline](#)
4. Paus T, Collins DL, Evans AC, et al. **Maturation of white matter in the human brain: a review of magnetic resonance studies.** *Brain Res Bull* 2001;54:255–66 [CrossRef Medline](#)
5. Baumann N, Pham-Dinh D. **Biology of oligodendrocyte and myelin in the mammalian central nervous system.** *Physiol Rev* 2001;81: 871–927 [CrossRef Medline](#)
6. van der Knaap MS, Valk J, Bakker CJ, et al. **Myelination as an expression of the functional maturity of the brain.** *Dev Med Child Neurol* 1991;33:849–57 [CrossRef Medline](#)
7. Hermoye L, Saint-Martin C, Cosnard G, et al. **Pediatric diffusion tensor imaging: normal database and observation of the white matter maturation in early childhood.** *Neuroimage* 2006;29:493–504 [CrossRef Medline](#)
8. Neil JJ, Shiran SI, McKinstry RC, et al. **Normal brain in human newborns: apparent diffusion coefficient and diffusion anisotropy measured by using diffusion tensor MR imaging.** *Radiology* 1998; 209:57–66 [CrossRef Medline](#)

9. Hüppi PS, Warfield S, Kikinis R, et al. **Quantitative magnetic resonance imaging of brain development in premature and mature newborns.** *Ann Neurol* 1998;43:224–35 [CrossRef Medline](#)
10. Beaulieu C. **The basis of anisotropic water diffusion in the nervous system: a technical review.** *NMR Biomed* 2002;15:435–55 [CrossRef Medline](#)
11. Wimberger DM, Roberts TP, Barkovich AJ, et al. **Identification of “premyelination” by diffusion-weighted MRI.** *J Comput Assist Tomogr* 1995;19:28–33 [CrossRef Medline](#)
12. Groeschel S, Vollmer B, King MD, et al. **Developmental changes in cerebral grey and white matter volume from infancy to adulthood.** *Int J Dev Neurosci* 2010;28:481–89 [CrossRef Medline](#)
13. Matsuzawa J, Matsui M, Konishi T, et al. **Age-related volumetric changes of brain gray and white matter in healthy infants and children.** *Cereb Cortex* 2001;11:335–42 [CrossRef Medline](#)
14. Hasan KM, Iftikhar A, Kamali A, et al. **Development and aging of the healthy human brain uncinate fasciculus across the lifespan using diffusion tensor tractography.** *Brain Res* 2009;1276:67–76 [CrossRef Medline](#)
15. Wakana S, Caprihan A, Panzenboeck MM, et al. **Reproducibility of quantitative tractography methods applied to cerebral white matter.** *Neuroimage* 2007;36:630–44 [CrossRef Medline](#)
16. Malykhin N, Concha L, Seres P, et al. **Diffusion tensor imaging tractography and reliability analysis for limbic and paralimbic white matter tracts.** *Psychiatry Res* 2008;164:132–42 [CrossRef Medline](#)
17. Dubois J, Hertz-Pannier L, Dehaene-Lambertz G, et al. **Assessment of the early organization and maturation of infants’ cerebral white matter fiber bundles: a feasibility study using quantitative diffusion tensor imaging and tractography.** *Neuroimage* 2006;30:1121–32 [CrossRef Medline](#)
18. Vassal F, Schneider F, Boutet C, et al. **Combined DTI tractography and functional MRI study of the language connectome in healthy volunteers: extensive mapping of white matter fascicles and cortical activations.** *PLoS One* 2016;11:e0152614 [CrossRef Medline](#)
19. Mori S, van Zijl P. **Fiber tracking: principles and strategies: a technical review.** *NMR Biomed* 2002;15:468–80 [CrossRef Medline](#)
20. Lazar M, Weinstein DM, Tsuruda JS, et al. **White matter tractography using diffusion tensor deflection.** *Hum Brain Mapp* 2003;18:306–21 [CrossRef Medline](#)
21. Oishi K, Zilles K, Amunts K, et al. **Human brain white matter atlas: identification and assignment of common anatomical structures in superficial white matter.** *Neuroimage* 2008;43:447–57 [CrossRef Medline](#)
22. Lemaire JJ, Frew AJ, McArthur D, et al. **White matter connectivity of human hypothalamus.** *Brain Res* 2011;1371:43–64 [CrossRef Medline](#)
23. Wakana S, Jiang H, Nagae-Poetscher LM, et al. **Fiber tract-based atlas of human white matter anatomy.** *Radiology* 2004;230:77–87 [CrossRef Medline](#)
24. Niogi SN, Mukherjee P, Ghajar J, et al. **Extent of microstructural white matter injury in postconcussive syndrome correlates with impaired cognitive reaction time: a 3T diffusion tensor imaging study of mild traumatic brain injury.** *AJNR Am J Neuroradiol* 2008;29:967–73 [CrossRef Medline](#)
25. Catani M, Thiebaut de Schotten M. **A diffusion tensor imaging tractography atlas for virtual in vivo dissections.** *Cortex* 2008;44:1105–32 [CrossRef Medline](#)
26. Catani M, Howard RJ, Pajevic S, et al. **Virtual in vivo interactive dissection of white matter fasciculi in the human brain.** *Neuroimage* 2002;17:77–94 [CrossRef Medline](#)
27. Thiebaut de Schotten M, Ffytche DH, Bizzi A, et al. **Atlasing location, asymmetry and inter-subject variability of white matter tracts in the human brain with MR diffusion tractography.** *Neuroimage* 2011;54:49–59 [CrossRef Medline](#)
28. Partridge SC, Mukherjee P, Berman JI, et al. **Tractography-based quantitation of diffusion tensor imaging parameters in white matter tracts of preterm newborns.** *J Magn Reson Imaging* 2005;22:467–74 [CrossRef Medline](#)
29. van der Knaap MS, Valk J. **MR imaging of the various stages of normal myelination during the first year of life.** *Neuroradiology* 1990;31:459–70 [CrossRef Medline](#)
30. Gouttard S, Goodlett CB, Kubicki M, et al. **Measures for validation of DTI tractography.** *Proc SPIE Int Soc Opt Eng* 2012;8314:8314 [CrossRef Medline](#)
31. Prayer D, Prayer L. **Diffusion-weighted magnetic resonance imaging of cerebral white matter development.** *Eur J Radiol* 2003;45:235–43 [CrossRef Medline](#)
32. Friede RL. **Control of myelin formation by axon caliber (with a model of the control mechanism).** *J Comp Neurol* 1972;144:233–52 [CrossRef Medline](#)
33. Brody BA, Kinney HC, Kloman AS, et al. **Sequence of central nervous system myelination in human infancy, I: an autopsy study of myelination.** *J Neuropathol Exp Neurol* 1987;46:283–301 [CrossRef Medline](#)
34. Kinney HC, Brody BA, Kloman AS, et al. **Sequence of central nervous system myelination in human infancy, II: patterns of myelination in autopsied infants.** *J Neuropathol Exp Neurol* 1988;47:217–34 [CrossRef Medline](#)
35. Yakovlev PI. **Morphological criteria of growth and maturation of the nervous system in man.** *Res Publ Assoc Res Nerv Ment Dis* 1962;39:3–46 [Medline](#)
36. Guillery RW. **Is postnatal neocortical maturation hierarchical?.** *Trends Neurosci* 2005;28:512–17 [CrossRef Medline](#)
37. Salami M, Itami C, Tsumoto T, et al. **Change of conduction velocity by regional myelination yields constant latency irrespective of distance between thalamus and cortex.** *Proc Natl Acad Sci U S A* 2003;100:6174–79 [CrossRef Medline](#)
38. Lancaster JL, Andrews T, Hardies LJ, et al. **Three-pool model of white matter.** *J Magn Reson Imaging* 2003;17:1–10 [CrossRef Medline](#)