



Get Clarity On Generics

Cost-Effective CT & MRI Contrast Agents



FRESENIUS
KABI

WATCH VIDEO

AJNR

Acute Identification of Cranial Burst Fracture: Comparison between CT and MR Imaging Findings

Thomas S. Ellis, L. Gilbert Vezina and David J. Donahue

AJNR Am J Neuroradiol 2000, 21 (4) 795-801

<http://www.ajnr.org/content/21/4/795>

This information is current as
of August 17, 2025.

Acute Identification of Cranial Burst Fracture: Comparison between CT and MR Imaging Findings

Thomas S. Ellis, L. Gilbert Vezina, and David J. Donahue

BACKGROUND AND PURPOSE: Scalp swelling associated with cranial burst fracture, a widely diastatic skull fracture of infants associated with dural laceration and acute cerebral extrusion, may be confused with that of a simple subgaleal hematoma. Both conditions can also be associated with hemorrhagic shock. We sought to improve the early evaluation of infants believed to have sustained cranial burst fracture by including MR imaging, since this study clearly delineates the dural-cortical interface, the site of injury.

METHODS: Seven infants aged 1 through 11 months who sustained cranial burst fractures, all initially imaged with skull radiography and CT, were studied or treated from 1992 through 1996. MR imaging was obtained after resuscitation and stabilization.

RESULTS: Surgery or autopsy confirmed MR findings (dural laceration and extracalvarial cerebral tissue) in all seven infants.

CONCLUSION: MR imaging allows early diagnosis of skull fracture associated with acute cerebral extrusion.

Cranial burst fracture, a severe head injury unique to infants, consists of a widely diastatic (> 4 mm) skull fracture associated with acute extracranial cerebral herniation beneath unbroken scalp. At the time of injury or shortly thereafter, these infants often present with seizures, contralateral hemiparesis, a Glasgow Coma Scale (GCS) score of 10 or less, and hemorrhagic shock (1). When scalp swelling associated with cranial burst fracture is attributed to a simple skull fracture and overlying subgaleal hematoma, another condition sometimes accompanied by seizures, lethargy, respiratory failure, and hemorrhagic shock (2), the correct diagnosis is delayed. Weeks to years later, persisting scalp swelling invites further scrutiny after the cranial burst fracture has become a “growing skull fracture” with ongoing neurologic insult, enlarging calvarial and dural defects, and adherence of injured cortex to adjacent skull and overlying soft tissues (3–5).

Because prompt repair of burst fractures may prevent further brain dehiscence and ongoing neurologic injury, acute neuroimaging should delineate the injury: dural laceration and extrusion of cerebral cortex. Although skull radiographs obtained

shortly after injury usually show fractures measuring at least 4 mm in width (1, 6–15), and CT may display extruded cortex associated with a diastatic fracture and overlying soft-tissue swelling, skull radiographs can be misleading (13), and CT studies may not always differentiate herniated cortex from scalp edema or subgaleal hematoma. Moreover, it is the presence of dural laceration, poorly delineated on CT scans, that determines whether a diastatic fracture will become a growing skull fracture (3). Descriptions of the MR appearance of growing skull fracture exist, but not in the context of prevention (16–19).

Methods

Seven infants aged 1 to 17 months (five girls and two boys; average age, 4.1 months) with cranial burst fracture were treated or studied from January 1992 through January 1996 (Table). One was involved in a motor vehicle accident, one fell two stories, and five suffered unwitnessed or nonaccidental trauma. All presented with marked scalp swelling and a GCS score of 10 or less. Four manifested clinical seizure activity and five a contralateral hemiparesis (Table).

All seven infants were examined with skull radiography and CT within hours of presentation. Anteroposterior and lateral skull radiographs revealed fractures 5 to 15 mm wide (Fig 1A). MR imaging was performed within 5 days of injury. Multiplanar unenhanced MR studies, consisting of T1-weighted (400–600/20 [TR/TE]) and T2-weighted (2500–3000/80–120) sequences, were obtained with a 1.5-T Signa magnet.

Results

CT scans always showed marked soft-tissue swelling over the fracture. Underlying cortical con-

Received April 1, 1999; accepted after revision October 19.

From the Departments of Neurosurgery (T.S.E., D.J.D.) and Radiology (L.G.V.), Children's National Medical Center, The George Washington University Medical Center, Washington, DC.

Address reprint requests to David J. Donahue, MD, 800 8th Ave, Suite 220, Fort Worth, TX 76104.

© American Society of Neuroradiology

Clinical data, imaging characteristics, and anatomic findings in seven infants with cranial burst fracture

Patient No.	Age (mo)/Sex	Injury	CT Findings	MR Imaging Findings	Anatomic Findings	Hemiparesis/Seizures
1	2/F	NT	Slightly depressed diastatic skull fracture with underlying cortical contusion; subgaleal mass of high attenuation	Dural defect traversed by cerebral tissue and clot, large mixed-signal subgaleal density	Dural and cortical laceration, incarceration of cortex within dural defect	Yes/No
2	1/M	NT	Nondepressed mildly diastatic skull fracture with underlying focal hemorrhagic cortical contusion, minimal mass effect, subgaleal swelling of intermediate attenuation	Cortex and cortical vessel traversing dural and cranial defect into subgaleal space	Dural and cortical laceration with incarceration	No/No
3	2/F	NT	Widely diastatic fracture traversed by soft-tissue density continuous with that seen within the subgaleal space	Wide dural and calvarial defects traversed by cerebral tissue, discontinuity of overlying gray matter	8-cm dural laceration filled with herniated cerebrum, 4-cm-long fracture of cortical surface	Yes/Yes
4	2/F	NT	Posterior parietal diastatic slightly depressed fracture with underlying focal hemorrhagic cortical contusion	Paramedian herniation of posterior parietal cortex, sparing of superior sagittal sinus	6–8 cm laceration parallel to and sparing superior sagittal sinus, herniated and burst cortex	Yes/Yes
5	1/M	NT	Posterior parietal diastatic fracture with underlying focal hemorrhagic contusion	Dural defect lateral to superior sagittal sinus traversed by cortex	6-cm laceration parallel to but sparing superior sagittal sinus	Yes/Yes
6	4/F	MVA	Bilateral paramedian hemorrhagic cortical contusion parallel to superior sagittal sinus	Bilateral dural tears along sagittal midline traversed by extruded cerebral tissue	Massive dural and cortical lacerations, avulsion of paramedian bridging veins from superior sagittal sinus (autopsy)	Data not obtainable
7	17/F	Fall	Mildly diastatic skull fracture with underlying focal superficial hemorrhagic contusion	Posterior edge of fracture seen to be driven into cerebral cortex	4-cm dural and cortical laceration	Yes/Yes

Note.—MVA, indicates motor vehicle accident; NT, nonaccidental trauma; fall, two stories.

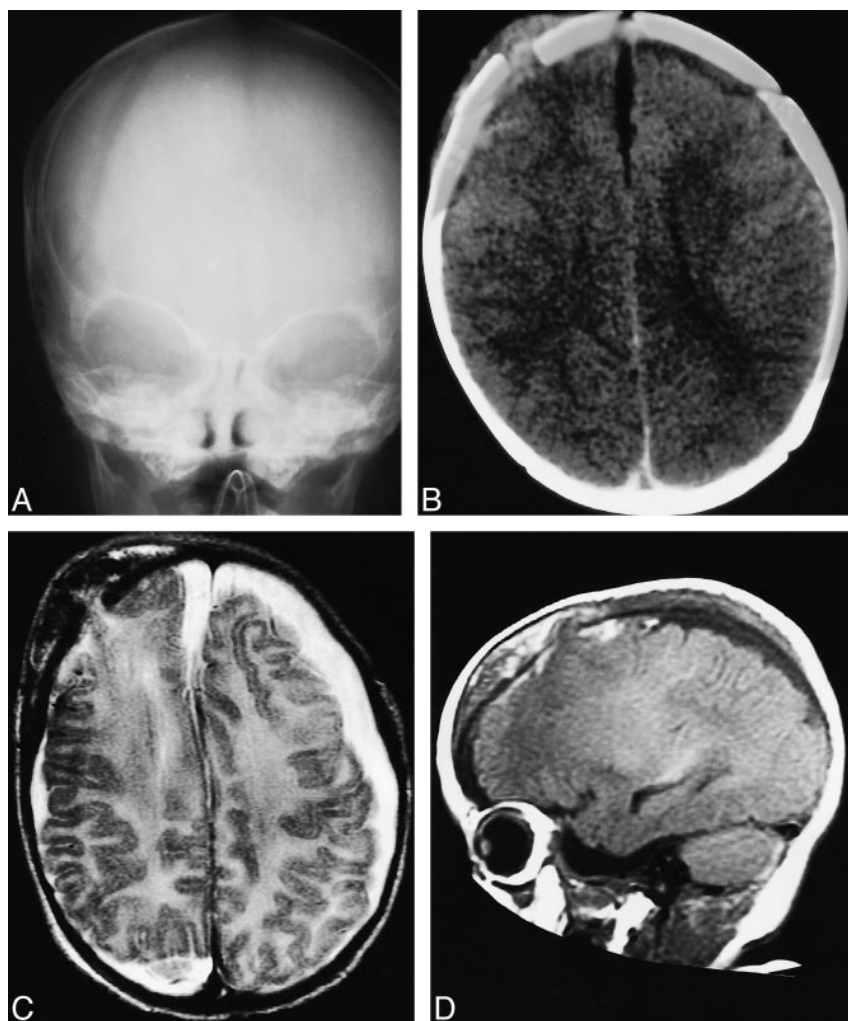

FIG 1. Patient 1.

A, Skull radiograph 4 hours after injury shows a widely diastatic right frontal skull fracture.

B, CT scan of acute cranial burst fracture 4 hours after injury shows hemorrhagic contusion beneath the fracture, overlying scalp swelling, and moderate eversion of fracture edges.

C and D, Axial T2-weighted (3000/100/1) (C) and sagittal T1-weighted (549/20) (D) MR images 15 hours after injury show acute transcalvarial brain herniation. Brain parenchyma is clearly differentiated from scalp soft tissue and hematoma. Note associated convexity and interhemispheric subdural hematoma and cortical contusions.

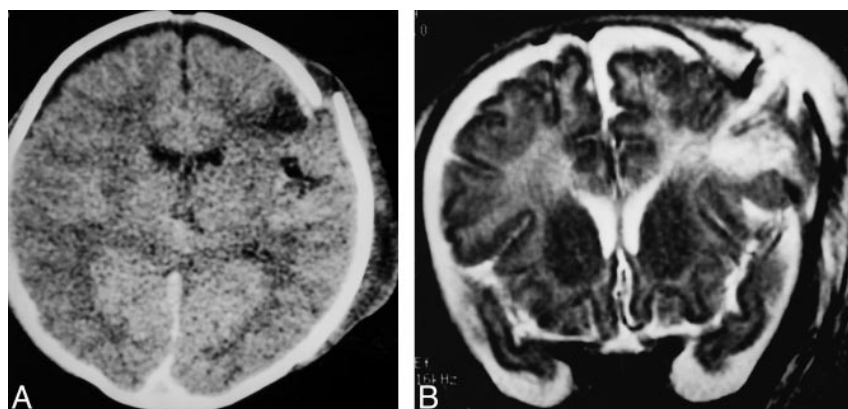

FIG 2. Patient 3.

A, Axial CT scan 3 hours after injury shows diastatic fracture with everted fracture edge and marked scalp swelling. Underlying subdural and subarachnoid hemorrhage and small cortical contusion are present.

B, Coronal T2-weighted (3500/108/1) MR image 36 hours after injury reveals extent of cerebral herniation and dural defect. Note high signal intensity of both intracranial and extracranial brain tissue.

tusion or hemorrhage was present in six infants, usually beneath the fracture, one edge of which was mildly depressed. Associated subdural, subarachnoid, or intraparenchymal hemorrhage was common (Figs 1B, 2A, and 3A). Ventricular displacement *toward* the fracture, suggesting cerebral extrusion, was noted in two infants, one of whom died. A contralateral subdural hematoma was present in the surviving infant.

MR imaging revealed dural defects and cerebral herniation, confirmed at surgery in all six infants who underwent surgery, and at autopsy in one. T1-weighted images typically showed edematous, mixed-signal hemorrhagic cortex traversing dural and calvarial defects. T2-weighted studies revealed the extent of underlying white matter edema (Figs 1C, 2B, and 3B). Proton density-weighted studies showed herniated cortical vessels especially well.

FIG 3. Patient 6.

A, CT scan of fatal cranial burst fracture 2 hours after injury shows diastasis of coronal suture, bifrontal cortical contusions, and marked, high-density scalp swelling.

B, Coronal T2-weighted (3000/108/1) MR image 12 hours after injury reveals transdural herniation of hemorrhagic brain and cortical vessels with underlying cortical contusions.



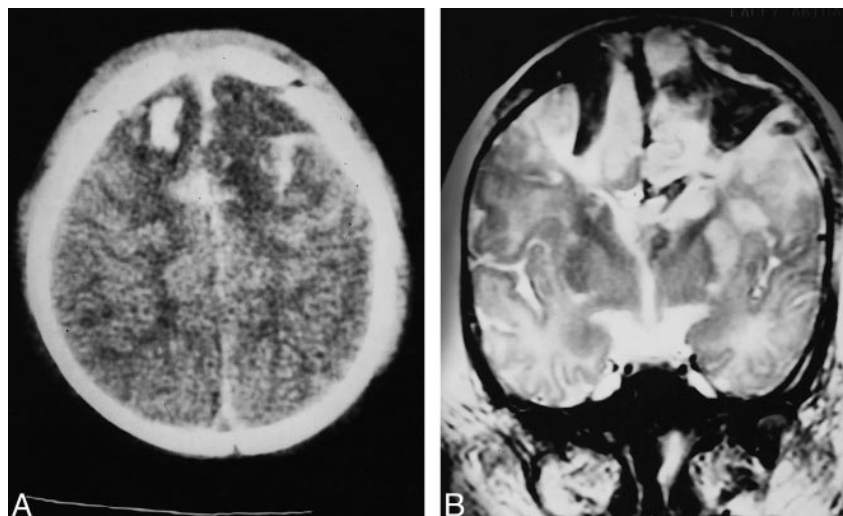

Coronal and sagittal images clearly delineated vertex disorders. Although illustrating cortical contusion beneath the fractures in virtually every patient, CT scans neither differentiated herniated cortex from scalp or subgaleal hematoma nor showed dural tears; ipsilateral ventricular displacement suggested these conditions in two children.

Surgery was delayed until hemodynamic stability and control of intracranial pressure were assured: 1 to 15 days after injury (average, 6.4 days). Herniated cortex is separated from the dural edges, skull, and surrounding soft tissue, allowing primary closure of dural and calvarial defects (Fig 4). One infant requiring urgent evacuation of an expanding intracerebral hematoma underwent repair of the cranial burst fracture on the day of injury. Another, presenting with hemodynamic instability requiring resuscitation en route to the hospital, hematocrit of 5%, and disseminated intravascular coagulopathy, died within 48 hours of hospital admission.

Discussion

Cranial burst fracture (1) is a widely diastatic skull fracture associated with dural laceration and extrusion of cerebral tissue outside the calvaria beneath an unbroken scalp. Prompt reduction of the cerebral hernia followed by dural repair prevents a growing skull fracture (3, 5–8, 10, 14, 15, 20–23). Diagnostic strategies have ranged from serial physical examinations in search of an enlarging skull mass to neuroimaging, including plain radiography (7), cerebral arteriography (14, 15), CT (17, 21, 22), color Doppler sonography (24), and MR imaging (25).

Although the overlying scalp usually remains unbroken (10), crushing forces causing significant skull deformation may tear or burst adherent dura mater and extrude cerebral cortex (3, 10, 26, 27). The mechanism of injury appears analogous to the “nutcracker” injury sustained by infants suffering air bag–related trauma (28). Elevated intracranial pressure resulting from cerebral swelling, hemor-

rhage, or hydrocephalus in the presence of a dural tear can also facilitate cerebral dehiscence.

Growing skull fractures can develop when dural and arachnoid tears remain unrepaired (27, 29, 30). Goldstein et al (30) demonstrated chronic cerebral herniation into craniectomy defects in experimental animals, and noted that an associated dural defect could prevent or delay fracture healing. Cranial and dural defects associated with arachnoid tears enlarged with or without surgically induced focal brain injury or ventricular disruption (29, 30). Stein and Tenner (14, 15) considered herniated cerebral tissue within the fracture defect the defining feature of growing skull fracture. Lende and Erickson (10) noted that a “dural defect . . . appears to be a requisite for enlargement of the fracture,” and described underlying cortical injury, often clinically manifested by contralateral hemiparesis and seizures. These authors acknowledged that cerebral swelling might enlarge the defect. Likewise, Penfield (31) proposed that the interposition of cortical tissue between fracture edges accounts for fracture growth. Expanding calvarial defects not associated with underlying cortical injury in patients reoperated for craniostomies have been reported and are believed to be the result of unrecognized dural tears sustained during the initial operation (32, 33). Such controlled injuries are not analogous to the massive trauma sustained by our patients.

Neuropathologic findings associated with growing skull fractures may simply represent the static aftermath of severe traumatic brain injury (9). Cerebral changes associated with some growing skull fractures, however, could represent secondary changes arising in the wake of untreated cerebral extrusion (20, 22, 27, 31). Stein and Tenner (14, 15) stated that cortical ischemia (suggested by slow flow at angiography) might cause ongoing neurologic injury in patients suffering cortical herniation associated with their diastatic fractures. Roy et al (27), noting areas of acute and chronic cortical necrosis associated with growing skull fractures long

after injury, stated that, "varying degrees of brain damage continue to occur in the area of the main defect and at its edges long after the incidence of the trauma," and that, "in addition to the damage including laceration of the brain at the time of initial injury, further damage to these structures continues to occur" as evidenced by "the accumulation of compound granular corpuscles and foci of reactive astrocytic cell proliferation." Consequences of such ongoing injury may transcend local effects. Cytokine production by reactive astrocytes and mononuclear phagocytes occurs months after experimental head injury and may play a role in posttraumatic cerebral degeneration (34).

Ramamurthi and Kalyanaraman (35) questioned the need for repair of growing skull fractures in older patients, yet two of their four subjects manifested progressive neurologic deficits throughout the observation period. Roy et al (27) and Tandon et al (22) reported 60 patients with growing skull fractures, most presenting months to years after injury, two thirds suffering hemiparesis, and nearly one half seizures. More than 10% had progressive neurologic deficits. Others have documented such deterioration (8, 35–37), possibly due to ongoing cerebral damage after the initial injury analogous to that seen in the "syndrome of the trephined" (20, 22, 27, 37). Development of a posttraumatic pseudoaneurysm adjacent to an untreated growing fracture has been reported (12).

Enlargement of cranial defects and cerebral adhesion to overlying scalp unnecessarily complicate repair. Cortical parasitization of scalp vessels occurs as herniated cortex adheres to adjacent tissues (27). Figure 5 shows the operative findings of a cranial burst fracture left untreated for 6 months.

Other injuries must not be confused with cranial burst fracture. Sekhar and Scarff (13) reported two infants with "pseudogrowing skull fractures" after a relatively trivial injury, unaccompanied by neurologic deficit, who never displayed clinical evidence of increased intracranial pressure. These initially minimally diastatic (2-mm wide) fractures had enlarged 2 to 3 mm 3 to 6 weeks later, but went on to heal spontaneously by 18 to 23 weeks.

Blunt impact to an infant's head sufficient to fracture skull and tear or burst dura may be associated with meager clinical findings at the time of injury. Scalp swelling and anemia (26) may be attributed to subgaleal hematoma and soft-tissue swelling alone (1, 3–15, 17, 18, 20–23, 26, 27, 29, 32, 35, 38–44). A close look at the history (severe trauma) and careful physical examination (enlarging scalp mass) may identify growing skull fractures as early as 4 weeks after injury (8, 17, 29, 30), but alone cannot establish the presence of cranial burst fracture soon after the event.

Cerebral angiography aside (15), imaging techniques have elucidated cerebral herniation well after the fact. Although acute skull radiographs do show fracture diastasis exceeding 4 mm, Goldstein et al (30) showed experimentally that bony rarefac-

tion, evidence that dural laceration with dehiscence of brain or meninges or both have occurred, is not identifiable until 6 weeks later. Lye et al (36) used CT to demonstrate subgaleal CSF and soft tissue, presumably herniated cortex, overlying a growing fracture 8 weeks after injury in a patient with a clinically obvious growing skull fracture associated with a fluctuant scalp mass despite a reportedly normal CT study obtained 2 weeks after injury. Nalls et al (21) identified cerebral herniation in a 12-month-old child from unenhanced and enhanced CT studies obtained 10 months after injury, when the nature of the cranial defect was already clinically apparent. Other published reports of CT findings in growing skull fractures are limited to fracture characteristics months to years after injury (22, 38, 45).

Although it remains the preferred imaging technique for acute head injury, CT can fail to show the severity of craniocerebral trauma (42, 46, 47). Inappropriate algorithms, artifacts, and partial volume averaging may obscure injuries located near the vertex or skull base. Unequivocal demonstration of cranial burst fracture on initial CT studies represents the exception. The CT appearance may be deceptively benign, because the fracture margins do not appear greatly depressed and the cortical contusion beneath the fracture may appear trivial (48) (Fig 2A). Although a dedicated pediatric head algorithm optimizes CT detection of acute superficial contusions and focal subarachnoid hemorrhage (findings present in the majority of infants with surgically confirmed cranial burst fracture), differentiating between scalp hematoma and cerebral extrusion by means of CT remains difficult. MR imaging delineates the interface between calvaria and intracranial tissues, the locus of injury in cranial burst fracture, revealing dural defects and acute cerebral extrusion through the calvaria, however subtle (Figs 1–3). Flow voids reveal extracranial cortical vessels. MR imaging surpasses CT in depicting associated intracranial injuries (ie, diffuse axonal injury, small superficial cerebral contusions, small extraaxial collections, primary brain stem injury, and subacute and chronic changes) ensuing after head injury (18, 42, 46, 47, 49). MR imaging defines the age of cerebral injury, an important consideration in cases of suspected nonaccidental trauma (50), a frequent cause of cranial burst fracture in our patients. MR imaging is considered the ideal study of nonaccidental head injury in infants (48, 49). Although Kelly et al (46), in their review of 100 patients with head injury undergoing both CT and MR imaging days to weeks after injury, stated that acute surgical management was not altered by the additional information garnered by MR studies, they acknowledged the latter's usefulness in the subacute or chronic head injury setting as well as in "selected patients." MR imaging is useful for the prompt identification of infants with cranial burst fracture (25), a condition requiring, in our opinion, timely surgical repair (25).



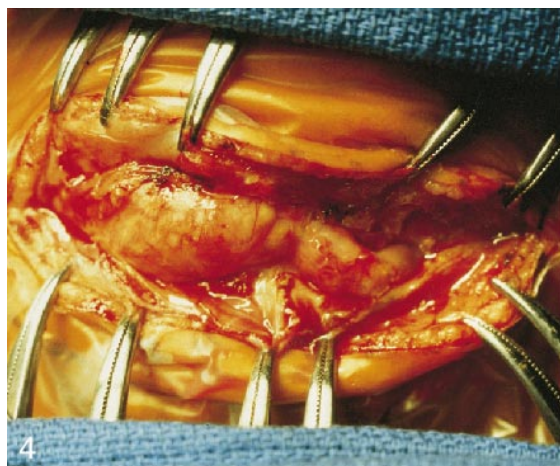

FIG 4. Intraoperative photograph of patient 1. The cerebral cortex is encountered in the subgaleal plane after scalp incision.

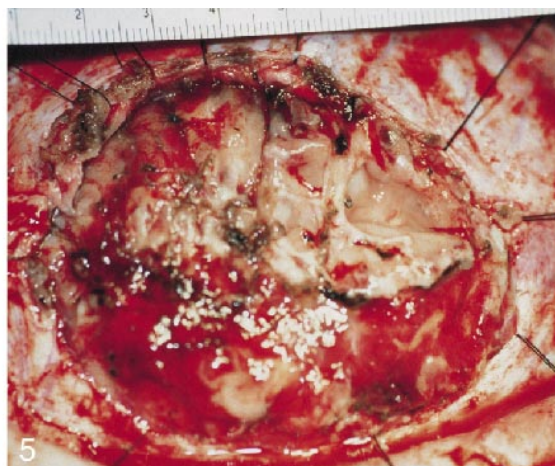

FIG 5. Operative appearance of growing skull fracture that remained untreated for 6 months after injury. A sizable defect has developed, necessitating large dural and split-thickness calvarial grafts. Acutely treated cranial burst fractures rarely require grafts of either skull or dura.

Conclusion

Cranial burst fracture, a widely diastatic skull fracture with acute cerebral extrusion into the subgaleal space, is a severe traumatic injury of infants. Weeks must pass before physical examination can differentiate a persisting or pulsatile scalp mass from resolving subgaleal hematoma. Skull radiographs confirm the condition only after chronic bony changes have occurred, and CT may not reveal the condition until it is already clinically evident (ie, after chronic neuropathologic and cicatricial changes have occurred). Identification and repair of cranial burst fracture before the chronic neuropathologic changes of growing fracture develop minimizes ongoing cerebral injury and facilitates safe repair. Because it differentiates brain parenchyma from adjacent soft-tissue hematoma and subcutaneous tissue, demonstrating the dural defect and acute subgaleal cerebral extrusion, MR imaging prospectively shows which injury (ie, cranial burst fracture) is likely to become a growing skull fracture, allowing timely repair of dural and calvarial defects after the patient is hemodynamically stable and acute cerebral edema has subsided.

Infants presenting with marked scalp swelling, a GCS score suggesting moderate-to-severe head injury, an acute skull fracture wider than 4 mm on radiographic examination or CT lateral digital radiographs, and subarachnoid or parenchymal blood seen beneath the fracture on CT scans should undergo MR examination after they are clinically stable to identify dural defects and cerebral dehiscence. Coexisting severe scalp swelling and suspected abuse (five of the seven infants reported herein sustained nonaccidental trauma) should also suggest cranial burst fracture. Reduction of herniated neural tissue, dural repair, and skull reconstruction are best performed after acute cerebral swelling has subsided but before cortical parasitization of scalp vessels and scarring have

occurred (1, 4, 11, 20, 27, 44). Identification of cranial burst fracture before the chronic neuropathologic changes of growing fracture develop facilitates safe repair and may minimize ongoing cerebral injury.

References

1. Donahue DJ, Sanford RA, Muhlbaier MS, Chaddock WM. **Cranial burst fracture in infants: acute recognition and management.** *Childs Nerv Syst* 1995;11:692-697
2. Amar AP, Levy ML, McComb JG. **Management of neonatal subgaleal hematomas (abstract).** In: *Congress of Neurological Surgeons 1997: Annual Meeting Program*. 1997:268-269
3. Hoffman HJ. **Editorial comment: enlarging skull fractures in children.** *Childs Nerv Syst* 1995;11:268
4. Shapiro K, Smith LP. **Special considerations for the pediatric age group.** In: Cooper PR, ed. *Head Injury*. 3rd ed. Baltimore: Williams & Wilkins;1993:427-457
5. Vas CJ, Winn JM. **Growing skull fractures.** *Dev Med Child Neurol* 1966;8:735-740
6. Addy DP. **Expanding skull fracture of childhood.** *Br Med J* 1973;4:338-339
7. Arseni C, Ciurea AV. **Clinotherapeutic aspects in the growing skull fracture: a review of the literature.** *Childs Brain* 1981;8:161-172
8. Haar FL. **Complication of linear skull fracture in young children.** *Am J Dis Child* 1975;129:1197-1200
9. Kingsley D, Till K, Hoare R. **Growing fractures of the skull.** *J Neurol Neurosurg Psychiatry* 1978;41:312-318
10. Lende RA, Erickson TC. **Growing skull fractures of childhood.** *J Neurosurg* 1961;18:479-489
11. Matson DD. **Leptomenigeal cyst.** In: Matson DD, ed. *Neurosurgery of Infancy and Childhood*. 2nd ed. Springfield: Charles C Thomas; 1969:304-311
12. Rothman L, Rose JS, Laster DW, Quencer R, Tenner M. **The spectrum of growing skull fracture in children.** *Pediatrics* 1976;57:26-31
13. Sekhar LN, Scarff TB. **Pseudogrowth in skull fractures of childhood.** *Neurosurgery* 1980;6:285-289
14. Stein BM, Tenner MS. **Enlargement of skull fracture in childhood due to cerebral herniation.** *Arch Neurol* 1972;26:137-143
15. Tenner MS, Stein BM. **Cerebral herniation in the growing fracture of the skull.** *Radiology* 1970;94:351-355
16. Hes R, de Jong THR, Paz y Geuze DH, Avezaat CJJ. **Rapid evolution of a growing skull fracture after vacuum extraction in case of fetal hydrocephalus.** *Pediatr Neurosurg* 1997;26:269-274
17. Johnson DL, Helman T. **Enlarging skull fractures in children.** *Childs Nerv Syst* 1995;11:265-268

18. Osborne AG. **Secondary effects of intracranial trauma.** *Neuroimaging Clin N Am* 1991;1:461-474
19. Muhonen MG, Piper JG, Menezes AH. **Pathogenesis and treatment of growing skull fractures.** *Surg Neurol* 1995;43:367-373
20. Eisenberg HM, Briner RP. **Late complications of head injury.** In: McLaurin RL, Schut L, Venes JL, Epstein F, eds. *Pediatric Neurosurgery: Surgery of the Developing Nervous System*. 2nd ed. Philadelphia: Saunders; 1989:290-297
21. Nalls G, Lightfoot J, Lee A, Blackwell L. **Leptomeningeal cyst: nonenhanced and enhanced computed tomography findings.** *Am J Emerg Med* 1990;8:34-35
22. Tandon PN, Banerji AK, Bhatia R, Goulatia RK. **Cranio-cerebral erosion (growing fracture of the skull in children), II: clinical and radiological observations.** *Acta Neurochir (Wien)* 1987;88:1-9
23. Thompson JB, Mason TH, Haines GL, Cassidy RJ. **Surgical management of diastatic linear skull fractures in infants.** *J Neurosurg* 1973;39:493-497
24. Yoshioka H, Sakoda K, Kohno H, Hada H, Kurisu K. **Usefulness of color Doppler sonography in a growing skull fracture: case report.** *J Trauma* 1997;42:144-146
25. Bruce D. **Untreated growing cranial fractures detected in late stage.** *Neurosurgery* 1998;43:76
26. Leestma JE, Kirkpatrick JB. **Neuropathology of child abuse.** In: Leestma JE, Kirkpatrick JB, eds. *Forensic Neuropathology*. New York: Raven; 1988:333-356
27. Roy S, Sarkar C, Tandon PN, Banerji AK. **Cranio-cerebral erosion (growing fracture of the skull in children), I: pathology.** *Acta Neurochir (Wien)* 1987;87:112-118
28. Marshall KW, Koch BL, Egelhoff JC. **Air bag-related deaths and serious injuries in children: injury patterns and imaging findings.** *AJNR Am J Neuroradiol* 1998;19:1599-1607
29. Goldstein FP, Rosenthal SAE, Garancis JC, Larson SJ, Brackett CE Jr. **Varieties of growing skull fractures in childhood.** *J Neurosurg* 1970;33:25-28
30. Goldstein F, Sakoda T, Kepes JJ, Davidson K, Brackett CE. **Enlarging skull fractures: an experimental study.** *J Neurosurg* 1967;27:541-550
31. Penfield W. **Some radiological features of traumatic lesions in the growing skull: discussion.** *Res Publ Ass Nerv Ment Dis* 1954;34:341-350
32. Winston K, Beatty RM, Fischer EG. **Consequences of dural defects acquired in infancy.** *J Neurosurg* 1983;59:839-846
33. Yamamoto M, Moore MH, Hanieh A. **Growing skull fracture after cranial vault reshaping in infancy.** *J Craniofac Surg* 1998;9:73-75
34. Holmin S, Soderlund J, Biberfeld P, Mathiesen T. **Intracerebral inflammation after human brain contusion.** *Neurosurgery* 1998;42:291-299
35. Ramamurthi B, Kalyanaraman S. **Rationale for surgery in growing fractures of the skull.** *J Neurosurg* 1970;32:427-430
36. Lye RH, Occleshaw JV, Dutton J. **Growing fracture of the skull and the role of computerized tomography.** *J Neurosurg* 1981;55:470-472
37. Kutlay M, Demircan N, Niyazi O, Basekim C. **Untreated growing cranial fractures detected in late stage.** *Neurosurgery* 1998;43:72-77
38. Ben Jelloun R, Hammami A, Boukthir S et al. **Skull fracture with progressive separation: apropos of a case.** *Ann Pediatr (Paris)* 1992;39:49-52
39. Caffey J. **Some radiological features of traumatic lesions in the growing skull.** *Res Publ Ass Nerv Ment Dis* 1954;34:341-350
40. Epstein JA, Epstein BA, Small M. **Subepicranial hydroma: a complication of head injuries in infants and children.** *J Pediatr* 1961;59:562
41. Pia HW, Tonniss W. **Die wachsende Schadel fracture des Kindesalters.** *Zentralbl Neurochir* 1953;13:1-23
42. Sklar EML, Quencer RM, Bowen BC, Altman N, Villanueva PA. **Magnetic resonance applications in cerebral injury.** *Radiol Clin North Am* 1992;30:353-366
43. Taveras JM, Ransohoff J. **Leptomeningeal cysts of the brain following trauma with erosion of the skull.** *J Neurosurg* 1953;10:233-241
44. Zins JE, Whitaker LA. **Membranous versus endochondral bone: implications for craniofacial reconstruction.** *Plast Reconstr Surg* 1983;72:778-784
45. Gupta SK, Reddy NM, Khosla VK, et al. **Growing skull fractures: a clinical study of 41 patients.** *Acta Neurochir (Wien)* 1997;139:928-932
46. Kelly AB, Zimmerman RD, Snow RB. **Head trauma: comparison of MR and CT—experience in 100 patients.** *AJNR Am J Neuroradiol* 1988;9:699-708
47. Gentry LR, Godersky JC, Thompson B. **MR imaging of head trauma: review of the distribution and radiopathologic features of traumatic lesions.** *AJNR Am J Neuroradiol* 1988;108:101-110
48. Mogbo KI, Slovis TL, Canady AI, Allasio DJ, Arfken CL. **Appropriate imaging in children with skull fractures and suspicion of abuse.** *Radiology* 1998;208:521-524
49. Kleinman PK. **Diagnostic imaging in infant abuse.** *AJR Am J Roentgenol* 1990;155:703-712
50. Karasawa H, Furuya H, Naito H, Sugiyama K, Ueno J, Kin H. **Acute hydrocephalus in posterior fossa injury.** *J Neurosurg* 1997;86:629-632