

Generic Contrast Agents

Our portfolio is growing to serve you better. Now you have a *choice*.



[VIEW CATALOG](#)

AJNR

This information is current as of May 10, 2025.

Reocclusion of Recanalized Arteries during Intra-arterial Thrombolysis for Acute Ischemic Stroke

Adnan I. Qureshi, Amir M. Siddiqui, Stanley H. Kim, Ricardo A. Hanel, Andrew R. Xavier, Jawad F. Kirmani, M. Fareed K. Suri, Alan S. Boullos and L. Nelson Hopkins

AJNR Am J Neuroradiol 2004, 25 (2) 322-328
<http://www.ajnr.org/content/25/2/322>

Reocclusion of Recanalized Arteries during Intra-arterial Thrombolysis for Acute Ischemic Stroke

Adnan I. Qureshi, Amir M. Siddiqui, Stanley H. Kim, Ricardo A. Hanel, Andrew R. Xavier, Jawad F. Kirmani, M. Fareed K. Suri, Alan S. Boulous, and L. Nelson Hopkins

BACKGROUND AND PURPOSE: Early reocclusion of recanalized arteries has been observed after thrombolysis for acute coronary occlusion and has been attributed to platelet activation after exposure to thrombolytic agents. We conducted a retrospective study to determine the rate of reocclusion during intra-arterial thrombolysis for acute ischemic stroke and the effect of reocclusion on functional outcome.

METHODS: Patients treated for acute ischemic stroke at our center between September 2000 and May 2002 received a maximum total dose of 4 U of reteplase intra-arterially in 1-U increments via superselective catheterization. Pharmacologic thrombolysis was supplemented by mechanical thrombolysis with balloon angioplasty or snare manipulation at the occlusion site. Angiography was performed after each unit of reteplase or mechanical maneuver, and the images were interpreted by a blinded reviewer. Reocclusion was defined as partial or complete initial recanalization with occlusion recurring at the same site as documented by angiography during the endovascular treatment. Reocclusions were treated by further pharmacologic and/or mechanical thrombolysis according to the discretion of the treating physician. Clinical evaluations were performed before and 24 hr, 7 to 10 days, and 1 to 3 months after treatment.

RESULTS: Forty-six consecutive patients underwent intra-arterial thrombolysis. Reocclusion was observed in eight (17%). Among these patients, initial sites of occlusion were in the following arteries: intracranial internal carotid artery ($n = 2$), M1 segment of the middle cerebral artery ($n = 3$), M1 and M2 segments of the middle cerebral artery ($n = 2$), and basilar artery ($n = 1$). The mean initial National Institutes of Health Scale score for these eight patients was 23.3 ± 6.2 ; mean time from symptom onset to treatment was 4.4 ± 1.2 hr. The reocclusions were treated by using additional doses of reteplase alone ($n = 1$), reteplase with snare maneuver and/or angioplasty ($n = 5$), reteplase with angioplasty or snare and then stent placement ($n = 1$), and angioplasty with stent placement ($n = 1$). The reocclusions resolved in six of eight patients after further treatment. Six patients died and two survived but were severely disabled at 1 month (modified Rankin Scale scores of 4 and 5, respectively). Independent functional outcome scores (modified Rankin Scale scores of 0–2) were significantly lower among patients with angiographically shown reocclusion than in those without (0 of 8 versus 17 of 38, $P = .02$).

CONCLUSION: Reocclusion occurs relatively frequently during intra-arterial thrombolysis for ischemic stroke and seems to be associated with poor clinical outcomes.

Clinical deterioration after initial improvement is often observed in patients treated with IV administered

thrombolysis for ischemic stroke (1). Grotta et al (1), reporting on the incidence of such clinical deterioration after initial neurologic improvement with recombinant tissue-plasminogen activator (rt-PA) treat-

Received May 6, 2003; accepted after revision July 29.

From the Department of Neurosurgery and Toshiba Stroke Research Center (A.I.Q., S.H.K., R.A.H., J.F.K., M.F.K.S., A.S.B., L.N.H.), School of Medicine and Biomedical Sciences, University at Buffalo, State University of New York, Buffalo, NY, the Department of Neurology and Neurosciences (A.I.Q., A.M.S., A.R.X.), University of Medicine and Dentistry of New Jersey, Newark, NJ, and the Division of Neurosurgery (A.S.B.), Albany Medical College, Albany, NY.

Address reprint requests to Adnan I. Qureshi, MD, Department of Neurology and Neurosciences, University of Medicine and Dentistry of New Jersey, DOC-8100, 90 Bergen Street, Newark, NJ 07103.

© American Society of Neuroradiology

ment in the National Institute of Neurologic Disorders and Stroke rt-PA Stroke Trial, suggested that this phenomenon might be a surrogate marker of cerebral arterial reocclusion. In their report, deterioration was defined as any 2-point increase in the National Institutes of Health Stroke Scale (NIHSS) score after an initial 2-point decrease after treatment. Early deterioration after initial improvement was identified in 81 (13%) of 624 patients; 44 had received rt-PA, and 37 had received placebo. Deterioration occurred more often in patients with higher baseline NIHSS scores and was strongly associated with poor outcome at 3 months (1). Subsequent investigations using transcranial Doppler ultrasonography monitoring during IV administered thrombolysis have supported the role of arterial reocclusion as a major contributor to secondary deterioration in patients with ischemic stroke (2, 3).

We conducted a retrospective study involving a review of clinical and radiographic data that had been collected prospectively as part of a study of patients undergoing intra-arterial thrombolysis for acute ischemic stroke (4). Our primary objective was to determine the rate of reocclusion of initially recanalized arteries by review of serial angiographic images. We also sought to identify demographic and clinical factors associated with reocclusion, especially functional outcome.

Methods

Patients and Techniques

Between September 2000 and May 2002, all patients with acute ischemic stroke referred to our institution for intra-arterial thrombolysis were entered into the aforementioned study. According to the study protocol, patients were to receive low dose intra-arterial reteplase and low dose IV administered heparin in combination with aggressive mechanical disruption of the clot if pharmacologic thrombolysis alone was ineffective for recanalization of arterial occlusion. Informed consent was obtained from a relative of each patient. The protocols for collection and reporting of data were reviewed and approved by the Institutional Review Board. The patients were deemed to be poor candidates for IV administered alteplase therapy by the referring neurologist for at least one of the following reasons (5, 6): 1) severity of stroke (severe neurologic deficits with an initial NIHSS score ≥ 16), 2) delay in presentation to the emergency department (≥ 3 hr after symptom onset), or 3) recent (within 2 weeks of stroke onset) major surgical procedure. Patients who presented after the 3-hr window for IV administered thrombolysis were considered for intra-arterial thrombolysis only if immediately performed CT did not show evidence of early infarction in more than one-third of the affected blood vessel distribution. Each patient was evaluated by a neurologist before and 24 hr, 7 to 10 days, and 1 to 3 months after treatment. Cranial CT was performed at presentation and immediately and 24 hr after completion of intra-arterial reteplase administration.

Endovascular Treatment Protocol

The endovascular treatment protocol has been previously described with respect to the first 19 consecutive patients in this study (4). Briefly, a 6-French guide catheter was placed in the internal carotid artery or vertebral artery proximal to the occlusion site. Each patient received IV administered heparin (30

U/kg of body weight) to achieve an activated coagulation time of >200 s. A 2.3-French microcatheter was advanced to the vessel occlusion in the proximity of the thrombus through the guide catheter and over a microguidewire. Reteplase (Retavase; Centocor, Inc., Malvern, PA; 1 U per 10 mL of sterile normal saline) was then infused at a rate of approximately 1 U during the course of 5 min. Angiography was performed after the delivery of each unit of reteplase to evaluate the status of recanalization. If partial or complete occlusion persisted after the first 2 U of reteplase was administered, mechanical disruption of the clot was undertaken with balloon angioplasty or a snare maneuver. Angioplasty was performed by using a Cross Sail (Guidant; Advanced Cardiovascular Inc, Temecula, CA), Open Sail (Guidant), or Ninja (Cordis, Miami Lakes, FL) angioplasty balloon catheter. Snare maneuvers were performed by introducing a 4-mm snare (Amplatz Goose-Neck Microsnare; Microvena, White Bear Lake, MN) through the 2.3-French microcatheter and advanced into the clot matrix. Multiple passes were made through the clot by using the fully extended loop of the snare to fragment, but not capture, the clot. Additional reteplase was administered to achieve complete recanalization until a maximum dose of 4 U had been administered. IV administered heparin was discontinued when the procedure was complete. After the first 19 patients were treated, the mechanical maneuvers were used more aggressively and stent placement was considered as an option. Use of angioplasty and snare were considered earlier in the procedure, and occasionally, both were used for the same lesion. However, 4 U of reteplase was the maximum dose used throughout the study period. The treatment of recurrent angiographic occlusion occurring after partial or complete initial recanalization was determined by the treating physician and varied depending on the situation.

Evaluation of Imaging Data

Immediate pre- and post-treatment angiographic images were obtained and graded by using a new grading scheme proposed by one of the investigators on the basis of the location of the occlusion and collateral supply to the affected regions (Table 1) (7). The grading scheme can be used to predict trends in clinical outcome in terms of functional recovery or death after thrombolysis. The scheme has six grades, with grade 0 denoting no occlusion and grade 5 denoting complete occlusion of either the internal carotid artery or the basilar artery. As previously mentioned, angiograms were obtained after each unit of reteplase was administered. Angiograms were also obtained immediately before and after every mechanical maneuver (angioplasty, snare, or stent placement). An investigator blinded to the clinical characteristics and outcomes of the patients reviewed and graded all angiographic images. Reocclusion was defined as angiographic documentation of initial complete or partial recanalization with occlusion recurring at the same site during the course of the endovascular treatment.

Postdischarge Outcome

Outcomes were determined by use of the modified Rankin Scale (8–10) for surviving patients 1 to 3 months after the procedure, either at the time of a clinic visit or during a telephone interview. Patients were classified as functionally independent if the modified Rankin Scale score was ≤ 2 .

Statistical Analysis

Age, sex, mean time to treatment, occlusion site, angiographic grade initially and at the conclusion of treatment, NIHSS score initially and at 7 days, and modified Rankin Scale score at 1 to 3 months were compared among patients with and without angiographically shown reocclusion. Continuous and categorical variables were presented as means with SDs and frequencies, respectively. Means and frequencies were compared by using analysis of variance and χ^2 methods, respectively (JMP statistical software, Cary, NC).

TABLE 1: Grades of increasing severity of arterial occlusion

Grade	Type of Occlusion		
0	No occlusion		
1	MCA occlusion (M3 segment)	ACA occlusion (A2 or distal segments)	1 BA and/or VA branch occlusion
2	MCA occlusion (M2 segment)	ACA occlusion (A1 and A2 segments)	≥2 BA and/or VA branch occlusions
3	MCA occlusion (M1 segment)		
3A	Lenticulostriate arteries spared and/or leptomeningeal collaterals visualized		
3B	No sparing of lenticulostriate arteries and no leptomeningeal collaterals visualized		
4	ICA occlusion (collaterals present)	BA occlusion (partial filling, direct or via collaterals)	
4A	Collaterals fill MCA	Anterograde filling*	
4B	Collaterals fill ACA	Retrograde filling*	
5	ICA occlusion (no collaterals)	BA occlusion (complete)	

Note.—Grading system is from Qureshi AI: **New grading scheme for angiographic evaluation of arterial occlusions and recanalization response to intra-arterial thrombolysis in acute ischemic stroke.**

Neurosurgery 2002;50:1405–1415 (7). MCA indicates middle cerebral artery; ACA, anterior cerebral artery; BA, basilar artery; VA, vertebral artery; ICA, internal carotid artery.

* Predominant pattern of filling.

TABLE 2: Clinical characteristics of patients with acute ischemic stroke for whom angiography showed reocclusion after initial recanalization

Patient No.	Age (yr)/Sex	Initial NIHSS Score	Site and Initial Grade* of Occlusion	ACT (s)	Treatment before Reocclusion	Treatment for Reocclusion†	Final Grade ^b of Occlusion	Outcome ^d
1	76/M	26	MCA, 3A	269	Reteplase (3 U), snare (n = 1)	Reteplase (1U), snare (n = 1), angioplasty (n = 1)	2	Death
2	84/M	18	MCA, 3A	252	Reteplase (3 U)	Reteplase (1 U)	1	Death
3	87/M	21	MCA, 3B	251	Reteplase (2 U), snare (n = 1), angioplasty (n = 2)	Reteplase (1 U), angioplasty (n = 1)	2	Death
4	68/M	32	ICA, 5	255	Reteplase (3 U), snare (n = 1)	Angioplasty (n = 1), 2.5 × 12-mm S660 stent (n = 1)	1	Death
5	50/F	26	MCA, 3A	NA	Reteplase (3 U), angioplasty (n = 1)	Reteplase (1 U), angioplasty (n = 1)	2	Death
6	83/M	14	MCA, 3A	250	Reteplase (3 U), angioplasty (n = 1)	Reteplase (2 U), snare (n = 1), 2.25 × 13-mm Bx VELOCITY stent (n = 1)	3A	mRS 4
7	73/M	30	BA, 4B	NA	Reteplase (3 U), angioplasty (n = 1)	Reteplase (1 U), snare (n = 1)	4A	Death
8	75/F	20	ICA, 4A	257	Reteplase (2 U), snare (n = 1)	Reteplase (2 U), snare (n = 1), angioplasty (n = 1)	2	mRS 5

Note.—NIHSS indicates National Institutes of Health Stroke Scale; ACT, activated coagulation time; M, male; F, female; MCA, middle cerebral artery; ICA, internal carotid artery; BA, basilar artery; NA, not available; mRS, modified Rankin scale.

* Grading system from Qureshi AI (7).

† S660 stents were manufactured by Guidant, Temecula, CA; Bx VELOCITY stents were manufactured by Cordis, Miami Lakes, FL.

‡ mRS scores were determined at follow-up 1 to 3 months after thrombolysis.

Results

A total of 46 patients underwent intra-arterial thrombolysis for acute ischemic stroke (mean age 70.4 ± 16.1 years; 27 were men). Initial NIHSS scores ranged from 5 to 43. An average of 21.2 serial angiograms were obtained per patient.

Angiographically shown reocclusion was observed in eight (17%) patients. Among these patients, initial sites of occlusion were in the following arteries: intracranial internal carotid artery (n = 2), M1 segment of the middle cerebral artery (n = 3), M1 and M2 segments of the middle cerebral artery (n = 2), and basilar artery (n = 1) (Table 2). The mean initial NIHSS score was

23.3 ± 6.2 (mean $\pm$ SD); the mean time from onset of symptoms to treatment was 4.4 ± 1.2 hr. Two examples of angiographically shown reocclusion (patients 2 and 4) are provided in Figures 1 and 2. Arterial reocclusions were treated by use of an additional dose of reteplase alone (n = 1), reteplase with snare maneuver and/or angioplasty (n = 5), reteplase with angioplasty or snare and then stent placement (n = 1), and angioplasty plus stent placement (n = 1). The reocclusion resolved partially in six of eight patients after additional treatment. Of the eight patients, six died and two survived with severe disability at 1 to 3 months after treatment (modified Rankin Scale scores of 4 and 5, respectively).

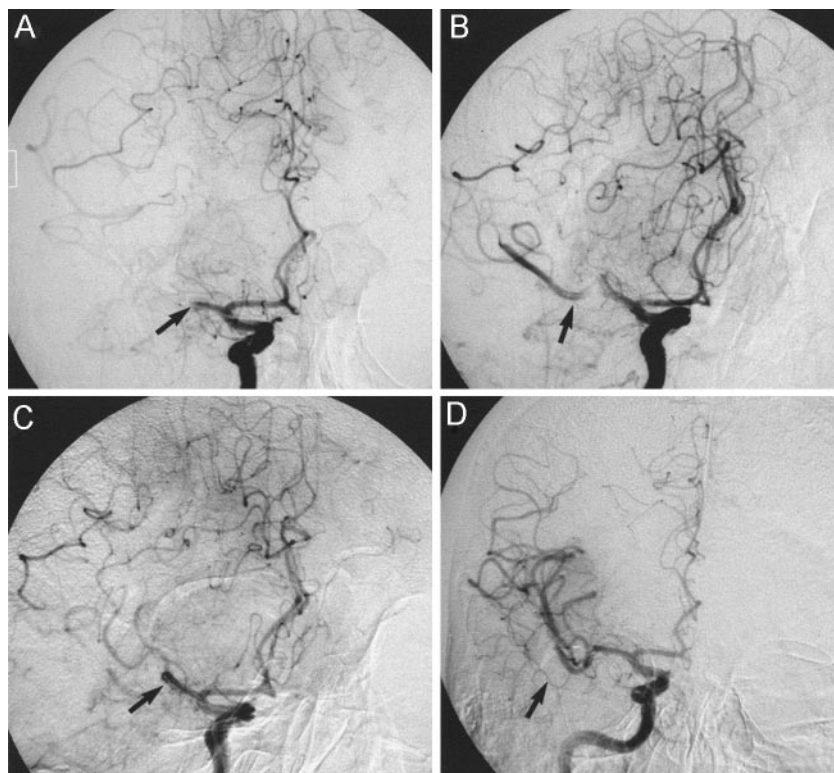

FIG 1. Patient 2.

A, Cerebral angiogram shows occlusion of the right middle cerebral artery (M1 segment, grade 3A).

B, Partial recanalization of the M1 and M2 segments is observed after the administration of 2 U of reteplase.

C, Reocclusion is observed involving the M2 segment of the middle cerebral artery.

D, Recanalization is observed in the middle cerebral artery after administration of an additional 1 U of reteplase.

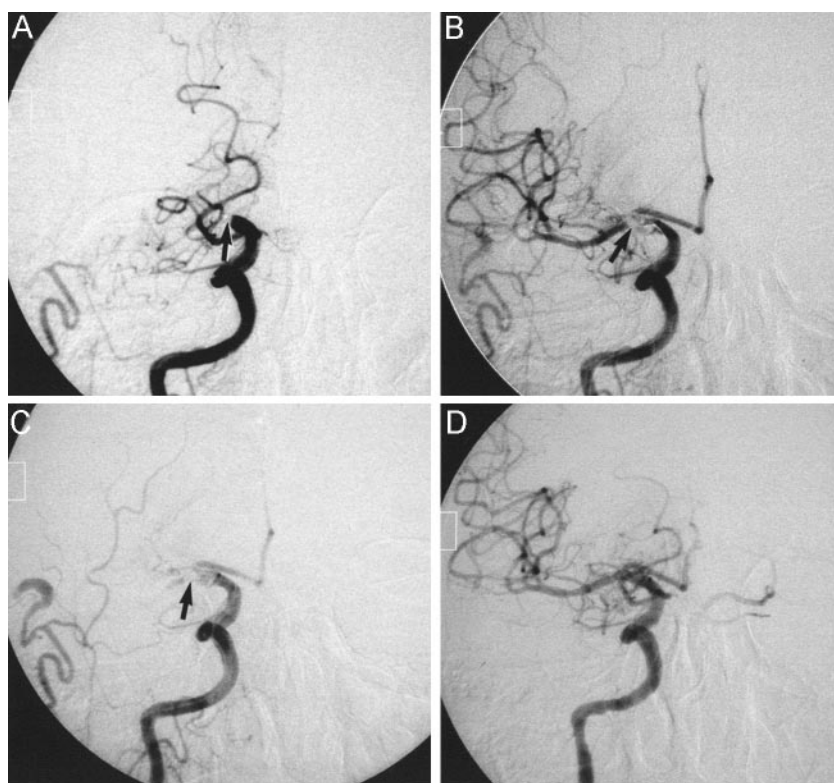

FIG 2. Patient 4.

A, Cerebral angiogram shows occlusion of the right internal carotid artery (supraclinoid segment, grade 5).

B, Recanalization is observed after administration of thrombolytics and snare maneuver. The filling defect at the junction of the internal carotid and middle cerebral arteries (arrow) indicates the presence of residual thrombus.

C, Reocclusion of the supraclinoid segment of the internal carotid artery is observed after administration of further thrombolytics.

D, Recanalization of the middle cerebral artery after stent placement in the M1 segment of the middle cerebral artery.

No significant differences were noted in the demographic or clinical characteristics of the eight patients who did and the 38 who did not develop angiographically shown reocclusion (Table 3). The mean initial NIHSS score was similar in the two groups (23.3 ± 6.2 versus 22 ± 8.7 , $P = .7$). The initial angiographic

severity of occlusion, as determined by the grading scheme, was similar in both groups. Although there were no significant overall differences in final angiographic grades between the groups, complete recanalization (grade 0) was achieved in more patients for whom reocclusion was not shown (13 of 38 versus 0 of

TABLE 3: Comparison of demographic and clinical characteristics and outcomes for patients whose angiograms did and did not reveal reocclusion

Characteristics	No Reocclusion (n = 38)	Reocclusion (n = 8)	P Value
Mean age (yr $\pm$ SD)	69.5 $\pm$ 16.9	74.5 $\pm$ 11.7	.4
Sex, male	21	6	.4
Mean time to treatment (hr $\pm$ SD)	4.7 $\pm$ 1.7	4.4 $\pm$ 1.2	.6
Occlusion site			
Basilar	5	1	
ICA	13	2	
MCA	20	5	
Initial NIHSS score (mean $\pm$ SD)	22 $\pm$ 8.7	23.3 $\pm$ 6.2	.7
Initial angiographic grade*			
1	1	0	.8
2	4	0	
3A	10	4	
3B	3	1	
4A	7	1	
4B	8	1	
5	3	1	
Undetermined	2	0	
Final angiographic grade*			
0	13	0	.5
1	10	2	
2	7	4	
3A	3	1	
3B	1	0	
4A	2	1	
4B	1	0	
5	1	0	
Asymptomatic ICH	4	1	
NIHSS score at 7 days (mean $\pm$ SD)	19 $\pm$ 17.6	27.6 $\pm$ 17.4	.2
mRS score 0–2 at 1–3 months	17	0	
mRS score 3–6 at 1–3 months	21	8	

Note.—ICA indicates internal carotid artery; MCA, middle cerebral artery; NIHSS, National Institutes of Health Stroke Scale; ICH, intracerebral hemorrhage; mRS, modified Rankin Scale.

* Angiographic grading is according to the grading scheme presented by Qureshi (7).

8). The rate of independent functional outcome (modified Rankin Scale score of 0–2) was significantly lower in the group with angiographically shown reocclusion (0 of 8 versus 17 of 38, $P = .02$). The rate of reocclusion was not significantly different among the first 19 patients compared with the latter 27 patients in whom more aggressive mechanical disruption of thrombus was performed (1 of 19 compared with 7 of 27, $P = .1$).

Discussion

Serial angiography performed throughout the endovascular procedure provides a unique opportunity to evaluate dynamic changes at the site of occlusion during thrombolysis. We observed a high rate (17%) of early reocclusion among patients treated with endovascular therapy. Partial recanalization was ultimately achieved in six of eight patients with reocclusion. At follow-up evaluation, 17 of 38 patients without angiographically shown reocclusion were functionally independent in contrast to none of the eight patients with reocclusion. This observation suggests that reocclusion adversely affects the outcome of endovascular therapy for ischemic stroke.

Rate and Timing of Reocclusion after Thrombolysis in Ischemic Stroke

Sixty consecutive patients with stroke treated with IV administered alteplase within 3 hr of symptom onset and with MCA occlusion shown by pretreatment transcranial Doppler ultrasonography were monitored for ≤ 2 hr after alteplase bolus by Alexandrov and Grotta (2). Reocclusion was defined as a decrease in Thrombolysis in Brain Ischemia Grading Scheme flow by ≥ 1 grade and no hemorrhage shown by repeat CT. Recanalization was complete in 18 (30%), partial in 29 (48%), and absent in 13 (22%) patients. Reocclusion occurred in 16 (34%) of 47 patients with any initial recanalization. Specifically, reocclusion occurred in four (22%) of 18 patients with complete recanalization and in 12 (41%) of 29 patients with partial recanalization. Reocclusion was detected in four patients before administration of the alteplase bolus, in three by 30 min after the bolus had been administered, in three by the end of the infusion, and in six by 60 to 120 min after the bolus. Deterioration after initial improvement occurred in eight (50%) of 16 patients with reocclusion after any recanalization compared with 10% of patients who

did not develop reocclusion (stable recanalization). At 3 months, good outcomes (modified Rankin Scale scores of 0–1) were achieved by 33% of patients with reocclusion compared with 50% of patients with stable recanalization. The mortality rate was 33% in patients with reocclusion and 8% in patients with stable recanalization.

Mechanism of Reocclusion

We have observed reocclusion in experimental models of ischemic stroke treated with intra-arterial thrombolysis (reteplase), even without mechanical disruption of clot (11, 12). These experimental findings in conjunction with our clinical observations suggest that clot formation and lysis is a very dynamic process. Several factors are involved in the reformation of thrombus at the site of occlusion, as studied in the coronary circulation (13). The plasmin generated by thrombolysis leads to the production of thrombin through several mechanisms (13). Thrombin is a potent platelet activator and converts fibrinogen to fibrin. Increased platelet activation is shown after thrombolysis (14–16). The platelets are responsible for counter-regulatory secretion of native t-PA inhibitor 1, which partially neutralizes the uptake of rt-PA introduced in an attempt to dissolve the thrombus, making the fibrinolytic agent, in effect, prothrombotic (17). Aggregating platelets provide a phospholipid surface for cleavage of prothrombin to thrombin (18). The use of mechanical disruption (such as balloon angioplasty, snare manipulation, or stent placement) may lead to disruption of atherosclerotic plaques or endothelial erosion that triggers platelet activation, adherence and aggregation, and also the exposure of tissue factor, which, in turn, activates the clotting cascade (13). The rate of reocclusion was not significantly different among the initial and subsequent group of patients in whom more aggressive mechanical disruption was considered but the uncontrolled nature of the observation limits definitive conclusion. An occlusive lesion consisting of thrombus superimposed on atherosclerotic plaque is more vulnerable to reocclusion. Dissolution of the thrombus leads to exposure of the thrombogenic plaque surface, thereby providing a template for the reformation of thrombus.

Adverse Effect of Reocclusion on Outcome

Several mechanisms may explain the association of reocclusion with the poor outcomes encountered in our study. Stable recanalization is less likely to occur in the setting of angiographically shown reocclusion. In addition, the eventual time required to reestablish flow is much longer in vessels that show reocclusion. This additional time is attributed to performing further angioplasty dilations and snare manipulations as well as stent deployment. We recorded angiographic data only for the duration of the procedure. The possibility that patients who developed initial reocclusion developed another occlusion in the hours after the procedure can be another explanation for poor outcome. Reocclusion may represent an intrinsically

active thrombotic state with consequences in both the macro- and microvasculature. Platelet activation with subsequent stasis of flow through the microvascular circulation has been shown to worsen ischemic injury in experimental models (19).

Strategies to Prevent Reocclusion

After successful reperfusion, the target artery reoccludes in 5% to 15% of patients with myocardial infarction (14). The mortality rate is doubled in patients with reocclusion, and complications of left ventricular dysfunction, including heart failure and dysrhythmias, are markedly increased. Various strategies have been applied to reduce the rate of reocclusion in acute myocardial infarction. Most prominent are strategies directed toward inhibiting platelet activation (20). Two dose-range studies, Thrombolysis in Myocardial Infarction 14 (21) and Strategies for Patency Enhancement in the Emergency Department (22), evaluated the efficacy of thrombolytic agents in combination with platelet glycoprotein IIb/IIIa inhibitors. In both protocols, dose ranging with fibrinolytic therapy yielded similar results. The combination of essentially half-dose lytic with full-dose abciximab seemed superior to full-dose lytic alone in achieving improved perfusion at 60 and 90 min. Whether this effect is the result of a higher early perfusion rate or a lower reocclusion rate remains uncertain. The sample sizes are too small to provide accurate estimates of either the true rate of reocclusion or the longer term clinical implications of these sequelae. In the Global Use of Strategies to Open Occluded Coronary Arteries V trial (23), 16,588 patients with ST segment elevation myocardial infarction were randomized to receive either standard dose reteplase or half-dose reteplase in conjunction with full dose abciximab. The 1-month mortality rates were similar in the two treatment groups. The rate of reinfarction was lower in the combination treatment group, but the benefit was obscured by increased nonintracranial bleeding complications.

Antithrombotic therapy has been proposed as an adjunct to thrombolytic therapy in the treatment of patients with myocardial infarction. We used a low dose IV administered heparin bolus (30 U/kg) at the time of thrombolysis for acute ischemic stroke. For six of the eight patients with reocclusion after initial recanalization, activated coagulation time measurements were available and were in therapeutic ranges, as specified in a previous report (24). Whether higher doses of heparin or low molecular weight heparin might have led to a reduction in the rate of reocclusion remains undetermined. In the Heparin and Aspirin Reperfusion Therapy II study (25), 400 patients were randomized to receive accelerated alteplase therapy along with either enoxaparin or unfractionated heparin for 3 days. Reocclusion at 5 to 7 days occurred in 5.9% of patients receiving enoxaparin and 9.8% of those receiving unfractionated heparin. Other antithrombotic strategies, such as selective in-

hibitors of factor X and thrombin, are presently being evaluated as adjunctive therapy to thrombolysis (26).

Conclusion

Our review suggests that reocclusion occurs relatively frequently during intra-arterial thrombolysis with mechanical disruption of thrombus for ischemic stroke and seems to be associated with poor clinical outcome. The results may not be representative of patients undergoing pharmacologic thrombolysis alone. Further studies are required to develop strategies to reduce the rate of reocclusion during endovascular treatment of acute ischemic stroke.

Acknowledgments

The authors thank Paul H. Dressel for preparation of the illustrations. Dr. Hopkins receives research support from and is a consultant for Cordis; in addition, he has a financial interest in Medtronic. Dr. Qureshi has received grant support from Centocor Inc., Malvern, PA, and COR Therapeutics, South San Francisco, CA.

References

- Grotta JC, Welch KM, Fagan SC, et al. Clinical deterioration following improvement in the NINDS rt-PA Stroke Trial. *Stroke* 2001;32:661–668
- Alexandrov AV, Grotta JC. Arterial reocclusion in stroke patients treated with intravenous tissue plasminogen activator. *Neurology* 2002;59:862–867
- Burgin WS, Alexandrov AV. Deterioration following improvement with tPA therapy: carotid thrombosis and re-occlusion. *Neurology* 2001;56:568–570
- Qureshi AI, Siddiqui AM, Suri MF, et al. Aggressive mechanical clot disruption and low-dose intra-arterial third-generation thrombolytic agent for ischemic stroke: a prospective study. *Neurosurgery* 2002;51:1319–1329
- Qureshi AI, Ali Z, Suri MF, et al. Intra-arterial third-generation recombinant tissue plasminogen activator (reteplase) for acute ischemic stroke. *Neurosurgery* 2001;49:41–50
- Qureshi AI, Suri MF, Shatla AA, et al. Intraarterial recombinant tissue plasminogen activator for ischemic stroke: an accelerating dosing regimen. *Neurosurgery* 2000;47:473–479
- Qureshi AI. New grading system for angiographic evaluation of arterial occlusions and recanalization response to intra-arterial thrombolysis in acute ischemic stroke. *Neurosurgery* 2002;50:1405–1415
- Rankin J. Cerebral vascular accidents in patients over the age of 60: II. prognosis. *Scott Med J* 1957;2:200–215
- van Swieten JC, Koudstaal PJ, Visser MC, Schouten HJ, van Gijn J. Interobserver agreement for the assessment of handicap in stroke patients. *Stroke* 1988;19:604–607
- Wolfe CD, Taub NA, Woodrow EJ, Burney PG. Assessment of scales of disability and handicap for stroke patients. *Stroke* 1991;22:1242–1244
- Qureshi AI, Boulos AS, Suri MF, et al. A randomized comparison between intraarterial reteplase and intravenous alteplase in a canine basilar thrombosis model (abstract). 2003 Joint Annual Meeting of the AANS/CNS Section on Cerebrovascular Surgery & American Society of Interventional and Therapeutic Neuroradiology, February 16–19, 2003, Phoenix
- Qureshi AI, Suri MF, Ali Z, et al. Intraarterial reteplase and intravenous abciximab for treatment of acute ischemic stroke: a preliminary feasibility and safety study in a non-human primate model [abstr]. 2003 Joint Annual Meeting of the AANS/CNS Section on Cerebrovascular Surgery & American Society of Interventional and Therapeutic Neuroradiology, February 16–19, 2003, Phoenix, Arizona
- Becker R. Dynamics of coronary thrombolysis and reocclusion. *Clin Cardiol* 1997;20[suppl 3]:III2–5
- Califf RM. Combination therapy for acute myocardial infarction: fibrinolytic therapy and glycoprotein IIb/IIIa inhibition. *Am Heart J* 2000;139:S33–37
- Moser M, Nordt T, Peter K, et al. Platelet function during and after thrombolytic therapy for acute myocardial infarction with reteplase, alteplase, or streptokinase. *Circulation* 1999;100:1858–1864
- Nordt TK, Moser M, Kohler B, et al. Augmented platelet aggregation as predictor of reocclusion after thrombolysis in acute myocardial infarction. *Thromb Haemost* 1998;80:881–886
- Zhu Y, Carmeliet P, Fay WP. Plasminogen activator inhibitor-1 is a major determinant of arterial thrombolysis resistance. *Circulation* 1999;99:3050–3055
- Kleiman NS, Tracy RP, Talley JD, et al. Inhibition of platelet aggregation with a glycoprotein IIb-IIIa antagonist does not prevent thrombin generation in patients undergoing thrombolysis for acute myocardial infarction. *J Thromb Thrombolysis* 2000;9:5–12
- del Zoppo GJ. Microvascular responses to cerebral ischemia/infarction. *Ann NY Acad Sci* 1997;823:132–147
- Coller BS. Augmentation of thrombolysis with antiplatelet drugs. *Coron Artery Dis* 1996;6:911–914
- Antman EM, Giugliano RP, Gibson CM, et al. Abciximab facilitates the rate and extent of thrombolysis: results of the thrombolysis in myocardial infarction (TIMI) 14 trial. The TIMI 14 Investigators. *Circulation* 1999;99:2720–2732
- Strategies for Patency Enhancement in the Emergency Department (SPEED) Group. Trial of abciximab with and without low-dose reteplase for acute myocardial infarction. *Circulation* 2000;101:2788–2294
- Topol EJ. The GUSTO V Investigators: reperfusion therapy for acute myocardial infarction with fibrinolytic therapy or combination reduced fibrinolytic therapy and platelet glycoprotein IIb/IIIa inhibition: the GUSTO V randomised trial. *Lancet* 2001;357:1905–1914
- Qureshi AI, Luft AR, Sharma M, Guterman LR, Hopkins LN. Prevention and treatment of thromboembolic and ischemic complications associated with endovascular procedures: part II. clinical aspects and recommendations. *Neurosurgery* 2000;46:1360–1375
- Ross AM, Molhoek P, Lundergan C, et al. HART II Investigators: randomized comparison of enoxaparin, a low-molecular-weight heparin, with unfractionated heparin adjunctive to recombinant tissue plasminogen activator thrombolysis and aspirin: second trial of Heparin and Aspirin Reperfusion Therapy (HART II). *Circulation* 2001;104:648–652
- Nicolini FA, Lee P, Malicky JL, et al. Selective inhibition of factor Xa during thrombolytic therapy markedly improves coronary artery patency in a canine model of coronary thrombosis. *Blood Coagul Fibrinolysis* 1996;7:39–48