



## Get Clarity On Generics

Cost-Effective CT & MRI Contrast Agents

 **FRESENIUS  
KABI**

[WATCH VIDEO](#)

# AJNR

## Spinal Schwannoma with Acute Subarachnoid Hemorrhage: A Diagnostic Challenge

Hemant Parmar, Boon Chuang Pang, C. C. Tchoyoson Lim, Soke Miang Chng and Kheng Kooi Tan

This information is current as of August 9, 2025.

*AJNR Am J Neuroradiol* 2004, 25 (5) 846-850  
<http://www.ajnr.org/content/25/5/846>

## Case Report

# Spinal Schwannoma with Acute Subarachnoid Hemorrhage: A Diagnostic Challenge

Hemant Parmar, Boon Chuang Pang, C. C. Tchoyoson Lim, Soke Miang Chng, and Kheng Kooi Tan

**Summary:** We report a case of spinal intradural schwannoma presenting with intracranial subarachnoid hemorrhage. Cerebral angiography studies were negative, but MR imaging of the spine revealed a large hemorrhagic tumor in the thoraco-lumbar junction. The tumor was misdiagnosed as ependymoma of the conus medullaris. This case illustrates the importance of a high index of suspicion for spinal disease in angiographically-negative subarachnoid hemorrhage and pitfalls in MR diagnosis of thoraco-lumbar tumors.

Patients with spinal abnormalities infrequently present with intracranial subarachnoid hemorrhage (SAH), accounting for less than 1% of all patients with SAH. The more common causes include spinal trauma, arteriovenous malformations, and saccular aneurysms of spinal arteries (1, 2). On occasion, spinal cord tumors, either primary or metastatic, may cause cranial SAH, with ependymoma of the conus medullaris accounting for most of these cases (1, 3). Spinal nerve sheath tumors such as schwannomas only rarely cause SAH, especially in the absence of spinal cord or nerve root symptoms. We report a case of thoraco-lumbar schwannoma presenting clinically with intracranial SAH and illustrate the diagnostic difficulties for the neuroradiologist and neurosurgeon.

## Case Report

A 56-year-old man presented with fever, neck pain, and altered mental status. Except for nuchal rigidity, physical examination was normal. CT of the head revealed hyperattenuation in the cortical sulci bilaterally consistent with acute SAH (Fig 1). There was no other intracranial abnormality. A lumbar puncture yielded bloody and xanthochromic CSF. Cerebral angiography was performed on two occasions, 1 and 12 days after admission, but was negative for aneurysm, vascular malformations, or tumor on both occasions. No vasospasm was detected. On direct systemic review of spinal symptoms, the patient gave a history of vague generalized backache for many years, without precipitating or aggravating events. He also had mild symptoms of hesitancy and poor stream of urine. Spinal neurologic examination, however, was again normal, and digital rectal examination revealed a moderately enlarged prostate

gland. An MR examination of the whole spine was performed. A 5 × 2 × 2-cm mass at the conus medullaris was found extending from T11 to L1 vertebral levels (Fig 2). It was centrally located and was indistinguishable from the conus medullaris (Fig 2D). The lesion showed heterogeneous signal intensity and susceptibility effect on gradient-recalled echo images, consistent with blood degradation products. There was thick, irregular rim enhancement after intravenous contrast, medium administration (Fig 2C). Immediately caudal to the mass, there were two separate abnormal focal collections of increased signal intensity on T1- and T2-weighted images compared with the spinal cord and nerve roots. These were located intradurally, both anterior and posterior to the cauda equina, and clearly separated from the hyperintense CSF and the epidural fat (Fig 3), consistent with subdural hematoma (SDH) (4). A diagnosis of conus ependymoma causing SAH and SDH was made and the patient proceeded to surgery.

A grayish white, intradural-extramedullary tumor was found at surgery, with intrathecal blood clot surrounding its lower end. Gross pathology showed a poorly circumscribed mass with whitish capsular tissue. Cut section showed tanned tissue with focal firm whitish areas. On histopathology, the tumor was found to be composed of spindle cells arranged in vaguely alternating cellular and loosely textured areas (Antoni A and B, respectively) with the former predominating. The cellular areas revealed fascicles and whorls of spindle cells with nuclear palisades and tight aggregates of Verocay bodies. Hyalinized vessels, perivascular siderophages, and ectatic blood vessels were also seen. There was mild to moderate cellular pleomorphism, but no features of malignant transformation. The final diagnosis was schwannoma with degenerative changes.

## Discussion

Spinal causes of SAH are rare, representing 1.5% of all cases of SAH (5). Halpern et al (6) reported 0.6% of their cases of SAH to have spinal origin, whereas Sahs et al (7) reported an even lower incidence, 0.05%. SAH from spinal tumors tends to occur in younger patients between the 2nd and 4th decades of life (8, 9, 10). The clinical presentation depends on the amount of bleeding, with massive hemorrhage resulting in sudden, rapidly evolving classic symptoms of back pain with or without neurologic deficit (3). Michon (11) in 1928 gave the first description of spinal SAH, which he likened to being stabbed in the spine (*le coup de poignard rachidien*). In the absence of pain, predominant motor and spinotheric deficits have been reported (12).

The more common causes of spinal SAH include trauma and vascular malformations (1, 2, 9, 13). Among the spinal tumors, conus ependymoma accounts for most of the cases of SAH (1, 3). Nerve sheath tumors may also cause SAH, but it is exceedingly rare for these intradural lesions to come to clinical attention with only intracranial SAH without

Received September 11, 2003; accepted after revision September 22.

From the Departments of Neuroradiology (H.P., C.C.T.L., S.M.C.) and Neurosurgery (B.C.P., K.K.T.), National Neuroscience Institute, Singapore, Republic of Singapore.

Address correspondence and reprint requests to Hemant Parmar, Department of Neuroradiology, National Neuroscience Institute, Level B1, Irrawaddy Block, 11, Jalan Tan Tock Seng, Singapore-308433, Republic of Singapore.

© American Society of Neuroradiology

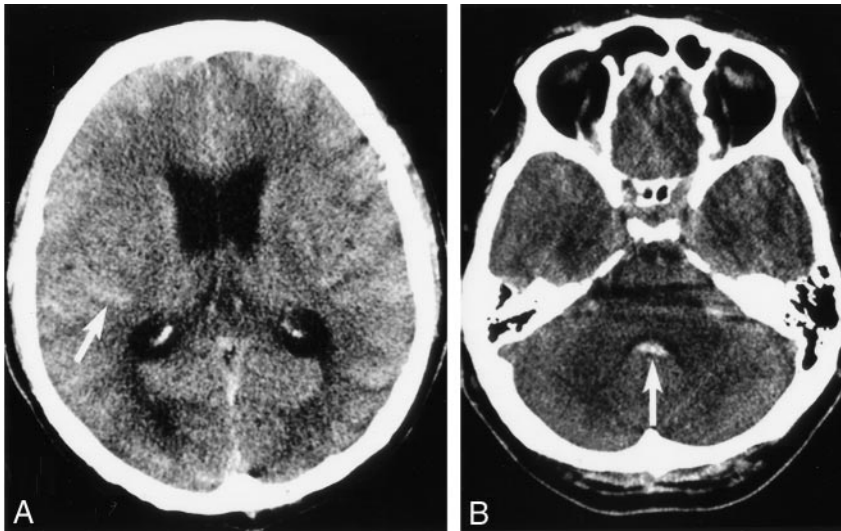

FIG 1. SAH. Unenhanced axial CT section of the brain (A) showing hyperattenuated cortical sulci (arrow) and (B) fourth ventricle (arrow) consistent with acute subarachnoid hemorrhage.

spinal symptoms. In our literature review, we identified 20 reports of spinal nerve sheath tumors that caused SAH, of which only seven cases (28%) presented exclusively with intracranial symptoms like our patient (6, 8–10, 13, 14–27) (Table).

Schwannomas are well-circumscribed intradural or extradural or combined intraextradural tumors located on peripheral nerves or spinal nerve roots (28). Hemorrhage is unusual in this tumor, and various theories, including tumor location and histologic features, have been proposed to explain this phenomenon (8, 22, 25, 29). According to the vascular theory, ectatic and hyalinized vessels of the tumor may undergo spontaneous thrombosis, followed by distal tumor necrosis and hemorrhage (25). The mechanical theory (8, 13, 22, 25), on the other hand, suggests that hemorrhage into subarachnoid space occurs when there is trauma at the interface between the tumor and the normal neural tissue, particularly at the conus medullaris and the cauda equina (13, 25). This may be due to the differences in inertia between the tumor of the spinal cord and the cauda equina, resulting in abnormal movement at their interface. Traction on vascular attachments to nerve roots may also occur, leading to disruption of the blood vessels on the surface of the tumor (30). Such tractional forces occur most commonly in areas of high mobility, and this probably explains why the onset of symptoms in 50% of cases is related to exertion (25, 27). Other causes of hemorrhage due to central ischemic necrosis associated with tumor growth (28, 29) or malignant transformation and neovascularization can further increase the susceptibility of such tumors to hemorrhage by accelerating the process mentioned above, especially within large schwannomas (20).

In our case, there was no clear history of exertion or pathologic evidence of malignant transformation. We believe that the degenerative changes, along with the mechanical stress at the conus, caused rupture of the fragile, ectatic tumor vessels and subsequent dissection of the blood into the subarachnoid space. This probably led to the loss of the typical plane of demarcation that separates the tumor from the normal co-

nus medullaris at MR imaging, giving rise to misdiagnosis of a conus ependymoma. Even without tumor hemorrhage, ependymomas of the conus medullaris and cauda equina and schwannomas may be indistinguishable by imaging features alone (31). Although ependymomas tend to have more cystic and hemorrhagic changes and are more commonly associated with SAH (30, 31), these findings were not helpful in our case. In retrospect, the presence of spinal SDH immediately caudal to the tumor is interesting and may have been helpful in differential diagnosis (4). Nontraumatic spinal SDH is rare and may rarely be related to spinal tumors. In our literature review, schwannomas (32, 33, 34), as well as an ependymoma (35), have been described. In hindsight, it should have been possible to suggest nerve sheath tumor as a strong differential diagnosis.

Our patient presented a diagnostic challenge in clinical presentation of SAH without spinal symptoms. Conventional cerebral angiography is the method of choice to diagnose arterial aneurysm, the most common cause of SAH. Intracranial and systemic causes of SAH with negative cerebral angiographic findings include microaneurysms of perforating vessels, thrombosed or obliterated aneurysms, cryptic arteriovenous malformations, cranial tumors, trauma, blood dyscrasias, and infection (14, 31, 36). Although the number of aneurysms detected at repeat angiography is low (37, 38), at our institution all patients with an initial negative angiogram undergo a second study 1–2 weeks later. If the second angiographic study is also negative, and other abnormalities are excluded, the patient is followed up clinically without further investigation because patients with negative angiograms are known to have a better prognosis compared with those with ruptured aneurysms (39). Although a few authors have recommended MR imaging of the spine in patients with negative angiograms (8, 14), this is not the routine practice at our institution in patients without spinal signs or symptoms. In our patient, the vague symptom of backache without localizing neurologic deficits was only forth-

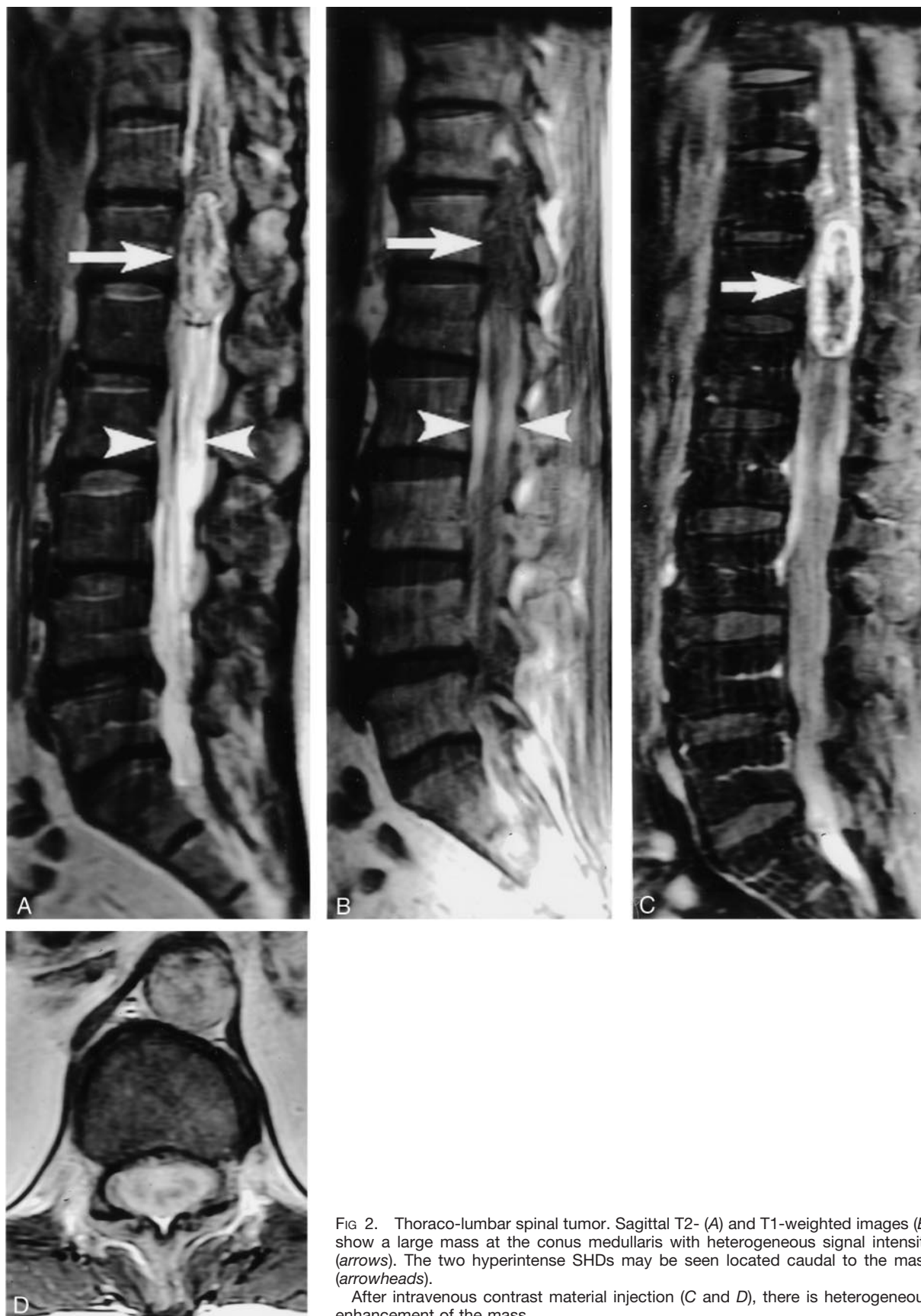

FIG 2. Thoraco-lumbar spinal tumor. Sagittal T2- (A) and T1-weighted images (B) show a large mass at the conus medullaris with heterogeneous signal intensity (arrows). The two hyperintense SHDs may be seen located caudal to the mass (arrowheads).

After intravenous contrast material injection (C and D), there is heterogeneous enhancement of the mass.



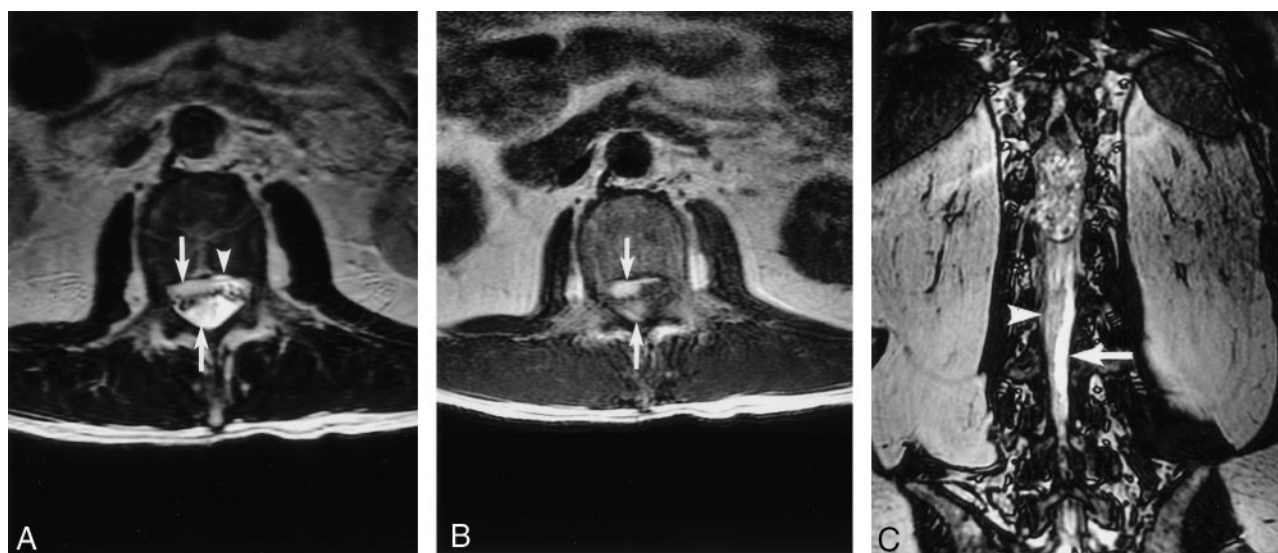

FIG 3. Spinal SDH. Axial T2- (A) and T1-weighted (B) images show hyperintense subdural blood collections located both anterior and posterior (arrows) to the cauda equina. Anteriorly, the subdural blood is separate from the epidural fat signal intensity (A, arrowhead). Coronal fast imaging employing steady-state acquisition (C) shows the posterior blood collection (arrowhead) is clearly separate from the hyperintense CSF (arrow).

#### Spinal nerve sheath tumors presenting with intracranial subarachnoid hemorrhage

Case No	Series (Reference)	Tumor Histology	Site	Clinical Presentation
1	Andre-Thomas et al 1930 (15)	Schwannoma	L2-L3	Spinal
2	Krayenbuhl 1947 (16)	Schwannoma	Cauda equina	Spinal
3	Krayenbuhl 1947 (16)	Schwannoma	T12	Spinal
4	Fincher 1951 (17)	Schwannoma	T12-L1	Spinal
5	Halpren et al 1958 (6)	Neurofibroma	L2	Spinal
6	Prieto and Cantu 1967 (18)	Neurofibroma	Cauda equina	Spinal
7	Fortuna and La Torre 1968 (19)	Schwannoma	Cauda equina	Spinal
8	Bernell et al 1973 (20)	Malignant neurofibroma	Cauda equina	Intracranial
9	Grollmuss 1976 (21)	Schwannoma	T8-T11	Spinal
10	Djindjian et al 1978 (10)	Schwannoma	L1	Spinal
11	Luxon and Harrison 1978 (22)	Schwannoma	Cervical	Intracranial
12	Muhtaroglu and Streng 1981 (23)	Schwannoma L1-L2	Intracranial	
13	Motomochi et al 1981 (24)	Schwannoma	Thoracic	Spinal
14	De Divitiis et al 1985 (8)	Schwannoma	Cervical	Intracranial
15	Chalif et al 1990 (14)	Schwannoma	C1-2	Intracranial
16	Bruni et al 1991 (9)	Neurofibroma	L1-L2, L2-L3, L3-L4	Spinal
17	Mills et al 1993 (25)	Schwannoma	C7-T1	Spinal
18	Bonicki et al 1993 (26)	Schwannoma	Cauda equina	Intracranial
19	Correio et al 1996 (27)	Schwannoma	C6-T1	Intracranial
20	Cordon et al 1999 (13)	Schwannoma	L1-L2	Spinal

coming on direct questioning and was not deemed significant by the patient himself. We believe this case demonstrates the importance of a thorough systemic review and a high index of clinical suspicion for spinal disease.

#### References

- Cummings TM, Johnson MH. Neurofibroma manifested by spinal subarachnoid hemorrhage. *AJR Am J Roentgenol* 1994;162:959-960
- Saunders FW, Birchard D, Willmer J. Spinal artery aneurysm. *Surg Neurol* 1987;27:269-272
- Scotti G, Filizzolo F, Scialfa G, Tampieri D. Repeated subarachnoid hemorrhages from a cervical meningioma. *J Neurosurg* 1987;66:779-781
- Post MJ, Becerra JL, Parley WM, et al. Acute spinal subdural hematoma: MR and CT findings with pathologic correlates. *AJNR Am J Neuroradiol* 1994;15:1895-1905
- Walton JN. Subarachnoid hemorrhage of unusual aetiology. *Neurology* 1953;3:517-543
- Halpren J, Feldman S, Peyser E. Subarachnoid hemorrhage with papilledema due to spinal neurofibroma. *Arch Neurol Psychiatry* 1958;79:138-141
- Saunders AL, Perret GE, Locksley HB, Nishioka H, eds. *Intracranial aneurysm and subarachnoid hemorrhage*. Philadelphia: JB Lippincott; 1969
- De Divitiis E, Maiuri F, Corriero G, Donzelli R. Subarachnoid hemorrhage due to spinal neurinoma. *Surg Neurol* 1985;24:187-190

9. Bruni P, Esposito S, Oddi G, et al. Subarachnoid hemorrhage from multiple neurofibromas of the cauda equina: case report. *Neurosurgery* 1991;28:910-913
10. Djindjian M, Djindjian R, Huth M, et al. Les hemorrhagies meningeales spinales tumorales: a propos de 5 cas arterographies. *Rev Neurol (Paris)* 1978;134:685-692
11. Michon P. Le coup de poignard rachidien: symptome initial de certaines hemorrhagies sousarachnoidiennes. *Essai sur les hemorrhagies meningeales spinales Presse Med* 1928;36:964-966
12. Campbell FG. Painless tumors of the region of the cauda equina: a case report. *Neurology* 1963;13:341-343
13. Cordon T, Bekar A, Yaman O. Spinal subarachnoid hemorrhage attributable to schwannoma of the cauda equina. *Surg Neurol* 1999;51:373-375
14. Chalif DJ, Black K, Rosenstein D. Intradural spinal cord tumour presenting as a subarachnoid hemorrhage: magnetic resonance imaging diagnosis. *Neurosurgery* 1990;27:631-634
15. Andre-Thomas F, Schaeffer H, De Martel T. Syndrome d'hemorragie meningee realise par une tumeur de la queue de cheval. *Paris Med* 1930;77:292-296
16. Krayenbuhl H. Spontane spinale Subarachnoidalblutung und akute Ruckenmarkskompression bei intraduralem spinalem Neurinom. *Schweiz Med Wochenschr* 1947;77:692-694
17. Fincher EF. Spontaneous subarachnoid hemorrhage in intradural tumours of the lumbar sac. *J Neurosurg* 1951;8:576-584
18. Prieto A, Cantu RC. Spinal subarachnoid hemorrhage associated with neurofibroma of cauda equina. *J Neurosurg* 1967;27:63-69
19. Fortuna A, La Torre E. Neurinoma della cauda con emorragia subaracnoidea circoscritta. *Il Lavarò Neuropsichiatrico* 1968;43:1157-64
20. Bernell WR, Kepes JJ, Clough CA. Subarachnoid hemorrhage from malignant schwannoma of the cauda equina. *Tex Med* 1973;69:101-104
21. Grollmuss J. Spinal subarachnoid hemorrhage with schwannoma. *Acta Neurochir (Wein)* 1975;31:253-256
22. Luxon LM, Harrison MJ. Subarachnoid hemorrhage and papilledema due to a cervical neurilemmoma: case report. *J Neurosurg* 1978;48:1015-1018
23. Muhtaroglu U, Strenge H. Recurrent subarachnoid haemorrhage with spinal neurinoma [author's translation]. *Neurochirurgia (Stuttg)* 1980;23:151-155
24. Motomochi M, Makita Y, Nabeshima S, et al. Spinal subarachnoid hemorrhage due to a thoracic neurinoma during anticoagulation therapy: a case report. *Neurol Med Chir (Tokyo)* 1981;21:781-784
25. Mills B, Marks PV, Nixon JM. Spinal subarachnoid haemorrhage from an "ancient" schwannoma of the cervical spine. *Br J Neurosurg* 1993;7:557-559
26. Bonicki W, Koszewski W, Marchel A, Sherif A. Caudal tumors as a rare cause of subarachnoid hemorrhage. *Neurol Neurochir Pol* 1993;27:599-603
27. Correio G, Iacopino DG, Valentini S, Lanza PL. Cervical neurinoma presenting as a subarachnoid hemorrhage: case report. *Neurosurgery* 1996;39:1046-1049
28. Parmar H, Patkar D, Gadani S, Shah J. Cystic lumbar nerve sheath tumours: MRI features. *Australas Radiol* 2001;45:123-127
29. Sakamoto M, Harayama K, Furufu T. A case of cystic spinal schwannoma presented unusual clinical findings. *Orthopedics* 1985;3:1185-1189
30. Argyropoulou PI, Argyropoulou MI, Tsampoulas C, et al. Myxopapillary ependymoma of the conus medullaris with subarachnoid haemorrhage: MRI in two cases. *Neuroradiology* 2001;43:489-491
31. Alexander MS, Dias PS, Uttley D. Spontaneous subarachnoid hemorrhage and negative cerebral panangiography. *J Neurosurg* 1986;64:537-542
32. Ng PY. Schwannoma of the cervical spine presenting with acute haemorrhage. *J Clin Neurosci* 2001;8:277-278
33. Vazquez-Barquero A, Pascual J, Quintana F, et al. Cervical schwannoma presenting as a spinal subdural haematoma. *Br J Neurosurg* 1994;8:739-741
34. Roscoe MW, Barrington TW. Acute spinal subdural hematoma: a case report and review of literature. *Spine* 1984;9:672-675
35. Smith RA. Spinal subdural hematoma, neurilemmoma and acute transverse myelopathy. *Surg Neurol* 1985;23:367-370
36. Hayward RD. Subarachnoid hemorrhage of unknown etiology: a clinical and radiological study of 51 cases. *J Neurol Neurosurg Psychiatry* 1977;40:926-931
37. Forster DM, Steiner L, Hakason S, Bergvall U. The value of repeat panangiography in cases of unexplained subarachnoid hemorrhage. *J Neurosurg* 1978;48:712-716
38. Juul R, Fredriksen TA, Ringkjøb R. Prognosis in subarachnoid hemorrhage of unknown etiology. *J Neurosurg* 1986;64:359-362
39. Eskesen V, Sorensen EB, Rosenorn J, Schmidt K. The prognosis in subarachnoid hemorrhage of unknown etiology. *J Neurosurg* 1984;61:1029-1031