



## Get Clarity On Generics

Cost-Effective CT & MRI Contrast Agents

 **FRESENIUS  
KABI**

[WATCH VIDEO](#)

# AJNR

## **Association of Early CT Abnormalities, Infarct Size, and Apparent Diffusion Coefficient Reduction in Acute Ischemic Stroke**

Diederik M. Somford, Michael P. Marks, Vincent N. Thijs  
and David C. Tong

This information is current as  
of August 11, 2025.

*AJNR Am J Neuroradiol* 2004, 25 (6) 933-938  
<http://www.ajnr.org/content/25/6/933>

# Association of Early CT Abnormalities, Infarct Size, and Apparent Diffusion Coefficient Reduction in Acute Ischemic Stroke

Diederik M. Somford, Michael P. Marks, Vincent N. Thijs, and David C. Tong

**BACKGROUND AND PURPOSE:** Diffusion-weighted (DW) imaging is more sensitive for early ischemia than CT, and apparent diffusion coefficient (ADC) mapping permits quantification of the severity of cytotoxic edema. We examined the relationship between early CT findings, ischemic lesion volume on DW images, and edema subtype.

**METHODS:** Patients in whom early signs of ischemia were detected on baseline CT scans were scored CT positive. Baseline DW lesion volumes were compared between the CT-positive and CT-negative patients. In CT-positive patients, we outlined the CT-positive part of the DW lesion and transferred these regions of interest to the corresponding DW sections. The ADC values of the outlined CT-positive areas were then compared with the ADC values of the CT-negative areas within patients. Lesions with significantly increased T2 hyperintensity were excluded to correct for the effect of early vasogenic edema on ADC measurements.

**RESULTS:** Twenty-four patients with cerebral ischemia in whom both CT and DW imaging were performed within 8 hours of symptom onset were entered into the study. Patients with early CT signs of infarction ( $n = 12$ ) had significantly larger DW lesion volumes than did patients without early CT abnormalities (mean volume, 62.8 versus 14.6 mL;  $P = .002$ ). In patients displaying early CT abnormalities, CT-positive regions of the DW lesion had lower relative ADC (rADC) values than did the CT-negative regions, when lesions with significant T2 hyperintensity were excluded (mean rADC, 0.65 versus 0.75;  $P = .037$ ).

**CONCLUSION:** These findings support the hypothesis that early CT signs of infarction indicate more extensive and severe cerebral ischemia, as reflected by lower ADC.

CT findings of early abnormalities that represent the entire ischemic lesion or part of it can be observed in patients with acute stroke (1–5). CT findings of hypoattenuation are thought to represent an increase in the net water content of the involved brain parenchyma (6). This increase in water content could be related to cytotoxic edema, vasogenic edema, or both. In patients with stroke, extended early signs of infarction at CT are known to be associated with a more severe neurologic deficit on admission (7) and a worse prognosis (2, 3, 8). Furthermore, it has been reported that early CT signs of infarction are associated with larger subsequent infarct volumes (3),

symptomatic and nonsymptomatic hemorrhagic transformation (9, 10), neurologic deterioration during the first hours of stroke (11), and fatal brain swelling (12). In the European Cooperative Acute Stroke Study (ECASS) I trial, patients displaying early CT hypoattenuation involving more than 33% of the middle cerebral artery (MCA) territory were observed to be at increased risk of hemorrhagic transformation when treated with recombinant tissue plasminogen activator (rt-PA) compared with those treated with placebo (1, 13).

Diffusion-weighted (DW) imaging assesses the mobility of water. Severe cerebral hypoperfusion causes a restriction in the diffusion capacity of water due to cytotoxic edema and leads to an increased signal intensity on DW images (14–18). Increased signal intensity is also observed when the blood-brain barrier is disrupted. These two situations can be differentiated by calculating the apparent diffusion coefficient (ADC), a quantitative assessment of the diffusion capacity of water. When predominant cytotoxic edema is present, ADC levels are lower; by contrast, when the blood-brain barrier is disrupted, vasogenic

Received October 9, 2003; accepted after revision November 24.

Data from this report presented at the 27th International Stroke Conference, San Antonio, Texas, February 7–9, 2002.

From the Stanford Stroke Center, Palo Alto, CA (D.M.S., M.P.M., V.N.T., D.C.T.); the University Medical Center, Utrecht, the Netherlands (D.M.S.); and the UZ Gasthuisberg, Katholieke Universiteit Leuven, Belgium (V.N.T.).

Address correspondence to David C. Tong, Stanford Stroke Center, 701 Welch Road, 325B, Palo Alto, CA 94304.

FIG 1. Section of interest 1, level of basal ganglia. Imaging of patient 4. Clockwise: CT,  $b = 0$ , DW images and ADC map. Tissue involved on CT scan has been outlined on the  $b = 0$  image and transferred to the ADC map.



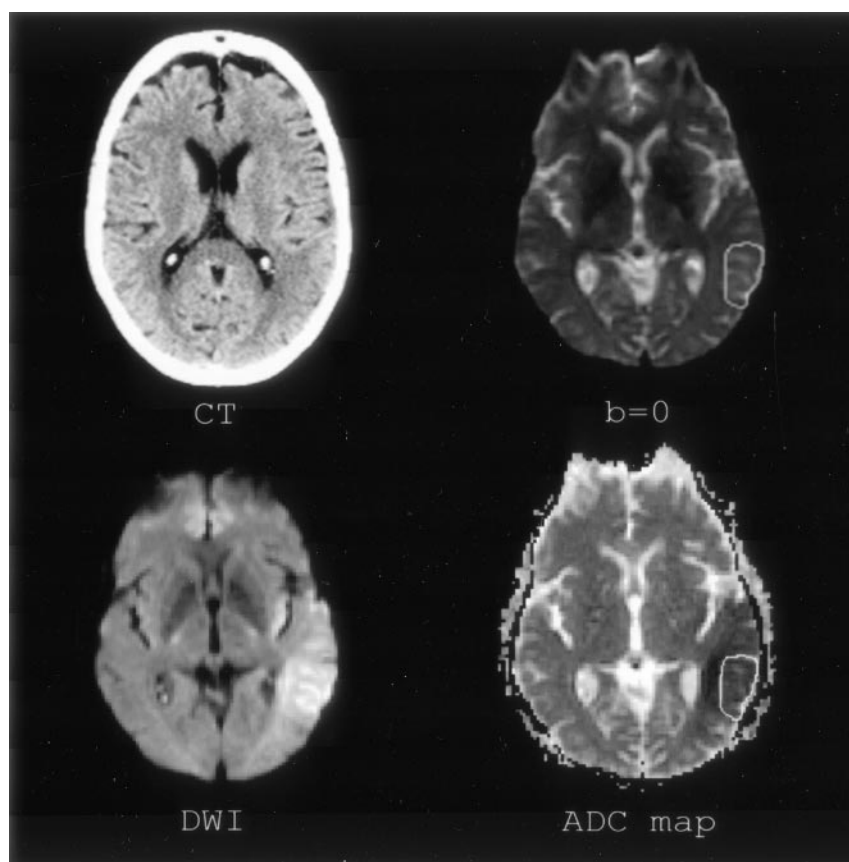

edema develops, raising the ADC. DW imaging is more sensitive in the detection of early ischemic changes than is CT or conventional T2-weighted MR imaging (17–20).

The purpose of our study was to determine the relationship between the presence of early CT hypoattenuation and changes on DW images and ADC parameters in acute stroke. We hypothesized that patients with early findings of CT hypoattenuation would have larger lesion volumes on DW images than would patients without early CT abnormalities. We also assessed whether areas of early CT hypoattenuation corresponded to areas with more severe cytotoxic edema.

## Methods

### Patients

Patients with acute ischemic stroke who were entered into the Stanford Stroke Center database between July 1996 and October 2000, and who initially presented with anterior circulation stroke symptoms, were eligible. Patients fulfilling the following criteria were eligible: 1) initial CT performed within 6 hours of symptom onset and 2) DW imaging performed within 8 hours of symptom onset. Patients were excluded if the interval between CT and DW imaging exceeded 4 hours or if findings on neurologic examination returned to normal before completion of all imaging procedures. Patients with evidence of hemorrhagic transformation on baseline CT scans were also excluded. Neurologic deficits on admission were assessed in all patients by using the National Institutes of Health Stroke Scale (NIHSS) (21).

### Imaging

CT scans were obtained on a HiSpeed CT scanner (General Electric, Milwaukee, WI). Contiguous axial sections of 5 mm were acquired, producing between 25 and 30 images for each series.

MR imaging was performed with a 1.5-T GE Signa Magnet (acquisitions, 16 sections; section thickness, 2.5 mm; intersection gap, 5 mm). For each section, two diffusion weightings ( $b = 0$ ;  $b = 849 \text{ mm}^2/\text{s}$ ) were applied along the  $x$ ,  $y$ , and  $z$  axes. Three DW images were averaged to yield an average isotropic DW image. Three ADC maps were calculated and subsequently averaged to yield a conventional trace ADC map. The  $b = 0$  images were used as T2-weighted images. Data analysis was performed on a Sun Sparc workstation (Sun, Palo Alto, CA) by using MRVision software (MRVision, Menlo Park, CA).

### Processing

**Measurement of Initial DW Lesion Volume.**—The area of DW abnormality was outlined on the MR series by two observers (D.S. and V.T.). To calculate the total DW lesion volume for each patient, the areas of DW abnormality were summed and multiplied by section thickness (2.5 mm) and intersection gap (5 mm). The average of the two volume measurements was used as the volume of the ischemic lesion on baseline DW images.

**Measurement of Region of Interest on DW Images.**—A semi-automated method was used to determine the extent of the ischemic lesion on DW images obtained in patients with early CT signs of ischemia on two representative sections of interest; one at the level of the basal ganglia and one just rostral to the basal ganglia (Figs 1 and 2). We first measured in arbitrary units the mean signal intensity of a rectangular reference region placed within contralateral nonischemic brain tissue opposite to the center of the ischemic lesion, carefully excluding

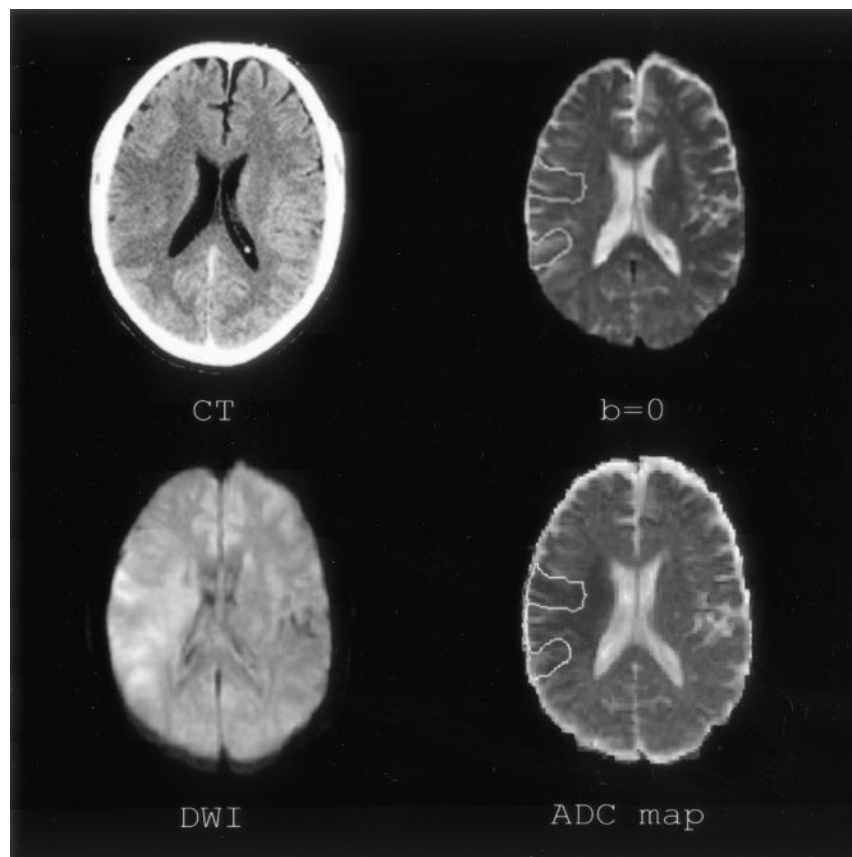

FIG 2. Section of interest 2, rostral to basal ganglia. Imaging of clockwise: CT,  $b = 0$ , DW images, and ADC map.

volumes of CSF or basal ganglia tissue. All pixels within the affected hemisphere with increased signal intensity of more than 3 SD above mean signal intensity of this rectangular area were considered to represent ischemic brain tissue.

**Transfer of CT Abnormality to the DW Lesion.**—Two investigators, a stroke neurologist (D.T.) and a neuroradiologist (M.M.), evaluated the baseline CT scans obtained in all patients for the presence of early abnormalities indicating ischemia. During this CT evaluation, the observers were provided with a short clinical history, consisting of the age and sex of the patient, known remote ischemic events (transient ischemic attack and stroke), as well as the side of stroke symptoms. Consequently, the observers were asked to outline the area of early hypoattenuation at CT in a joint session. This area of early CT abnormality was then transferred from the CT scan to the corresponding brain region at MR imaging. To correct for the different planes through which the two imaging techniques were obtained, we asked the observers to outline which part of the ischemic DW lesion on the two sections of interest was involved at CT. To avoid the identification of areas with more severe hyperintensity on DW images as primarily involved at CT, we presented the observers with  $b = 0$  images on which only the contour of the ischemic DW lesion was present. In this way, a region of interest was obtained, reflecting the ischemic area as abnormal on CT and DW images ( $DW_{CT+}$ ) as well as the part of the ischemic lesion that was normal on CT but abnormal on DW images ( $DW_{CT-}$ ).

**ADC Measurements.**—The mean ADC was measured for the entire DW lesion, within the  $DW_{CT+}$  region and within the  $DW_{CT-}$  region for each section and consequently divided by the mean ADC of a reference region within the nonischemic hemisphere to obtain relative ADC (rADC) values.

**Measurement of T2-Weighted Ratio.**—We measured the mean signal intensity in arbitrary units of the ischemic DW lesion on images obtained without diffusion weighting ( $b = 0$ ) and divided this signal intensity by the mean signal intensity

obtained in the unaffected mirror region to obtain a T2 signal intensity ratio, thus assessing the lesion's T2-weighted effect for the two sections of interest in every patient.

#### Statistics

We used the Student  $t$  test to detect imbalances in distribution of baseline characteristics between patient groups. rADC values of the CT-positive part of the DW lesion were compared with the CT-negative part in patients who displayed early signs of infarction on CT scans.

The Wilcoxon signed rank test for nonparametric analysis of data were used for this analysis. Statistics were performed at a 95% level of confidence.

#### Results

Thirty patients fulfilled the inclusion criteria. Four patients were excluded, because the interval between CT and MR imaging exceeded 4 hours. Two additional patients who had normal findings on neurologic examination before the end of imaging were also excluded, leaving 24 patients for analysis.

The mean age of these patients was 70.2 years. Fifty-four percent were female. The mean baseline NIHSS score was 14.0 (range, 4–40). Ten patients were treated with thrombolytics between the performance of CT and MR imaging.

DW hyperintensities were identified in 19/24 (79%) patients at the level of the basal ganglia and the thalamus and in 16/24 (67%) patients at the section level immediately rostral to the basal ganglia. The mean baseline DW lesion volume was 38.6 mL.

Patient characteristics, NIHSS on admission, imaging data, excluding lesions with significant T2 shine-through

Subject (No.)	Age (y)	Sex	Side	NIHSS	Delay (min)	
					CT	MR
1	43	Male	Right	14	117	315
2	82	Male	Right	10	232	361
3	84	Female	Right	12	246	451
4	80	Male	Left	17	187	256
5	74	Female	Left	8	217	284
6	74	Female	Right	14	60	211
7	53	Male	Left	4	88	248
8	69	Male	Right	9	191	336
9	51	Male	Right	22	155	242
10	70	Female	Right	18	252	428

Note.—NIHSS indicates National Institutes of Health Stroke Scale (0–42); rADC, relative apparent diffusion coefficient; DW<sub>CT+</sub>, CT-positive part of the DW lesion; DW<sub>CT-</sub>, CT-negative part of the DWI lesion.

Twelve of 24 patients had early abnormalities on their baseline CT scan as judged by both observers. Patients with early CT abnormalities (CT-positive group) did not differ significantly with respect to age or sex from the patients without early CT signs (CT-negative group). The baseline NIHSS scores were not significantly different between groups (mean NIHSS score of 12.5 in CT-positive patients versus 15.6 in CT-negative patients;  $P = .34$ ).

In contrast, the baseline DW lesion volume was significantly larger in CT-positive patients than in CT-negative patients (mean 62.8 mL  $\pm$  46.2 vs 14.6 mL  $\pm$  14.9;  $P = .002$ ). On average, CT-positive patients underwent CT 188.1 minutes after symptom onset, whereas CT-negative patients underwent CT 109.0 minutes after symptom onset ( $P = .009$ ). The delay between initial CT and the first DW imaging session was significantly shorter in the CT-positive group (mean delay of 130.4  $\pm$  50.9 minutes vs 182.4  $\pm$  41.5 minutes;  $P = .012$ ). All 12 CT-positive patients had a DW abnormality within one of the two sections of interest. Eight of twelve (75%) CT-negative patients had DW hyperintensity on either of the sections of interest. The mean rADC value of the ischemic area in these 20 patients on the two sections of interest was 0.75  $\pm$  0.09.

Although the mean time between CT and MR imaging was significantly longer between the rt-PA (rt-PA+) versus non-rt-PA (rt-PA-) treated patients (190  $\pm$  33 versus 132  $\pm$  51 minutes;  $P = .005$ ), there was no significant difference in rADC values between the two groups (rt-PA+ of 0.81  $\pm$  0.08 versus rt-PA- of 0.73  $\pm$  0.11;  $P = .10$ ).

In the 12 patients with early CT hypoattenuation, the DW abnormality comprised both DW<sub>CT+</sub> and DW<sub>CT-</sub> regions. The rADC values were not significantly different between DW<sub>CT+</sub> areas and DW<sub>CT-</sub> areas (mean rADC 0.71  $\pm$  0.18 in DW<sub>CT+</sub> vs 0.74  $\pm$  0.10 in DW<sub>CT-</sub>;  $P = .530$ ) in these patients. The  $b = 0$  intensity was slightly increased in regions of DW hyperintensity compared with the unaffected site (mean  $b = 0$  ratio 1.08  $\pm$  0.14). Four lesions had a significantly increased  $b = 0$  ratio ( $>2$  SD above the mean of the entire group). When we excluded the

sections that exhibited lesions with a severely increased  $b = 0$  ratio in the patients displaying early abnormalities at CT, a significant difference in rADC values was found in the remaining 10 patients between DW<sub>CT+</sub> areas and DW<sub>CT-</sub> areas (mean rADC 0.65  $\pm$  0.12 in DW<sub>CT+</sub> versus 0.75  $\pm$  0.10 in DW<sub>CT-</sub>;  $P = .037$ ) within patients (Table). In these 10 patients, the delay from symptom onset to CT was on average 174.5  $\pm$  67.4 minutes compared with 196.0  $\pm$  97.0 minutes in patients with a significant increase of the  $b = 0$  ratio ( $P = .705$ ), and the mean interval from CT to MR was 138.7  $\pm$  50.2 minutes versus 115.8  $\pm$  59.7 minutes ( $P = .529$ ). None of the four patients who displayed early T2 shine-through were treated with thrombolysis between performance of CT and MR imaging.

## Discussion

Using positron-emission tomography, Grond et al (22) reported larger volumes of critically hypoperfused tissue in the cerebral cortex of patients with early CT hypoattenuation compared with patients without early CT signs. Few studies have examined the correlation of early infarct signs on CT scans and findings on DW images and ADC maps. Kucinski et al (23) compared the mean ADC values on DW images and HU on CT scans between the affected and nonaffected hemisphere and reported a correlation between reduced ADC values and CT attenuation decrease in patients with acute stroke. In this study, we expanded on these observations by separately analyzing the CT-positive and CT-negative parts of the ischemic DW lesion to further investigate the underlying mechanism of significant CT hypoattenuation as measured by DW imaging and ADC values.

Hypoattenuation on CT scans in patients with stroke is believed to be caused by increased water content of the ischemic tissue (6), and it has been hypothesized that this hypoattenuation represents extended early cytotoxic edema in the first hours after the onset of stroke symptoms (24). Reversibility of early CT signs is rare (25, 26), although a false reso-



lution of CT signs may result in transient isoattenuation of an infarct to surrounding brain tissue during evolution from the acute to the chronic state (27, 28). It is doubtful, however, that this had a significant effect on our results, because this usually occurs many hours to days after stroke onset.

The evolution of ADC and DW abnormalities in acute stroke has been extensively studied in animal models as well as in humans (29–32). Although the DW signal intensity remains hyperintense in the first few weeks after symptom onset, the ADC values change from low signal intensity (hypointensity) in the first few days to high signal intensity (hyperintensity) usually after 7–10 days. This has been hypothesized to reflect a gradual shift from extensive cytotoxic edema due to acute cellular energy failure or to vasogenic edema due to blood brain–barrier disruption resulting in a net fluid shift from the intracellular to the extracellular space. Accelerated blood brain–barrier disruption due to severe ischemia or thrombolytics could theoretically cause a more rapid transition from very low ADC values to pseudonormal or high ADC values (33).

In our final analysis, we excluded lesions with a predominant T2-weighted effect. T2-weighted MR hyperintensity in ischemic infarction is thought to represent vasogenic edema and may appear within hours after symptom onset in specific cases (34). Early vasogenic edema in stroke patients has been postulated to be due to early reperfusion of the ischemic area in tissue with a disrupted blood–brain barrier. Jaillard et al (35) describe a potential duality in the evolution of early CT lesions. They reported DW lesions significantly smaller than early CT abnormalities in 7/16 (43%) patients. They concluded that in these cases early CT hypoattenuation could identify reversible brain injury. We believe that this finding might be attributed to early fluid entrance into tissue at risk, consequently resulting in vasogenic edema, which would appear as hypoattenuation on CT but might have disappeared on follow-up DW images several hours later. The mean interval between CT and MR imaging of more than 5 hours in these seven patients could have enhanced this effect of vasogenic edema. In our study, we might be correcting for this confounding effect by excluding patients with marked T2-weighted effects.

We hypothesized that ischemic infarction visible on early CT scans represents regions of impaired diffusion and therefore displays lower ADC values than do regions of infarction not represented by early hypoattenuation or mass effect on CT scans. Because DW lesions have been reported to be reversible in specific cases (36), whereas CT lesions have been found to be irreversible in most cases (2), ischemic tissue not visible on early CT scans is more likely to be rescued by acute aggressive treatment. Indeed, we found early CT abnormalities to represent areas of significantly lower ADC values on DW images compared with DW abnormalities not visible on CT scans in specific patients. In addition, we found that positive CT scans are correlated with larger lesion size on DW images.

These findings support the hypothesis that early CT signs of infarction indicate more severe cerebral ischemia, which is less likely to respond to therapy. Furthermore, ischemic regions with lower ADC values have been reported to be at greater risk of hemorrhagic transformation, one of the most feared complications of thrombolytic treatment (37).

The main limitations of our study were its small sample size and the absence of coregistration of CT and MR imaging. There was also a relatively long delay between performance of CT and MR imaging. Therefore, the pathophysiologic state of the tissue imaged might have been different at the two time points. In addition, several patients were treated with thrombolytics between the CT and MR imaging, thus increasing chances that early reperfusion might have taken place during this period. This could explain our inability to detect a relationship between low ADC values and CT hypoattenuation in the entire cohort.

Further research will need to focus on the correlation between the specific values of DW imaging and perfusion-weighted imaging associated with early CT findings. Ideally, a voxel-by-voxel analysis after spatial coregistration of the imaging modalities should be performed. This could potentially generate data on the thresholds of ADC reduction associated with CT-detected hypoattenuation. The current data, however, suggest that CT-detected hypoattenuation identifies only a portion of the most severely affected brain tissue in acute infarction and implies that DW imaging will be necessary to best appreciate the extent and severity of cerebral ischemia in patients with acute stroke. Whether newer CT techniques such as CT perfusion will further aid in the differentiation of reversibly versus irreversibly affected tissue remains to be seen and will require further careful investigation.

## Conclusion

Consistent with our hypothesis, we found that patients with acute ischemic stroke who display early CT abnormalities have larger initial DW lesion volumes than do patients without early ischemic signs on CT; however, contrary to our expectations, areas of the ischemic DW lesion volumes seen on CT scans did not possess lower ADC values than areas of ischemic tissue on DW images that were not abnormal on CT scans. Nevertheless, after excluding lesions that exhibited significant vasogenic edema as detected by increased signal intensity on T2-weighted MR images, significantly lower ADC values were identified.

## Acknowledgments

We thank Stephanie Kemp, for her help in retrieving essential patient data, and Dr. Michael Moseley, for his advice on the methods used in our study.

## References

1. Von Kummer R, Allen KL, Holle R, et al. **Acute stroke: usefulness of early CT findings before thrombolytic therapy.** *Radiology* 1997; 205:327–333
2. Von Kummer R, Bourquin H, Bastianello S, et al. **Early prediction**

- of irreversible brain damage after ischemic stroke at CT. *Radiology* 2001;219:95–100
3. Moulin T, Cattin F, Crepin-Leblond T, et al. Early CT signs in acute middle cerebral artery infarction: predictive value for subsequent infarct locations and outcome. *Neurology* 1996;47:366–375
  4. Dippel DWJ, Du Ry van Beest Holle M, van Kooten F, Koudstaal PJ. The validity and reliability of signs of early infarction on CT in ischaemic stroke. *Neuroradiology* 2000;42:629–633
  5. Grotta J. Early CT changes of ischemia: limitations of what we know. *J Neurol Sci* 2000;173:1–2
  6. Unger E, Littlefield J, Gado M. Water content and water structure in CT and MR signal changes: possible influence in detection of early stroke. *AJNR Am J Neuroradiol* 1988;9:687–691
  7. Scott JN, Buchan AM, Sevick RJ. Correlation of neurologic dysfunction with CT findings in early acute stroke. *Can J Neurol Sci* 1999;26:182–189
  8. Fiorelli M, Toni D, Bastianello S, et al. Computed tomography findings in the first few hours of ischemic stroke: implications for the clinician. *J Neurol Sci* 2000;173:10–17
  9. Larrue V, von Kummer R, del Zoppo G, Bluhmki E. Hemorrhagic transformation in acute ischemic stroke: potential contributing factors in the European Cooperative Acute Stroke Study. *Stroke* 1997;28:957–960
  10. Jaillard A, Cornu C, Durieux A, et al. Hemorrhagic transformation in acute ischemic stroke: the MAST-E study. MAST-E Group. *Stroke* 1999;30:1326–1332
  11. Davalos A, Toni D, Iweins F, et al. Neurological deterioration in acute ischemic stroke: potential predictors and associated factors in the European Cooperative Acute Stroke Study (ECASS) I. *Stroke* 1999;30:2631–2636
  12. Krieger DW, Demchuk AM, Kasner SE, et al. Early clinical and radiological predictors of fatal brain swelling in ischemic stroke. *Stroke* 1999;30:287–292
  13. Hacke W, Kaste M, Fieschi C, et al. Intravenous thrombolysis with recombinant tissue plasminogen activator for acute hemispheric stroke: the European Cooperative Acute Stroke Study (ECASS). *JAMA* 1995;274:1017–1025
  14. Moseley ME, Cohen Y, Mintorovitch J, et al. Early detection of regional cerebral ischemia in cats: comparison of diffusion- and T2-weighted MRI and spectroscopy. *Magn Reson Med* 1990;14:330–346
  15. Moseley ME, Kucharczyk J, Mintorovitch J, et al. Diffusion-weighted MR imaging of acute stroke: correlation with T2-weighted and magnetic susceptibility-enhanced MR imaging in cats. *AJNR Am J Neuroradiol* 1990;11:423–429
  16. Warach S, Chien D, Li W, Ronthal M, Edelman RR. Fast magnetic resonance diffusion-weighted imaging of acute human stroke. *Neurology* 1992;42:1717–1723
  17. Lovblad KO, Laubach HJ, Baird AE, et al. Clinical experience with diffusion-weighted MR in patients with acute stroke. *AJNR Am J Neuroradiol* 1998;19:1003–1004
  18. Van Everdingen KJ, van der Grond J, Kappelle LJ, et al. Diffusion-weighted magnetic resonance imaging in acute stroke. *Stroke* 1998;29:1783–1790
  19. Tong DC, Yenari MA, Albers GW, et al. Correlation of perfusion- and diffusion-weighted MRI with NIHSS score in acute (<6.5 hour) ischemic stroke. *Neurology* 1998;50:864–870
  20. Lansberg MG, Albers GW, Beaulieu C, Marks MP. Comparison of diffusion-weighted MRI and CT in acute stroke. *Neurology* 2000;54:1557–1561
  21. Brott T, Adams HP Jr., Olinger CP, et al. Measurements of acute cerebral infarction: a clinical examination scale. *Stroke* 1989;20:864–870
  22. Grond M, von Kummer R, Sobesky J, et al. Early x-ray hypodensity of brain parenchyma indicates extended critical hypoperfusion in acute stroke. *Stroke* 2000;31:133–138
  23. Kucinski T, Väterlein O, Glauche V, et al. Correlation of apparent diffusion coefficient and computed tomography density in acute ischemic stroke. *Stroke* 2002;33:1786–1791
  24. Del Zoppo GJ, von Kummer R, Hamann GF. Ischaemic damage of brain microvessels: inherent risk for thrombolytic treatment in stroke. *J Neurol Neurosurg Psychiatry* 1998;65:1–9
  25. Gholkar A, Davis M, Barer D, Mendelow AD. Early computed-tomography abnormalities in acute stroke. *Lancet* 1998;351:679
  26. Buttner T, Uffman M, Gunes N, Koster O. Early CCT signs of supratentorial brain infarction: clinico-radiological correlations. *Acta Neurol Scand* 1997;96:317–323
  27. Skriver EB, Olsen T. Transient disappearance of cerebral infarcts on CT scan, the so-called fogging effect. *Neuroradiology* 1981;22:61–65
  28. Chalela JA, Kasner S. The fogging effect. *Neurology* 2000;55:315
  29. Schlaug G, Siewert B, Benfield A, et al. Time course of the apparent diffusion coefficient (ADC) abnormality in human stroke. *Neurology* 1997;49:113–119
  30. Lutsep HL, Albers GW, de Crespigny A, et al. Clinical utility of diffusion-weighted magnetic resonance imaging in the assessment of ischemic stroke. *Ann Neurol* 1997;41:565–566
  31. Marks MP, de Crespigny A, Lentz D, et al. Acute and chronic stroke: navigated spin-echo diffusion-weighted MR imaging. *Radiology* 1996;199:403–408
  32. Warach S, Gaa J, Siewert B, et al. Acute human stroke studied by whole brain echo planar diffusion-weighted magnetic resonance imaging. *Ann Neurol* 1995;37:231–241
  33. Marks MP, Tong DC, Beaulieu C, et al. Evaluation of early reperfusion and IV tPA therapy using diffusion- and perfusion-weighted MRI. *Neurology* 1999;52:1792–1798
  34. Loubinoux I, Volk A, Borredon J, et al. Spreading of vasogenic edema and cytotoxic edema assessed by quantitative diffusion and T2 magnetic resonance imaging. *Stroke* 1997;28:419–426
  35. Jaillard A, Hommel M, Baird AE, et al. Significance of early CT signs in acute stroke. *Cerebrovasc Dis* 2002;13:47–56
  36. Kidwell CS, Alger J, di Salle F, et al. Diffusion MRI in patients with transient ischemic attacks. *Stroke* 1999;30:2762–2763
  37. Tong DC, Adami A, Moseley ME, Marks MP. Relationship between apparent diffusion coefficient and subsequent hemorrhagic transformation following acute ischemic stroke. *Stroke* 2000;31:2378–2384