



Discover Generics

Cost-Effective CT & MRI Contrast Agents



FRESENIUS
KABI

WATCH VIDEO

AJNR

Percutaneous Treatment of Pediatric Aneurysmal Bone Cyst at C1: A Minimally Invasive Alternative: A Case Report

Ansaar T. Rai and John J. Collins

AJNR Am J Neuroradiol 2005, 26 (1) 30-33

<http://www.ajnr.org/content/26/1/30>

This information is current as
of June 29, 2025.

Case Report

Percutaneous Treatment of Pediatric Aneurysmal Bone Cyst at C1: A Minimally Invasive Alternative: A Case Report

Ansaar T. Rai and John J. Collins

Summary: An 11-year-old girl presenting with neck pain was diagnosed as having an aneurysmal bone cyst involving the posterior arch of C1. Minimally invasive treatment was performed with percutaneous injections of calcitonin and methylprednisolone. Two injections separated in time by 2 months were performed with complete sclerosis and ossification of the cyst over a period of 6 months. Such percutaneous sclerosis offers an important primary therapeutic option or an adjunct to surgery of these otherwise vascular cystic masses and should be contemplated as the initial step in the treatment of these benign tumors, especially those in the spine where surgical treatment can involve complex resection and fixation procedures.

Aneurysmal bone cysts are expansile lytic bone lesions. The radiographic appearance of these lesions has been well documented on conventional radiographs, CT scans, and MR images. Numerous cases of pediatric aneurysmal bone cysts affecting the spine have been reported (1–3). Treatment of these lesions typically involves resection and curettage (4–6). Other strategies have included radiation therapy (7) and sclerotherapy (8). Angiographic findings of these lesions and preoperative embolization have been reported (9, 10).

The following is a case report discussing the presentation, imaging, and treatment of an 11-year-old girl with an aneurysmal bone cyst at the posterior arch of C1.

Case History

An 11-year-old girl presented with a 4-year history of increasing neck pain and headaches. Her neurologic examination in the clinic was normal. MR imaging showed an expansile lytic mass in the posterior arch of C1 with a predominantly fluid signal intensity and one or two small fluid-fluid levels. A thin-section CT revealed an expanded C1 lamina with thin eggshell cortical margin and small internal septation (Fig 1). The thin bony margin was causing some narrowing of the spinal canal. Radiographic diagnosis of aneurysmal bone cyst was entertained, with other possibilities such as osteoblastoma considered less likely.

Received April 27, 2004; accepted after revision May 6.

From the Departments of Radiology (A.T.R.) and Neurosurgery (J.J.C.), West Virginia University, Morgantown, WV.

Address correspondence to Ansaar T. Rai, MD, Department of Radiology, West Virginia University, P.O. Box 9235, Morgantown, WV 26506-9235.

© American Society of Neuroradiology

Because there was no neurologic compromise and no cervical spine instability, surgical excision and associated spine fixation was deemed unnecessary. The more traditional interventional radiology procedure of particle embolization was also excluded because of the additional risks in the upper cervical region of vertebrobasilar and spinal arterial embolization. An initial attempt at percutaneous ablation of the cyst was considered a reasonable minimally invasive alternative.

The percutaneous procedure was performed under general endotracheal anesthesia. Under CT guidance, a coaxial biopsy needle was passed through the expanded outer cortex into the cystic mass (Fig 2). Four milliliters of blood were easily aspirated. A core specimen of the deeper wall of the cyst was obtained without discernable osseous tissue. The easy return of blood reinforced the diagnosis of an aneurysmal bone cyst. A mixture of 200 IU of calcitonin and 125 mg of methylprednisone was gently injected into the aneurysmal bone cyst. Finally, DBX bone putty (Dentsply Friadent Ceramed, Lakewood, CO) was injected on the outer aspect of the puncture site in the cortex.

The patient had significant symptomatic relief after the injection, lasting for about 2 months with some return in pain after that. A second similar intralesional injection was performed. A CT scan at that time showed increased sclerosis within the cyst, which indicated response to treatment (Fig 3). The patient had continued improvement of her neck pain with a 6-month follow-up CT scan showing complete ossification of the aneurysmal bone cyst (Fig 4). She did have recurrence of some of her pain, especially in the occipital region, and her occipital neuralgia was presumed to be secondary to mass effect and compression against upper cervical nerve roots by the now ossified cyst. Laminectomy and excision of the aneurysmal bone cyst was performed. Final pathologic diagnosis was consistent with aneurysmal bone cyst wall. Over the next month or so, her neck pain and upper cervical radiculopathy resolved.

Discussion

Surgical treatment of spinal aneurysmal bone cysts, which can be very vascular, is technically challenging involving resection and curettage and spine fixation. These procedures carry the risk of significant blood loss, postoperative spinal deformity and the possibility of recurrence (1). Percutaneous intralesional injections offer the least invasive initial therapeutic option with more invasive surgical or endovascular strategies (3, 10, 11) reserved for resistant lesions. In this case, since the aneurysmal bone cyst involved the posterior arch of C1, the vascular supply would have likely been from either or both of the vertebral arteries with possibly some feeders from the external carotid system. Embolization of any feeders arising from the vertebral arteries carry the risk of inadvertent intracranial and spinal artery embolization with potentially devastating complications. In this case,

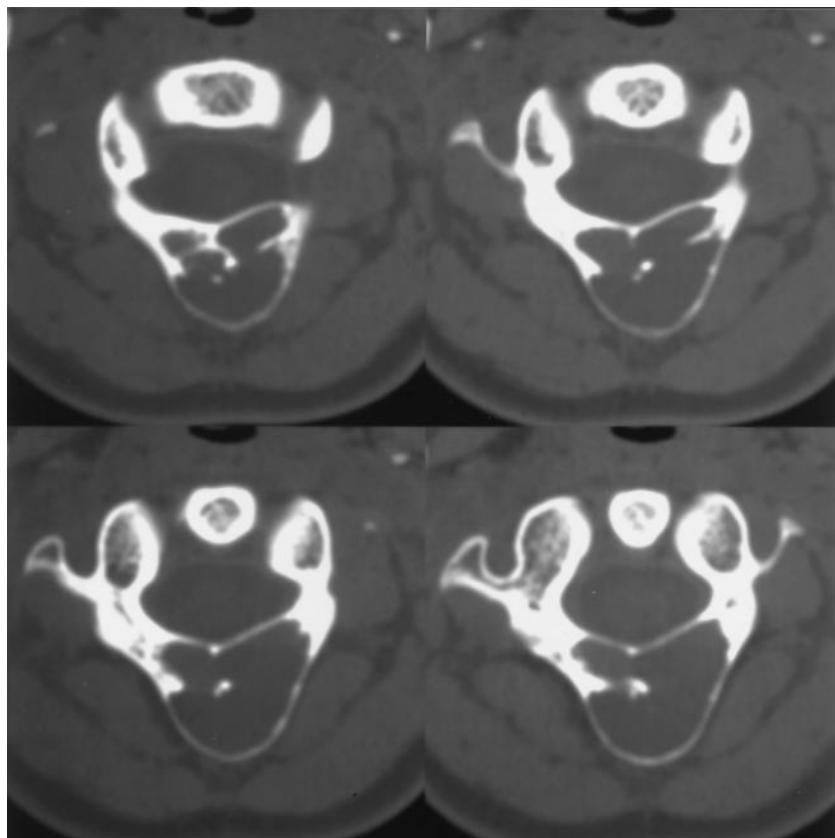

FIG 1. Thin-section axial images show the expansile lytic lesion at the posterior arch of C1

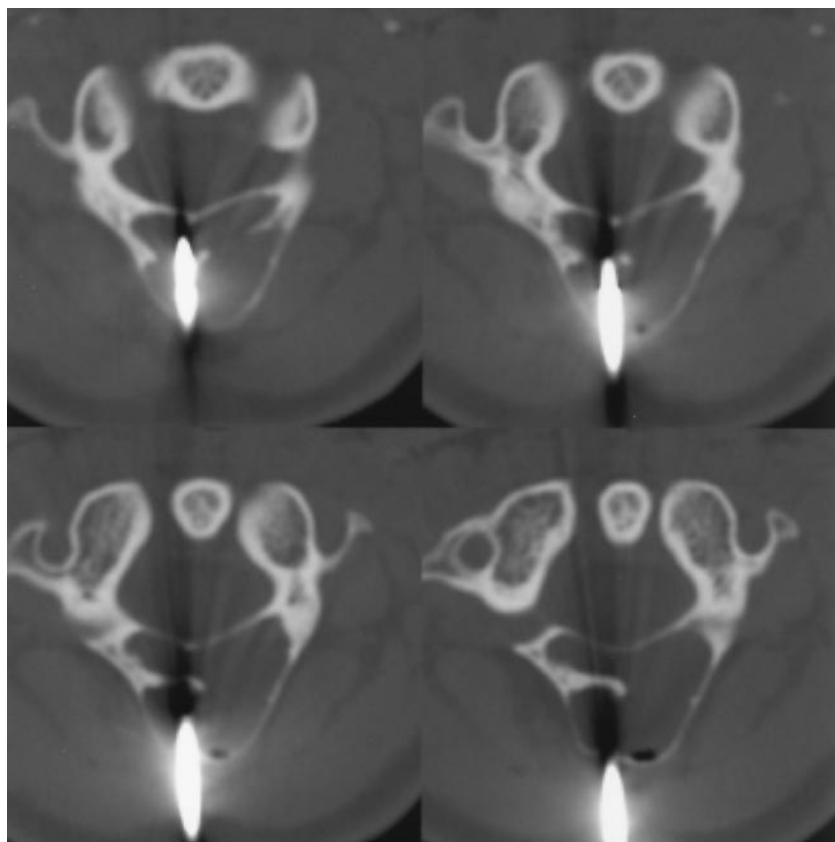

FIG 2. Axial CT images document the co-axial needle placement within the aneurysmal bone cyst.

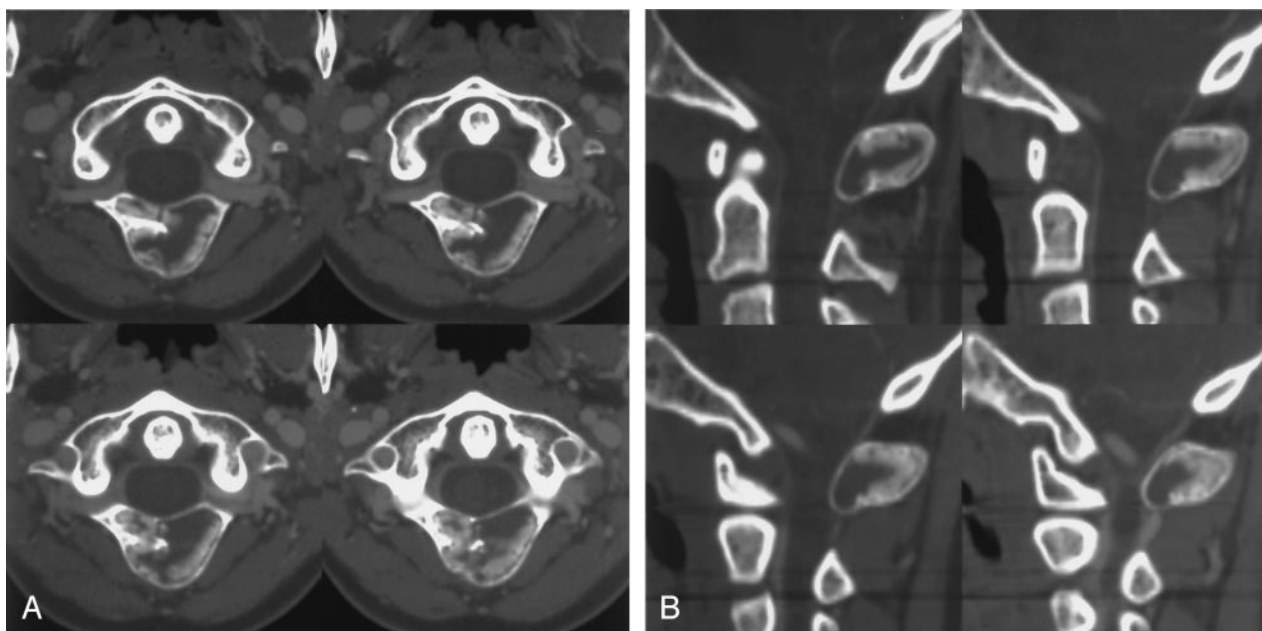

FIG 3. Axial (A) and sagittal (B) reformatted images 2 months after the first intralesional injection show sclerosis developing along the margins of the aneurysmal bone cyst.

FIG 4. Thin-section axial images about 6 months after the first injection show near-complete sclerosis.



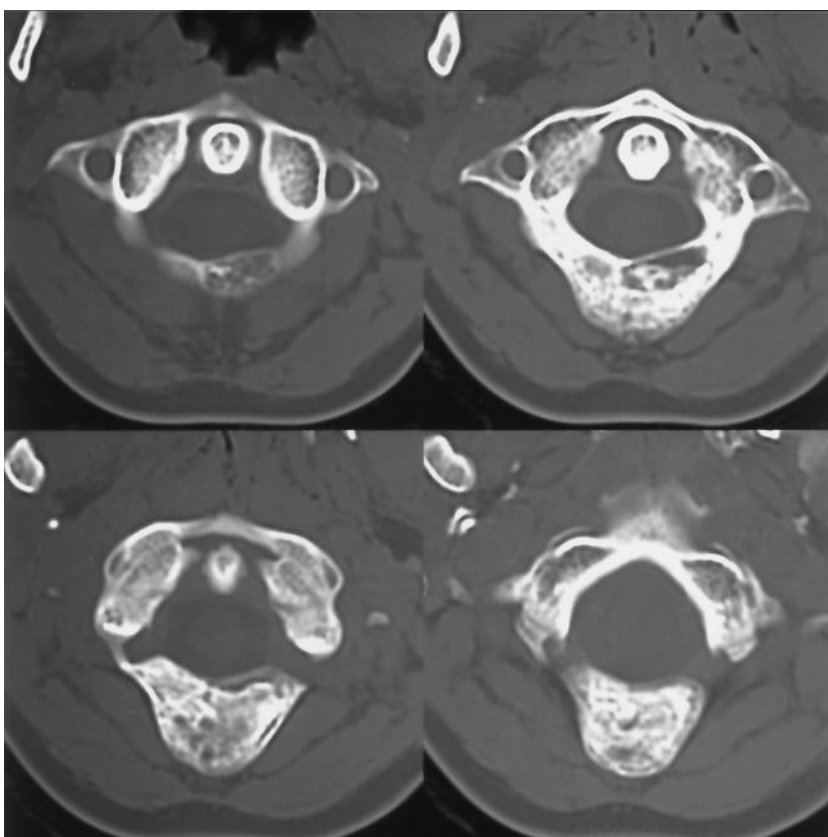

because of the patient's young age, the location of the lesion, the complex spine surgery involved and the risks of preoperative embolization, it was decided to start with the least invasive and complex procedure (percutaneous ablation) with embolization and surgery as an alternative if the initial treatment failed. Placement of a biopsy needle under CT guidance is

relatively safe as long as the cortical margin toward the spinal canal is not breached. Needle insertion should be planned in such a way that any potential bleeding should not compromise the spinal canal. Calcitonin inhibits osteoclastic activity and promotes trabecular bone formation. Methylprednisolone has an antiangiogenesis effect. The procedure we chose

has been previously described (12, 13). In our case there was fairly rapid sclerosis and stabilization of the lesion. Surgery performed for persistence radicular symptoms was relatively straight forward with partial laminectomy without the need for occipitocervical fixation and with minimal blood loss.

Conclusion

Image guided percutaneous sclerosis of spinal aneurysmal bone cysts offers a relatively safe, simple and minimally invasive option either as primary treatment or as an adjunct to surgery.

References

1. Seller K, Jager M, Kramer R, et al. **Occurrence of a segmental kyphosis after laminectomy of C2 for an aneurysmal bone cysts: course and treatment strategy.** *Z Orthop Ihre Grenzgeb* 2004;142:83–87
2. Arlet V, Rigault P, Padovani JP, et al. **Aneurysmal bone cysts in children: study of 28 cases.** *Rev Chir Orthop Reparatrice Appar Mot* 1987;73:337–348
3. Dekeuwer P, Odent T, Cadilhac C, et al. **Aneurysmal bone cyst of the spine in children: a 9-year follow-up of 7 cases and review of the literature.** *Rev Chir Orthop Reparatrice Appar Mot* 2003;89:97–106
4. Banczerowski P, Lipoth L, Vajda J, et al. **Surgery of ventral intradural midline cervical spinal pathologies via anterior cervical approach: our experience.** *Ideggyogy Sz* 2003;56:115–118
5. Boriani S, De Lure F, Campanacci L, et al. **Aneurysmal bone cyst of the mobile spine: report on 41 cases.** *Spine* 2001;26:27–35
6. Yousri B, Aboumaarouf M, El Andaloussi M. **Aneurysmal bone cyst in children: 17 cases.** *Rev Chir Orthop Reparatrice Appar Mot* 2003;89(4):338–345
7. Feigenberg SJ, Marcus RB, Zlotecki R, et al. **Megavoltage radiotherapy for aneurysmal bone cysts.** *Int J Radiat Oncol Biol Phys* 2001;49:1243–1247
8. Dubois J, Chigot V, Grimard G, et al. **Sclerotherapy in aneurysmal bone cysts in children: a review of 17 cases.** *Pediatr Radiol* 2003;33:365–372
9. DeRosa GP, Graziano GP, Scott J. **Arterial embolization of aneurysmal bone cyst of the lumbar spine: a report of two cases.** *J Bone Joint Surg Am* 1990;72:777–780
10. De Cristofaro R, Biagini R, Boriani S, et al. **Selective arterial embolization in the treatment of aneurysmal bone cyst and angioma of bone.** *Skeletal Radiol* 1992;21:523–527
11. de Kleuver M, van der Heul RO, Veraart BE. **Aneurysmal bone cyst of the spine: 31 cases and the importance of the surgical approach.** *J Pediatr Orthop B* 1998;7:286–292
12. Gladden ML Jr, Gillingham B, Hennrikus W, et al. **Aneurysmal bone cyst of the first cervical vertebrae in a child treated with percutaneous intralesional injection of calcitonin and methylprednisolone: a case report.** *Spine* 2000;25:527–530; discussion 531
13. Szendroi M, et al. **Calcitonin therapy of aneurysmal bone cysts.** *J Cancer Res Clin Oncol* 1992;119:61–65