



Get Clarity On Generics

Cost-Effective CT & MRI Contrast Agents



FRESENIUS
KABI

WATCH VIDEO

AJNR

This information is current as
of August 25, 2025.

Intraforaminal O₂-O₃ versus Periradicular Steroidal Infiltrations in Lower Back Pain: Randomized Controlled Study

Matteo Bonetti, Alessandro Fontana, Biagio Cotticelli,
Giorgio Dalla Volta, Massimiliano Guindani and Marco
Leonardi

AJNR Am J Neuroradiol 2005, 26 (5) 996-1000
<http://www.ajnr.org/content/26/5/996>

Intraforaminal O₂-O₃ versus Periradicular Steroidal Infiltrations in Lower Back Pain: Randomized Controlled Study

Matteo Bonetti, Alessandro Fontana, Biagio Cotticelli, Giorgio Dalla Volta, Massimiliano Guindani, and Marco Leonardi

BACKGROUND AND PURPOSE: Reports about steroids and oxygen-ozone therapy to treat lower back pain have been increasing. The purpose of our study was to compare the clinical outcomes in patients treated with infiltrations of O₂-O₃ gas or steroids at short-, medium-, and long-term follow-up.

METHODS: A total of 306 patients (166 with primarily disk disease, 140 with nondisk vertebral disease) with acute or chronic low back and sciatic nerve pain received a CT-guided intraforaminal infiltration of an O₂-O₃ gas mixture or an periradicular infiltration of steroids. Neurologists unaware of the type of treatment assessed the patients.

RESULTS: At 1-week follow-up, most patients had a complete remission of pain, regardless of the treatment. At 6-month follow-up, differences in favor of O₂-O₃ treatment were significant in patients with disk disease ($P = .0021$) but not in those without disk disease ($P = .0992$). Clinical outcomes were poor in 13 (15.1%) of 86 patients receiving O₂-O₃ infiltration and in 18 (22.5%) of 80 patients receiving steroid injection ($P = .2226$). Among patients without disk disease, six (8.6%) of 70 patients receiving O₂-O₃ infiltration but 21.4% of the patients receiving steroid injections had poor outcomes ($P = .0332$).

CONCLUSION: Oxygen-ozone treatment was highly effective in relieving acute and chronic lower back pain and sciatica. The gas mixture can be administered as a first treatment to replace epidural steroids.

Lower back pain with or without sciatic nerve involvement affects roughly 80% of the population at least once in their lifetime. In addition, lower back pain is the leading cause of lost working days, which has a major effect on national healthcare spending (1). Until 15 years ago, surgery was the treatment of choice, but conservative measures are now preferred in the wake of unsatisfactory surgical outcomes (2). Among the techniques adopted in the past decade to treat sciatic nerve pain caused by a herniated disk or non-diskal spinal disease (osteophytosis, spondylolysis, facet joint syndrome, etc.) are the periradicular infiltration of a steroid and the intraforaminal injection of

an O₂-O₃ gas mixture. Both methods have yielded encouraging results (3–7).

We compared the therapeutic effectiveness of these methods, undertaking a randomized controlled study in 306 patients with acute or chronic low back pain and sciatica. Patients were treated with either an intraforaminal infiltration of an O₂-O₃ gas mixture or the periradicular infiltration of steroid.

Methods

Between March 2001 and December 2003, 306 patients (178 men, 128 women; age range, 26–72 years; mean age, 48 years) with acute or chronic low back and sciatic nerve pain were treated. All patients provided informed consent. Patients received CT-guided infiltration of an O₂-O₃ gas mixture or a steroid, and they were told that both were effective treatments according to recent findings reported in medical literature.

On their enrollment, the name, date of birth, date of enrollment, date of treatment and clinical details were recorded for each patient. We recorded the type of pain, irradiation, paresthesias, presence of the Lasègue sign, degree of sensitivity, lower limb reflexes, plantar extension of the foot, and dorsal extension of the big toe. Their records also included details about the type of treatment given (steroid or O₂-O₃ mixture), but this information was withheld from the neurologists performing the follow-up assessment. Patients had acute or

Received June 28, 2004; accepted after revision August 19.

From the Department of Neuroradiology and Division of Neurology, Istituto Clinico Città di Brescia (M.B., A.F., G.D.V.), the Division of Neurology, Casa di Cura S. Anna (B.C., M.G.), and the Department of Neuroradiology Ospedale Bellaria, Bologna (M.L.), Italy.

Address reprint requests to Dr Matteo Bonetti, Servizio di Neuroradiologia, Istituto Clinico Città di Brescia, Via Gualla 15, I-25123 Brescia, Italy.



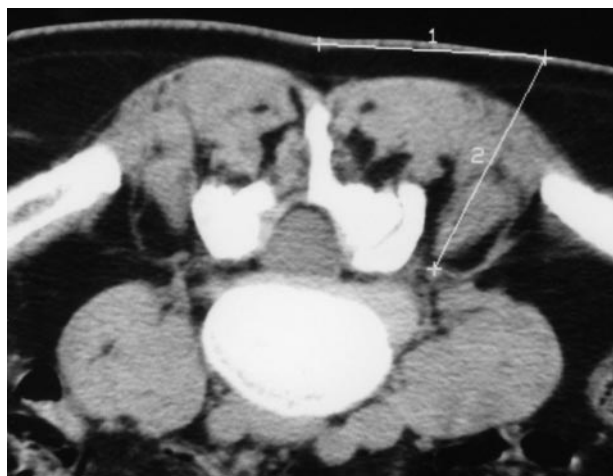

FIG 1. Preliminary CT measurements, periganglionic approach.

chronic low back pain and sciatica, which was unilateral or which radiated along the innervation territories of L3 (18 patients), L4 (89 patients), L5 (135 patients), or S1 (64 patients). The duration of their symptoms was 1–20 months. Six patients had previously received an epidural infiltration of steroids without a notable improvement in symptoms.

Patients with bilateral lower back and sciatic nerve pain and those with electromyographic features of neurogenic injury and/or denervation were excluded and advised to seek neurosurgical treatment.

Before their enrollment, all patients had undergone CT or MR imaging. On the basis of depicted neuroradiologic changes, patients were divided into two groups: the disk-disease group, or those with mainly disk disease (e.g., bulging disk, protrusion or extrusion; $n = 166$), and the non-disk-disease group, or those with nondisk vertebral disease (e.g., osteophytosis, spondylolysis, facet joints syndromes; $n = 140$). Of the 166 patients with disk disease, 80 were treated by means of steroid injection, whereas the remaining 86 received an infiltration of an O_2-O_3 gas mixture. Of the 140 patients without disk disease, 70 received steroid injections, and 70 were received infiltrations of the O_2-O_3 gas mixture.

In all patients, the injection site was disinfected, and local anesthesia applied by using an ethyl chloride spray. Infiltrations were done by specialist neuroradiologists at our institutions. The puncture site was identified on CT scans and marked on the patient's skin. The distance from this point to the foramen was subsequently measured (Fig 1).

A 22-gauge needle (Terumo, Leuven-Belgium) was positioned 2–3 mm from the foraminal region, close to the ganglion of the affected nerve root. A 9-cm needle was typically used, but longer needles were occasionally needed depending on the size of the patient. CT scanning was performed to check correct needle placement. This procedure was used for infiltrations of both the O_2-O_3 mixture and the steroid (Figs 2–4).

Infiltrations of steroid 2 mL (80 mg, Methylprednisolone acetate; Depomedrol, Pfizer, Italy) was completed without contrast medium, by paying special attention to the speed of infiltration. The procedure was completed slowly (over 1–2 minutes) to avoid the reflux of steroid along the needle trajectory. Patients with facet joint syndrome received injections into the surrounding joint capsule.

O_2-O_3 was infiltrated by injecting 3 mL of the gas mixture at a rate of 25 $\mu\text{g}/\text{mL}$ close to the neural foramen. The needle was then retracted a few millimeters and another 5 mL of the mixture was injected to involve the facet joint region. CT scans were used to check the correct distribution of the gas mixture in the foramen and facet joint. All treatments were performed by using equipment allowing the photometric detection of the

concentration of O_3 in the gas mixture (i.e., the device automatically corrected the change in concentration that occurred when the syringe was withdrawn), with constant pressure during the O_3 -intake operation. We observed no toxicity effects as the titanium, Teflon, glass, and silicon, which are inert to the O_3 , were in contact with the gas (CE mark class 1B Alnitex device [Alnitex Cremona, Italy]).

Teams of neuroradiologists (M.B., A.F., B.C.) from two hospitals performed the infiltrations in both groups of patients, and two neurologists (G.D.V., M.G.) blinded to the type of treatment performed the clinical follow-up. The neurologists assessed the short (1-week), medium (3-month) and long-term (6-month) outcomes of treatment by using a modified version of the McNab method. Outcomes were classified as excellent, which was the resolution of pain and return to activity before the onset of pain; good or satisfactory, which was a reduction of pain by 50% or more; or mediocre or poor, which was partial reduction of pain by 30% or less.

For statistical analysis, the χ^2 test was used.

Results

The Table summarizes the patients' outcomes. At short-term follow-up after treatment with steroid or O_2-O_3 , patients with disk disease (80% or 84.8%, respectively) and those without disk disease (78.5% or 80%, respectively) had a complete remission of pain. Therefore, good outcome were observed regardless of the treatment, although the difference was not statistically significant ($P = .4077$). At medium-term follow-up, 77.9% of the patients with disk disease and 78.5% of those without disk disease were pain free after O_2-O_3 infiltration, compared with 67.5% and 70%, respectively, of those treated with steroid ($P = .1318$ and $.2460$, respectively).

At long-term follow-up, 46 (57.5%) of 80 patients in the disk-disease group who were treated with Depomedrol deemed the clinical outcome to be excellent, as did 44 (62.8%) of 70 patients in the non-disk-disease group after steroid infiltration. After O_2-O_3 infiltration, 64 (74.4%) of 86 patients with disk disease reported complete remission of pain, as did 53 (75.8%) of 70 patients without disk disease. Differences in favor of O_2-O_3 treatment were significant in patients with disk disease ($P = .0021$) but not in those without disk disease ($P = .0992$).

In the disk-disease group, 13 (15.1%) of 86 patients treated with O_2-O_3 infiltration, and 18 (22.5%) of 80 patients treated with steroid injection deemed their clinical outcome poor ($P = .2226$). Among patients without disk disease, six (8.6%) of 70 patients receiving O_2-O_3 infiltration but 21.4% of the patients receiving steroid injections had poor outcomes ($P = .0332$).

Discussion

Our short-term outcomes were similar in both groups of patients, irrespective of the type of infiltration administered. The basis of this pain relief with steroid or O_2-O_3 infiltration appears to reflect be the origin of nerve root pain. Zennaro et al (8) reported that low back pain and sciatica have a neuritic origin, which reduces the role of disk herniation as the sole factor responsible for pain. In fact, episodes of back

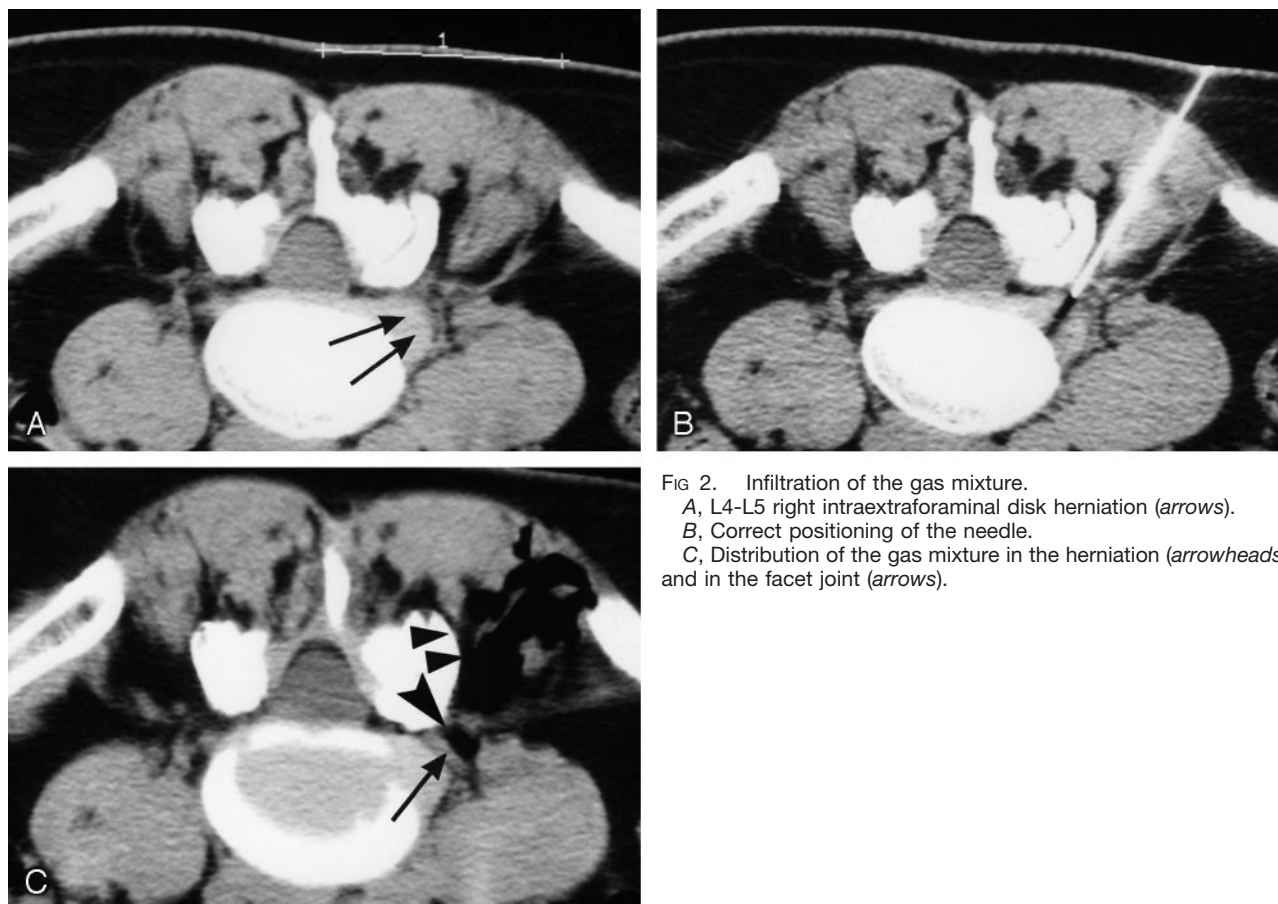

FIG 2. Infiltration of the gas mixture.
 A, L4-L5 right intraextraforaminal disk herniation (arrows).
 B, Correct positioning of the needle.
 C, Distribution of the gas mixture in the herniation (arrowheads) and in the facet joint (arrows).

pain and sciatica are linked to factors not strictly connected to the mechanical compression of the nerve root, but rather, they caused by a nonspecific inflammatory reaction to the autoantigens of the mucopolysaccharide matrix located on the disk surface and exposed to the immune system by migration of the disk nucleus beyond the natural barrier of the annulus fibrosus (2, 9). The inflammatory reaction is linked to release of lytic enzymes, such as E2 prostaglandins and A2 phospholipase. These enzymes are present in the peridiskal epidural adipose environment in quantities a hundred-fold higher in patients with disk herniation than in those with a bulging disk alone, confirming the postulated inflammatory origin of their pain (10–13).

In addition, larger amounts of herniated disk material is known to be linked to faster degeneration of the disk fragment, probably resulting from enhanced macrophage activity triggered by the strong inflammatory reaction (14). The resulting inflammation affects the root ganglion, namely, its nociceptive C fibers, increasing their mechanical sensitivity and giving rise to a painful stimulus. This effect also occurs by means of ephaptic transmission (i.e., functional contact among neuron fibers in which impulses jump to a contiguous inactive fiber not at the synapse but across the membrane) in the apparent absence of mechanical compression (15).

The rationale for anti-inflammatory treatment with

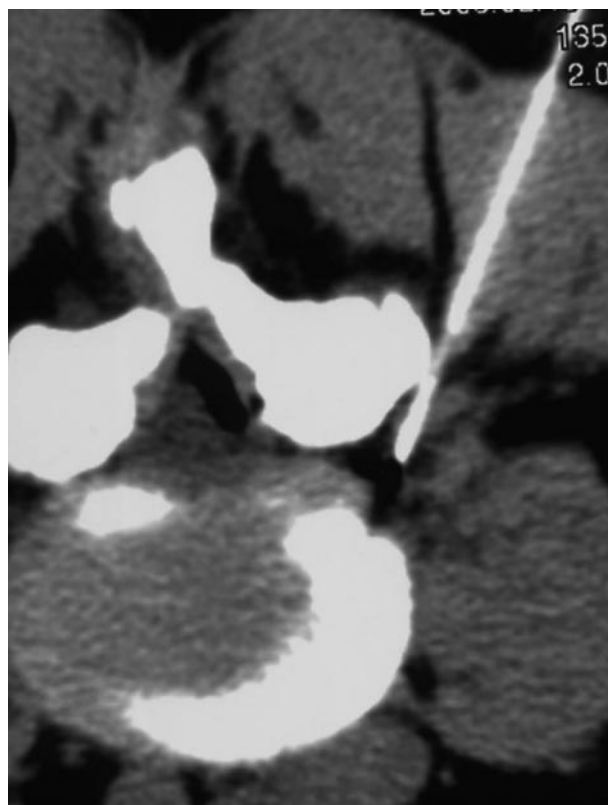

FIG 3. After intraforaminal infiltration, the gas mixture is distributed between the posterior longitudinal ligament and the dural sheath.

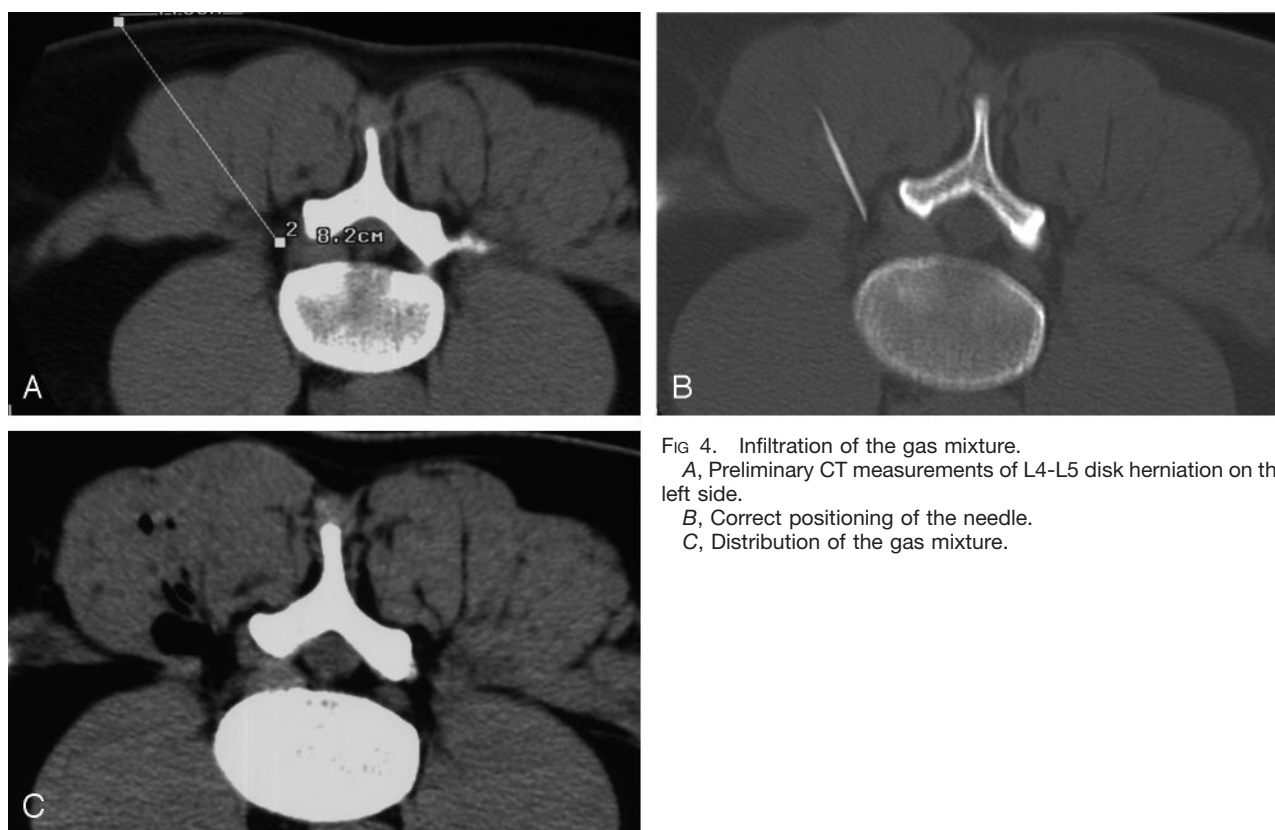

FIG 4. Infiltration of the gas mixture.

A, Preliminary CT measurements of L4-L5 disk herniation on the left side.

B, Correct positioning of the needle.

C, Distribution of the gas mixture.

Results from short-, medium- and long-term follow-up

Follow-Up and Patients	Outcome with O ₂ -O ₃			Outcome with Steroid		
	Excellent	Good	Poor	Excellent	Good	Poor
Short term						
With disk disease (<i>n</i> = 166)	73 (84.8%)	8 (9.3%)	5 (5.9%)	64 (80%)	10 (12.5%)	8 (10%)
Without disk disease (<i>n</i> = 160)	56 (80%)	11 (15.7%)	3 (4.3%)	55 (78.5%)	9 (12.8%)	5 (7.2%)
Medium term						
With disk disease (<i>n</i> = 166)	67 (77.9%)	9 (10.5%)	10 (11.6%)	54 (67.5%)	14 (17.5%)	12 (15%)
Without disk disease (<i>n</i> = 160)	55 (78.5%)	9 (12.9%)	6 (8.6%)	49 (70%)	10 (14.2%)	11 (15.8%)
Long term						
With disk disease (<i>n</i> = 166)	64 (74.4%)	9 (10.5%)	13 (15.1%)	46 (57.5%)	16 (20%)	18 (22.5%)
Without disk disease (<i>n</i> = 160)	53 (75.8%)	11 (15.7%)	6 (8.6%)	44 (62.8%)	11 (15.8%)	15 (21.4%)

Note.—Data in parentheses are percentages. Short term = 1 week, medium term = 3 months, and long term = 6 months.

periganglionic steroid infiltration is the relief the periganglionic inflammation by ensuring recovery of the normal ganglionic myelin sheath, and hence nerve function, at the disease site (16, 17). The O₂-O₃ gas mixture injected proximal to the root ganglion is thought to normalize the levels of cytokines and prostaglandins, increase superoxide dismutase levels, minimize reactive oxidant species, and improve local periganglionic circulation with a eutrophic effect on the nerve root (15, 18, 19). This effect was especially evident at short-term follow-up in patients without disk disease, roughly 80% of whom reported a clear improvement in symptoms; this observation demonstrating that both treatments rapidly relieve nondiskal pain. Our medium- and long-term results marginally favored O₂-O₃ treatment, especially in patients with painful disk disease.

Periganglionic steroid treatment by means of CT-guided paraspinal infiltration is an effective tool for the relief of root pain caused by spondylosis or disk herniation, but the effects appear to be short lived (25, 26). This was particularly true in patients in the disk-disease group, in whom the rate of excellent outcomes fell from 80% in the short term to 57.6% at long-term follow-up. A statistically significant trend, with a relatively smooth slope, was noted in patients with disk disease group treated with O₂-O₃ infiltration, in whom the rate of excellent outcomes decreased from 84.8% at short-term follow-up to 74.4% at long-term follow-up (*P* = .0021).

Furthermore, undesired severe reactions, such as arachnoiditis, meningitis, paraparesis, paraplegia, sensory disorders, bowel/bladder dysfunction, headache and epilepsy, after steroid administration should

also be considered (20–24). Although these major adverse effects were not encountered in our series, a certain percentage of the drug is nonetheless metabolized.

Our most interesting finding was the increase in the number of patient with disk disease (disk-induced pain) who reported an improvement in symptoms. This finding supports other evidence that O_2 - O_3 infiltration affects not only the symptoms but also the cause of pain by accelerating the natural recovery mechanism of disk herniation (27).

Conclusion

To our knowledge, no biochemical evidence suggests short or long-term adverse effects linked to O_3 administration, and O_2 - O_3 treatment has proved highly effective in relieving acute and chronic low back pain and sciatica. Therefore, we suggest the administration of the gas mixture as a first-choice treatment to replace epidural steroid infiltration to avoid surgery.

References

1. Czervionke LF. Lumbar intervertebral disc disease. *Neuroimag Clin North Am* 1993;3:465–485
2. Davis RA. A long-term outcome analysis of 984 surgically treated herniated lumbar discs. *J Neurosurg* 1994;80:415–421
3. Iliakis E. Ozone treatment in low back pain. *Orthopaedics* 1995;1:29–33
4. Andreula CF, Simonetti L, De Santis F, et al. Minimally invasive oxygen-ozone therapy for lumbar disk herniation. *AJNR Am J Neuroradiol* 2003;24:996–1000
5. Andreula CF. Ernie discali lombosacrali e patologia degenerativa correlate: trattamento interventistico spinale con chemiodiscolisi con nucleotipi con O_3 e infiltrazione periradicolare e periganglionare. *Rivista di Neuroradiologia* 2001;14:81–88
6. Bozzao A, Gallucci M, Aprile I, Mastrantuono M. Evoluzione spontanea dell'ernia discale nei pazienti trattati con terapia non chirurgica. *Rivista di Neuroradiologia* 1993;6:267–273
7. Fabris G, Tomassini G, Lavaroni A. Percutaneous treatment of lumbar herniated disk. *Rivista di Neuroradiologia* 1997;10:13–22
8. Zennaro H, Dousset V, Viaud B, et al. Periganglionic foraminal steroid injections performed under CT control. *AJNR Am J Neuroradiol* 1998;19:349–352
9. Grant G. Primary afferent projections to the spinal cord. In: *The Rat Nervous System*. 2nd ed. San Diego: Academic Press;1995:61–66
10. Siddall PJ, Cousins MJ. Spine update: spinal pain mechanism. *Spine* 1997;22:98–104
11. O'Donnell J. Prostaglandin E2 content in herniated lumbar disc disease. *Spine* 1997;21:1653–1656
12. Kawakami M, Tamaki T. The role of phospholipase A2 and nitric oxide in pain related behavior produced by an allograft of intervertebral disc material to the sciatic nerve of the rat. *Spine* 1997;22:1074–1079
13. Saal JS, Franson RC, Dobrow R, et al. High levels of inflammatory phospholipase A2 activity in lumbar disc herniations. *Spine* 1990;15:674–678
14. Group M, Stanton-Hicks M. Neuroanatomy and physiology of pain related to spinal disorders. *Radiol Clin North Am* 1991;29:665–673
15. Vanderlinden R. Subarticular entrapment of the dorsal root ganglia as a cause of sciatic pain. *Spine* 1984;9:19–22
16. Wall PD, Devor M. Sensory afferent impulses originate from dorsal root ganglia as well as from periphery in normal and nerve injured rats. *Pain* 1983;17:321–339
17. Weinstein J. Mechanisms of spinal pain: the dorsal root ganglion and its role as a mediator of low back pain. *Spine* 1986;11:999–1001
18. Fields H. Les voies de la douleur dans le système nerveux central. In: *Douleur*. Paris: Medsi/McGraw-Hill;1987:12–118
19. McCarron RF, Wimpee MW, Hudgins PG, et al. The inflammatory effect of the nucleus pulposus. *Spine* 1987;12:759–764
20. Bonetti M, Cotticelli B, Raimondi D, et al. Ossigeno-ozono terapia vs infiltrazioni epidurali cortisoniche. *Rivista di Neuroradiologia* 2000;13:203–206
21. Dougherty JH, Fraser RAR. Complications involving intraspinal injections of steroids. *Neurosurgery* 1978;48:1023–1025
22. Rovira E, Garcia EM, Catala J, Garcia J. Chronic adhesive arachnoiditis following epidural paramethasone. *Rev Neurol* 1997;25:2067–2068
23. Manfrè L. Trattamento della lombosciatalgia acuta e cronica con infiltrazione perigangliare di steroide. *Rivista di Neuroradiologia* 2001;14:43–46
24. Cyteval C, Thomas E, Decoux E, et al. Cervical radiculopathy: open study on percutaneous periradicular foraminal steroid infiltration performed under CT control in 30 patients. *AJNR Am J Neuroradiol* 2004;25:441–445
25. Castagnera L, Maurette P, Pontillart V, et al. Long-term results of cervical epidural steroid injection with and without morphine in chronic cervical radicular pain. *Pain* 1994;58:239–242
26. Cuckler JM, Bernini PA, Wiesel SW, Booth RE, et al. The use of epidural steroids in the treatment of radicular pain. *J Bone Joint Surg Am* 1985;67:63–66
27. Fabris G, Tommasini GI. Percutaneous treatment of lumbar herniated disk. 10 years of experience in Udine. *Rivista di Neuroradiologia* 1997;10:523–532