



Get Clarity On Generics

Cost-Effective CT & MRI Contrast Agents



FRESENIUS
KABI

WATCH VIDEO

AJNR

Low Back Pain as the Initial Symptom of Inferior Vena Cava Agenesis

H. Yigit, B. Yagmurlu, N. Yigit, S. Fitoz and P. Kosar

AJNR Am J Neuroradiol 2006, 27 (3) 593-595

<http://www.ajnr.org/content/27/3/593>

This information is current as
of August 18, 2025.

CASE REPORT

H. Yigit
B. Yagmurlu
N. Yigit
S. Fitöz
P. Kosar

Low Back Pain as the Initial Symptom of Inferior Vena Cava Agenesis

SUMMARY: Inferior vena cava (IVC) agenesis is a rare anomaly that is usually an incidental finding in radiologic work-up or it can rarely be symptomatic due to deep venous thrombosis of iliac veins. In this report, we present a case of IVC agenesis detected on lumbar spinal MR imaging scans by extensive epidural-paravertebral collateral vessels compressing the thecal sac and causing low back pain in a child.

Estimated prevalence of the anomalies of inferior vena cava (IVC) in the general population is about 0.07%–8.7%.¹ It may be totally asymptomatic or may be complicated by venous thrombosis, alerting the clinician to the diagnosis; however, low back pain is not an expected outcome of this condition.

Case Report

A 13-year-old girl with a 5–6-month history of low back pain worsening during lifting was referred to our institution, and a lumbar spinal MR imaging examination was performed as part of the diagnostic evaluation of her symptoms. MR imaging scans showed tubular structures located at the anterior epidural space along the lumbar segments of the spinal column, with low signal intensity on both T1- (spin-echo sagittal; TR/TE, 400/14 milliseconds; section thickness, 4.0 mm; matrix, 224 × 256) and T2-weighted (fast spin-echo sagittal and axial; TR/TE, 3000/96 milliseconds; section thickness, [sagittal] 4.0 mm/[axial] 5.0 mm; matrix, 192 × 256) series, which happened to compress the thecal sac and were in communication with paravertebral tubulonodular structures by means of neural foraminae on both sides having similar MR signal intensity. Scaloping of the L3 vertebral body at its posterior aspect secondary to compression was also noted (Figs 1 and 2). Signal intensity loss and location along the site of basivertebral plexus and the left paravertebral structures in continuity with another larger diameter, para-aortic fusiform structure were suggestive of the vascular nature of the lesions. Additional cranial MR imaging with gadolinium, as well as an abdomen-oriented, contrast-enhanced dynamic MR angiography (MRA), was performed to define the extent of the disease. For the angiographic examination we used a 3D-fast spoiled gradient-recalled sequence with an injection of 0.2 mmol/kg gadolinium followed by 3 sets of acquisitions within separate breath holds (TR/TE, 6/1.2 milliseconds; section thickness, 3.0 mm; matrix, 128 × 256; flip angle, 20°; NEX, 1). MRA and the upper-spinal MR imaging revealed the enlarged internal and external venous plexus veins at the anterior epidural and paravertebral space, respectively, with an extent to Th10 level and communicating with the azygos-hemiazygos veins. The infrahepatic segment of IVC could not be defined as a separate structure, though suprahepatic segment was formed with normal caliber. Common iliac veins were seen up to the conjunction level and communicated with both vertebral and epigastric veins afterward, because this seemed the only drainage pathway

other than IVC. Renal and ovarian veins also drained into the azygos-hemiazygos system (Fig 3). With these findings, the patient was diagnosed with IVC agenesis associated with enlarged collateral pathways, including vertebral-paravertebral plexus causing low back pain due to thecal sac and neural foraminal compression. The patient was discharged after palliative treatment of her symptoms, and she was taken into follow-up regardless of whether the symptoms worsened.

Discussion

Low back pain in a child is quite rare, and, according to the incidence of different causes, age constitutes an important clue in the differential diagnosis because it is known that congenital, neoplastic, or infectious origin is more likely in children younger than 10 years of age, whereas disk disease may be responsible from the symptoms in older children and or in adolescents, most commonly because of trauma.² The literature indicates that congenital disorders causing backache are almost always detected in patients younger than 10 years of age and that bony malformations of the spine are the most frequent cause.² Vascular malformations in the diagnostic spectrum of low back pain are rare. Vascular compression may either be arterial or venous in origin, and venous mass effect is extremely rare in view of the whole spine. Albayram et al have described a case of cervical epidural venous engorgement secondary to intracranial hypotension causing cervical radiculopathy, which demonstrated the symptomatic effect of venous pressure on nervous structures.³ Cervical myelopathy due to varicose epidural veins was also described by Dickman et al as an example of spinal cord compression.⁴

Embryologic anomalies of the IVC and its tributaries occur infrequently, resulting from maldevelopment of lower body venous system. Variations can be classified according to the abnormal regression or abnormal persistence of various embryonic veins, the most common ones being left IVC, double IVC, azygos continuation, circumaortic or retroaortic left renal vein, and absent infrarenal IVC.⁵ Embryogenesis of the IVC is a complex procedure mainly involving the formation, regression, and fusion of 3 paired embryonic veins: postcardinal, subcardinal, and supracardinal. The infrahepatic segment of IVC can be examined in 3 parts—the suprarenal, renal, and infrarenal segments—where the right subcardinal vein gives rise to the suprarenal segment, the right supracardinal-subcardinal and postcardinal-subcardinal anastomoses form the renal segment, and the infrarenal segment derives from the right supracardinal vein.^{5–7} Absence of the entire infrahepatic IVC as in the case presented here suggests that all 3 paired venous systems failed to develop properly. Patients with IVC agenesis

Received April 15, 2005; accepted after revision May 4.

From the Department of Radiology (H.Y., N.Y., P.K.), Ankara Training and Research Hospital, and the Department of Radiology (B.Y., S.F.), İbn-i Sina Hospital, Ankara University School of Medicine, Ankara, Turkey.

Address correspondence to Hasan Yigit, MD, Department of Radiology, Ankara Training and Research Hospital, Cebeci 06590, Ankara, Turkey.

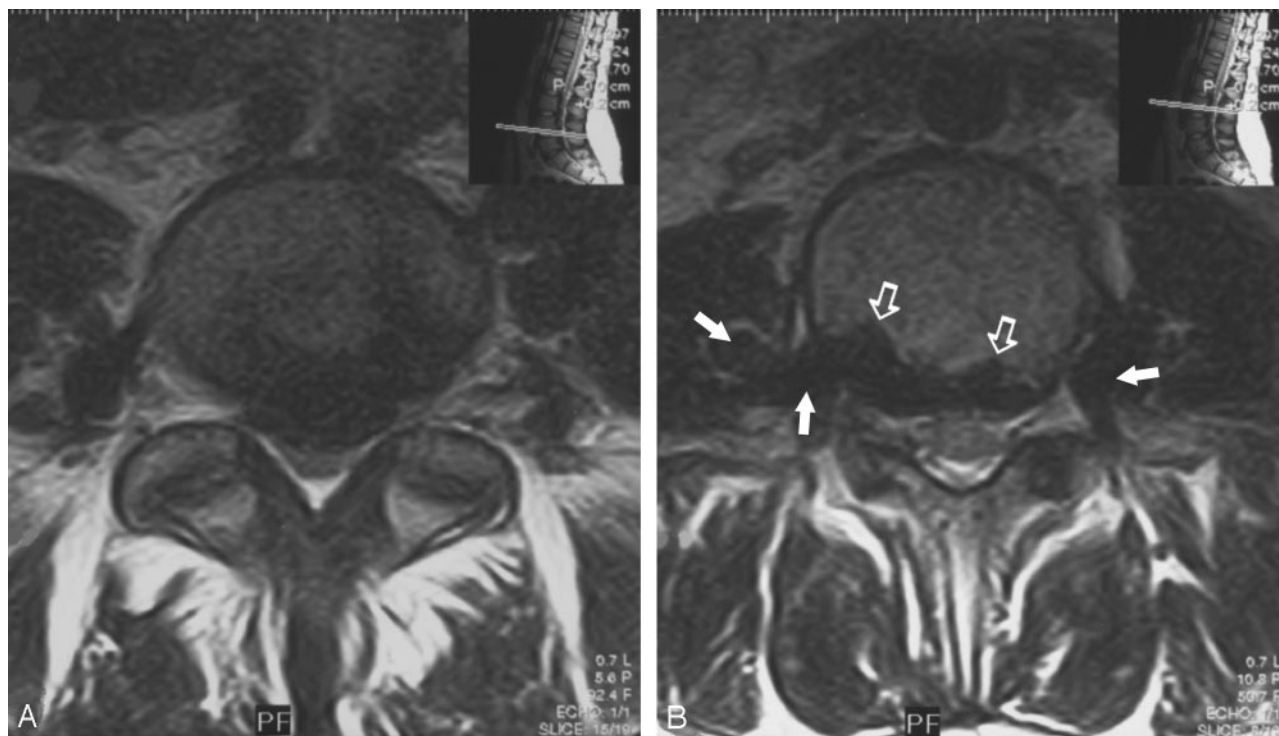

Fig 1. A, Axial T2-weighted spinal MR image at the level of L4–5 shows enlarged epidural veins characterized by signal void, causing a mass effect and displacing the thecal sac posteriorly. B, More cranial image depicts the scalloping of the posterior margin of L3 vertebra (*open arrows*) and the continuity of the epidural veins with paravertebral venous plexus via neural foraminae bilaterally (*arrows*).



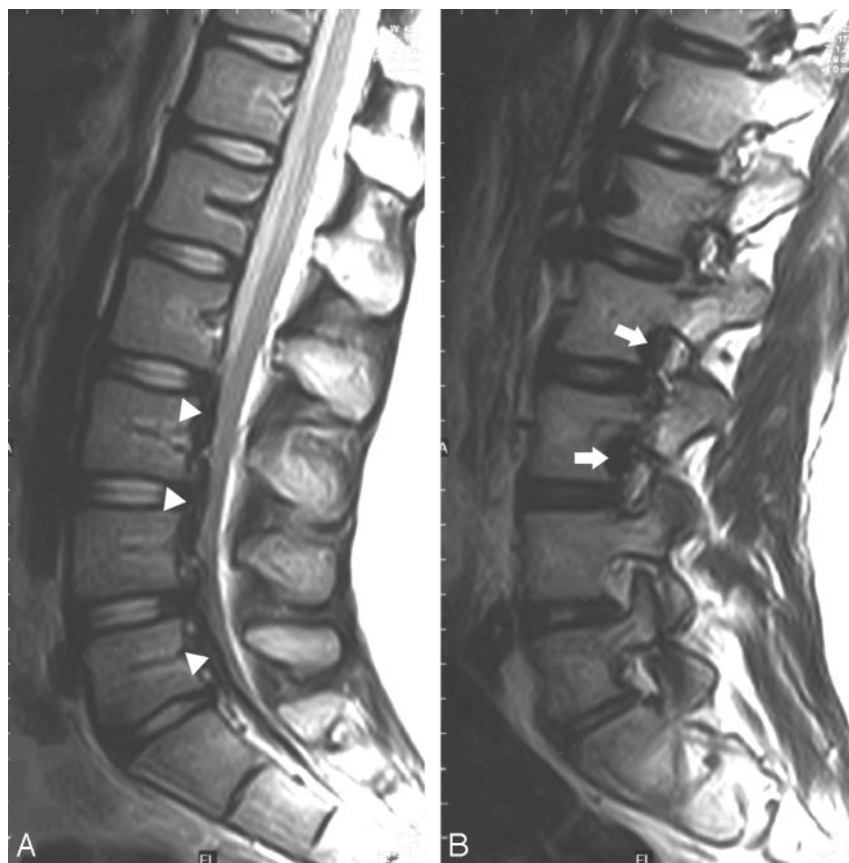

Fig 2. A, Midsagittal T2-weighted scan shows the prominent epidural venous plexus below level L2 (*arrowheads*). B, Sagittal T2-weighted image shows the enlarged veins obliterating the neural foraminae of level L2–3 (*arrows*).

the venous blood from the lower extremities to the heart, venous stasis secondary to inadequate blood return through collaterals (resulting in subsequent deep venous thrombosis) is likely to be prevented.¹ The patient presented here had a very large collateral pool draining the lower body venous blood, which reflects the compensated long duration of the process but caused a mass effect secondary to the very large amount of blood overloading the vertebral-paravertebral venous plexus. This mass effect was typically worsening during an activity increasing the intrathoracic pressure (such as lifting), resulting in the decrease of venous return and aggravating the mass effect of the vertebral venous collaterals.

The presence of an epidural or paraspinal mass continuous within multiple spinal segments, particularly

may present with symptoms of lower extremity venous insufficiency or idiopathic deep venous thrombosis.⁵ If the deep venous collateral system is sufficiently developed and drains

showing signal intensity void on MR images, should raise the suspicion of a vascular anomaly. Cross-sectional imaging methods facilitate the recognition of these anomalies and

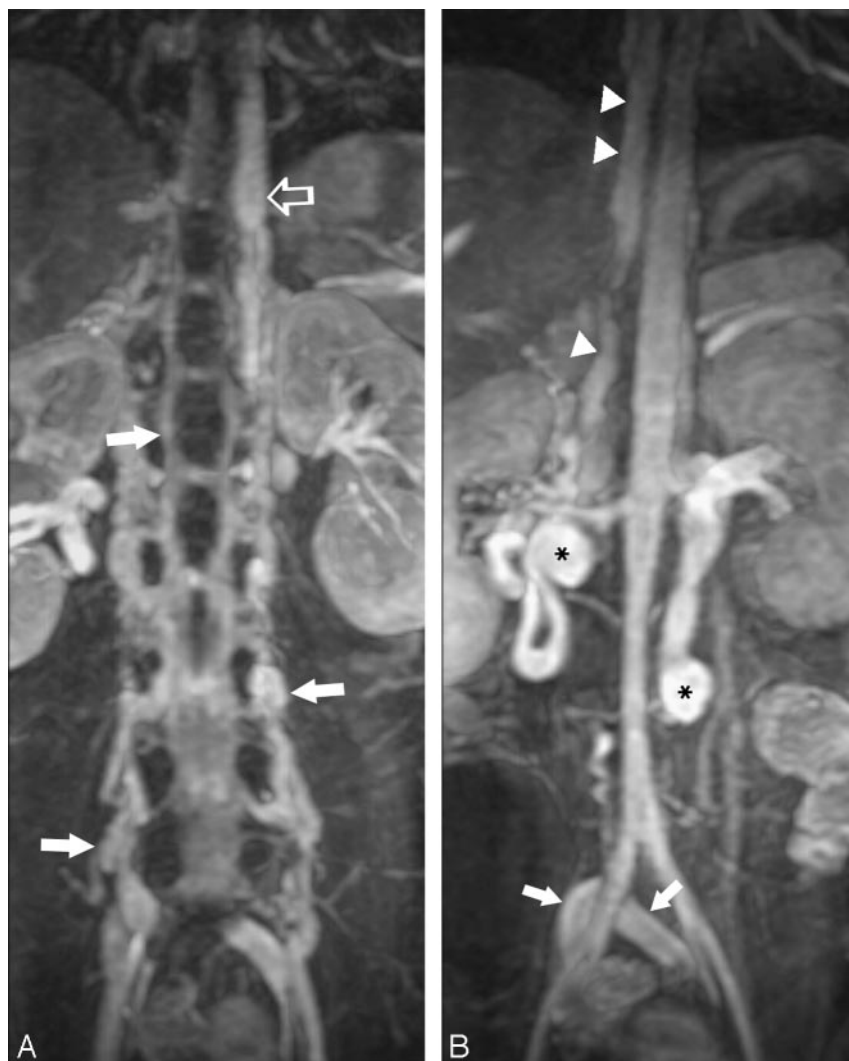

Fig 3. Venous phase of the 3D contrast-enhanced MR angiographic study, on a coronal MIP (maximum intensity projection) images.

A, Enlarged vertebral venous plexus (VVPx) consisting of epidural and paravertebral veins (arrows) extending up to the renal hilus level and consequently draining into the azygos-hemiazygos veins (open arrow).

B, Infrahepatic inferior vena cava cannot be distinguished as a separate structure. Common iliac veins appear at the conjunction level just behind the common iliac arteries (arrows) and drain into the VVPx eventually (not shown here). Enlarged left ovarian vein and a large-caliber tortuous right renal vein as a secondary drainage pathway of the lower body segments, as well as the VVPx, can also be recognized (asterisk). Arrowheads indicate the enlarged azygos vein.

avoid a misdiagnosis of a true solid lesion, but MR angiographic imaging is invaluable to define the final diagnosis. Overloaded and enlarged venous structures have the potential to compress the nervous system (either the spinal nerves and spinal cord or thecal sac), eventually causing neurologic symptoms, which might be the only and initial symptom; however,

venous insufficiency resulting in deep venous thrombosis is a more frequently expected consequence of IVC agenesis.

References

1. Obernosterer A, Aschauer M, Schnedl W, et al. **Anomalies of the inferior vena cava in patients with iliac venous thrombosis.** *Ann Intern Med* 2002;136:37–41
2. Martinez-Lage JF, Cornejo VF, Lopez F, et al. **Lumbar disc disease in early childhood: case report and literature review.** *Childs Nerv Syst* 2003; 19:258–60
3. Albayram S, Wasserman BA, Yousem DM, et al. **Intracranial hypotension as a cause of radiculopathy from cervical epidural venous engorgement: case report.** *AJNR Am J Neuroradiol* 2002;23:618–21
4. Dickman CA, Zambarski JM, Sonntag VK, et al. **Myelopathy due to epidural varicose veins of the cervicothoracic junction: case report.** *J Neurosurg* 1988;69:940–41
5. Bass JE, Redwine MD, Kramer LA, et al. **Spectrum of congenital anomalies of the inferior vena cava: cross-sectional imaging findings.** *Radiographics* 2000;20:639–52
6. Bass JE, Redwine MD, Kramer LA, et al. **Absence of the inferior vena cava with preservation of the suprarenal segment as revealed by CT and MR venography.** *AJR Am J Roentgenol* 1999;172:1610–12
7. Minniti S, Visenti S, Procacci C. **Congenital anomalies of the venae cavae: embryological origin, imaging features and report of three new variants.** *Eur Radiol* 2002;12:2040–55