

Generic Contrast Agents

Our portfolio is growing to serve you better. Now you have a *choice*.



[VIEW CATALOG](#)

AJNR

This information is current as of May 9, 2025.

Combinations of the Presence or Absence of Cerebral Microbleeds and Advanced White Matter Hyperintensity as Predictors of Subsequent Stroke Types

H. Naka, E. Nomura, T. Takahashi, S. Wakabayashi, Y. Mimori, H. Kajikawa, T. Kohriyama and M. Matsumoto

AJNR Am J Neuroradiol 2006, 27 (4) 830-835
<http://www.ajnr.org/content/27/4/830>

ORIGINAL RESEARCH

H. Naka
E. Nomura
T. Takahashi
S. Wakabayashi
Y. Mimori
H. Kajikawa
T. Kohriyama
M. Matsumoto

Combinations of the Presence or Absence of Cerebral Microbleeds and Advanced White Matter Hyperintensity as Predictors of Subsequent Stroke Types

BACKGROUND AND PURPOSE: Previous studies have shown microbleeds to be a risk factor for intracerebral hemorrhage and white matter hyperintensity (WMH) to be a risk factor for ischemic stroke. This study was performed to determine whether combinations of the presence or absence of microbleeds and advanced WMH are risk factors for subsequent recurrent stroke types.

METHODS: In 266 patients with stroke, microbleeds on T2*-weighted MR images were counted, and WMH on T2-weighted images was graded. Patients were divided into 4 groups by the combinations of the presence or absence of microbleeds and advanced WMH and were followed up for stroke recurrence.

RESULTS: During a mean follow-up period of 564.8 ± 220.5 days, 26 patients developed recurrent strokes, including 10 intracerebral hemorrhages and 16 ischemic strokes. Patients with microbleeds without advanced WMH ($n = 42$) developed only intracerebral hemorrhages ($n = 8$), and the recurrence rate of intracerebral hemorrhage in those patients estimated by the Kaplan-Meier method was the highest in the 4 groups (14.3% in 1 year and 21.2% in 2 years). In contrast, patients with advanced WMH without microbleeds ($n = 39$) developed only ischemic strokes ($n = 6$), and the estimated recurrent rate of ischemic stroke in those patients was the highest in the 4 groups (10.5% in 1 year and 17.4% in 2 years). Cox proportional hazards regression analysis revealed that microbleeds were associated with intracerebral hemorrhage (hazard ratio [HR], 85.626; 95% confidence interval [CI], 6.344–1155.649) and that advanced WMH was negatively associated with intracerebral hemorrhage (HR, 0.016; 95% CI, 0.001–0.258). Advanced WMH was associated with ischemic stroke (HR, 10.659; 95% CI, 2.601–43.678).

CONCLUSION: It appears that patients at high risk of subsequent intracerebral hemorrhage or ischemic stroke can be identified by combinations of the presence or absence of microbleeds and advanced WMH.

Gradient-echo T2*-weighted MR imaging is an extremely sensitive technique for detecting silent microbleeds, which are shown as signal-intensity loss, representing hemosiderin deposit.^{1,2} An association between the presence of microbleeds and the severity of white matter hyperintensity (WMH) has been revealed in many previous studies.^{3–8} Although both cerebral microbleeds and WMH are associated with common risk factors, the main one being hypertension, and are associated with small-artery diseases, the presence of microbleeds has been reported to be a risk factor for intracerebral hemorrhage,^{6–16} and WMH has been reported to be a risk factor for ischemic stroke.^{17–20} However, to the best of our knowledge, there have been no prospective studies focusing on combinations of microbleeds and advanced WMH as predictors for subsequent stroke types. Therefore, we performed the present study to determine whether cerebral microbleeds and advanced WMH are risk factors for certain types of subsequent stroke, by focusing on the combinations of the presence or absence of these 2 types of small-artery disease.

Received July 16, 2005; accepted after revision August 31.

From the Departments of Neurology (H.N., T.T., Y.M.) and Neurosurgery (S.W., H.K.), Suiseikai Kajikawa Hospital; and the Department of Clinical Neuroscience and Therapeutics (E.N., T.K., M.M.), Hiroshima University, Graduate School of Biomedical Sciences.

This study was partially supported by research grants from the Ministry of Health, Labor and Welfare of Japan and from the Smoking Research Foundation of Japan.

Address correspondence to Hiromitsu Naka, MD, Department of Neurology, Suiseikai Kajikawa Hospital, 8-20 Showamachi, Naka-ku, Hiroshima 730-0046, Japan.

Methods

Subjects for the present study were enrolled from outpatients of our hospital who had acute stroke treated at our hospital, had been continuously followed up after discharge, and underwent MR imaging studies during the period from July 2002 to June 2004. Diagnosis of acute stroke was made on the basis of neurologic signs and symptoms and on the basis of results of neuroradiologic examinations. Stroke was classified into ischemic stroke and intracerebral hemorrhage, and ischemic stroke was further classified according to the criteria of the National Institute of Neurologic Disorders and Stroke as atherothrombotic infarction, cardioembolic infarction, and lacunar infarction.²¹ Among patients with ischemic stroke, those with lacunar infarction and atherothrombotic infarction were included and those with cardioembolic infarction or undetermined classification were excluded from this study. In addition, among patients with intracerebral hemorrhage, cases were restricted to those in which the hematoma was present in the pons, cerebellum, thalamus, or putamen. Cases in which the hematoma was present in the subcortical lesion and those in whom hematoma was not caused by spontaneous intracerebral hemorrhage (eg, caused by vascular malformation, trauma, cavernous angioma, or brain tumor) were excluded.

Hypertension was defined as systolic blood pressure of ≥ 140 mm Hg and diastolic blood pressure of ≥ 90 mm Hg and included patients currently undergoing medical treatment for hypertension. Diabetes mellitus was defined as a glycosylated hemoglobin A1c concentration of $>5.8\%$ and included patients currently using hypoglycemic agents. Hypercholesterolemia was defined as a total cholesterol level

Table 1: Baseline characteristics of patients

	Group A	Group B	Group C	Group D	P
Patients, <i>n</i> (M/F)	39 (22/17)	52 (34/18)	133 (85/48)	42 (26/16)	.8219
Age, <i>y</i> (SD)	74.7 (9.0)	70.5 (10.1)	64.3 (11.4)	65.4 (11.3)	.0001
Stroke types, <i>n</i> (ischemic/hemorrhagic)	39 (33/6)	52 (33/19)	133 (97/36)	42 (20/22)	.0018
Antiplatelet therapy, <i>n</i> (%)	32 (82.1)	31 (59.6)	96 (72.2)	16 (38.1)	.0001
Hypertension, <i>n</i> (%)	26 (66.7)	44 (84.6)	81 (60.9)	36 (85.7)	.0013
Diabetes mellitus, <i>n</i> (%)	10 (25.6)	10 (19.2)	42 (31.6)	8 (19.0)	.2214
Hypercholesterolemia, <i>n</i> (%)	17 (43.6)	14 (26.9)	31 (23.3)	9 (21.4)	.0698

Note:—Group A, patients with advanced white matter hyperintensity (WMH) but without microbleeds; group B, patients with coexistence of microbleeds and advanced WMH; group C, patients without either microbleeds or advanced WMH; group D, patients with microbleeds but without advanced WMH.

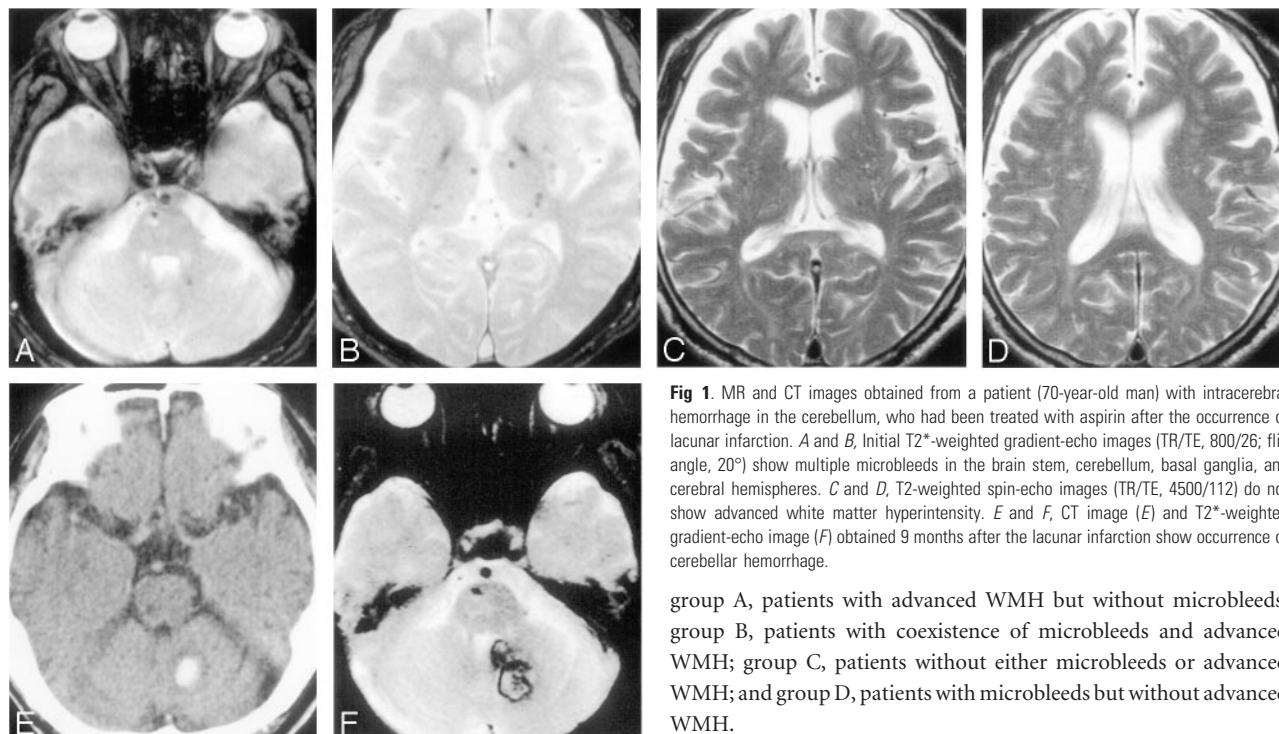

Fig 1. MR and CT images obtained from a patient (70-year-old man) with intracerebral hemorrhage in the cerebellum, who had been treated with aspirin after the occurrence of lacunar infarction. *A* and *B*, Initial T2*-weighted gradient-echo images (TR/TE, 800/26; flip angle, 20°) show multiple microbleeds in the brain stem, cerebellum, basal ganglia, and cerebral hemispheres. *C* and *D*, T2-weighted spin-echo images (TR/TE, 4500/112) do not show advanced white matter hyperintensity. *E* and *F*, CT image (*E*) and T2*-weighted gradient-echo image (*F*) obtained 9 months after the lacunar infarction show occurrence of cerebellar hemorrhage.

group A, patients with advanced WMH but without microbleeds; group B, patients with coexistence of microbleeds and advanced WMH; group C, patients without either microbleeds or advanced WMH; and group D, patients with microbleeds but without advanced WMH.

Follow-up of the patients started from the dates of their respective MR imaging studies. Patients were followed up until the recurrence of stroke or until March 2005. Intracerebral hemorrhage was diagnosed by CT. Acute ischemic stroke was confirmed by diffusion-weighted imaging and apparent diffusion coefficient maps. Whether the patients had received antiplatelet therapy after the ischemic stroke was recorded.

All values are expressed as means $\pm$ standard deviations. Among the 4 groups, the χ^2 test for independence was used for comparison of sex ratio, stroke type ratio, antiplatelet therapy, hypertension, diabetes mellitus, and hypercholesterolemia, and 1-factor analysis of variance for age was also used. The Kaplan-Meier method was used to estimate the rates of recurrent stroke. Cox proportional hazards regression analysis was used to assess the relationships of subsequent intracerebral hemorrhage or ischemic stroke with the following variables: age, sex, stroke type, days from stroke onset to registration, hypertension, diabetes mellitus, hypercholesterolemia, antiplatelet therapy, advanced WMH, and microbleeds.

Results

The population in this study consisted of 266 patients (67.2 $\pm$ 11.5 years of age, 167 men and 99 women) with a history of stroke. The number of the patients in each group was as follows: 39 patients in group A, 52 patients in group B, 133 pa-

of ≥ 220 mg/dL and included patients currently undergoing cholesterol-lowering therapy.

All of the patients were examined by a 1T clinical MR unit (Siemens, Magnetom Harmony, Siemens Medical Solutions, Malvern, Pa), and the whole brain was scanned with a section thickness of 5 mm and a 1.5-mm intersection gap. The imaging protocol consisted of axial T2-weighted spin-echo sequences (TR/TE, 4500/112; field of view, 201 $\times$ 230; matrix, 225 $\times$ 512) and axial T2*-weighted gradient-echo sequences (TR/TE, 800/26; flip angle, 20°; field of view, 230 $\times$ 230; matrix, 192 $\times$ 256). Microbleeds were defined as homogeneous round signal-intensity loss lesions on T2*-weighted MR images excluding lesions in the globus pallidus and in the subarachnoid space, which are likely to represent calcification and adjacent pial blood vessels, respectively. Intracerebral lesions with a hemorrhagic component were also excluded. The severity of WMH on T2-weighted images was graded by using the scoring system of Fazekas et al²² into 4 grades: grade 0, absent; 1, punctate; 2, early confluent; and 3, confluent. WMH of grade 2 or 3 was regarded as advanced WMH. MR images were evaluated by 2 of the authors (H.N., E.N.) separately without knowledge of the patients' clinical profiles, and the number of microbleeds and the grading scores of WMH were determined by consensus. Patients were divided into 4 groups by the presence or absence of cerebral microbleeds and advanced WMH as follows:

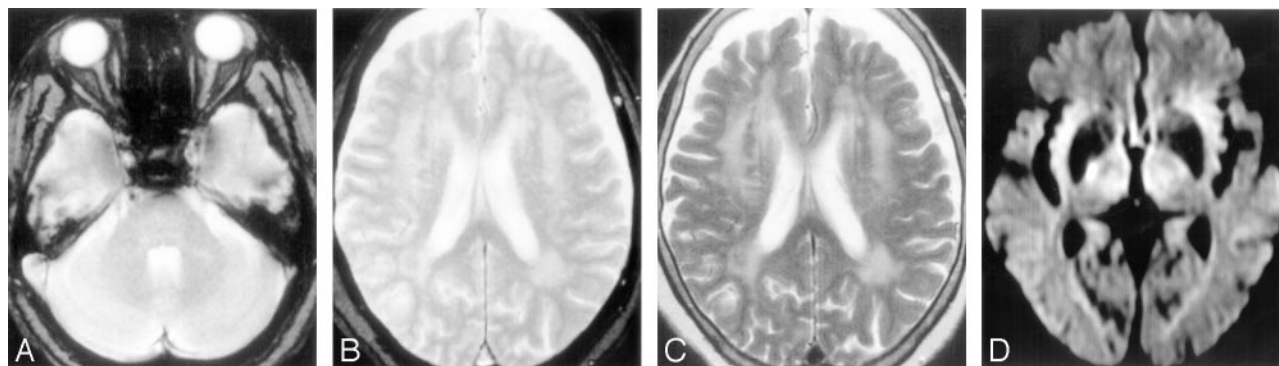

Fig 2. MR images obtained from a patient (85-year-old woman) with lacunar infarction in the right internal capsule after the occurrence of lacunar infarction in the right corona radiata. A and B, Initial T2*-weighted gradient-echo images (TR/TE, 800/26; flip angle, 20°) show no microbleeds. C, T2-weighted spin-echo image (TR/TE, 4500/112) shows advanced white matter hyperintensity. D, Diffusion-weighted image (single-shot echo-planar spin-echo sequence; TR/TE, 5300/135; b = 1000 mm²/s) obtained 23 months after the lacunar infarction shows a hyperintense lesion in the right internal capsule, consistent with acute infarction.

Table 2: Frequency of development of recurrent stroke

	Recurrent Stroke, n (%)	Recurrence Rate by Kaplan-Meier Method	
		1 y	2 y
Group A (n = 39)	6 (15.4)	10.5	17.4
Group B (n = 52)	6 (11.5)	9.6	14.9
Group C (n = 133)	6 (4.5)	1.5	5.8
Group D (n = 42)	8 (19.0)	14.3	21.2

Note:—Group A, patients with advanced white matter hyperintensity (WMH) but without microbleeds; group B, patients with coexistence of microbleeds and advanced WMH; group C, patients without either microbleeds or advanced WMH; group D, patients with microbleeds but without advanced WMH.

tients in group C, and 42 patients in group D. The baseline characteristics of the patients are summarized in Table 1. Cerebral microbleeds were found on T2*-weighted MR images in 94 (35.3%) of the patients.

The mean follow-up period was 564.8 ± 220.5 days. Three patients were lost to follow-up (2 patients in group C and 1 patient in group B), and 1 patient in group B died of a cause not related to stroke. During the follow-up period, 26 patients developed recurrent strokes, including 10 intracerebral hemorrhages and 16 ischemic strokes. Representative MR and CT images of patients with recurrent stroke are shown in Figs 1 and 2. Frequencies of the development of overall recurrent stroke, intracerebral hemorrhage, and ischemic stroke are shown in Table 2, Table 3, and Table 4, respectively. Development of intracerebral hemorrhage was the most frequently observed in patients of group D (19.0%). Analysis by the Kaplan-Meier method showed that the estimated recurrence rate of intracerebral hemorrhage was also the highest in patients in group D. The frequency of development of ischemic stroke was the highest in patients in group A (15.4%), followed by patients in group B (9.6%) and patients in group C (3.8%), whereas no patients in group D developed ischemic stroke. Patients in group A also showed the highest estimated recurrence rate of ischemic stroke in the 4 groups.

The detailed characteristics of the patients with recurrent stroke are summarized in Table 5. Only the development of ischemic stroke was observed in patients in group A. Development of ischemic stroke was observed in all except one of the recurrence patients in groups B and C. In contrast, patients in group D developed only intracerebral hemorrhage, and all of

Table 3: Frequency of development of intracerebral hemorrhage

	Recurrent Stroke, n (%)	Recurrence Rate by Kaplan-Meier Method (%)	
		1 y	2 y
Group A (n = 39)	0 (0.0)	0	0
Group B (n = 52)	1 (1.9)	0	5.9
Group C (n = 133)	1 (0.8)	0	1.5
Group D (n = 42)	8 (19.0)	14.3	21.2

Note:—Group A, patients with advanced white matter hyperintensity (WMH) but without microbleeds; group B, patients with coexistence of microbleeds and advanced WMH; group C, patients without either microbleeds or advanced WMH; group D, patients with microbleeds but without advanced WMH.

Table 4: Frequency of development of ischemic stroke

	Recurrent Stroke, n (%)	Recurrence Rate by Kaplan-Meier Method (%)	
		1 y	2 y
Group A (n = 39)	6 (15.4)	10.5	17.4
Group B (n = 52)	5 (9.6)	9.6	9.6
Group C (n = 133)	5 (3.8)	1.5	4.4
Group D (n = 42)	0 (0.0)	0	0

Note:—Group A, patients with advanced white matter hyperintensity (WMH) but without microbleeds; group B, patients with coexistence of microbleeds and advanced WMH; group C, patients without either microbleeds or advanced WMH; group D, patients with microbleeds but without advanced WMH.

the 4 patients who developed intracerebral hemorrhage after ischemic stroke had been taking aspirin as an antiplatelet therapy.

The results of Cox proportional hazards regression analysis showed that the presence of microbleeds was significantly and independently associated with subsequent intracerebral hemorrhage (hazard ratio [HR], 85.626; 95% confidence interval [CI], 6.344–1155.649), whereas advanced WMH had a negative association with subsequent intracerebral hemorrhage (HR, 0.016; 95% CI, 0.001–0.258) (Table 6). Advanced WMH was associated with subsequent ischemic stroke (HR, 10.659; 95% CI, 2.601–43.678) (Table 7).

Discussion

Although both microbleeds and WMH are associated with small-artery disease, their features are different. The presence of microbleeds, which pathologically represent hemosiderin deposit,^{1,2} is associated with the progression of bleeding-

Table 5: Detailed characteristics of patients with recurrent stroke

Group/Age (y)/Sex	Previous stroke	Microbleeds, <i>n</i>	WMH, Grade	Antiplatelet Therapy	Hypertension	Diabetes Mellitus	Hypercholesterolemia	Recurrent Stroke
A/84/F	Lacunar infarction	0	2	Cilostazol	(+)	(−)	(−)	Lacunar infarction
A/71/M	Lacunar infarction	0	2	Ticlopidine	(+)	(−)	(+)	Lacunar infarction
A/78/F	Atherothrombotic infarction	0	2	Ticlopidine	(−)	(−)	(+)	Atherothrombotic infarction
A/87/F	Lacunar infarction	0	2	Aspirin	(+)	(−)	(−)	Lacunar infarction
A/74/F	Lacunar infarction	0	2	Aspirin	(−)	(−)	(−)	Lacunar infarction
A/85/F	Lacunar infarction	0	3	Cilostazol	(+)	(−)	(−)	Lacunar infarction
B/70/M	Atherothrombotic infarction	3	3	Ticlopidine	(+)	(−)	(+)	Atherothrombotic infarction
B/57/M	Intracerebral hemorrhage	19	2	(−)	(+)	(−)	(−)	Lacunar infarction
B/76/F	Lacunar infarction	2	2	Cilostazol	(+)	(−)	(+)	Lacunar infarction
B/66/M	Lacunar infarction	1	2	Aspirin	(+)	(+)	(+)	Lacunar infarction
B/55/M	Lacunar infarction	2	2	Cilostazol	(−)	(−)	(−)	Lacunar infarction
B/69/M	Lacunar infarction	13	3	Aspirin	(+)	(−)	(−)	Intracerebral hemorrhage
C/54/M	Lacunar infarction	0	1	Cilostazol	(+)	(+)	(−)	Lacunar infarction
C/61/F	Intracerebral hemorrhage	0	1	Aspirin + ticlopidine	(+)	(+)	(−)	Lacunar infarction
C/61/F	Atherothrombotic infarction	0	1	Aspirin + ticlopidine	(+)	(−)	(−)	Lacunar infarction
C/57/F	Lacunar infarction	0	0	Aspirin	(−)	(+)	(−)	Atherothrombotic infarction
C/54/M	Lacunar infarction	0	1	Aspirin	(−)	(+)	(−)	Lacunar infarction
C/74/M	Lacunar infarction	0	1	Aspirin	(−)	(+)	(−)	Intracerebral hemorrhage
D/77/M	Lacunar infarction	13	1	Aspirin	(−)	(−)	(−)	Intracerebral hemorrhage
D/70/M	Lacunar infarction	28	1	Aspirin	(+)	(−)	(+)	Intracerebral hemorrhage
D/73/M	Atherothrombotic infarction	1	1	Aspirin	(+)	(−)	(−)	Intracerebral hemorrhage
D/80/M	Atherothrombotic infarction	11	0	Aspirin	(+)	(−)	(−)	Intracerebral hemorrhage
D/82/M	Intracerebral hemorrhage	2	1	(−)	(−)	(−)	(−)	Intracerebral hemorrhage
D/51/M	Intracerebral hemorrhage	2	0	(−)	(+)	(−)	(−)	Intracerebral hemorrhage
D/53/F	Intracerebral hemorrhage	12	1	(−)	(+)	(−)	(−)	Intracerebral hemorrhage
D/55/M	Intracerebral hemorrhage	16	1	(−)	(+)	(−)	(−)	Intracerebral hemorrhage

Note:—Group A, patients with advanced white matter hyperintensity (WMH) but without microbleeds; group B, patients with coexistence of microbleeds and advanced WMH; group C, patients without either microbleeds or advanced WMH; group D, patients with microbleeds but without advanced WMH. Present is indicated by (+) and absent indicated by (−).

prone small-artery disease and with symptomatic intracerebral hemorrhage.^{6–16} A recent cohort study showed that the presence of microbleeds is a risk factor for subsequent intracerebral hemorrhage in patients with ischemic stroke.¹⁵ In contrast, the neuropathologic appearance corresponding to WMH (leukoaraiosis) is neuronal loss, ischemic demyelination, and gliosis,¹⁷ and WMH has been reported to be a risk factor for ischemic stroke.^{17–20} However, there have been no

studies in which both microbleeds and WMH were evaluated as risk factors for subsequent stroke types in the same series of patients. The results of Cox proportional hazards regression analysis in the present study not only reconfirmed microbleeds as a risk factor for subsequent intracerebral hemorrhage and advanced WMH as a risk factor for subsequent ischemic stroke but also showed advanced WMH to be a negative risk factor for subsequent intracerebral hemorrhage.

Table 6: Cox proportional hazards regression analysis for predicting subsequent intracerebral hemorrhage

Variable	Hazards Regression	95% CI	P
Increased age	1.028	0.948–1.116	.5024
Male sex	16.476	1.448–187.467	.0239
Stroke type (intracerebral hemorrhage)	41.898	1.822–963.670	.0195
Microbleeds	85.626	6.344–1155.649	.0008
Advanced leukoaraiosis	0.016	0.001–0.258	.0035
Hypertension	0.163	0.026–1.044	.0555
Diabetes mellitus	0.83	0.092–7.461	.868
Hypercholesterolemia	0.333	0.030–3.667	.3689
Antiplatelet therapy	64.904	2.054–2050.683	.0178
Days from stroke onset to registration	1.009	1.003–1.015	.0017

Table 7: Cox proportional hazards regression analysis for predicting subsequent ischemic stroke

Variable	Hazards Regression	95% CI	P
Increased age	0.938	0.886–0.993	.0269
Male sex	0.297	0.094–0.936	.0381
Stroke type (ischemic stroke)	1.099	0.029–41.732	.9596
Microbleeds	0.609	0.174–2.132	.4378
Advanced leukoaraiosis	10.659	2.601–43.678	.001
Hypertension	1.129	0.367–3.474	.8327
Diabetes mellitus	0.821	0.277–2.434	.7225
Hypercholesterolemia	0.609	0.200–1.849	.381
Antiplatelet therapy	13.816	0.343–556.026	.1636
Days from stroke onset to registration	0.987	0.971–1.003	.106

No prospective studies have focused on combinations of microbleeds and advanced WMH as predictors for types of subsequent stroke. Kim et al⁶ reported that microbleeds are a predictor of intracerebral hemorrhage in patients with no or mild leukoaraiosis but that they appear similarly both in ischemic stroke and hemorrhagic stroke in patients with advanced leukoaraiosis. We performed the first prospective study aimed at determining whether cerebral microbleeds and advanced WMH are risk factors for types of subsequent stroke, by focusing on combinations of the presence or absence of these 2 types of small-artery disease. The results indicated that the presence of microbleeds appears to be a risk factor for subsequent intracerebral hemorrhage when the patient does not have advanced WMH. Patients with microbleeds but without advanced WMH developed only intracerebral hemorrhage, and all of the patients who developed intracerebral hemorrhage after ischemic stroke had been taking aspirin as antiplatelet therapy. As Wong et al⁹ reported, the presence of old silent microbleeds appears to be a risk factor for aspirin-associated intracerebral hemorrhage, and our results further suggest that the presence of cerebral microbleeds, but the absence of advanced WMH, might be a high risk for subsequent intracerebral hemorrhage.

Of course, it is possible that because patients with microbleeds but without advanced WMH had a high frequency of intracerebral hemorrhage as the initial stroke and hypertension, they showed a higher prevalence of intracerebral hemorrhage as the subtype of recurrent stroke. In fact, previous studies have shown that intracerebral hemorrhage or uncontrolled hypertension predict future intracerebral hemorrhage. However, the results of Cox proportional hazards regression anal-

ysis revealed that microbleeds were associated with intracerebral hemorrhage as the subtype of recurrent stroke independent of initial stroke type (intracerebral hemorrhage) or the presence of hypertension. The results of the present study also indicate that patients with advanced WMH, but without microbleeds, might be prone to the development of ischemic stroke, and even patients with coexistence of microbleeds and advanced WMH might be at higher risk for the development of ischemic stroke than for the development of intracerebral hemorrhage. Investigation of combinations of the presence or absence of cerebral microbleeds and advanced WMH might enable identification of patients who are at high risk for development of subsequent intracerebral hemorrhage or ischemic stroke, which would contribute to therapeutic strategies including antiplatelet therapy.

Of course, our study had some limitations. Because the baseline backgrounds of the patients in the 4 groups were not necessarily the same and because the number of patients in each group was small, the results may be controversial and may not be confirmed in studies with a larger number of patients. In addition, the present study was an observational study and causality has yet to be established because bias and confounding could not be eliminated in an observational study. Furthermore, the severity of hypertension and its control were not recorded in the present study. It remains to be determined whether the presence of microbleeds increases the risk of future intracerebral hemorrhage in patients with intracerebral hemorrhage whose hypertension is uncontrolled. We expect that our results will be confirmed by multicenter studies with large numbers of patients.

Conclusion

Combinations of the presence or absence of microbleeds and advanced WMH appear to enable identification of patients who are at high risk for the development of subsequent intracerebral hemorrhage or ischemic stroke, which would contribute to therapeutic strategies including antiplatelet therapy.

Acknowledgments

We thank Drs. Koji Nagao and Yoshio Suyama for their assistance in preparing the data for analysis.

References

1. Tanaka A, Ueno Y, Nakayama Y, et al. Small chronic hemorrhages and ischemic lesions in association with spontaneous intracerebral hematomas. *Stroke* 1999;30:1637–42
2. Fazekas F, Kleinert R, Roob G, et al. Histopathologic analysis of foci of signal loss on gradient-echo T2-weighted MR images in patients with spontaneous intracerebral hemorrhage: evidence of microangiopathy-related microbleeds. *AJNR Am J Neuroradiol* 1999;20:637–42
3. Kwa VIH, Franke CL, Verbeeten B Jr, et al. Silent intracerebral microhemorrhages in patients with ischemic stroke. *Ann Neurol* 1998;44:372–77
4. Roob G, Lechner A, Schmidt R, et al. Frequency and location of microbleeds in patients with primary intracerebral hemorrhage. *Stroke* 2000;31:2665–69
5. Kato H, Izumiyama M, Izumiyama K, et al. Silent cerebral microbleeds on T2*-weighted MRI: correlation with stroke subtype, stroke recurrence, and leukoaraiosis. *Stroke* 2002;33:1536–40
6. Kim DE, Bae HJ, Lee SH, et al. Gradient echo magnetic resonance imaging in the prediction of hemorrhage vs ischemic stroke: a need for the consideration of the extent of leukoaraiosis. *Arch Neurol* 2002;59:425–29
7. Tsushima Y, Aoki J, Endo K. Brain microhemorrhages detected on T2*-weighted gradient-echo MR images. *AJNR Am J Neuroradiol* 2003;24:88–96
8. Naka H, Nomura E, Wakabayashi S, et al. Frequency of asymptomatic microbleeds on T2*-weighted MR images of patients with recurrent stroke: associ-

- ation with combination of stroke subtypes and leukoaraiosis. *AJNR Am J Neuroradiol* 2004;25:714–19
9. Wong KS, Chan YL, Liu JY, et al. Asymptomatic microbleeds as a risk factor for aspirin-associated intracerebral hemorrhages. *Neurology* 2003;60:511–13
 10. Greenberg SM, Finklestein SP, Schaefer PW. Petechial hemorrhages accompanying lobar hemorrhage: detection by gradient-echo MRI. *Neurology* 1996;46:1751–54
 11. Greenberg SM, O'Donnell HC, Schaefer PW. MRI detection of new hemorrhages: potential marker of progression in cerebral amyloid angiopathy. *Neurology* 1999;53:1135–38
 12. Hermier M, Nighoghossian N, Derex L, et al. MRI of acute post-ischemic cerebral hemorrhage in stroke patients: diagnosis with T2*-weighted gradient-echo sequences. *Neuroradiology* 2001;43:809–15
 13. Kidwell CS, Saver JL, Villablanca JP, et al. Magnetic resonance imaging detection of microbleeds before thrombolysis: an emerging application. *Stroke* 2002;33:95–98
 14. Nighoghossian N, Hermier M, Adeleine P, et al. Old microbleeds are a potential risk factor for cerebral bleeding after ischemic stroke: a gradient-echo T2*-weighted brain MRI study. *Stroke* 2002;33:735–42
 15. Fan YH, Zhang L, Lam WW, et al. Cerebral microbleeds as a risk factor for subsequent intracerebral hemorrhages among patients with acute ischemic stroke. *Stroke* 2003;34:2459–62. Epub 2003 Sep 4
 16. Lee SH, Bae HJ, Kwon SJ, et al. Cerebral microbleeds are regionally associated with intracerebral hemorrhage. *Neurology* 2004;62:72–76
 17. Pantoni L, Garcia JH. Pathogenesis of leukoaraiosis: a review. *Stroke* 1997;28:652–59
 18. Kobayashi S, Okada K, Koide H, et al. Subcortical silent brain infarction as a risk factor for clinical stroke. *Stroke* 1997;28:1932–39
 19. Vermeer SE, Hollander M, van Dijk EJ, et al. Silent brain infarcts and white matter lesions increase stroke risk in the general population: the Rotterdam Scan Study. *Stroke* 2003;34:1126–29
 20. Streifler JY, Eliasziw M, Benavente OR, et al. Development and progression of leukoaraiosis in patients with brain ischemia and carotid artery disease. *Stroke* 2003;34:1913–17
 21. Special report from the National Institute of Neurological Disorders and Stroke: classification of cerebrovascular diseases III. *Stroke* 1990;21:637–76
 22. Fazekas F, Chawluk JB, Alavi A, et al. MR signal abnormalities at 1.5 T in Alzheimer's dementia and normal aging. *AJR Am J Roentgenol* 1987;149:351–56