



MR Imaging of Relapsing Multiple Sclerosis Patients Using Ultra-Small-Particle Iron Oxide and Compared with Gadolinium

V. Dousset, B. Brochet, M.S.A. Deloire, L. Lagoarde, B. Barroso, J.-M. Caille and K.G. Petry

This information is current as of July 2, 2025.

AJNR Am J Neuroradiol 2006, 27 (5) 1000-1005
<http://www.ajnr.org/content/27/5/1000>

**ORIGINAL
RESEARCH**

V. Dousset
B. Brochet
M.S.A. Deloire
L. Lagoarde
B. Barroso
J.-M. Caille
K.G. Petry

MR Imaging of Relapsing Multiple Sclerosis Patients Using Ultra-Small-Particle Iron Oxide and Compared with Gadolinium

BACKGROUND AND PURPOSE: Inflammatory multiple sclerosis (MS) lesions are characterized by microglia activation and infiltration of T cells, B cells, and macrophages across the blood-brain barrier (BBB). In the experimental autoimmune encephalomyelitis (EAE) rat model of MS, previous MR imaging investigations with a new contrast agent ultra-small-particle iron oxide (USPIO) that accumulates in phagocytic cells revealed *in vivo* the presence of macrophage brain infiltration. The goal of this study was to characterize MS lesions with the use of this contrast agent.

METHODS: A prospective MR imaging study of 10 patients with MS in acute relapses was achieved by using USPIO and gadolinium.

RESULTS: Twenty-four hours after USPIO injection, 33 acute MS lesions in 9 patients showed USPIO uptake. Lesions were seen as high signal intensities on T1-weighted images and low signal intensities on T2-weighted images. Gadolinium enhancement was seen in 31 of these lesions in 7 patients. These 7 patients presented 24 gadolinium-enhanced lesions that did not enhance with USPIO. Two patients showed USPIO-enhanced lesions but no gadolinium-enhanced lesions.

CONCLUSION: Taken together with earlier findings obtained in experimental models or in human stroke, the visualization of macrophage activity *in vivo* with USPIO characterizes a distinct cellular and inflammatory event of the dynamic process of MS lesion formation. The macrophage activity information obtained with USPIO is distinct and complementary to the increased BBB permeability seen with gadolinium.

I ncreasing evidence supports the role of macrophage infiltration into the brain parenchyma in inflammatory and some neurodegenerative diseases of the central nervous system (CNS).¹ Multiple sclerosis (MS) is the most common autoimmune inflammatory demyelinating disease of the CNS and is characterized by phagocytic attacks of myelin.²⁻⁴ CNS inflammation is characterized by resident microglial cell activation and circulating leukocyte penetration as a result of endothelial cell adhesion associated with various degrees of blood-brain barrier (BBB) permeability.⁵ However, the *in vivo* study of macrophage CNS activity in humans has been hampered by the lack of noninvasive methods. MR imaging has a significant impact upon both the diagnosis of brain and spinal cord lesions and the evaluation of MS therapies.^{6,7} Lesions can be detected on T2-weighted images based on their water content. Given intravenously, gadolinium chelates have typically been used to reveal BBB permeability in inflammatory MS lesions.⁸ Gadolinium molecules passively cross the open BBB and diffuse into the intercellular space. MS lesions that show gadolinium enhancement are now considered acute inflammatory lesions,⁷ though some chronic lesions may also show gadolin-

ium enhancement.⁹ Some observations have demonstrated the absence of gadolinium enhancement in the early onset of acute MS lesions.¹⁰ Gadolinium enhancement in MR imaging is not a predictor of impairment or disability.¹¹ Besides BBB permeability, phagocytic activity of activated microglia and infiltrated hematogenous macrophages plays a major role in MS lesion development. These cells are involved in the direct attack of myelin and in the removal of myelin debris.^{2,3,12} In recent investigations of the experimental autoimmune encephalomyelitis (EAE) rat model of MS, the phagocytic cellular component of inflammatory lesions was detected *in vivo* by MR imaging with a new contrast agent, ultra-small-particle iron oxide (USPIO), that accumulates in phagocytic cells.¹³⁻¹⁸ USPIO has been shown to be avidly captured several hours after intravenous injection by cells with phagocytic activity, particularly those of the mononuclear phagocytic system in a variety of animal models investigated by MR imaging.^{13,15,17-24}

To specifically investigate the CNS infiltration of macrophages in humans during the acute relapse of MS, we prospectively studied 10 patients with MS with the use of MR imaging and USPIO. We also compared, in the same patients, MS lesion enhancement by gadolinium, a marker of increased BBB permeability. The present study shows the ability of MR imaging to monitor *in vivo* the macrophagic activity and illustrates the heterogeneity of inflammatory MS lesions.

Methods

The USPIO contrast agent used in this prospective, single-center, open-labeled clinical phase IIa study was Sinerem (Guerbet Laboratory, Aulnay, France). A dose of 2.6 mg Fe/kg was administered intravenously at a slow rate over a 30-minute period. A control safety of adverse effects was achieved during the infusion and up to 24 hours after.

Received July 29, 2005; accepted after revision September 29.

From University Victor Segalen Bordeaux 2 and Centre Hospitalier Universitaire de Bordeaux, Laboratory of Neurobiology of Myelin Diseases, EA 2966, Bordeaux, France.

This study was supported by "IFR 8 Neurosciences cliniques et expérimentales," the "Centre Hospitalier Universitaire de Bordeaux" and the "Université Victor Segalen Bordeaux 2." Financial support was received from Pôle Santé Aquitaine (V.D.), Conseil Régional d'Aquitaine, Institut National de la Santé et de la Recherche Médicale (K.G.P.).

Ethical approval ALS 3-14F from the local ethical committee: "Comité Consultatif pour la protection des personnes et des biens de Bordeaux" according to the applicable French Law.

Address correspondence to Vincent Dousset, MD, PhD, Service de Neuroradiologie and EA 2966, Hôpital Pellegrin—CHU de Bordeaux, Place Amélie Raba-Léon, 33076 Bordeaux, France.

We prospectively investigated 10 patients (8 women and 2 men) with clinically diagnosed relapsing-relapsing MS during the time of one clinical relapse. Inclusion criteria were: adulthood; a history of relapsing-relapsing definite MS; development of a relapse of MS lasting for between 48 hours and 14 days; a scheduled hospitalization that would last for at least 24 hours after USPIO injection; and informed written consent to participate in the trial. Noninclusion criteria were: progressive MS; presence of contraindication to MR imaging; current treatment with an immunosuppressive drug or with interferon (this criterion was considered only after the recruitment of 5 patients currently treated with immunosuppressive drug or with interferon to ensure the recruitment of at least 5 untreated patients).

The mean age of the 10 patients was 40.8 years. None of the 10 patients had received steroids within the 6 months before the relapse of MS. No steroids were given to treat the relapse before the end of the protocol. Six patients had not been treated with β -interferon therapy or immunosuppressive therapies for the past 6 months. At the time of the relapse, 3 patients were receiving β -interferon therapy and one patient was receiving immunosuppressive therapy. The mean score of expanded disability status scale (EDSS) was 3.8 (minimum 2, maximum 6). MR imaging studies were performed during one relapse of a mean duration of 7.4 days after the onset (minimum 2, maximum 14 days). All patients agreed to participate in this study by signing the approved informed consent form.

MR imaging studies of the brain followed the recommendations for correct repositioning.²⁵ The MR imaging protocol consisted of a T1-weighted sequence (spin-echo, repetition time [TR] = 494 ms, echo time [TE] = 12 ms) with a magnetization transfer pulse to enhance contrast between enhanced and nonenhanced tissues (on resonance composite block pulse 90°-180°-90°; B1 field = 21 μ T, duration = 1.1 ms), and 3 T2-weighted sequences (turbo-spin-echo [TSE] TR = 4347 ms, TE = 100 ms; fluid-attenuated inversion recovery [FLAIR] TR = 1100 ms, TE = 140 ms; gradient echo T2*, TR = 700 ms, TE = 21 ms, flip angle [FA] = 15°). T2*-weighted images were used to enhance the blooming effect of USPIO. All sequences had 22 5-mm thick sections and were identically positioned in the axial direction. Two MR imaging studies were performed on each patient. The first MR imaging (MR imaging 1) included the protocol described above associated with a T1-weighted sequence after intravenous administration of 0.1 mmol/kg gadolinium chelates (Dotarem; Guerbet, Aulnay, France). Two hours after MR imaging 1, USPIO was administered. Because the presence of USPIO in the CNS mediated by phagocytic cells requires at least several hours,²⁶ the second MR imaging (MR imaging 2) using the same protocol as applied for MR imaging 1 was performed 24 hours (\pm 2 hours) later in all 10 patients with the MR imaging protocol described above.

MR images were read independently by 2 neuroradiologists in 2 separate reading sessions. The numbers of USPIO-enhanced lesions and gadolinium-enhanced lesions were determined for each patient. Lesions enhanced by USPIO were determined as increased signal intensity on T1-weighted images and as decreased signal intensity on T2-weighted and T2*-weighted images. Lesions enhanced by gadolinium were determined as increased signal intensity on T1-weighted images. The results of both readings were compared, and in the case of discrepancy in numbering of the lesions, an agreement between the 2 neuroradiologists was obtained by a common reading during a third reading session. In addition, to evaluate the influence of treatment on USPIO and gadolinium uptake, we calculated the number of lesions in previously untreated patients (n = 6) and in those of the patients who were under long-term treatment (n = 4).

Comparison of ultra-small particle iron oxide (USPIO) versus gadolinium MRI to detect multiple sclerosis brain lesions with macrophage infiltration and/or blood-brain barrier permeability

	No. of Patients Out of 10	No. of MRI Brain Lesions (n = 57)
USPIO total	9	33
Gadolinium total	7	55
USPIO and gadolinium	7	31
USPIO only	2	2
Gadolinium only	7	24

Results

We performed MR imaging of MS brain lesions by using USPIO and gadolinium chelates in 10 patients in acute relapse. No significant side effects were noted with either contrast agent.

On MR imaging 2, performed 24 hours after USPIO injection, 9 of the 10 patients presented 33 USPIO-enhanced lesions on T1-weighted images (Figs 1H, 2D, and 3B). Six of these lesions were clearly seen to have low signal intensity on USPIO-enhanced T2-weighted images (Figs 1F and 2C) and T2*-weighted images (Fig 1G). In these lesions, both the high signals on T1-weighted images and the low signals on T2-weighted images were at the same location. Blood vessels, mostly veins, were seen only on T2*-weighted images as dark signal intensity (Fig 1G) corresponding to the circulation of free USPIO particles. No signal intensity change in vessels was seen on T1- or T2-weighted images.

Gadolinium enhancement was detected in 55 MS lesions of 7 of 10 patients (Figs 1D and 3A). The 3 other patients showed no gadolinium enhancement. Thirty-one MS lesions were enhanced by both contrast agents (Figs 1 and 3). Twenty-four MS lesions were enhanced by gadolinium only (Fig 3). Two USPIO-enhanced brain lesions were observed in 2 patients who showed no gadolinium enhancement (Fig 2). In 1 patient, no lesions were enhanced by gadolinium or USPIO.

The 4 patients receiving long-term therapy with either β -interferon or immunosuppressors showed 13 USPIO-enhanced lesions and 25 gadolinium-enhanced lesions. The findings were similar in the group of untreated patients (n = 6) that presented with 20 USPIO-enhanced lesions and 30 gadolinium-enhanced lesions. Table 1 summarizes the quantitative comparison between USPIO-enhanced lesions on MR imaging 2 and gadolinium-enhanced lesions on MR imaging 1.

Discussion

Major Findings of This Study

Our study shows for the first time the ability to detect in vivo, by MR imaging with USPIO, monocyte/macrophage infiltrates in inflammatory MS brain lesions. With both contrast agents, gadolinium and USPIO, different features of the CNS inflammatory process were observed, providing in vivo evidence that regional infiltration of inflammatory cells can be monitored in the presence or absence of increased BBB permeability that facilitates the diffusion of gadolinium. This MR imaging approach using both contrast agents provides a new characterization of the heterogeneity of inflammatory MS lesions.

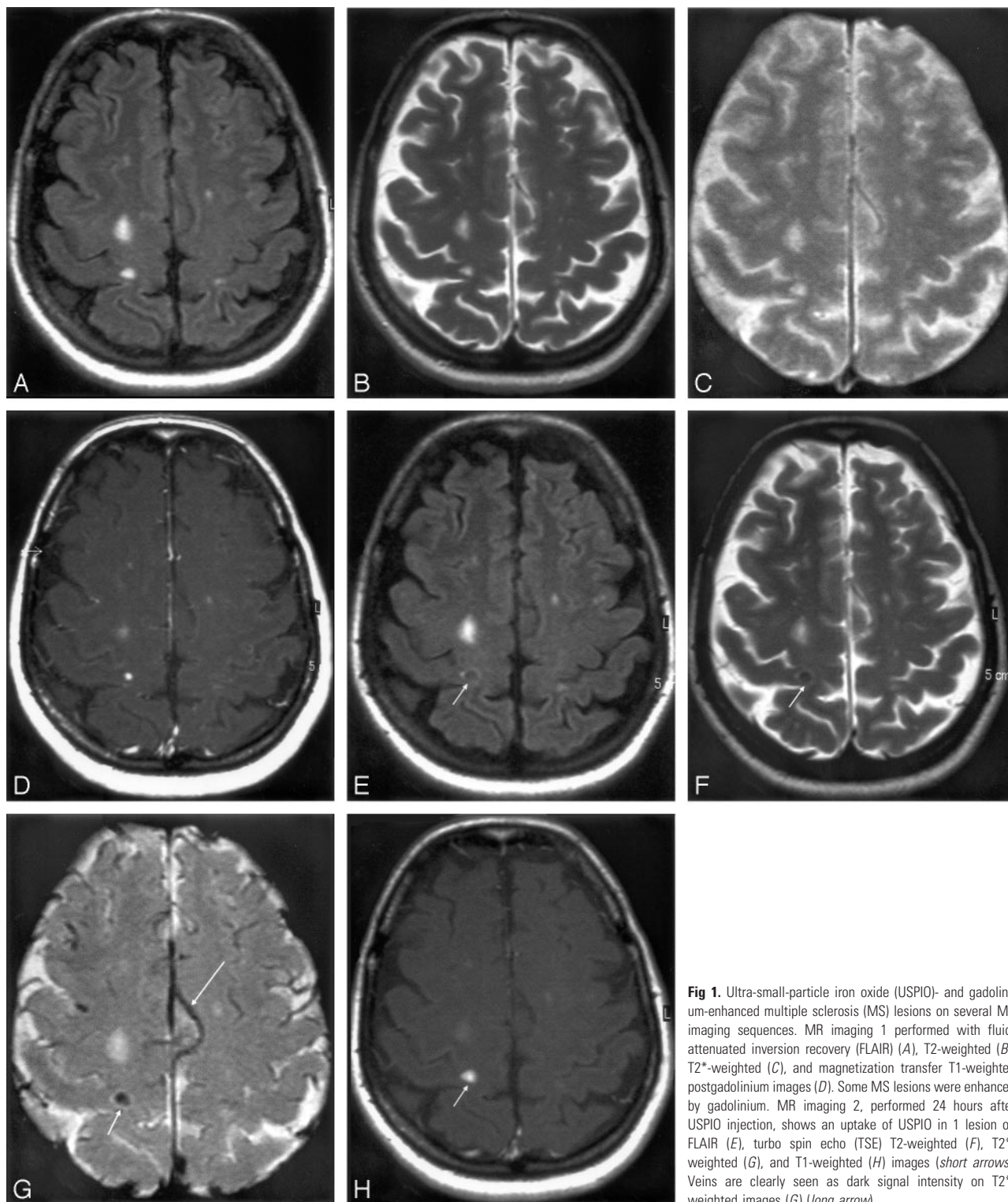

Fig 1. Ultra-small-particle iron oxide (USPIO)- and gadolinium-enhanced multiple sclerosis (MS) lesions on several MR imaging sequences. MR imaging 1 performed with fluid-attenuated inversion recovery (FLAIR) (A), T2-weighted (B), T2*-weighted (C), and magnetization transfer T1-weighted postgadolinium images (D). Some MS lesions were enhanced by gadolinium. MR imaging 2, performed 24 hours after USPIO injection, shows an uptake of USPIO in 1 lesion on FLAIR (E), turbo spin echo (TSE) T2-weighted (F), T2*-weighted (G), and T1-weighted (H) images (short arrows). Veins are clearly seen as dark signal intensity on T2*-weighted images (G) (long arrow).

MS and Macrophages

MS usually begins as a relapsing-remitting process, but as one CNS attack follows another, disability accumulates; ultimately, the illness becomes relentlessly progressive.⁴ MS lesions can be characterized pathologically as active or inactive based on the presence or absence of various inflammatory cell types.^{2,12} One criterion to determine MS lesion activity is the presence of myelin degradation products in macrophages. This feature predominates in active lesions presenting hypercellular

and patchy infiltrates of autoreactive T cells.^{5,27} Another important feature of inflammation is the infiltration of T helper 1 cells and macrophages. Phagocytic cells that are resident microglia and blood-borne macrophages play important roles in balancing the immune reaction, in the attack of myelin, and in the removal of myelin debris.²⁸ Demyelination mediated by other factors, such as humoral auto-antibodies secreted by B cells, is also associated with macrophage activity in both marmoset EAE²⁹ and human MS.³⁰ In vivo techniques that display the cellular component of

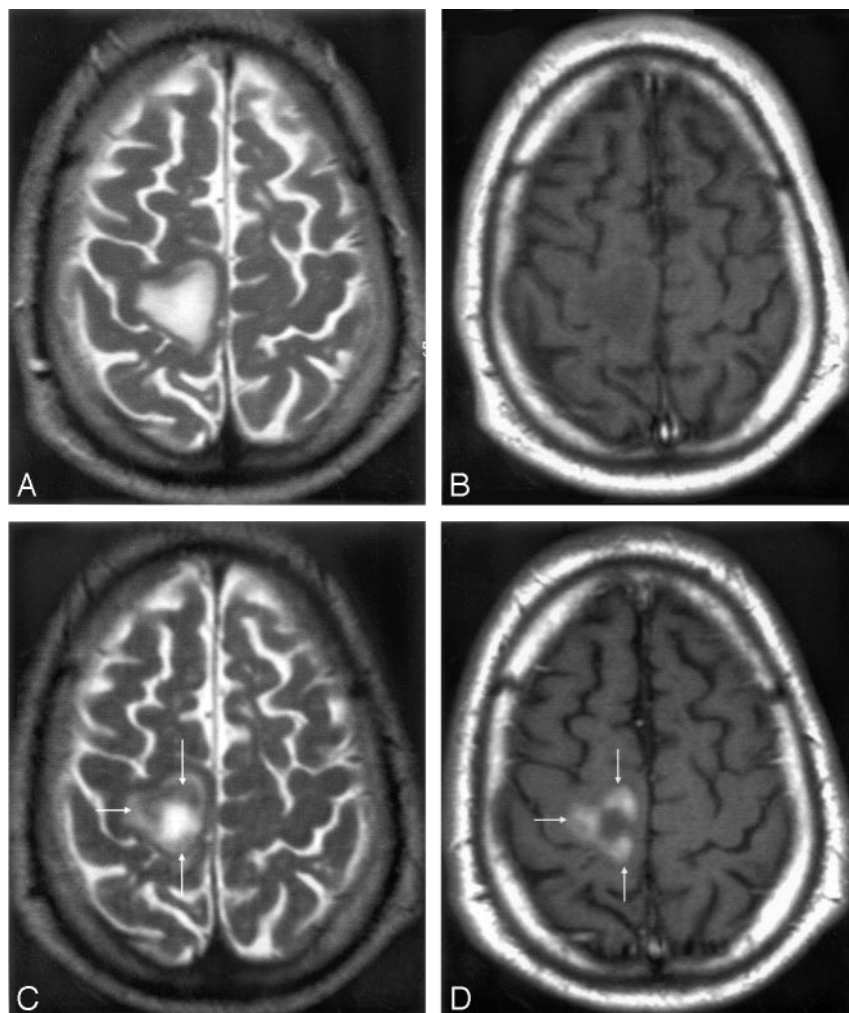

Fig 2. Mismatch of contrast agents uptake in an ultra-small-particle iron oxide (USPIO)-enhanced acute multiple sclerosis (MS) plaque. MR imaging 1 T2-weighted (A) and T1-weighted postgadolinium images (B) shows a large MS lesion that was not enhanced by gadolinium. MR imaging 2 shows the USPIO uptake at the periphery of the lesion (arrows), seen as a decreased signal intensity on T2-weighted images (C) and a high signal intensity on T1-weighted images (D). According to histologic observations (Lucchinetti et al, 2000), the number of macrophages at the center of acute MS lesions is usually minor.

inflammation would help in the understanding of the dynamic process of MS and in the therapeutic strategy for individual patients.

MS and MR Imaging

In correlation with these morphologic characteristics of active MS lesions, MR imaging investigations provide complementary *in vivo* information. The strengths of MR imaging are (1) to provide an *in vivo* insight in MS pathophysiology, (2) to follow the natural history of the disease, and (3) to evaluate the efficacy of treatments.^{6,7} T2-weighted sequences investigate the water content in tissues and T1-weighted or magnetization transfer sequences observe the relationship between water and macromolecules in membranes.^{31,32} Contrast agents such as gadolinium chelates can reveal the presence of BBB disruption in MS lesions, thus characterizing one feature of inflammation.⁸ However, so far, no MR imaging or other imaging techniques have allowed us to determine *in vivo* the cellular component of inflammation.

Detection of USPIO in MS Lesions

The present study tracks *in vivo* the infiltration of blood-borne macrophages into MS lesions by using USPIO. All USPIO-enhanced lesions were seen on T1-weighted images; fewer were also seen on T2-weighted images. In other studies conducted at comparable magnetic field strengths in human

tumors,³³ EAE rats,¹⁸ and human ischemic stroke,³⁴ USPIO was detected on T1-weighted images as areas of high signal intensity, making these agents ideal for accurate cellular imaging in clinical practice. An increased signal intensity on T1-weighted images at 1.5T has been well demonstrated *in vitro* in USPIO-loaded cells.³⁵ Conversely, free USPIO particles still present in the bloodstream 24 hours after injection were not detectable on T1-weighted images and T2-weighted images but produced a strong loss of signal intensity in vessels on T2*-weighted images. It might be that lesions showing both T1 and T2 signal intensity alterations as a result of USPIO were likely to contain higher amounts of USPIO and more important phagocytic cell infiltrates than lesions showing T1 signal intensity alteration alone. However, on T2-weighted images, only lesions demonstrating clearly low signal intensity were detectable. Thus, several lesions

with USPIO uptake detected in T1-weighted images might have been missed on T2-weighted images because of the difficulty in assessing a minor or moderate drop of signal intensity on lesions still remaining with a high signal intensity compared with the surrounding normal white matter.

Location of USPIO Particles

No histology could ethically be performed in the patients with MS in this study. However, based on the results obtained on EAE rats, we hypothesize that USPIO enhancement was derived from migrating USPIO-loaded monocytes crossing the BBB in response to inflammatory chemokines. The pharmacokinetic behavior of USPIO is to accumulate several hours after intravenous injection in cells of the mononuclear phagocytic system, especially in the macrophages of the lymph nodes and spleen.¹⁹⁻²¹ Several experimental studies have demonstrated the incorporation of USPIO by phagocytic cells in EAE,¹³⁻¹⁷ in experimental brain ischemia,^{22,24} and in experimental brain tumors.³⁶ The detection of USPIO in phagocytic cells within brain lesions of the rat animal model of MS emphasized the potential of this experimental approach to visualize *in vivo* monocyte cell infiltrates in human MS by MR imaging. In the human CNS, USPIO has been used to delineate brain tumors³³ and to show macrophages in ischemic stroke.³⁴ Our findings indicate that the USPIO contrast agent

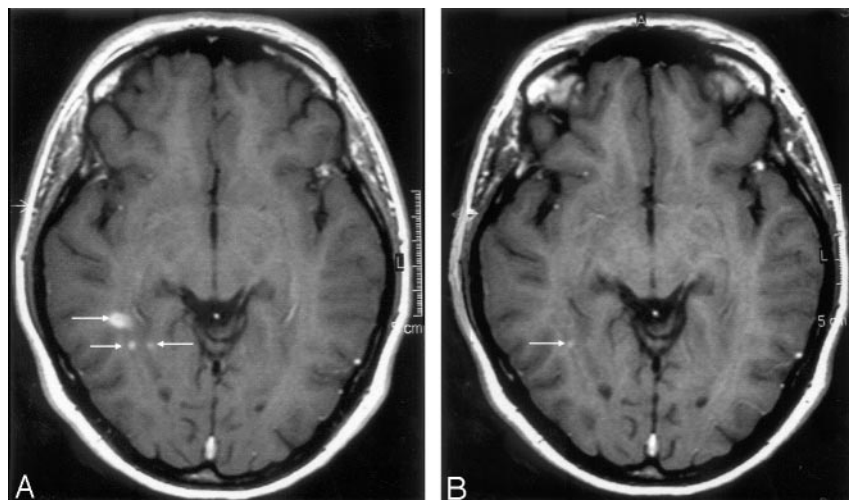

Fig 3. Mismatch of contrast agent uptake in gadolinium-enhanced acute multiple sclerosis (MS) plaques. MR imaging 1 T1-weighted image (A) revealing the presence of 3 gadolinium-enhanced MS lesions (arrows). MR imaging 2 T1-weighted image (B) reveals USPIO enhancement in only one small lesion (arrow).

can reveal with high sensitivity the presence of phagocytic cells in MS lesions.

Comparison USPIO versus Gadolinium

MR imaging with gadolinium and USPIO revealed a total of 57 enhanced lesions, 31 of which were detected with both contrast agents. The remaining 26 lesions showed 2 specific enhancements, one with gadolinium only ($n = 24$) and the other with USPIO only ($n = 2$). The 2 lesions that showed enhancement with USPIO alone present the feature of phagocytic activity in brain, without detectable BBB permeability. Because these 2 patients were negative for gadolinium enhancement, active inflammatory lesions would not have been diagnosed. Observations of inflammatory acute MS lesions that do not enhance with gadolinium have already been made using other MR imaging or MR spectroscopy techniques.¹⁰ Similar findings were observed in the rat EAE model, where, in acute lesions, USPIO enhancement was present without gadolinium enhancement^{14,17} and more recently in human ischemic stroke.³⁴ Because the size of gadolinium chelates is a thousand times smaller than USPIO particles, a passive crossing of USPIO is excluded. Thus, our study sustains the hypothesis of USPIO-loaded monocytes actively crossing the BBB.

The match and mismatch of both contrast agents' uptake may indicate that cellular inflow and BBB permeability are spatially or temporally independent. We are aware that the BBB integrity changes as lesions evolve. One can argue that USPIO imaging was performed 24 hours after the MR imaging obtained with gadolinium, allowing permeability changes of the BBB. This hypothesis deserves to design another study with serial MR imaging over a short time period. Delayed scanning or higher doses of gadolinium might have increased the number of gadolinium-enhanced lesions and might have enhanced the 2 gadolinium-negative/USPIO-positive lesions. In this preliminary study, not all the MR imaging modalities used in MS could be compared with USPIO enhancement. Further studies are needed in this respect.

Significance of Gadolinium Enhancement in USPIO-Enhanced or -Nonenhanced Lesions

Gadolinium enhancement may be interpreted as a sign of an active lesion, but gadolinium may also cross the BBB in inactive chronic lesions.^{6,9} The biologic compartment of gadolinium

ium, the interstitial space, therefore carries different meaning than the intracellular location of USPIO in phagocytic cells. In our study, lesions with gadolinium enhancement might reveal only BBB permeability without infiltrating phagocytic cells.

The precise clinical significance of gadolinium enhancement remains unknown. Although it is considered a predictor with moderate ability for the occurrence of relapses, it is not predictive for cumulative impairment or disability.¹¹ This discrepancy supports the idea that various pathogenic mechanisms are operative in the occurrence of relapses and in the development of long-term disability in MS. Therefore, some inflammatory gadolinium-enhanced lesions may not experience tissue destruction. The MR imaging of phagocytic cells that removes the myelin debris may provide a stronger predictor for MS disease development than the imaging of increased BBB permeability. Longitudinal studies are needed to determine the MS destructive phenomenon in gadolinium- and/or USPIO enhanced lesions. The data provided in this study cannot be generalized to the all patients with MS. More studies are needed to investigate the use of USPIO in the progressive forms of MS.

occurrence of relapses, it is not predictive for cumulative impairment or disability.¹¹ This discrepancy supports the idea that various pathogenic mechanisms are operative in the occurrence of relapses and in the development of long-term disability in MS. Therefore, some inflammatory gadolinium-enhanced lesions may not experience tissue destruction. The MR imaging of phagocytic cells that removes the myelin debris may provide a stronger predictor for MS disease development than the imaging of increased BBB permeability. Longitudinal studies are needed to determine the MS destructive phenomenon in gadolinium- and/or USPIO enhanced lesions. The data provided in this study cannot be generalized to the all patients with MS. More studies are needed to investigate the use of USPIO in the progressive forms of MS.

Treated and Untreated Patients

There were no differences between patients receiving long-term β -interferon or immunosuppressors and untreated patients in the ability of both contrast agents to demonstrate the presence of new active lesions in patients with MS relapses. This emphasizes the possibility to combine both gadolinium and USPIO for MR imaging evaluation of therapeutic trials including patients receiving long-term treatment.

Conclusion

This study encourages a strategy to monitor in vivo macrophage activity in human diseases with infiltration of monocytes.

Acknowledgments

We thank Drs. S. Gaillard and B. Bonnemain from the Guerbet Group, Dr. V. Sesay from the Department of Neuroradiology, and all the study contributors from the Departments of Neurology and Neuroradiology at the Pellegrin University Hospital, Bordeaux, France, for their helpful discussions, and Dr. J.K.V. Reichardt, USC Los Angeles, for critical reading of the manuscript.

References

1. Raivich G, Banati R. Brain microglia and blood-derived macrophages: molecular profiles and functional roles in multiple sclerosis and animal models of autoimmune demyelinating disease. *Brain Res Brain Res Rev* 2004;46:261–81

2. Kornek B, Lassmann H. **Neuropathology of multiple sclerosis—new concepts.** *Brain Res Bull* 2003;61:321–26
3. Lucchinetti C, Brück W, Noseworthy J. **Multiple sclerosis: recent developments in neuropathology, pathogenesis, magnetic resonance imaging studies and treatment.** *Curr Opin Neurol* 2001;14:259–69
4. Noseworthy JH, Lucchinetti C, Rodriguez M, et al. **Multiple sclerosis.** *N Engl J Med* 2000;343:938–52
5. Brück W, Porada P, Poser S, et al. **Monocyte/macrophage differentiation in early multiple sclerosis lesions.** *Ann Neurol* 1995;38:788–96
6. Miller DH, Grossman RI, Reingold SC, et al. **The role of magnetic resonance techniques in understanding and managing multiple sclerosis.** *Brain* 1998;121:3–24
7. Filippi M, Grossman RI. **MRI techniques to monitor MS evolution. The present and the future.** *Neurology* 2002;58:1147–53
8. Grossman RI, Braffman BH, Brorson JR, et al. **Multiple sclerosis: serial study of gadolinium-enhanced MR imaging.** *Radiology* 1988;169:117–22
9. Barnes D, Munro PM, Youl BD, et al. **The longstanding MS lesion. A quantitative MRI and electron microscopic study.** *Brain* 1991;114:1271–80
10. Narayana PA, Doyle TJ, Lai D, et al. **Serial proton magnetic resonance spectroscopic imaging, contrast-enhanced magnetic resonance imaging, and quantitative lesion volumetry in multiple sclerosis.** *Ann Neurol* 1998;43:56–71
11. Kappos L, Moeri D, Radue EW, et al. **Predictive value of gadolinium-enhanced magnetic resonance imaging for relapse rate and changes in disability or impairment in multiple sclerosis: a meta-analysis. Gadolinium MRI meta-analysis group.** *Lancet* 1999;353:964–69
12. Lassmann H, Brück W, Lucchinetti C. **Heterogeneity of multiple sclerosis pathogenesis: implications for diagnosis and therapy.** *Trends Mol Med* 2001;7:115–21
13. Dousset V, Delalande C, Ballarino L, et al. **In vivo macrophage activity imaging in the central nervous system detected by magnetic resonance.** *Magn Reson Med* 1999;41:329–33
14. Dousset V, Ballarino L, Delalande C, et al. **Comparison of ultrasmall particles of iron oxide (USPIO) T2-weighted, conventional T2-weighted and gadolinium-enhanced T1-weighted MR images in rats with experimental autoimmune encephalomyelitis.** *AJNR Am J Neuroradiol* 1999;20:223–27
15. Rausch M, Hiestand P, Baumann D, et al. **MRI-based monitoring of inflammation and tissue damage in acute and chronic relapsing EAE.** *Magn Reson Med* 2003;50:309–14
16. Deloire MS, Touil T, Brochet B, et al. **Macrophage brain infiltration in experimental autoimmune encephalomyelitis is not completely compromised by suppressed T-cell invasion: in vivo magnetic resonance imaging illustration in effective anti-VLA-4 antibody treatment.** *Mult Scler* 2004;10:540–48
17. Floris S, Blezer ELA, Schreibelt G, et al. **Blood-brain barrier permeability and monocyte infiltration in experimental allergic encephalomyelitis. A quantitative study.** *Brain* 2004;127:616–27
18. Pirkio I, Johnson A, Ciric B, et al. **In vivo magnetic resonance imaging of immune cells in the central nervous system with superparamagnetic antibodies.** *FASEB* 2004;18:179–81
19. Weissleder R, Elizondo G, Wittenberg J, et al. **Ultrasmall superparamagnetic iron oxide: characterization of a new class contrast agents for MR imaging.** *Radiology* 1990;175:494–98
20. Schulze E, Ferrucci JT Jr, Poss K, et al. **Cellular uptake and trafficking of a prototypal magnetic iron oxide label in vitro.** *Invest Radiol* 1995;30:604–10
21. Moore A, Weissleder R, Bogdanov A. **Uptake of dextran-coated monocrySTALLINE iron oxides in tumor cells and macrophages.** *J Magn Reson Imaging* 1997;7:1140–45
22. Rausch M, Sauter A, Fröhlich J, et al. **Dynamic patterns of USPIO enhancement can be observed in macrophages after ischemic brain damage.** *Magn Reson Med* 2001;46:1018–22
23. Ruehm SG, Corot C, Vogt P, et al. **Magnetic resonance imaging of atherosclerotic plaque with ultrasmall superparamagnetic particles of iron oxide in hyperlipidemic rabbits.** *Circulation* 2001;103:415–22
24. Schroeter M, Saleh A, Wiedermann D, et al. **Histochemical detection of ultrasmall superparamagnetic iron oxide (USPIO) contrast medium uptake in experimental brain ischemia.** *Magn Reson Med* 2004;52:403–06
25. Miller DH, Albert PS, Barkhof F, et al. **Guidelines for the use of magnetic resonance techniques to monitor the treatment of multiple sclerosis.** *Ann Neurol* 1996;39:6–16
26. Dousset V, Gomez C, Petry KG, et al. **Dose and scanning delay using USPIO for central nervous system macrophage imaging.** *MAGMA* 1999;8:185–89
27. Wekerle H. **Immunology of multiple sclerosis.** In: Compston A, ed. *McAlpine's multiple sclerosis*. 3rd ed. London: Churchill Livingstone; 1998:379–407
28. Martin R, McFarland H. **Immunological aspects of experimental allergic encephalomyelitis and multiple sclerosis.** *Crit Rev Clin Lab Sci* 1995;32:121–82
29. Genain CP, Canella B, Hauser SL, et al. **Identification of autoantibodies associated with myelin damage in multiple sclerosis.** *Nat Med* 1999;5:170–75
30. Lucchinetti CF, Brück W, Parisi J, et al. **Heterogeneity of multiple sclerosis lesions; implications for the pathogenesis of demyelination.** *Ann Neurol* 2000;47:707–17
31. Truyen L, van Waesberghe JH, van Walderveen MA, et al. **Accumulation of hypointense lesions (“black holes”) on T1 spin-echo MRI correlates with disease progression in multiple sclerosis.** *Neurology* 1996;47:1469–76
32. Miki Y, Grossman RI, Udupa JK, et al. **Differences between relapsing-remitting and chronic progressive multiple sclerosis as determined with quantitative MR imaging.** *Radiology* 1999;210:769–74
33. Enochs WS, Harsh G, Hochberg F, et al. **Improved delineation of human brain tumors on MR images using a long-circulating, superparamagnetic iron oxide agent.** *J Magn Reson Imaging* 1999;9:228–32
34. Saleh A, Schroeter M, Jonkmanns C, et al. **In vivo MRI of brain inflammation in human ischaemic stroke.** *Brain* 2004;127:1670–77
35. Daldrop-Link HE, Rudelius M, Oostendorp RAJ, et al. **Targeting of hematopoietic progenitor cells with MR contrast agents.** *Radiology* 2003;228:760–67
36. Zimmer C, Weissleder R, Poss K, et al. **MR imaging of phagocytosis in experimental gliomas.** *Radiology* 1995;197:533–38