

Generic Contrast Agents

Our portfolio is growing to serve you better. Now you have a choice.



[VIEW CATALOG](#)

AJNR

Neuropathology for the Neuroradiologist: Plaques and Tangles

F.J. Wippold II, N. Cairns, K. Vo, D.M. Holtzman and J.C. Morris

AJNR Am J Neuroradiol 2008, 29 (1) 18-22

doi: <https://doi.org/10.3174/ajnr.A0781>

<http://www.ajnr.org/content/29/1/18>

This information is current as
of May 9, 2025.

F.J. Wippold II
N. Cairns
K. Vo
D.M. Holtzman
J.C. Morris

Neuropathology for the Neuroradiologist: Plaques and Tangles

SUMMARY: Histologically identified intracellular and extracellular inclusions and structures often provide a tissue diagnosis of a specific disease process. Moreover, these deposits may provide clues about the pathogenesis of the disease in which they are found. Two distinctive structures seen within the brains of patients clinically diagnosed with dementia of the Alzheimer type are extracellular plaques and intracellular neurofibrillary tangles. The purpose of this report is to review the significance of plaques and neurofibrillary tangles in the context of Alzheimer disease.

Histologically identified cellular deposits often provide a tissue diagnosis as well as clues about the pathogenesis of the disease that they represent. Two distinctive structures seen within brains of patients with dementia of the Alzheimer type (DAT) are plaques and tangles. Appreciation of these tissue inclusions enhances the interactions of the neuroradiologist with the neuropathologist, neurologist, geriatric psychiatrist, and geriatrician and deepens the understanding of Alzheimer disease (AD), the all-too-common neurodegenerative disorder. Moreover, neuroradiologists are likely to play important roles in the future regarding the detection and differential diagnosis of AD, given the increasing prevalence of DAT in the aging population and promising research aided by such tools as positron-emission tomography (PET), quantitative structural imaging, molecular imaging, diffusion tensor imaging, and functional MR imaging. The purpose of this report is to review the significance of plaques and tangles in AD.

Background

In November 1901, a 51-year-old woman living in Frankfurt, Germany, experienced increasing confusion, paranoia, and delusions and was admitted to the local asylum. There she was examined by the young psychiatrist Alois Alzheimer (1864–1915).^{1–3} Auguste D., as she was named in various reports, was fascinating in that her obvious dementia and complicating psychosis occurred at a much earlier age than the often-observed dementia of the elderly and that her deterioration progressed relatively rapidly.⁴ Following her hospitalization, Alzheimer left Frankfurt to join the famed pioneer of psychiatric taxonomy, Emil Wilhelm Magnus George Kraepelin (1856–

1926), at the Psychiatry Department of Heidelberg University. Both physicians subsequently moved to Munich, where Kraepelin assumed the chair of Psychiatry at the Ludwig-Maximilians-Universität and built an internationally recognized program noted for the groundbreaking concept of biologic causation and neuropathologic correlation of disease presenting as psychiatric illness.^{5,6} When Auguste D. died in 1906, her brain was sent to Alzheimer in Munich for dissection at his request. He would present his findings at the 37th annual meeting of Southwest German psychiatrists in Tübingen, Germany, in November of that year, and would publish the account in 1907.⁷ His terse but extraordinarily prescient observations would launch a century of investigation into the causes of this early-onset dementia.

In that report, Alzheimer described miliary foci of extracellular structures, which would later be known as “plaques” as well as previously unrecognized intracellular flame-shaped fiberlike bundles that would be named “tangles.”^{7,8} Alzheimer was a fastidious observer and excellent microscopist, and his descriptions are still regarded as highly accurate. Alzheimer’s student and colleague, Gaetano Perusini (1879–1915), would later compile 4 cases, including Alzheimer’s original patient, and would more fully outline the clinical and pathologic findings.^{9,10} By 1910, Alzheimer had extensively studied the 3-year downhill course of a second patient, Johann F., a 56-year-old day laborer. Notably, this patient did not demonstrate tangles.^{1,11,12} Convinced that the early onset distinguished these patients, Kraepelin honored his protégé by naming the presenile dementing disorder “Alzheimer disease” in the eighth edition of his then-standard psychiatry textbook.^{5,13–16} Alzheimer’s contribution to knowledge about presenile dementia resides in his identification of the clinical and pathologic features of the disorder, which, in turn, contributed to the recognition that dementia was an illness rather than an expected phenomenon of aging. Refinement of pathologic techniques some decades later would rekindle interest in this disorder.

What Are Plaques?

Alzheimer’s first foundational observation was the presence of small spheric structures within the cerebral cortex, measuring 10–160 μm in diameter, which he termed “drusen” or “plaques.”^{17,18} Alzheimer was not the first investigator to describe cerebral plaques, though he was the first individual to record their presence in the presenile form of dementia. Several earlier researchers had noted similar inclusions in the cortex of autopsied elderly patients with dementia.^{17,19–22} Even the acclaimed Czech neurologist and psychiatrist, Arnold Pick

Received June 20, 2007; accepted after revision June 27.

From the Mallinckrodt Institute of Radiology (F.J.W., K.V.), Washington University School of Medicine, St. Louis, Mo; Department of Radiology (F.J.W., K.V.), Barnes-Jewish Hospital South, St. Louis, Mo; Department of Radiology/Nuclear Medicine (F.J.W.), F. Edward Hébert School of Medicine, Uniformed Services University of the Health Sciences, Bethesda, Md; Alzheimer Disease Research Center (F.J.W., N.C., D.M.H., J.C.M.), Washington University School of Medicine, St. Louis, Mo; Neuropathology Division (N.C.), Department of Pathology and Immunology, Washington University School of Medicine, St. Louis, Mo; Hope Center for Neurological Disorders (N.C., D.M.H.), Washington University School of Medicine, St. Louis, Mo; and Department of Neurology and Neurological Surgery (D.M.H., J.C.M.), Washington University School of Medicine, St. Louis, Mo.

Supported by National Institute on Aging grants: P50 AG05681 and P01 AG03991.

The opinions and assertions contained herein are the private views of the authors and are not to be construed as official or as reflecting the views of the United States Department of Defense.

Please address correspondence to: Franz J. Wippold II, MD, Neuroradiology Section, Mallinckrodt Institute of Radiology, Washington University Medical Center, 510 South Kingshighway Blvd, St. Louis, MO 63110; e-mail: wippoldf@wustl.edu

DOI 10.3174/ajnr.A0781

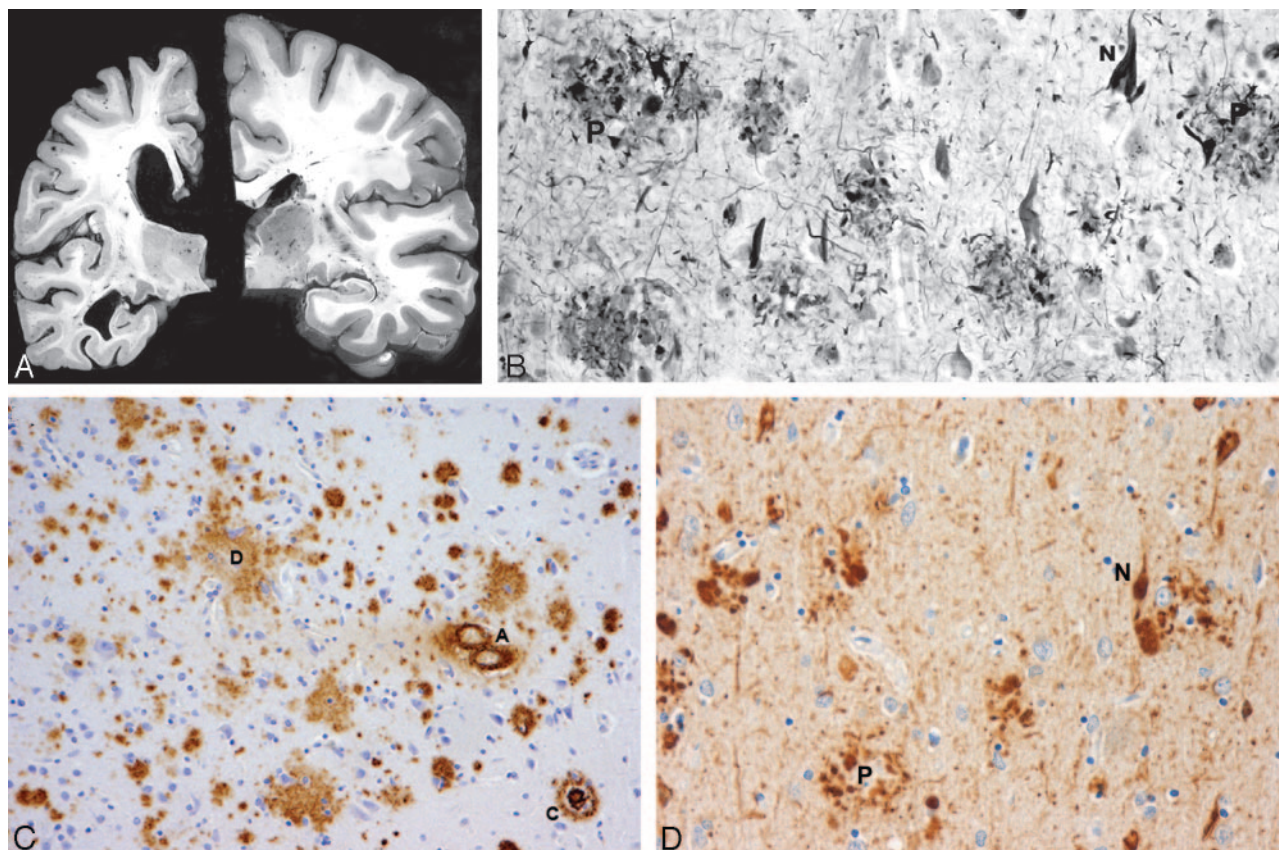

Fig 1. A, Atrophy of the brain. On the left, a section of the hemibrain of a 70-year-old patient with AD and, on the right, a healthy aged control brain. The AD brain shows marked atrophy, dilation of the lateral ventricle, and a small hippocampus. B, Neurofibrillary tangles (N) and neuritic plaques (P) in the hippocampus. Modified Bielschowsky silver impregnation. C, β -amyloidosis in the frontal lobe: a diffuse plaque (D), a cored plaque (C), and cerebral amyloid angiopathy (A). β -amyloid (10D5) immunohistochemistry. D, Neurofibrillary tangles (N) and neuritic plaques (P) in the frontal lobe. Phosphorylated δ immunohistochemistry.

(1851–1924), Kraepelin’s archrival and chief psychiatrist at the University of Prague, who is now known for the fronto-temporal subtype of dementia that bears his name, had recognized focal abnormalities in the cortex of an elderly patient.³

Plaques are proteinaceous extracellular deposits consisting primarily of amyloid- β ($A\beta$) peptide fragments. The most abundant species of $A\beta$ found in plaques are either 40 or 42 amino acid residues in length (Fig 1).^{18,21,23,24} The β designation is derived from the secondary structure of the constituent protein in which parallel strands of amino acids are laterally associated with each other due to hydrogen bondings to form a sheetlike configuration of protein known as a β -pleated sheet. Curiously, the name “amyloid” (derived from Latin “amylum” or starch), as coined by the famous German pathologist and statesman, Rudolph Ludwig Karl Virchow (1821–1902), is a misnomer, because he thought the protein was actually a starchlike compound, due to its behavior with periodic-acid-Schiff stain.²⁵ In addition to the $A\beta$ peptide, plaques also contain a variety of other components such as apolipoprotein E, α -1-antichymotrypsin, and proteoglycans.^{18,24}

Associated with many of the plaques is evidence of inflammation and abnormal neuronal processes called dystrophic neurites.²⁴ Fibrous astrocytes demonstrating increased amounts of glial fibrillary acidic protein (GFAP) mark this inflammatory response.^{18,26} GFAP is a cytoskeletal intermediate protein filament involved in glial cell adhesion, motility, and shape and tends to be upregulated in stress and injury.^{27–30}

Fibrous astrocytes also appear in regions of neurofibrillary tangles (NFTs) and neuronal loss.¹⁸ Additionally, activated microglia surround plaques. They likely participate in pathogenesis, but their exact role remains unclear.¹⁸

The dystrophic neurites, consisting of swollen axons and dendrites containing lysosome-related attenuated bodies, immunologically stain for chromogranin A and ubiquitin. Chromogranin A is a secretory protein found in neurons and endocrine cells, and ubiquitin is a protein that regulates nonlysosomal degradation of other proteins.^{27,31–33} Some of these neurites may also contain paired helical filaments, which are strands of an aggregated protein known as τ , wound in a leftward configuration, repeating every 80 nm.^{24,34,35}

Several types of plaques have been described. Diffuse plaques are focal poorly margined collections of aggregated $A\beta$ peptide that are not fibrillar and that lack dystrophic neurites, glial reaction, or any organized internal architecture.^{18,36} Neuritic plaques contain an attenuated central core of fibrillar $A\beta$ peptide and have neighboring dystrophic neurites.^{18,24,37} They are associated with the degeneration observed at the synaptic junction and are surrounded by reactive astrocytes and activated microglial cells.^{24,37} Neuritic plaques also frequently are associated complement factors and immunoglobulins and a surrounding halo that includes fiberlike structures.^{37,38} Finally, so-called burnt-out plaques represent an end stage process and feature a condensed amyloid core without associated neurites.²⁴ Some investigators contend that the stages of

plaque development and resultant neuronal damage begin with the formation of the diffuse plaque, which then advances to the neuritic variety and eventually concludes with the burnt-out type.^{24,39} There is, however, no direct evidence that an evolution of plaque formation occurs.

Plaques occur abundantly in regions of the association areas of the neocortex, posterior cingulate, and limbic cortex.¹⁸ With the progression of the disease, plaque attenuation increases, with only late involvement of the primary sensory and motor areas.⁴⁰

What Are Tangles?

Although plaques had been previously recognized, Alzheimer's novel observation was the presence of intraneuronal NFTs ("Fibrillenbündel").^{7,17} These tangles resemble condensed serpentine fibrils and are primarily composed of τ protein arranged in hyperphosphorylated paired helical strands (Fig 1).^{23,34,41} Normal τ protein promotes the assembly of microtubules, which, in turn, help organize the 3D architecture of the neuron and assist in the transportation of protein and enzyme-containing vesicles essential in cell maintenance and function.⁴² For unclear reasons, τ protein aggregates inside neurons and their processes, and microtubules tend to depolymerize. This process is associated with hyperphosphorylation of τ protein and likely disrupts normal microtubule function. In addition, aggregated τ protein itself may lead to neuronal dysfunction.^{23,43} The cause for the abnormal phosphorylation is unclear, but altered function of several protein kinases or phosphatases or a maladaptation due to cellular or microenvironmental stress may be implicated.^{44,45}

Initially, the τ protein is dispersed within the neurons. As it aggregates into defined filaments, silver staining reveals the classic NFTs within the neuronal cell bodies and dendrites. With the death of the neurons, the NFTs remain as extracellular "ghost tangles" or "tombstones."²⁴ The NFTs demonstrate a consistent pattern of involvement that may be useful for staging the disease in autopsied brain specimens.^{18,40,46,47} Patients with preclinical DAT have significant entorhinal cortex involvement with progression to the limbic cortex and eventually the isocortex as the disease clinically advances.^{40,46,47} However, τ pathology is not restricted to DAT. NFTs have also been identified in neurons, astrocytes, and oligodendrocytes of progressive supranuclear palsy, corticobasal degeneration, Pick disease, Parkinson dementia complex of Guam, and certain forms of familial frontotemporal dementia. Apparently, different patterns of hyperphosphorylation, involving the several isoforms of τ protein, are observed with clinically and pathologically unique manifestations. Most interesting, these other neurodegenerative disorders typically do not have plaques, which are always observed in DAT.²¹

Plaques, Tangles, and Dementia

Although the combination of $A\beta$ plaques and NFTs was soon recognized as a histopathologic hallmark of DAT, the pathogenesis of the development of the clinical syndrome remained unclear for many years. Even Alzheimer acknowledged that these abnormal structures likely were associated with neuronal dysfunction; however, it was uncertain at the time whether the histopathologic findings were cause or effect.^{7,8,11,17} To this day, the relationship between plaques and tangles is also

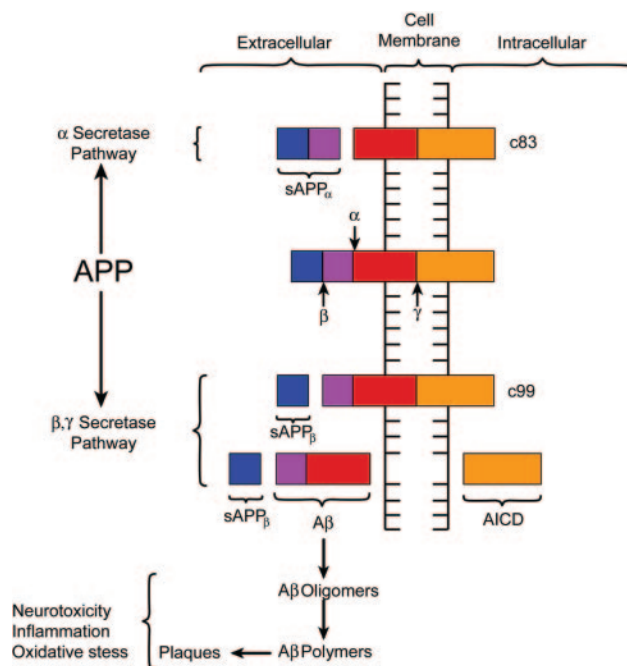

Fig 2. Diagrammatic representation of APP processing. APP is a transmembrane protein with both extra- and intracellular components. APP is processed by 2 competing pathways. The α -secretase pathway generates $sAPP_{\alpha}$ and C83 protein by cleavage of the α -secretase enzyme (α). In the β -secretase pathway, the enzyme β -secretase (β) cleaves APP into an $sAPP_{\beta}$ fragment and a C99 fragment. The C99 fragment is further cleaved by γ -secretase enzyme (γ) into an amyloid β fragment ($A\beta$) and an AICD fragment. The $A\beta$ fragments polymerize. The oligomers and polymers exhibit neurotoxicity. As polymerization proceeds to more complex forms, senile plaques are developed. The C83 fragment is also further processed. However, the function of its products is not fully understood. (The relative sizes of the protein fragments are not drawn to scale.)

incompletely understood. In Alzheimer's second patient, no NFTs were noted, leading some investigators to consider that $A\beta$ pathology may precede and even promote τ pathologies.^{23,48} To date, however, no proved mechanisms directly link the formation of NFTs to $A\beta$ pathology.^{37,49}

Despite lingering uncertainties, most investigators would agree that the $A\beta$ peptide plays a significant role in the pathogenesis of AD. The $A\beta$ peptide is derived from the metabolism of amyloid precursor protein (APP), a transmembrane glycoprotein processed through endoplasmic reticulum and endosomal and lysosomal pathways and possesses extracellular and intracellular components (Fig 2).²³ The prevalence of at least 10 identified isoforms of APP throughout the body suggests a potential role in normal cellular physiology.^{23,34,45,50} Metabolism of APP can be accomplished through an α -secretase pathway or an alternate and competing β - γ -secretase pathway. The α -secretase pathway entails the cleaving of APP by a protease, known as α -secretase, into an extracellular $sAPP_{\alpha}$ fragment and residual C83 fragment but does not produce $A\beta$. The $sAPP_{\alpha}$ fragment may actually possess some neuroprotective function. The alternate β - γ -secretase pathway is believed to be problematic in that it generates the $A\beta$ peptide. A protease known as β -secretase cleaves APP, creating an extracellular $sAPP_{\beta}$ fragment and a membrane-spanning C99 fragment. The C99 fragment is in turn cleaved by yet another protease known as γ -secretase to form the $A\beta$ peptide, which is ultimately secreted, and the APP intracellular domain (AICD) fragment. The $A\beta$ peptide under certain circum-

stances, can form highly neurotoxic aggregates consisting of oligomers, which subsequently polymerize into larger fibrillary collections that become plaques.^{23,37,45} A β peptides in the form of oligomers, fibrils, and other species are not only neurotoxic under certain conditions but also proinflammatory and are thought to be involved in oxidative stress. Some investigators have even presented evidence suggesting that A β can induce hyperphosphorylation and aggregation of τ protein, but the detailed relationship of amyloid with τ protein and NFTs is not well understood.⁵¹

Interest in amyloid metabolism and the potential role of A β and APP proteins in DAT was stimulated in part by the discovery of genetic anomalies associated with AD.²¹ For example, mutations in presenilin 1 have been associated with a rare early-onset autosomal dominant familial form of DAT. Presenilin 1 is part of the γ -secretase complex and regulates the cleavage of APP by γ -secretase. Mutations tend to increase the ratio of the A β -42 form compared with A β -40 variety of protein.^{41,45,50} A β -42, which normally constitutes only 5%–10% of all A β peptides, tends to aggregate more aggressively than the A β -40 when it is present in higher concentrations.²⁵ Similarly, mutations in a related protein presenilin 2 also cause a form of autosomal dominant AD.^{41,45,50} Polymorphism of the gene coding for apolipoprotein E, a protein involved in transport and metabolism of lipids, alters one's risk for DAT.^{23,52} The genetic evidence that links A β and APP is further bolstered by predisposition of individuals with trisomy 21 to develop dementia in midlife. These individuals have large numbers of plaques at early ages, thought due to a triple dose of the gene for APP found on chromosome 21 and overexpression of APP.²⁴ Finally, multiple mutations in the APP gene itself cause autosomal dominant familial forms of AD or cerebral amyloid angiopathy. All of these mutations increase total A β and A β -42 or increase the fibrillogenic properties of A β .⁵³

One hypothesis contends that AD begins with a long preclinical stage in which A β deposition plays a critical role. As plaques gradually accumulate over the years, their neurotoxic effects produce increasing synaptic and neuronal injury as marked by the development of NFTs. When sufficient brain damage exceeds cognitive reserve, the dementia symptoms begin to appear.⁴⁷ Also AD-related proteins may be involved in multiple other neuronal functions that are just now being understood, and future discoveries regarding the pathophysiology of AD may shed light on the relationships of amyloid metabolism, plaques, NFTs, and dementia.⁵⁴

Plaques, Tangles, and Imaging

As mechanisms for the development of AD become better understood, clinical emphasis will increasingly focus on early diagnosis and evaluation of proposed treatments. Attention has recently concentrated on the condition of mild cognitive impairment and its relationship to overt dementia. Limitations of standard psychometric tools have prompted some investigators to consider imaging as a proxy for determining clinical outcomes. Indeed, the National Institute on Aging and the National Institute of Biomedical Imaging and Bioengineering in partnership with several pharmaceutical firms and national foundations have formed the Alzheimer Disease Neuroimaging Initiative to explore new imaging techniques and optimize methods for image acquisition in longitudinal studies.⁵⁵ In

vivo imaging of cerebral amyloid by using molecular probes and PET, volumetric analysis of select portions of the brain with high-resolution MR imaging, and diffusion tensor imaging are just a few of the exciting applications of neuroimaging that will develop in the years to come.^{56–58}

Conclusions

A β plaques and NFTs are the histopathologic hallmarks of AD. Plaques are predominately composed of A β peptide with frequently associated dystrophic neurites and inflammation. NFTs are intracellular inclusions comprising hyperphosphorylated τ protein that disrupts normal microtubular function. Although the precise pathogenesis of AD is unknown, the burden of these 2 inclusions tends to increase with advancing dementia. Alzheimer's original contribution to the neurosciences resides in his recognition of these 2 structures as pathologic manifestations of a neurodegenerative disorder, rather than the normal and expected culmination of aging.

References

- Möller HJ, Graeber MB. The case described by Alois Alzheimer in 1911: historical and conceptual perspectives based on the clinical record and neurohistological sections. *Eur Arch Psychiatry Clin Neurosci* 1998;248:111–22
- Kircher T, Wormstall H. Alois Alzheimer (1864–1915): student days and first scientific activities. *J Geriatr Psychiatry Neurol* 1997;10:127–29
- Brannon WL. Alois Alzheimer (1864–1915). I. Contributions to neurology and psychiatry. *J S C Med Assoc* 1994;90:399–401
- Beach TG. The history of Alzheimer's disease: three debates. *J Hist Med Allied Sci* 1987;42:327–49
- Small DH, Cappai R. Alois Alzheimer and Alzheimer's disease: a centennial perspective. *J Neurochem* 2006;99:708–10
- Kreutzberg GW, Gudden W. Alois Alzheimer. *Trends Neurosci* 1988;11:256–57
- Alzheimer A. Über eine eigenartige Erkrankung der Hirnrinde. *Allg Zeitschr Psychiatr* 1907;64:146–48
- About a peculiar disease of the cerebral cortex: by Alois Alzheimer, 1907 (translated by L. Jarvik and H. Greenson) [in English and German]. *Alzheimer Dis Assoc Disord* 1987;1:3–8
- Perusini G. Über klinisch und histologisch eigenartige psychische Erkrankungen des späteren Lebensalters. In: Nissl F, Alzheimer A, eds. *Histologische und Histopathologische Arbeiten über die Grosshirnrinde: Mit Besonderer Berücksichtigung der Pathologischen Anatomie der Geisteskrankheiten, Band III, H2*. Jena, Germany: Gustav Fischer Verlag; 1910:297–352
- Lucci B. The contribution of Gaetano Perusini to the definition of Alzheimer's disease. *Ital J Neurol Sci* 1998;19:49–52
- Alzheimer A. Über Eigenartige Krankheitsfälle des Späteren Alters. *Gesamte Neurol Psychiatr* 1911;4:356–85
- Klünemann HH, Fronhofer W, Wurster H, et al. Alzheimer's second patient: Johann F. and his family. *Ann Neurol* 2002;52:520–23
- Kraepelin E. *Klinische Psychiatrie, part 1*. In: Kraepelin E. *Psychiatrie: Ein Lehrbuch für Studierende und Ärzte*, Vol. 2. 8 ed. Leipzig, Germany: Barth 1910:627–28
- Tolliss D. Who was Alzheimer? *Nurs Times* 1994;90:49
- Graeber MB, Kosel S, Grasbon-Frodl E, et al. Histopathology and APOE genotype of the first Alzheimer disease patient, Auguste D. *Neurogenetics* 1998;1:223–28
- Schorer CE. Historical essay: Kraepelin's description of Alzheimer's disease. *Int J Aging Hum Dev* 1985;21:235–38
- Tonkonogy J, Moak GS. Alois Alzheimer on presenile dementia. *J Geriatr Psychiatry Neurol* 1988;1:199–206
- Mott RT, Hulette CM. Neuropathology of Alzheimer's disease. *Neuroimaging Clin N Am* 2005;15:755–65, ix
- Vannoy JF, Greene JA. Alzheimer's disease: a brief history. *J Tenn Med Assoc* 1989;82:15–17
- Fischer O. Milare Nekrosen mit drüsigen Wucherungen der Neurofibrillen, eine regelmässige Veränderung der Hirnrinde bei seniler Demenz. *Monatsschr Psychiatr Neurol* 1907;22:361–72
- Goedert M, Spillantini MG. A century of Alzheimer's disease. *Science* 2006;314:777–81
- Blocq P, Marinesco G. Sur les lésions et la pathogénie de l'épilepsie dite essentielle. *Semaine Med* 1892;12:445–46
- Imbimbo BP, Lombard J, Pomara N. Pathophysiology of Alzheimer's disease. *Neuroimaging Clin N Am* 2005;15:727–53, ix
- Ellison D, Love S. Dementias. In: Ellison D, Love S, Chimelli L, et al, eds.

Neuropathology: A Reference Text of CNS Pathology. Edinburgh, UK: Mosby, 2004;551–84

25. Gandy S. **The role of cerebral amyloid beta accumulation in common forms of Alzheimer disease.** *J Clin Invest* 2005;115:1121–29
26. Schechter R, Yen SH, Terry RD. **Fibrous astrocytes in senile dementia of the Alzheimer type.** *J Neuropathol Exp Neurol* 1981;40:95–101
27. Wippold FJ 2nd, Perry A, Lennarz J. **Neuropathology for the neuroradiologist: Rosenthal fibers.** *AJNR Am J Neuroradiol* 2006;27:958–61
28. Gomes FCA, Paulin D, Moura Neto V. **Glial fibrillary acidic protein (GFAP): modulation by growth factors and its implication in astrocyte differentiation.** *Braz J Med Biol Res* 1999;32:619–31
29. Rutka JT, Murakami M, Dirks PB, et al. **Role of glial filaments in cells and tumors of glial origin: a review.** *J Neurosurg* 1997;87:420–30
30. Eng LF, Ghirnikar RS, Lee Y. **Glial fibrillary acidic protein: GFAP-thirty-one years (1969–2000).** *Neurochem Res* 2000;25:1439–51
31. Lowe J, Blanchard A, Morrell K, et al. **Ubiquitin is a common factor in intermediate filament inclusion bodies of diverse type in man, including those of Parkinson's disease, Pick's disease, and Alzheimer's disease, as well as Rosenthal fibers in cerebellar astrocytomas, cytoplasmic bodies in muscle, and Mallory bodies in alcoholic liver disease.** *J Pathol* 1988;155:9–15
32. Tomokane N, Iwaki T, Tateishi J, et al. **Rosenthal fibers share epitopes with alpha B-crystallin, glial fibrillary acidic protein, and ubiquitin, but not vimentin: immunoelectron microscopy with colloidal gold.** *Am J Pathol* 1991;138:875–85
33. Murayama S, Bouldin TW, Suzuki K. **Immunocytochemical and ultrastructural studies of eosinophilic granular bodies in astrocytic tumors.** *Acta Neuropathologica* 1992;83:408–14
34. Hardy J, Allsop D. **Amyloid deposition as the central event in the aetiology of Alzheimer's disease.** *Trends Pharmacol Sci* 1991;12:383–88
35. Kidd M. **Alzheimer's disease: an electron microscopical study.** *Brain* 1964;87:307–20
36. Yamaguchi H, Hirai S, Morimatsu M, et al. **Diffuse type of senile plaques in the brains of Alzheimer-type dementia.** *Acta Neuropathol (Berl)* 1988;77:113–19
37. Armstrong RA. **Plaques and tangles and the pathogenesis of Alzheimer's disease.** *Folia Neuropathol* 2006;44:1–11
38. Pearce JM. **Alzheimer's disease.** *J Neurol Neurosurg Psychiatry* 2000;68:348
39. Sheng JG, Zhou XQ, Mrak RE, et al. **Progressive neuronal injury associated with amyloid plaque formation in Alzheimer disease.** *J Neuropathol Exp Neurol* 1998;57:714–17
40. Braak H, Braak E. **Neuropathological staging of Alzheimer-related changes.** *Acta Neuropathol (Berl)* 1991;82:239–59
41. Pastorino L, Lu KP. **Pathogenic mechanisms in Alzheimer's disease.** *Eur J Pharmacol* 2006;545:29–38
42. Delacourte A. **Tauopathies: recent insights into old diseases.** *Folia Neuropathol* 2005;43:244–57
43. Goedert M, Klug A, Crowther RA. **Tau protein, the paired helical filament and Alzheimer's disease.** *J Alzheimers Dis* 2006;9:195–207
44. Goedert M, Spillantini MG, Davies SW. **Filamentous nerve cell inclusions in neurodegenerative diseases.** *Curr Opin Neurobiol* 1998;8:619–32
45. Drachman DA. **Aging of the brain, entropy, and Alzheimer disease.** *Neurology* 2006;67:1340–52
46. Price JL, Davis PB, Morris JC, et al. **The distribution of tangles, plaques and related immunohistochemical markers in healthy aging and Alzheimer's disease.** *Neurobiol Aging* 1991;12:295–312
47. Price JL, Morris JC. **Tangles and plaques in nondemented aging and "preclinical" Alzheimer's disease.** *Ann Neurol* 1999;45:358–68
48. Turner RS. **Alzheimer's disease.** *Semin Neurol* 2006;26:499–506
49. Terry RD, Gonatas NK, Weiss MA. **Ultrastructural studies in Alzheimer's pre-senile dementia.** *Am J Pathol* 1964;44:269–97
50. Bayer TA, Wirths O, Majtenyi K, et al. **Key factors in Alzheimer's disease: beta-amyloid precursor protein processing, metabolism and intraneuronal transport.** *Brain Pathol* 2001;11:1–11
51. Sivaprasadam K. **Towards a unifying hypothesis of Alzheimer's disease: cholinergic system linked to plaques, tangles and neuroinflammation.** *Curr Med Chem* 2006;13:2179–88
52. Holtzman DM. **Role of apoe/Abeta interactions in the pathogenesis of Alzheimer's disease and cerebral amyloid angiopathy.** *J Mol Neurosci* 2001;17:147–55
53. Golde TE, Eckman CB, Younkin SG. **Biochemical detection of Abeta isoforms: implications for pathogenesis, diagnosis, and treatment of Alzheimer's disease.** *Biochim Biophys Acta* 2000;1502:172–87
54. Forero DA, Casadesus G, Perry G, et al. **Synaptic dysfunction and oxidative stress in Alzheimer's disease: emerging mechanisms.** *J Cell Mol Med* 2006;10:796–805
55. Mueller SG, Weiner MW, Thal LJ, et al. **The Alzheimer's disease neuroimaging initiative.** *Neuroimaging Clin N Am* 2005;15:869–77, xi–iii
56. Coleman RE. **Positron emission tomography diagnosis of Alzheimer's disease.** *Neuroimaging Clin N Am* 2005;15:837–46, x
57. Krishnan S, Talley BD, Slavin MJ, et al. **Current status of functional MR imaging, perfusion-weighted imaging, and diffusion-tensor imaging in Alzheimer's disease diagnosis and research.** *Neuroimaging Clin N Am* 2005;15:853–68, xi
58. Lascola C. **Molecular imaging in Alzheimer's disease.** *Neuroimaging Clin N Am* 2005;15:827–35, x–xi