



Get Clarity On Generics

Cost-Effective CT & MRI Contrast Agents

  FRESENIUS
KABI

WATCH VIDEO

AJNR

The Significance and Management of Incidental [^{18}F]Fluorodeoxyglucose–Positron-Emission Tomography Uptake in the Thyroid Gland in Patients with Cancer

J.A. Eloy, E.M. Brett, G.M. Fatterpekar, L. Kostakoglu, P.M. Som, S.C. Desai and E.M. Genden

This information is current as of August 12, 2025.

AJNR Am J Neuroradiol 2009, 30 (7) 1431-1434

doi: <https://doi.org/10.3174/ajnr.A1559>

<http://www.ajnr.org/content/30/7/1431>

ORIGINAL
RESEARCH

J.A. Eloy
E.M. Brett
G.M. Fatterpekar
L. Kostakoglu
P.M. Som
S.C. Desai
E.M. Genden

The Significance and Management of Incidental [^{18}F]Fluorodeoxyglucose–Positron-Emission Tomography Uptake in the Thyroid Gland in Patients with Cancer

BACKGROUND AND PURPOSE: Incidental positron-emission tomography (PET) uptake in the thyroid bed represents a diagnostic dilemma. Currently, there is no consensus regarding the significance of this finding or the most appropriate approach to management. The purpose of this study was to determine the significance of incidental fluorodeoxyglucose (FDG) uptake in the thyroid gland on [^{18}F]FDG–positron-emission tomography (FDG-PET/CT) in patients being initially staged for lymphomas and/or cancers other than of thyroid origin.

MATERIALS AND METHODS: A retrospective review was conducted on patients who were incidentally found to have focal FDG uptake in the thyroid bed on initial staging for cancer. Patient records were assessed for age, sex, clinical presentation, standard uptake values (SUV_{max}), on FDG-PET/CT, and CT findings in those patients undergoing FDG-PET/CT, fine-needle aspiration (FNA) cytology, and surgical pathologic examination.

RESULTS: Thirty patients were identified with incidental FDG-PET uptake in the thyroid bed from 630 studies performed for evaluation of cancer between March 2004 and June 2006. Complete records were available for 18 patients (6 men, 12 women). Five (27.8%) of 18 patients with incidental focal FDG-PET/CT uptake in the thyroid gland demonstrated papillary thyroid carcinoma on final pathologic findings. The mean and SD of SUV_{max} was 3.0 ± 1.8 (range, 1.1–7.4) overall, 2.9 ± 1.6 (range, 1.1–6.8) in the patients without malignant growth, and 3.4 ± 2.6 (range, 1.1–7.4) in the 5 patients with papillary thyroid carcinoma. No statistical difference in SUV_{max} was noted between patients with papillary thyroid carcinoma and patients with benign pathologic findings ($P = .63$).

CONCLUSIONS: Incidental FDG-PET uptake in the thyroid gland in patients with cancer of nonthyroidal origin is associated with a 27.8% risk for well-differentiated thyroid carcinoma; however, there seems to be no correlation between intensity of FDG uptake and the risk for a malignant process.

The use of functional imaging such as [^{18}F]fluorodeoxyglucose–positron-emission tomography (FDG-PET) has resulted in an increase in the detection of incidentally found thyroid lesions. In a recent retrospective study, Choi et al¹ found the prevalence of incidentally found focal thyroid lesions on FDG-PET/CT to be 4.0% and the risk for thyroid malignant tumor associated with these lesions to be 36.7%. Several other retrospective studies have reported the incidence of incidentally identified thyroid lesions on FDG-PET to be 1.1% to 4.3%, with a risk for a malignant process ranging from 14% to 50%.^{2–7} Although the incidence of these lesions is increasing, determining the most appropriate management represents a challenge for endocrinologists and head and neck surgeons. To date, no specific guidelines exist to define which lesions necessitate surgical management. Although diffuse thyroid uptake in FDG-PET is believed to be either a normal variant, chronic thyroiditis, or Graves disease, focal thyroid lesions have been associated with a high risk for malignant tumors.^{1–10} Unfortunately, no definitive studies have identified specific characteristics that increase the likelihood of a

malignant tumor. Although standard uptake values (SUV_{max}) has been introduced to predict malignant potential, investigators are still divided regarding this issue. Choi et al and others^{1–5} reported a correlation between an elevated SUV_{max} value and a thyroid malignant tumor. However, Kim et al⁶ did not find any significant difference in the maximal SUV_{max} value between benign and malignant thyroid nodules on FDG-PET and suggested mandatory cytologic diagnosis regardless of the SUV_{max} .

The purpose of this study was to determine the clinical significance of incidental FDG-PET/CT uptake in the thyroid in patients with lymphomas and/or cancers of nonthyroidal origin and develop a management algorithm on the basis of the available data.

Materials and Methods

Subjects

Between March 2004 and June 2006, a total of 630 patients were evaluated at our institution with FDG-PET. The studies were done for a variety of diagnoses including metastatic work-up for lymphoma, head and neck cancer, and other nonthyroidal malignant nodules. None of the studies were performed for suspicion of thyroid disease. Thirty patients were identified with incidental focal uptake in the thyroid bed. The complete records were available for retrospective review in 18 patients. None of the patients included in the study had any history of thyroid-related disorder, including cancer. Of these 18 patients, 11 had undergone FDG-PET for evaluation of suspected lymphoma, 3 patients had the FDG-PET study performed as part of metastatic work-up for a known nonthyroidal malignant process, and

Received November 17, 2008; accepted after revision January 28, 2009.

From the Head and Neck Cancer Center, Mount Sinai School of Medicine, New York, NY.

Paper previously presented at: Annual Meeting of the American Thyroid Association, October 12, 2006; Phoenix, Ariz.

Please address correspondence to Eric M. Genden, MD, Professor and Chairman, Department of Otolaryngology-Head and Neck Surgery and Director, Head and Neck Cancer Center, Mount Sinai School of Medicine, One Gustave L. Levy Pl, Box 1189, New York, NY 10029; e-mail: eric.genden@msnyuhealth.org

DOI 10.3174/ajnr.A1559

Patient data					
Patient	Uptake	SUV _{max}	Intervention	US-Guided FNA	Final Pathologic Findings
1	Right	2.1	FNA/thyroidectomy	Atypical	Benign*
2	Right	2.5	FNA/thyroidectomy	Benign*	Benign
3	Right	7.4	FNA/thyroidectomy	Atypical	PTC
4	Left	6.8	FNA/thyroidectomy	Atypical	Benign*
5	Left	5.3	FNA/thyroidectomy	Benign*	Benign*
6	Right	2.2	FNA/thyroidectomy	Atypical	Benign*
7	Right	1.9	Thyroidectomy	Not performed	PTC
8	Left	1.3	Thyroidectomy	Not performed	Benign*
9	Left	4.6	Thyroidectomy	Not Performed	PTC
10	Left	3	Thyroidectomy	Not performed	Benign*
11	Left	1.1	Thyroidectomy	Not performed	Benign*
12	Right	3.6	Thyroidectomy	Not performed	Benign*
13	Right	1.1	Thyroidectomy	Not performed	PTC
14	Left	2	Thyroidectomy	Not performed	Benign*
15	Right	3.1	Thyroidectomy	Not performed	Benign*
16	Left	3	Thyroidectomy	Not performed	Benign*
17	Right	2	Thyroidectomy	Not performed	PTC
18	Right	1.9	Thyroidectomy	Not performed	Benign*

Note:—SUV_{max} indicates standard uptake values; US-guided FNA, ultrasound-guided fine-needle aspiration biopsy; PTC, papillary thyroid carcinoma.

* Benign indicates that all pathologic findings were adenomas.

the remaining 4 patients were being evaluated for a variety of conditions including previous gastrointestinal tract malignant tumor, lung mass, and fatigue. The 18 patients were included in this analysis.

FDG-PET Method

The FDG-PET/CT images were obtained on a Discovery LS integrated PET/CT system (GE Healthcare, Milwaukee, Wis). The patients had fasted for at least 4 hours before fluorodeoxyglucose was administered. Blood glucose levels were checked before the injection, and if these levels were lower than 200 mg/dL, the patients received an intravenous injection of 10 to 15 mCi/370–555 MBq of [¹⁸F]fluorodeoxyglucose. PET imaging was obtained 60 minutes after [¹⁸F]fluorodeoxyglucose administration.

A thyroid “incidentaloma” was defined as focal thyroid uptake identified incidentally on FDG-PET or FDG-PET/CT study performed to evaluate nonthyroidal disease. FDG uptake in the entire thyroid gland was defined as a diffuse pattern, whereas uptake in less than 1 lobe was considered a focal thyroid lesion. All PET images were qualitatively examined by an expert nuclear radiologist. SUV_{max} was calculated according to routine clinical fashion. We performed statistical analysis using a 2-tailed *t* test, and significance was set at *P* < .05.

Results

All of the 18 patients (6 men, 12 women) entered in this study had focal uptake in 1 thyroid lobe (Table). The mean age of the patients was 42.3 years (age range, 24–67 years). Patients were evaluated with either sonography-guided fine-needle aspiration (FNA) biopsy followed by thyroidectomy (6 patients [33.3%]), or thyroidectomy (12 patients [66.7%]). The decision to perform an FNA or proceed with a thyroidectomy was determined after a discussion with the patient regarding the options of observation with serial evaluation, FNA, and thyroidectomy. Sonography-guided FNA biopsy revealed atypical cytologic features in 4 (66.7%) of 6 patients. After thyroidectomy, 1 patient with atypical cytologic findings had papillary thyroid carcinoma. Patients who underwent thyroidectomy without FNA biopsy had benign disease in 8 (66.7%) of 12 cases, and papillary thyroid carcinoma occurred in 4 of 12 cases (Fig 1). Therefore, 5 (27.8%) of 18 patients with incidental FDG-PET uptake in the thyroid gland demonstrated pap-

illary thyroid carcinoma on final pathologic examination. The mean and SD of SUV_{max} was 3.0 ± 1.8 (range, 1.1–7.4) overall, 2.9 ± 1.6 (range, 1.1–6.8) in the patients without malignant tumor, and 3.4 ± 2.6 (range, 1.1–7.4) in the 5 patients with papillary thyroid carcinoma. Although the mean SUV_{max} was slightly higher in the group with papillary thyroid carcinoma vs the patients with benign pathologic findings, there was no statistically significant difference (*P* = .63).

Discussion

The current widespread usage of whole-body FDG-PET and FDG-PET/CT studies as a screening tool for evaluation of malignant tumors has resulted in an increase in the detection of incidentally found thyroid lesions.¹¹ In fact, as this technology becomes more available, the incidence of thyroid “incidentalomas” will likely continue to increase. This strengthens the need to identify which of these lesions are at high risk for a malignant process. Because there is a risk for malignant growth associated with these lesions, appropriate management guidelines and protocols need to be designed to adequately treat patients with focal “incidentalomas” to prevent undertreatment or unnecessary thyroidectomy.

In our study, incidental focal thyroid lesions were identified in 30 of 630 patients, corresponding to a prevalence of 4.8%. This finding is comparable with what was previously reported in the literature.^{1–7} Similar to previous reports,^{1,2,6,7} we found a high (27.8%) risk for malignant tumors in patients with incidentally identified focal FDG-PET uptake in the thyroid gland.

Although differences in SUV_{max} have been suggested to distinguish benign from malignant disease, many experts do not rely on these values because of significant overlap between benign and malignant lesions.^{1–6} In our patients, the mean SUV_{max} was 2.9 for the benign lesions and 3.4 for the malignant lesions, without a statistical difference between these groups (*P* > .05). This finding is similar to that of a previous report by Kim et al.⁶

The risk for malignant disease in any thyroid nodule is in the range of 4% to 5%,^{12,13} and nodules found incidentally on carotid Doppler studies, MR imaging studies, and CT scans carry a similar risk for malignant disease.¹⁴ Thus, as in other studies, in our

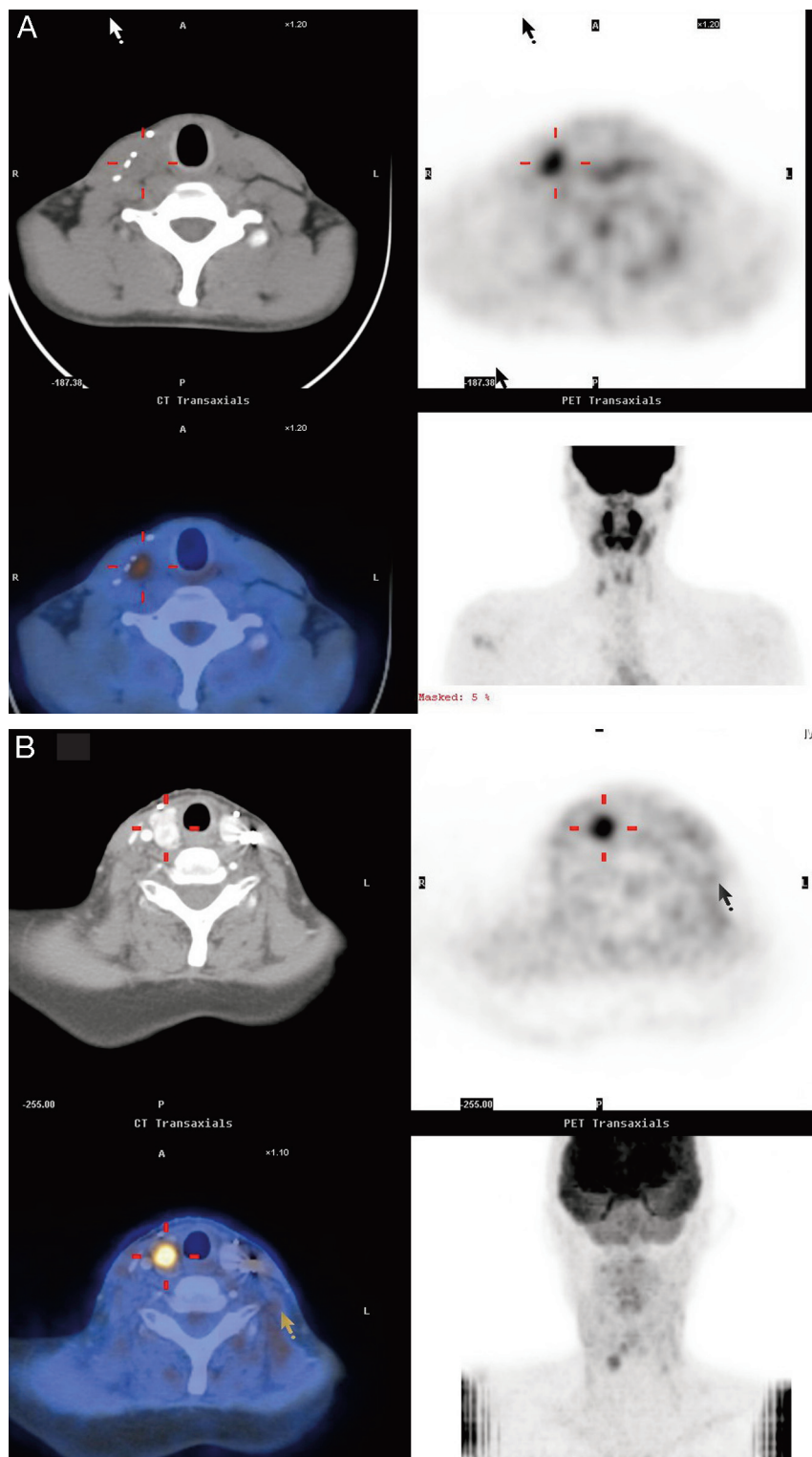

Fig 1. Axial FDG-PET/CT fusion (A) of a patient with a right thyroid adenoma ($SUV_{max} = 6.8$). FDG-PET/CT fusion (B) in a patient with a right papillary thyroid cancer ($SUV_{max} = 7.4$).

study lesions incidentally found on FDG-PET had at least a 5 times greater risk for malignant tumor than other nodules.

Because there is no defined consensus on the management for such “incidentalomas” in the literature, a multidisciplinary treatment algorithm is proposed in our study (Fig 2). If incidental thyroid uptake is found on FDG-PET, the first diagnostic step should be testing thyroid-stimulating hormone (TSH) levels followed by ultrasonography. The presence of a nodule should lead to a sonography-guided FNA. Malignant cells

found on FNA should ultimately lead to a total thyroidectomy, whereas the treatment of “benign” or “atypical” cells leads to a more nebulous course. Although some studies have demonstrated very high accuracy rates of FNA in the diagnosis of thyroid lesions,¹⁵ others have shown substantial false-negative rates.^{16,17} All of the malignant lesions detected in our study were papillary cancer, which generally has a low risk for distant metastasis. However, aggressive tumors do occur, and tumors positive for FDG-PET uptake are often the high-grade type of

Fig 2. Algorithm for the treatment of patients with incidental focal ^{18}F -FDG-PET uptake in the thyroid gland.



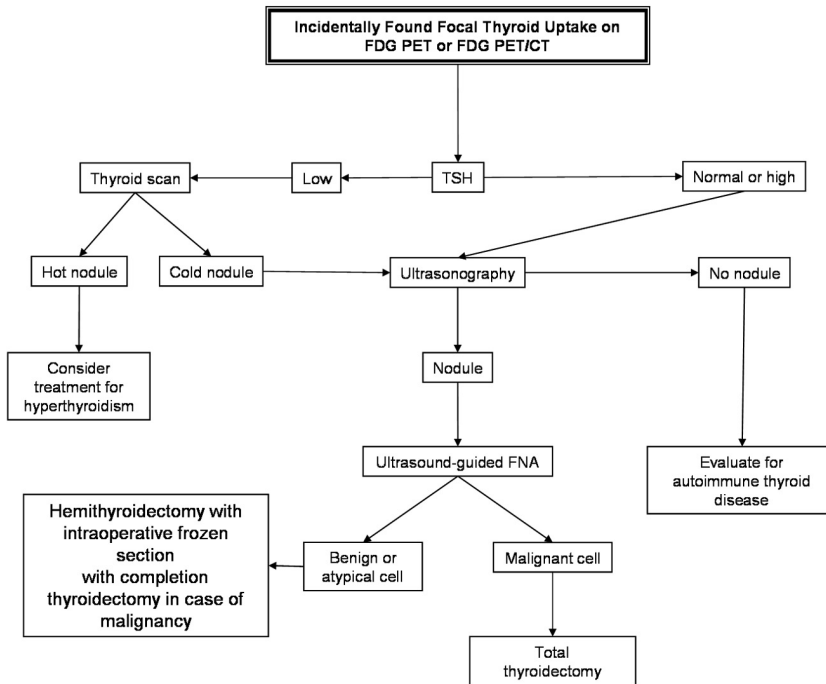

differentiated thyroid cancer because glucose metabolism is generally increased in poorly differentiated cancer.¹⁸ Given the high risk for malignant disease in FDG-PET-positive thyroid lesions, the possibility of false-negative FNA, and the possibility of a high-grade lesion, we recommend either serial thyroid ultrasound examination with FNA biopsy or surgery for patients with FDG-PET-positive thyroid nodules. If surgery is ultimately decided in cases of “benign” or “atypical” cells on FNA, hemithyroidectomy followed by intraoperative frozen section with completion thyroidectomy in cases of malignant findings should be offered. Previous studies demonstrating the accuracy of FNA would suggest that FNA is an appropriate initial step in all patients presenting with suspicious thyroid nodules; however, given this small sample size, a larger study is necessary to elucidate the role for FNA in this unique patient population presenting with incidental focal thyroid FDG-PET uptake.

Conclusions

We found a 27.8% rate of malignant disease associated with focal incidental thyroid lesions identified on FDG-PET or FDG-PET/CT in patients being worked up for a malignant nodule. There was no correlation between SUV_{max} intensity and the risk for a malignant lesion. We recommend that patients with incidentally detected FDG-PET-positive thyroid nodules be evaluated with TSH and sonography-guided FNA biopsy per usual protocol, but because of the high rate of malignant findings in these lesions, most patients should undergo surgery.

References

- Choi JY, Lee KS, Kim HJ, et al. Focal thyroid lesions incidentally identified by integrated ^{18}F -FDG PET/CT: clinical significance and improved characterization. *J Nucl Med* 2006;47:609–15
- Cohen MS, Arslan N, Dehdashti F, et al. Risk of malignancy in thyroid incidentalomas identified by fluorodeoxyglucose-positron emission tomography. *Surgery* 2001;130:941–46
- Kang KW, Kim SK, Kang HS, et al. Prevalence and risk of cancer of focal thyroid incidentaloma identified by ^{18}F -fluorodeoxyglucose positron emission tomography for metastasis evaluation and cancer screening in healthy subjects. *J Clin Endocrinol Metab* 2003;88:4100–04
- Chen YK, Ding HJ, Chen KT, et al. Prevalence and risk of cancer of focal thyroid incidentaloma identified by ^{18}F -fluorodeoxyglucose positron emission tomography for cancer screening in healthy subjects. *Anticancer Res* 2005;25:1421–26
- Yi JG, Marom EM, Munden RF, et al. Focal uptake of fluorodeoxyglucose by the thyroid in patients undergoing initial disease staging with combined PET/CT for non-small cell lung cancer. *Radiology* 2005;236:271–75
- Kim TY, Kim WB, Ryu JS, et al. ^{18}F -fluorodeoxyglucose uptake in thyroid from positron emission tomogram (PET) for evaluation in cancer patients: high prevalence of malignancy in thyroid PET incidentaloma. *Laryngoscope* 2005;115:1074–78
- Chu Q, Connor MS, Lilien DL, et al. Positron emission tomography (PET) positive thyroid incidentaloma: the risk of malignancy observed in a tertiary referral center. *Am J Surg* 2006;72:272–75
- Yasuda S, Shohtsu A, Ide M, et al. Chronic thyroiditis: diffuse uptake of FDG at PET. *Radiology* 1998;207:775–78
- Macapinlac HA. FDG-PET in head and neck, and thyroid cancer. *Chang Gung Med J* 2005;28:284–95
- Ramos CD, Chisin R, Yeung HW, et al. Incidental focal thyroid uptake on FDG positron emission tomographic scans may represent a second primary tumor. *Clin Nucl Med* 2001;26:193–97
- Van den Bruel A, Maes A, De Potter T, et al. Clinical relevance of thyroid fluorodeoxyglucose-whole body positron emission tomography incidentaloma. *J Clin Endocrinol Metab* 2002;87:1517–20
- Lin JD, Chao TC, Huang BY, et al. Thyroid cancer in the thyroid nodules evaluated by ultrasonography and fine-needle aspiration cytology. *Thyroid* 2005;15:708–17
- Rojeski MT, Gharib H. Nodular thyroid disease: evaluation and management. *N Engl J Med* 1985;313:428–36
- Liebeskind A, Sikora AG, Komisar A, et al. Rates of malignancy in incidentally discovered thyroid nodules evaluated with sonography and fine-needle aspiration. *J Ultrasound Med* 2005;34:629–34
- Mandell DL, Genden EM, Mechanick JJ, et al. Diagnostic accuracy of fine-needle aspiration and frozen section in nodular thyroid disease. *Otolaryngol Head Neck Surg* 2001;124:531–36
- Flanagan MB, Ohori P, Carty SE, et al. Repeat thyroid nodule fine-needle aspiration in patients with initial benign cytologic results. *Am J Clin Path* 2006;125:698–702
- Sidawy MK, Del Vecchio DM, Knoll SM. Fine-needle aspiration of thyroid nodules: correlation between cytology and histology and evaluation of discrepant cases. *Cancer* 1997;81:253–59
- Shiga T, Tsukamoto E, Nakada K, et al. Comparison of ^{18}F -FDG, ^{131}I -Na, and ^{201}Tl in diagnosis of recurrent or metastatic thyroid carcinoma. *J Nucl Med* 2001;42:414–19