



Get Clarity On Generics

Cost-Effective CT & MRI Contrast Agents

**FRESENIUS
KABI**

WATCH VIDEO

AJNR

This information is current as
of August 14, 2025.

**Progressive versus Nonprogressive
Intracranial Dural Arteriovenous Fistulas:
Characteristics and Outcomes**

S.W. Hetts, T. Tsai, D.L. Cooke, M.R. Amans, F. Settecasse,
P. Moftakhar, C.F. Dowd, R.T. Higashida, M.T. Lawton and
V.V. Halbach

AJNR Am J Neuroradiol 2015, 36 (10) 1912-1919

doi: <https://doi.org/10.3174/ajnr.A4391>

<http://www.ajnr.org/content/36/10/1912>

Progressive versus Nonprogressive Intracranial Dural Arteriovenous Fistulas: Characteristics and Outcomes

S.W. Hetts, T. Tsai, D.L. Cooke, M.R. Amans, F. Settecase, P. Moftakhar, C.F. Dowd, R.T. Higashida, M.T. Lawton, and V.V. Halbach



ABSTRACT

BACKGROUND AND PURPOSE: A minority of intracranial dural arteriovenous fistulas progress with time. We sought to determine features that predict progression and define outcomes of patients with progressive dural arteriovenous fistulas.

MATERIALS AND METHODS: We performed a retrospective imaging and clinical record review of patients with intracranial dural arteriovenous fistula evaluated at our hospital.

RESULTS: Of 579 patients with intracranial dural arteriovenous fistulas, 545 had 1 fistula (mean age, 45 ± 23 years) and 34 (5.9%) had enlarging, de novo, multiple, or recurrent fistulas (mean age, 53 ± 20 years; $P = .11$). Among these 34 patients, 19 had progressive dural arteriovenous fistulas with de novo fistulas or fistula enlargement with time (mean age, 36 ± 25 years; progressive group) and 15 had multiple or recurrent but nonprogressive fistulas (mean age, 57 ± 13 years; $P = .0059$, nonprogressive group). Whereas all 6 children had fistula progression, only 13/28 adults ($P = .020$) progressed. Angioarchitectural correlates to chronically elevated intracranial venous pressures, including venous sinus dilation (41% versus 7%, $P = .045$) and pseudophlebitic cortical venous pattern ($P = .048$), were more common in patients with progressive disease than in those without progression. Patients with progressive disease received more treatments than those without progression (median, 5 versus 3; $P = .0068$), but as a group, they did not demonstrate worse clinical outcomes (median mRS, 1 and 1; $P = .39$). However, 3 young patients died from intracranial venous hypertension and intracranial hemorrhage related to progression of their fistulas despite extensive endovascular, surgical, and radiosurgical treatments.

CONCLUSIONS: Few patients with dural arteriovenous fistulas follow an aggressive, progressive clinical course despite treatment. Younger age at initial presentation and angioarchitectural correlates to venous hypertension may help identify these patients prospectively.

ABBREVIATIONS: CVD = cortical venous drainage; DAVF = dural arteriovenous fistula

Intracranial dural arteriovenous fistulas (DAVFs) are rare arteriovenous shunts involving the epidural space and adjacent dura mater, which receive arterial supply from meningeal vessels and drain directly to dural venous sinuses or cortical veins.¹ In the early days of cerebral angiography, DAVFs were considered a subset of AVMs: Newton and Cronqvist² classified AVMs by arterial supply as pure dural, mixed pial-dural, or pure pial malformations. Unlike brain AVMs, however, DAVFs are most often

thought to be acquired (as opposed to congenital), and DAVFs lack a nidus of vessels in the brain parenchyma. DAVF is also distinguished from nongalenic pial arteriovenous fistula by its fistula location in the dura.

Management of a DAVF is based on its expected clinical course: Fistulas demonstrating cortical venous drainage (CVD) generally warrant curative therapy to prevent intracranial hemorrhage, and fistulas without CVD are managed for either symptom palliation or cure.³⁻⁶ Treatment modalities include transarterial or transvenous endovascular embolization to occlude the arteriovenous fistula site, microsurgical interruption of the fistula site, stereotactic radiosurgery, or multimodality therapy. Endovascular procedures are used to treat a most DAVFs and are the treatment of choice for lesions accessible to catheterization.^{5,6}

A small number of patients with DAVFs respond poorly to conventional therapies and demonstrate progressive neurologic and angiographic deterioration with enlargement of

Received October 10, 2014; accepted after revision February 5, 2015.

From the Departments of Radiology and Biomedical Imaging (S.W.H., T.T., D.L.C., M.R.A., F.S., P.M., C.F.D., R.T.H., V.V.H.), Neurological Surgery (C.F.D., R.T.H., M.T.L., V.V.H.), Neurology (C.F.D., R.T.H., V.V.H.), and Anesthesia and Perioperative Care (C.F.D., R.T.H., V.V.H.), University of California, San Francisco, San Francisco, California.

Please address correspondence to Steven W. Hetts, MD, 505 Parnassus Ave, L-349, San Francisco, CA 94143-0628; e-mail: steven.hetts@ucsf.edu

  Indicates article with supplemental on-line tables.

<http://dx.doi.org/10.3174/ajnr.A4391>

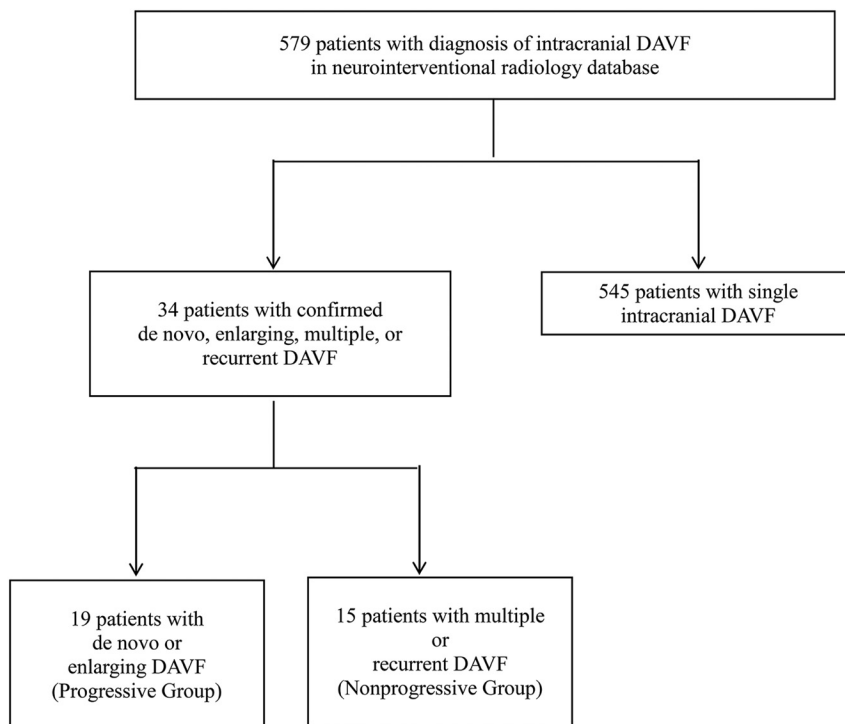

FIG 1. Cohort selection.

Table 1: UCSF intracranial dural arteriovenous fistula cohort with single fistulas versus subset with confirmed enlarging, de novo, multiple, or recurrent fistulas

	Enlarging, De Novo, Multiple, or Recurrent Fistulas (n = 34)	Remainder of UCSF Intracranial DAVFs (n = 545)	P Value ^a
Mean age at dx ± SD	45 ± 23 y	53 ± 20 y	.11 ^b
Median age (range)	52.5 y (0.2–77 y)	56 y (0–87 y)	
Male	35%	49%	.16 ^c

Note:—UCSF indicates University of California at San Francisco; dx, diagnosis.

^a Enlarging, de novo, multiple, or recurrent vs remainder of UCSF cohort.

^b Two-tailed t test.

^c Two-sided Fisher exact test.

existing fistulas, formation of de novo fistulas, and development of features that increase the risk of intracranial hemorrhage.⁷ Reports of such rapidly progressive “runaway” DAVFs are scarce. Only a few cases have been published in the past 15 years; therefore, the pathogenesis, presentation, clinical course, and treatment remain unclear.^{4,8–12} The purpose of this single-institution retrospective cohort study was to compare the clinical characteristics, angioarchitecture, and treatment outcomes of patients with progressive (enlarging fistulas or developing de novo fistulas) versus nonprogressive (recurrent original fistula or the presence of multiple unchanging fistulas) intracranial DAVFs.

MATERIALS AND METHODS

Subjects

In this institutional review board–approved study, a neurointerventional radiology data base was used to identify 579 subjects diagnosed with or treated for intracranial DAVFs at the University of California, San Francisco between 1986 and 2013 (Fig 1). Data were cross-referenced with a larger institutional brain AVM data

base for cases between 2000 and 2012. Imaging reports and medical records of 141 patients who underwent ≥ 2 cerebral DSAs were reviewed. Thirty-four patients with angiographically confirmed multiple, recurrent, enlarging or de novo DAVFs were identified. This search and classification approach was taken to be certain that fistula progression or nonprogression could be confirmed by angiographic images acquired at our institution by using selective DSA techniques that have been standard during a long period.

Medical Record and Imaging Review

Baseline demographic and clinical variables were recorded for each subject (Table 1). Angioarchitectural characteristics noted from initial pretreatment angiograms are outlined in On-line Table 1. Treatment and outcome variables are outlined in Table 2, and detailed information is included in On-line Table 2.

Preintervention diagnostic cerebral angiograms and accompanying reports were available for 32 of 34 patients. Angiographic images for these 32 patients were reviewed and scored (S.W.H., T.T., D.L.C.) according to a structured data-collection sheet previously developed for brain AVMs and nongalenic pial arteriovenous fistulas and modified to highlight features of DAVFs.^{13,14} Two patients were reviewed by using only structured angiography reports, which

are of the same format and authored by the same group of angiographers (S.W.H., D.L.C., C.F.D., R.T.H., V.V.H.) for the entire study period.

Individual DAVFs were graded according to the Borden-Shucart and Cognard scales.^{15,16} “Multiple” was defined as the simultaneous occurrence of ≥ 2 fistulas at anatomically different locations. “Recurrent” was defined as the recanalization of a fistula at its original location on follow-up DSA after apparent initial angiographic cure. “De novo” was defined as the development of ≥ 1 fistula during treatment or on follow-up DSA that was not detected on initial DSA. “Enlarging” was defined as the interval enlargement, increase in arterial flow, recruitment of new arterial feeders, or worsening of the venous drainage pattern of an existing fistula during treatment or on follow-up. When we combined these descriptions for analysis, the progressive fistula group included patients with enlarging and/or de novo fistulas and the nonprogressive group included patients with unchanging multiple or recurrent fistulas.

Intracranial venous pressures—as measured via microcath-

Table 2: Treatments and outcomes stratified by fistula progression

	All Subjects (n = 34)	Progressive (n = 19)	Nonprogressive (n = 15)	P Value
Treatments				
Median treatment procedures (25%, 75%)		5 (3, 9)	3 (2, 4)	.0068 ^a
Range treatment procedures		2–19	2–7	
Any surgical treatment		63%	33%	.17 ^b
Transarterial embolization		100%	80%	.076 ^b
Transvenous embolization		74%	67%	.72 ^b
Ethanol embolization		84%	67%	.42 ^b
Coil embolization		89%	80%	.63 ^b
PVA embolization		74%	53%	.29 ^b
Glue embolization		42%	13%	.13 ^b
Onyx embolization ^c		11%	20%	.63 ^b
Outcomes at last follow-up				
Mean follow-up duration	4.6 y	5.1 y	4.0 y	.70
Median (range) follow-up duration	2.5 y (56 d to 23 y)	3.9 y (58 d to 17 y)	1.4 y (56 d to 23 y)	.37 ^a
Death		16%	0%	.24 ^b
Median outcome (normal = 0, deficits/residual fistula = 1, death = 2)		1 (0, 1)	1 (0, 1)	.31 ^a
Median last mRS (25%, 75%)		1 (0, 3)	1 (0, 3)	.39 ^a
Range last mRS		0–6	0–3	
Good outcome (last mRS 0–2)		74%	73%	1.0
Median change in mRS (25%, 75%)		−0.5 (−1, 0)	−1 (−1, 0)	.83 ^a
Range change mRS		−3 to 1	−4 to 2	

Note:—PVA indicates polyvinyl alcohol.

^a Wilcoxon rank sum (Mann-Whitney) test.

^b Two-sided Fisher exact test.

^c Covidien, Irvine, California.

eters in situ during embolization procedures—were reviewed when available in DSA reports. Brain CT or MR imaging was reviewed for evidence of acute or prior hemorrhage, hydrocephalus, encephalomalacia, and intracerebral calcifications.

Treatment

Management of DAVFs at our institution is based on the expected clinical course of the lesion. Low-grade fistulas with antegrade dural sinus drainage and no CVD are managed conservatively, though endovascular repair is often considered for patients presenting with debilitating symptoms such as severe pulsatile tinnitus. DAVFs with CVD are treated in order to lower the risk of intracranial hemorrhage.^{12,17–19} Endovascular procedures are the treatment of choice for most lesions at our institution except in cases in which CVD cannot be eliminated by endovascular embolization, in which case an operation is undertaken.^{5,6} During the study period, patients were treated by endovascular intervention, a combination of endovascular and surgical intervention, radiosurgery, or observation. In the absence of clinical worsening, we typically perform DSA and clinical follow-up of DAVFs without CVD at 12 months following treatment and of DAVFs with CVD at 3 months following curative treatment.

Outcomes Assessment

Medical records from each patient's last clinical follow-up were assessed for neurologic or developmental disability by 2 investigators (T.T., S.W.H.). The mRS of neurologic disability was used for retrospective classification of initial clinical function and ultimate clinical outcome in all patients. Good clinical outcome was defined as an mRS of 0–2. At the time of last follow-up, records and images were assessed for evidence of change since initial presentation by 2 investigators (T.T., S.W.H.). Follow-up duration

was the time from clinical presentation to the last clinical or imaging report.

Statistical Analysis

In a descriptive analysis, subjects were stratified by DSA findings into those with progressive DAVFs compared with those with nonprogressive DAVFs. Student *t* tests were used to compare normally distributed continuous data, Wilcoxon rank sum tests were used to compare ordinal data, and Fisher exact tests were used to compare proportions. Descriptive statistics and Student *t* tests were calculated in Excel for Macintosh 2011 (Microsoft, Redmond, Washington). Risk ratios, 95% confidence intervals, odds ratios, and Wilcoxon rank sum and Fisher exact tests were performed in STATA SE, Version 12.1 (StataCorp, College Station, Texas).

RESULTS

Demographic Information

Multiple, recurrent, de novo, or enlarging DAVFs were present in 5.9% of the 579 patients diagnosed with intracranial DAVFs at our hospital during the study period. Patients with multiple DAVFs presented clinically at a mean age of 45 years (range, 2 months to 87 years), whereas patients with single fistulas presented at a mean age of 53 years (range, 0 days to 87 years, *P* = .11). Of the 34 patients included for further analysis, 12 (35%) were male and 22 (65%) were female. Patients with progressive DAVFs presented at a younger age compared with patients with nonprogressive fistulas (38 years versus 59 years, *P* = .0059). Whereas all 6 children (18 years of age or younger at time of initial presentation) in our cohort had fistula progression, only 13/28 adults (46%, *P* = .02) had fistula progression

(Fig 2). Baseline patient characteristics and clinical presentations are presented in Table 1.

Clinical Presentation

Initial clinical presentation did not differ significantly between subjects with progressive DAVFs and those with nonprogressive DAVFs. Headache and pulsatile tinnitus were the most common symptoms in both groups and occurred at similar rates. The likelihood of aggressive presentation, such as seizure or intracranial hemorrhage, did not differ between the 2 groups. Similarly, the median presentation mRS did not differ between subjects with

progressive DAVFs and those with nonprogressive DAVFs. Prior head trauma also occurred at similar rates in both groups.

Angioarchitecture

Angioarchitectural characteristics of the DAVFs are presented in On-line Table 1, and are illustrated in Figs 3–5. The initial venous drainage pattern in progressive fistulas did not differ from that of nonprogressive fistulas, as graded by the Cognard and Borden-Shucart classification systems. Venous sinus dilation was more common in patients with progressive fistulas (41%) than in patients with nonprogressive fistulas (7%, $P = .045$). The presence of a pseudophlebitic cortical venous pattern²⁰ was also more common in progressive fistulas than nonprogressive fistulas ($P = .048$). The median degree of sinus stenosis/occlusion (grouped ordinarily into 0%–24%, 25%–49%, 50%–74%, 75%–99% stenosis, and 100% occlusion categories) was higher in progressive fistulas (100%) compared with nonprogressive fistulas (0%–24%, $P = .091$), though this trend did not reach statistical significance. There was no significant difference in the presence of venous ectasia or in the median number of arteriovenous connections when progressive DAVFs were compared with nonprogressive DAVFs. The location of progressive fistulas also did not differ from that of nonprogressive fistulas. Venous pressures were provided in angiographic reports of 6 patients, all of whom had progressive fistulas. The mean venous pressure was markedly elevated: 53 mm Hg (range, 37–81 mm Hg, by using 8 mm Hg as the upper limit of normal).^{21–24}

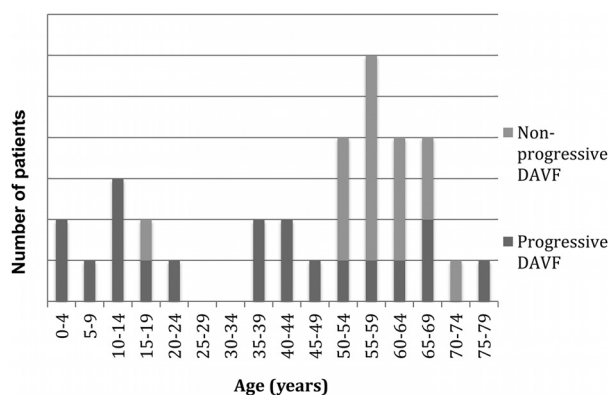

FIG 2. Age of diagnosis for patients with progressive-versus-nonprogressive fistulas.

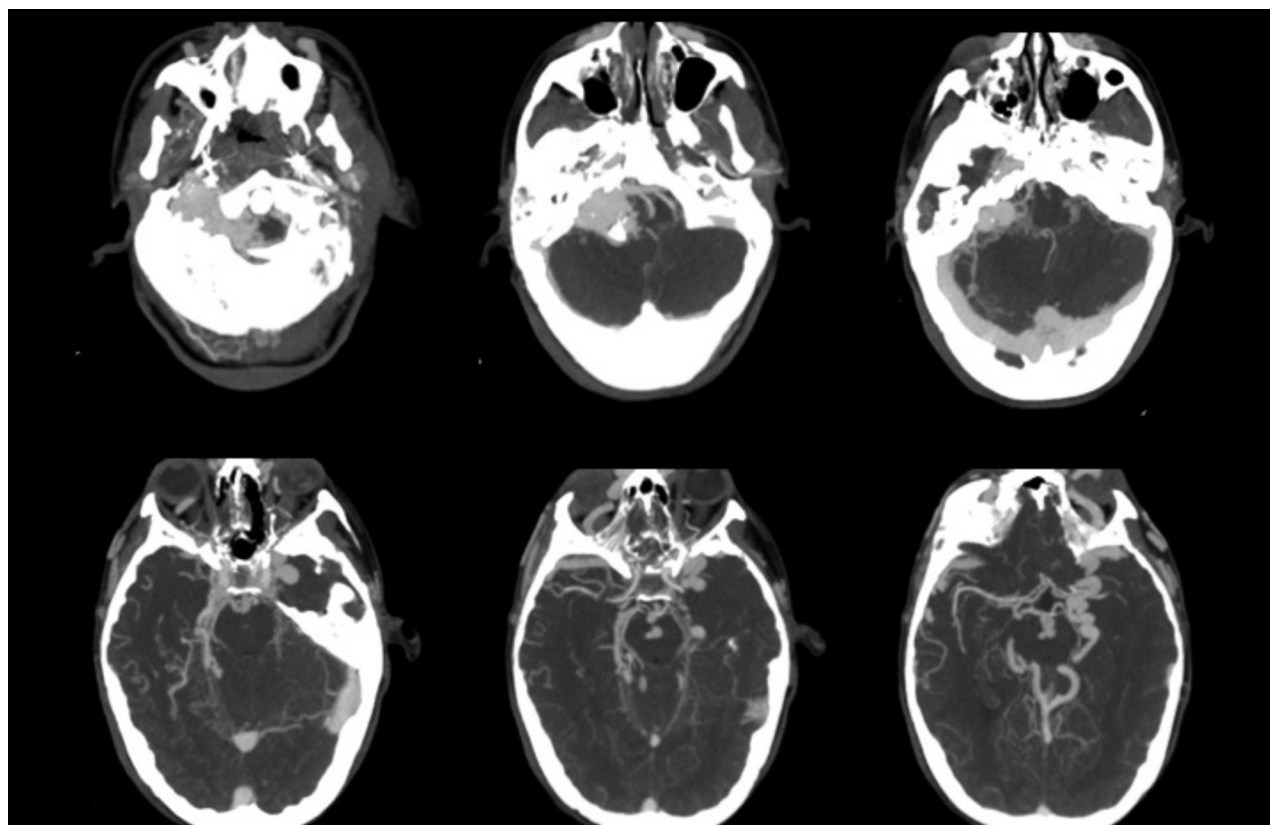

FIG 3. Multiple and progressive DAVFs. A 25-year-old female patient with large skull base DAVFs refractory to multiple endovascular treatments. She was initially diagnosed at 18 years of age and died of intracranial hemorrhage 6 years later in the setting of intractable intracranial venous hypertension. CTA images demonstrate an extensive skull base vascular abnormality with dilated cortical veins suggestive of intracranial venous hypertension.

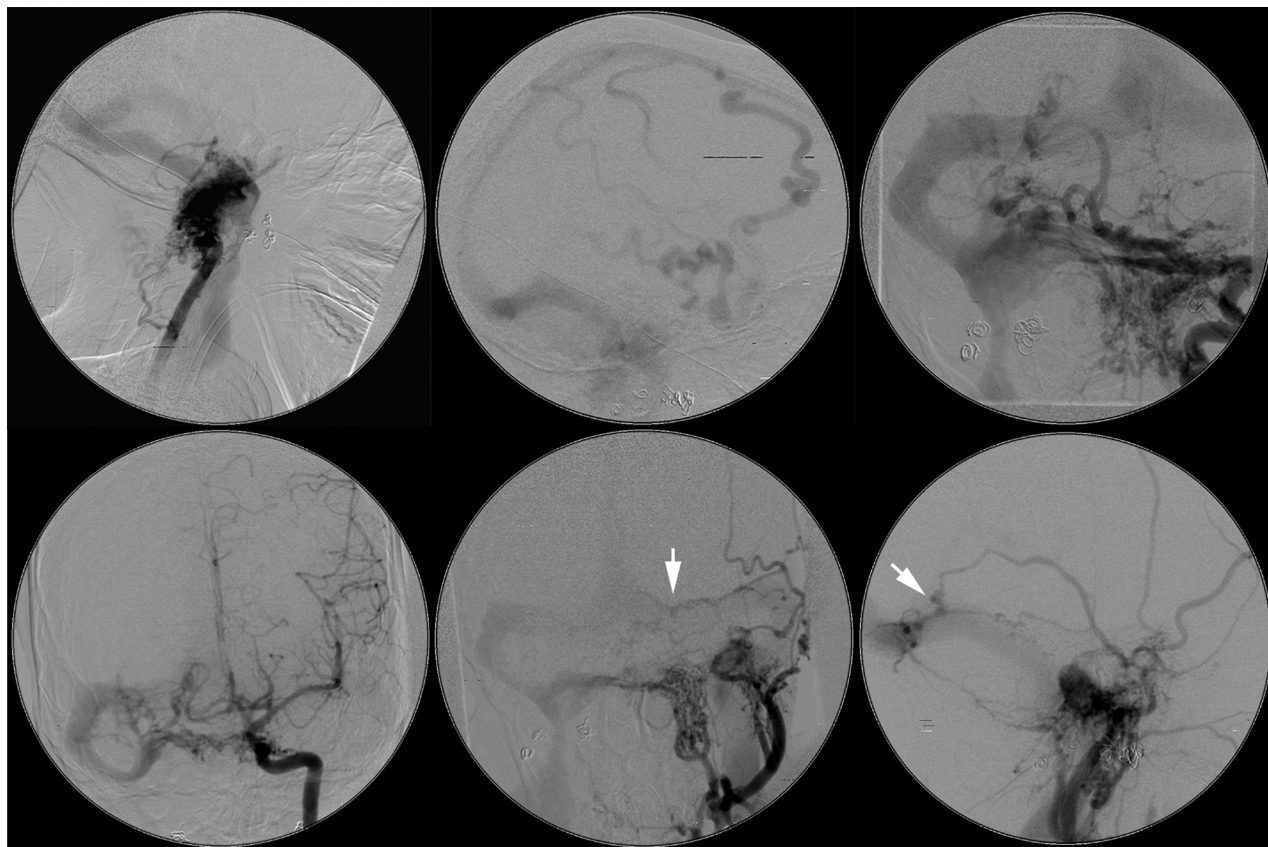

FIG 4. Multiple and progressive DAVFs. Same patient as in Fig 3. DSA images before treatment at our institution but 4 years after initial proximal coil embolization of external carotid artery feeders below the skull base at an outside institution demonstrate multiple skull base fistulas associated with venous hypertension, cortical venous reflux, venous sinus dilation, and a jugular bulb outflow stenosis (between *white arrows*). (Upper row: right vertebral artery lateral, right vertebral artery lateral, left vertebral artery anteroposterior; lower row: left ICA anteroposterior, left external carotid artery anteroposterior, left external carotid artery lateral). A middle meningeal artery to the torcular fistula indicated by the *white arrows* is shown in greater detail in Fig 5.

Treatment

Treatments are described in Table 2. Patients received between 2 and 19 endovascular, surgical, and/or radiosurgical treatments. Subjects with progressive DAVFs underwent more treatment procedures than did subjects with nonprogressive fistulas (median, 5 versus 3; $P = .0068$). There was no significant difference in the type of embolic materials used to treat progressive fistulas compared with those used for nonprogressive fistulas.

Clinical Outcomes

The median follow-up time was 2.5 years (range, 56 days to 23.3 years) for all patients. Median follow-up was longer in patients with progressive fistulas (3.9 years) than in those with nonprogressive fistulas (1.4 years), but this difference did not reach statistical significance ($P = .37$). Angiographic progression from lower risk to higher risk venous drainage on the basis of the Borden-Shucart or Cognard classification was noted in 9% of all patients. Good clinical outcome, defined as a last mRS of 0–2, was achieved in 74% of all patients. Median change in mRS did not differ between subjects with progressive fistulas compared with those with nonprogressive fistulas. Three deaths occurred in the progressive DAVF group (16%) due to intracranial hemorrhage, compared with no deaths among subjects with nonprogressive DAVFs ($P = .24$).

DISCUSSION

DAVFs are rare and present a variable clinical risk to patients.^{25,26} Although many DAVFs are curable by embolization,^{27–29} some DAVFs require surgery or a combination of embolization and surgery for effective treatment.³⁰ Despite the overall good success rates of treating even complex DAVFs by using modern techniques,³¹ progressive DAVFs, by definition, have eluded cure. Such lesions can often be palliated with stabilization or regression of clinical symptoms, but a minority of DAVFs progress and result in significant morbidity. As reported in the current study, a small number of progressive intracranial DAVFs are ultimately fatal.

Large series of DAVFs indicate that multiplicity is uncommon, with rates between 6.7% and 8.1%.^{19,28,31,32} The frequency of de novo or enlarging progressive DAVFs is difficult to assess due to the paucity of published data.^{33–35} In the present study, 19 (3.2%) of 579 patients had de novo or enlarging progressive fistulas, supporting the contention that such lesions are exceedingly rare. Our series may under-report the number of multiple DAVFs (15 of 579; 2.6%), given our approach requiring follow-up DSAs at our own institution with reviewable images.

Multiple synchronous DAVFs may be associated with a more aggressive clinical presentation compared with solitary lesions.^{19,28,32} In our cohort of patients with multiple, recurrent, de

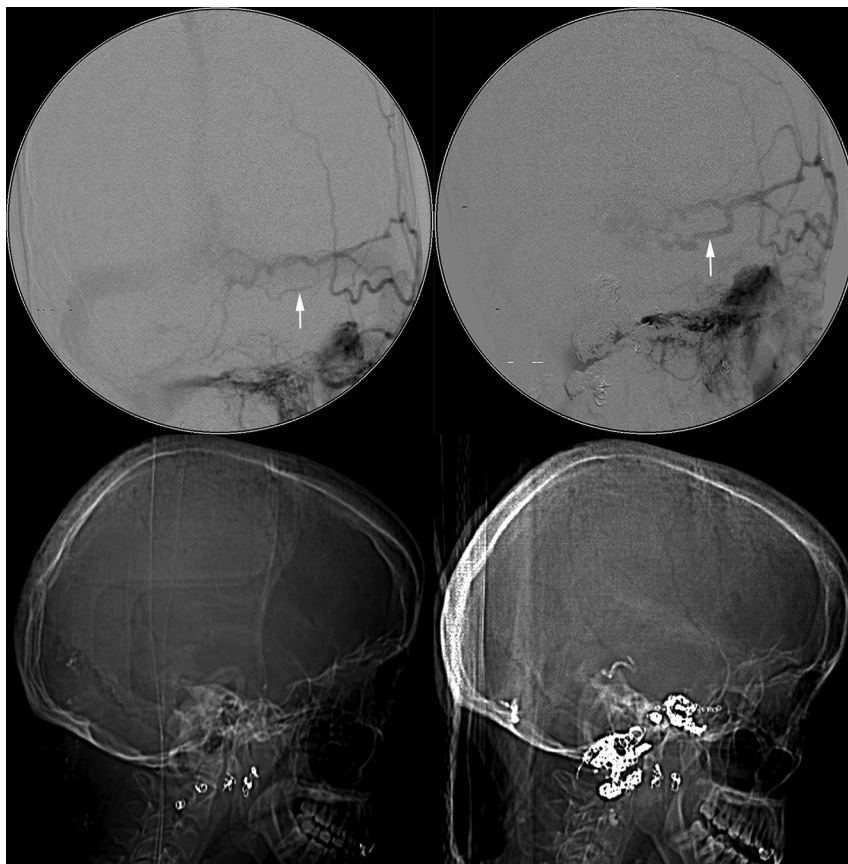

FIG 5. Multiple and progressive DAVFs. Same patient as in Figs 3 and 4. DSA demonstrates progression of a left middle meningeal artery to a torcular DAVF with interval enlargement of a feeding artery (*arrow in upper left panel versus arrow in upper right panel*) during 7 months. Lateral CT scanograms obtained at the same time as DSA provide an overview of treatment with interval deposition of embolic coils and *n*-BCA glue (*lower left versus lower right panel*).

novo, or enlarging DAVFs, we observed relatively high rates of intracranial hemorrhage (26%), cranial neuropathy (47%), and other focal neurologic deficits (32%). Fistulas that eventually progressed with enlargement or de novo fistula formation were not more likely to present initially with aggressive symptoms, suggesting that neurologic symptoms at presentation cannot necessarily be extrapolated to predict a malignant clinical course. A bias in our study, however, is that we would treat DAVFs with CVD at presentation aggressively at our institution, seeking prompt cure to reduce the risk of subsequent intracranial hemorrhage. Thus, one would expect that lesions with CVD at initial presentation would preferentially be extirpated and thus not persist to have progression in follow-up studies. Of course, the most complex lesions with CVD were not curable with embolization, surgery, or radiosurgery and thus did persist to show progression on follow-up.

Cortical venous drainage is a well-established risk factor for aggressive clinical presentation^{15,16,36,37} and is related to poor clinical outcome in untreated lesions: Venous hypertension can lead to not only cortical edema and seizures but, more seriously, vein rupture and intracranial hemorrhage.³⁸ Few studies to date have explored the prognostic significance of CVD in the setting of definitive management.³⁹ Our series demonstrates similar rates of CVD on initial angiography in nonprogressive DAVFs and lesions that ultimately progressed. The Cognard and Borden-Shucart

scales—and other scales that also rely primarily on the presence of CVD to stratify lesion risk—do not fully capture features of progressive DAVFs because new arteriovenous shunts can form and existing shunts can enlarge without necessarily changing venous drainage categories in the Cognard and Borden-Shucart systems.

There have been attempts to refine classification to improve stratification of neurologic risk in patients with DAVFs.⁴⁰ Geibprasert et al¹ proposed a different classification scheme based on 3 craniospinal epidural spaces, noting an aggressive clinical presentation in lateral epidural fistulas in contrast to the predominantly benign presentation in ventral epidural fistulas; the predictive validity of the scheme has not yet been established.

The pathophysiology of venous hypertension in DAVF genesis—in truly “runaway,” rapidly progressive malignant DAVFs in particular—likely involves a kindling effect of angiogenic factors, as supported by experimental and molecular data from small animal models.^{7,41,42} A positive feedback loop generates an increased number of arteriovenous shunts that result in arterialized pressures within veins, thus substantially increasing the risk of intracranial hemorrhage and death. Progressive intracranial hypertension may also result from impaired resorption of CSF at the arachnoid granulations in the setting of intracranial venous hypertension. The relationship among thrombophilia, localized venous ischemia, and angiogenesis in progressive DAVF has yet to be elucidated.^{17,43,44} Young patient age at the time of fistula diag-

nosis also appears to play a role in the likelihood of fistula progression (Fig 2), perhaps because these patients are primed for angiogenesis as part of normal development in contrast to a more static angiogenic milieu in adults.⁴⁵

There are several important limitations to our study. This is a retrospective, single-center study during a 27-year time span. Treatment modalities and criteria for definitive management have evolved during this period. Although it is likely that embolization with a temporary agent such as polyvinyl alcohol leads to more fistula recurrences than embolization with a permanent agent such as *n*-BCA, the frequency of the use of particular embolic agents did not differ between progressive and nonprogressive groups in our small cohort. In addition, patients with exceptionally malignant DAVFs who did not survive the initial presentation and treatment or who refused or were ineligible for treatment would not have been identified from our data base in this series. Similarly, patients who underwent a single treatment session at our institution but had multiple prior or subsequent sessions at another hospital would have also been excluded from our retrospective review. Finally, because our institution is a quaternary care center, the duration of follow-up was highly variable; subsequent treatments and significant outcomes in the community may have been unavailable for analysis.

CONCLUSIONS

Intracranial DAVF is a heterogeneous disease. A small subset of young patients with intracranial DAVFs follow a malignant clinical course with progressive fistula formation and expansion, intractable intracranial venous hypertension, and recurrent intracranial hemorrhage, despite aggressive endovascular and surgical management. Better characterization of the molecular mechanisms underlying angiogenesis gone awry in runaway DAVFs is necessary and will potentially provide insight into new medical therapies for this rare and serious disease.

Disclosures: Steven W. Hetts—UNRELATED: Consultancy: Stryker Neurovascular, Silk Road Medical, Penumbra; Stock/Stock Options: ChemoFilter, Medina Medical. Christopher F. Dowd—UNRELATED: Other: MicroVention/Terumo.* Comments: Chief Adjudicator, Flow Redirection Endoluminal Device Trial. *Money paid to the institution.

REFERENCES

- Geibprasert S, Pereira V, Krings T, et al. **Dural arteriovenous shunts: a new classification of craniocervical epidural venous anatomical bases and clinical correlations.** *Stroke* 2008;39:2783–94
- Newton TH, Cronqvist S. **Involvement of dural arteries in intracranial arteriovenous malformations.** *Radiology* 1969;93:1071–78
- Lalwani AK, Dowd CF, Halbach VV. **Grading venous restrictive disease in patients with dural arteriovenous fistulas of the transverse/sigmoid sinus.** *J Neurosurg* 1993;79:11–15
- Cognard C, Houdart E, Casasco A, et al. **Long-term changes in intracranial dural arteriovenous fistulae leading to worsening in the type of venous drainage.** *Neuroradiology* 1997;39:59–66
- Meyers PM, Halbach VV, Dowd CF, et al. **Dural carotid cavernous fistula: definitive endovascular management and long-term follow-up.** *Am J Ophthalmol* 2002;134:85–92
- Ng PP, Higashida RT, Cullen S, et al. **Endovascular strategies for carotid cavernous and intracerebral dural arteriovenous fistulas.** *Neurosurg Focus* 2003;15:ECP1
- Zhu Y, Lawton MT, Du R, et al. **Expression of hypoxia-inducible factor-1 and vascular endothelial growth factor in response to venous hypertension.** *Neurosurgery* 2006;59:687–96; discussion 687–96
- Ha SY, Kwon YS, Kim BM, et al. **Clinical and angiographic characteristics of multiple dural arteriovenous shunts.** *AJNR Am J Neuroradiol* 2012;33:1691–95
- Düttmann S, Beck J, Gerlach R, et al. **Management, risk factors and outcome of cranial dural arteriovenous fistulae: a single-center experience.** *Acta Neurochir (Wien)* 2011;153:1273–81
- Pan HC, Sheehan J, Huang CF, et al. **Two consecutive dural arteriovenous fistulae in a child: a case report of successful treatment with gamma knife radiosurgery.** *Childs Nerv Syst* 2007;23:1185–90
- Kiyosue H, Tanoue S, Okahara M, et al. **Recurrence of dural arteriovenous fistula in another location after selective transvenous coil embolization: report of two cases.** *AJNR Am J Neuroradiol* 2002;23:689–92
- Hiu T, Horie N, Hayashi K, et al. **Recurrence of the cavernous sinus dural arteriovenous fistula at adjacent sinuses following repeated transvenous embolizations: case report and literature review.** *Radiat Med* 2008;26:431–37
- Atkinson RP, Awad IA, Batjer HH, et al. **Reporting terminology for brain arteriovenous malformation clinical and radiographic features for use in clinical trials.** *Stroke* 2001;32:1430–42
- Hetts SW, Keenan K, Fullerton HJ, et al. **Pediatric intracranial nongalenic pial arteriovenous fistulas: clinical features, angioarchitecture, and outcomes.** *AJNR Am J Neuroradiol* 2012;33:1710–19
- Borden JA, Wu JK, Shucart WA. **A proposed classification for spinal and cranial dural arteriovenous fistulous malformations and implications for treatment.** *J Neurosurg* 1995;82:166–79
- Cognard C, Gobin YP, Pierot L, et al. **Cerebral dural arteriovenous fistulas: clinical and angiographic correlation with a revised classification of venous drainage.** *Radiology* 1995;194:671–80
- Singh V, Smith WS, Lawton MT, et al. **Risk factors for hemorrhagic presentation in patients with dural arteriovenous fistulae.** *Neurosurgery* 2008;62:628–35; discussion 628–35
- Brown RD Jr, Flemming KD, Meyer FB, et al. **Natural history, evaluation, and management of intracranial vascular malformations.** *Mayo Clin Proc* 2005;80:269–81
- van Dijk JM, terBrugge KG, Willinsky RA, et al. **Clinical course of cranial dural arteriovenous fistulas with long-term persistent cortical venous reflux.** *Stroke* 2002;33:1233–36
- Willinsky R, Goyal M, terBrugge K, et al. **Tortuous, engorged pial veins in intracranial dural arteriovenous fistulas: correlations with presentation, location, and MR findings in 122 patients.** *AJNR Am J Neuroradiol* 1999;20:1031–36
- Ahmed RM, Wilkinson M, Parker GD, et al. **Transverse sinus stenting for idiopathic intracranial hypertension: a review of 52 patients and of model predictions.** *AJNR Am J Neuroradiol* 2011;32:1408–14
- Chimowitz MI, Little JR, Awad IA, et al. **Intracranial hypertension associated with unruptured cerebral arteriovenous malformations.** *Ann Neurol* 1990;27:474–79
- Little JR, Tomsak RL, Ebrahim ZY, et al. **Retinal artery pressure and cerebral artery perfusion pressure in cerebrovascular occlusive disease.** *Neurosurgery* 1986;18:716–20
- Miyasaka Y, Kurata A, Tokiwa K, et al. **Draining vein pressure increases and hemorrhage in patients with arteriovenous malformation.** *Stroke* 1994;25:504–07
- Söderman M, Pavic L, Edner G, et al. **Natural history of dural arteriovenous shunts.** *Stroke* 2008;39:1735–39
- van Dijk JM, Terbrugge KG, Willinsky RA, et al. **The natural history of dural arteriovenous shunts: the Toronto experience.** *Stroke* 2009;40:e412; author reply e413–14
- Kim DJ, terBrugge K, Krings T, et al. **Spontaneous angiographic conversion of intracranial dural arteriovenous shunt: long-term follow-up in nontreated patients.** *Stroke* 2010;41:1489–94
- Hu YC, Newman CB, Dashti SR, et al. **Cranial dural arteriovenous fistula: transarterial Onyx embolization experience and technical nuances.** *J Neurointerv Surg* 2011;3:5–13
- Shi ZS, Ziegler J, Feng L, et al. **Middle cranial fossa sphenoidal region**

- dural arteriovenous fistulas: anatomic and treatment considerations.** *AJNR Am J Neuroradiol* 2013;34:373–80
30. Barnwell SL, Halbach VV, Higashida RT, et al. **Complex dural arteriovenous fistulas. Results of combined endovascular and neurosurgical treatment in 16 patients.** *J Neurosurg* 1989;71:352–58
 31. Baltsavias G, Valavanis A. **Endovascular treatment of 170 consecutive cranial dural arteriovenous fistulae: results and complications.** *Neurosurg Rev* 2014;37:63–71
 32. Barnwell SL, Halbach VV, Dowd CF, et al. **Multiple dural arteriovenous fistulas of the cranium and spine.** *AJNR Am J Neuroradiol* 1991;12:441–45
 33. Bai Y, He C, Zhang H, et al. **De novo multiple dural arteriovenous fistulas and arteriovenous malformation after embolization of cerebral arteriovenous fistula: case report.** *Childs Nerv Syst* 2012;28:1981–83
 34. Paramasivam S, Toma N, Niimi Y, et al. **De novo development of dural arteriovenous fistula after endovascular embolization of pial arteriovenous fistula.** *J Neurointerv Surg* 2013;5:321–26
 35. Gupta R, Horowitz M, Tayal A, et al. **De novo development of a remote arteriovenous fistula following transarterial embolization of a carotid cavernous fistula: case report and review of the literature.** *AJNR Am J Neuroradiol* 2005;26:2587–90
 36. Awad IA, Little JR, Akarawi WP, et al. **Intracranial dural arteriovenous malformations: factors predisposing to an aggressive neurological course.** *J Neurosurg* 1990;72:839–50
 37. Davies MA, TerBrugge K, Willinsky R, et al. **The validity of classification for the clinical presentation of intracranial dural arteriovenous fistulas.** *J Neurosurg* 1996;85:830–37
 38. Davies MA, TerBrugge K, Willinsky R, et al. **The natural history and management of intracranial dural arteriovenous fistulae. Part 2: aggressive lesions.** *Interv Neuroradiol* 1997;3:303–11
 39. Brown RD Jr, Wiebers DO, Nichols DA. **Intracranial dural arteriovenous fistulae: angiographic predictors of intracranial hemorrhage and clinical outcome in nonsurgical patients.** *J Neurosurg* 1994;81:531–38
 40. Strom RG, Botros JA, Refai D, et al. **Cranial dural arteriovenous fistulae: asymptomatic cortical venous drainage portends less aggressive clinical course.** *Neurosurgery* 2009;64:241–47; discussion 247–48
 41. Terada T, Higashida RT, Halbach VV, et al. **Development of acquired arteriovenous fistulas in rats due to venous hypertension.** *J Neurosurg* 1994;80:884–89
 42. Lawton MT, Jacobowitz R, Spetzler RF. **Redefined role of angiogenesis in the pathogenesis of dural arteriovenous malformations.** *J Neurosurg* 1997;87:267–74
 43. van Dijk JM, TerBrugge KG, Van der Meer FJ, et al. **Thrombophilic factors and the formation of dural arteriovenous fistulas.** *J Neurosurg* 2007;107:56–59
 44. Desal HA, Lee SK, Kim BS, et al. **Multiple de novo vascular malformations in relation to diffuse venous occlusive disease: a case report.** *Neuroradiology* 2005;47:38–42
 45. Kincaid PK, Duckwiler GR, Gobin YP, et al. **Dural arteriovenous fistula in children: endovascular treatment and outcomes in seven cases.** *AJNR Am J Neuroradiol* 2001;22:1217–25