

Generic Contrast Agents

Our portfolio is growing to serve you better. Now you have a *choice*.



[VIEW CATALOG](#)

AJNR

Celebrating 35 Years of the AJNR: March 1985 edition

AJNR Am J Neuroradiol 2020, 41 (4) 736

doi: <https://doi.org/10.3174/ajnr.P0098>

<http://www.ajnr.org/content/41/4/736.citation>

This information is current as
of May 5, 2025.

Celebrating 35 Years of the AJNR

March 1985 edition

Magnetic Resonance Imaging in Multiple Sclerosis: Results in 32 Cases

J. A. Jackson^{1,2}
D. R. Leske³
N. J. Schneiders¹
L. A. Rolak²
G. R. Kelley⁴
J. J. Ford¹
S. H. Appel⁵
R. N. Bryan¹

A prospective clinical study was performed in 32 patients with multiple sclerosis (MS) to evaluate the sensitivity of lesion detection and accuracy of lesion localization by neurologic examination, delayed enhanced computed tomography (CT) with a double dose of contrast material, and proton magnetic resonance (MR) imaging. After neurologic examination patients were classified by probability of MS (possible, four patients; probable, three patients; and definite, 25 patients) and by disease activity (acute, chronic with acute exacerbation, or chronic progressive). Subsequently they underwent delayed enhanced CT scanning and MR imaging with more than one spin-echo technique. In five of seven patients with possible or probable MS, both MR imaging and delayed enhanced CT were negative. In 25 cases of definite MS, MR imaging detected pathology in 19 (76%) cases, while CT detected lesions in 15 (60%) of 25 cases. In acute lesions (acute or chronic with acute exacerbation), the two techniques were of similar sensitivity (delayed CT was positive in 60% and MR imaging in 60%), while in chronic progressive MS, MR imaging was superior in lesion detection (MR imaging positive in 75%; delayed CT in 25%). While most lesions (55%) were seen in corresponding locations in both studies, neither MR nor delayed CT correlated well with lesion localization by neurologic examination because a large number of asymptomatic lesions were imaged and many symptomatic lesions were undetected. MS plaques imaged by MR were manifested by prolongation of T2 and were of two varieties: focal, acute lesions (T2 136–260 msec at 0.14 T) and chronic, diffuse, predominantly periventricular lesions (205–221 msec T2 at 0.14 T, normal white matter T2 of 77–118 msec at 0.14 T). Because of these overlapping ranges, chronicity of MS lesions could not be determined by T2 values alone. MR was at least as sensitive as delayed CT in lesion detection, and it was more sensitive in detecting chronic MS plaques. MR imaging is a viable alternative to double-dose delayed CT in the evaluation of patients with MS, particularly in patients in whom intravenous contrast agents are prohibited or unrevealing.



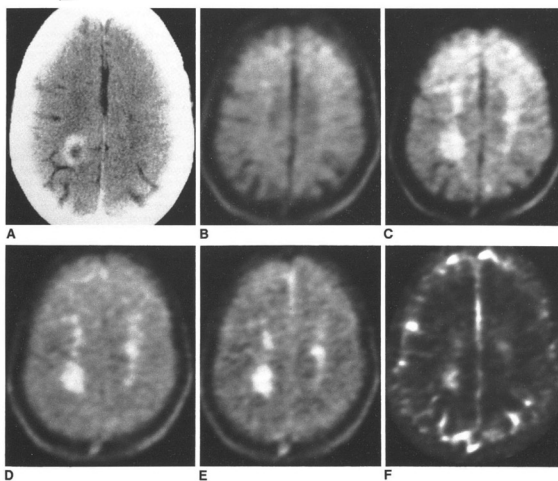

Received MS
September 12,
Presented at
American Soc
Oct 1984, June 1985
This work was
Health Service
*Department
Medicine, 120
77020. Address
*Department
Medicine, Houston
*Department
ptial, Austin, TX
*Neurology
66211.
AJNR 6:171-177
0195-6108/85
© American R

Demonstration of Diastematomyelia and Associated Abnormalities with MR Imaging

Jong S. Han¹
Jane E. Benson¹
Benjamin Kaufman¹
Harold L. Rekate²
Ralph J. Allidi³
Henry H. Bohman⁴
Bruce Kaufman¹

Three patients were studied with a 0.3 T superconducting magnet to assess the role of magnetic resonance (MR) imaging in the recognition and evaluation of diastematomyelia and associated abnormalities. Comparison was made with other imaging techniques, including metrizamide computed tomographic (CT) myelography. With MR imaging, the divided spinal cord was well imaged in its entire craniocaudal extent, comparable to CT myelography. The bony septum, when it contained a marrow cavity, was also seen well. In two patients, dural ectasia and low position of the spinal cord with and without associated lipoma were clearly imaged. MR imaging demonstrated associated syringomyelia in one patient that was not detected by other radiologic studies. This preliminary experience with MR imaging of diastematomyelia suggests that once the bony details of the abnormality are defined, MR imaging can delineate the presence and extent of the divided spinal cord as well as its associated abnormalities adequately, obviating other studies.

The radiologic evaluation of spinal dysraphism, including diastematomyelia, has been heavily dependent on metrizamide computed tomographic (CT) myelography. The risks associated with contrast material (metrizamide), radiation exposure, and the invasiveness of the procedure have been considered to be far outweighed by its tremendous diagnostic value. Clinical experiences with magnetic resonance (MR) imaging have shown it to be truly promising in the evaluation of various abnormalities involving the spinal column [1–5]. Direct visualization of the spinal cord itself is probably the most rewarding feature of MR imaging compared with more conventional techniques. We report three patients with diastematomyelia and associated anomalies who were studied with MR imaging.

Subjects and Methods

Three patients with diastematomyelia identified on conventional radiographic studies were scanned on a cryogenic superconducting magnet (Toscon, Technicare Corp., Solon, OH), operating at 0.3 T. MR images were obtained using a two-dimensional single-slice technique with about 12 mm section thicknesses. A spin-echo (SE) pulse sequence was chosen, with a repetition time (TR) of 500 msec and echo-delay time (TE) of 30 msec. Using the midline sagittal image as a guide, axial and coronal images were then obtained at appropriate levels. The results of the MR studies were compared and correlated with findings from plain radiographs, metrizamide myelograms, and metrizamide CT myelograms.

Results

Full descriptions of the MR findings from each patient are found in the legends of figures 1–3. A high level of contrast between the spinal cord and surrounding structures was achieved with the SE technique used. In general, axial images demonstrated the split cord as two separate, intermediate-signal-intensity structures in the spinal canal. The coronal images, obtained at several different levels



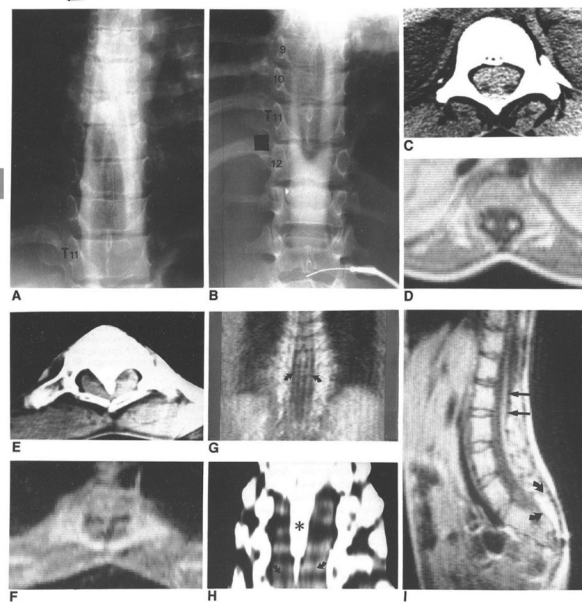

Received June 8, 1984; accepted July 26, 1984.

Presented at the annual meeting of the American Society of Neuroradiology, Boston, June 1984.

¹Department of Radiology, University Hospitals of Cleveland, Case Western Reserve University, School of Medicine, 2074 Abington Rd., Cleveland, OH 44106. Address reprint requests to J. S. Han.

²Department of Neurosurgery, University Hospitals of Cleveland, Case Western Reserve University, School of Medicine, Cleveland, OH 44106.

³Department of Orthopaedic Surgery, University Hospitals of Cleveland, Case Western Reserve University, School of Medicine, Cleveland, OH 44106.

⁴Department of Radiology, University Hospitals of Cleveland, Case Western Reserve University, School of Medicine, Cleveland, OH 44106.

⁵Department of Radiology, University Hospitals of Cleveland, Case Western Reserve University, School of Medicine, Cleveland, OH 44106.

⁶Department of Radiology, University Hospitals of Cleveland, Case Western Reserve University, School of Medicine, Cleveland, OH 44106.

⁷Department of Radiology, University Hospitals of Cleveland, Case Western Reserve University, School of Medicine, Cleveland, OH 44106.

⁸Department of Radiology, University Hospitals of Cleveland, Case Western Reserve University, School of Medicine, Cleveland, OH 44106.

⁹Department of Radiology, University Hospitals of Cleveland, Case Western Reserve University, School of Medicine, Cleveland, OH 44106.

¹⁰Department of Radiology, University Hospitals of Cleveland, Case Western Reserve University, School of Medicine, Cleveland, OH 44106.

¹¹Department of Radiology, University Hospitals of Cleveland, Case Western Reserve University, School of Medicine, Cleveland, OH 44106.

¹²Department of Radiology, University Hospitals of Cleveland, Case Western Reserve University, School of Medicine, Cleveland, OH 44106.

¹³Department of Radiology, University Hospitals of Cleveland, Case Western Reserve University, School of Medicine, Cleveland, OH 44106.

¹⁴Department of Radiology, University Hospitals of Cleveland, Case Western Reserve University, School of Medicine, Cleveland, OH 44106.

¹⁵Department of Radiology, University Hospitals of Cleveland, Case Western Reserve University, School of Medicine, Cleveland, OH 44106.

¹⁶Department of Radiology, University Hospitals of Cleveland, Case Western Reserve University, School of Medicine, Cleveland, OH 44106.

¹⁷Department of Radiology, University Hospitals of Cleveland, Case Western Reserve University, School of Medicine, Cleveland, OH 44106.

¹⁸Department of Radiology, University Hospitals of Cleveland, Case Western Reserve University, School of Medicine, Cleveland, OH 44106.

¹⁹Department of Radiology, University Hospitals of Cleveland, Case Western Reserve University, School of Medicine, Cleveland, OH 44106.

²⁰Department of Radiology, University Hospitals of Cleveland, Case Western Reserve University, School of Medicine, Cleveland, OH 44106.

²¹Department of Radiology, University Hospitals of Cleveland, Case Western Reserve University, School of Medicine, Cleveland, OH 44106.

²²Department of Radiology, University Hospitals of Cleveland, Case Western Reserve University, School of Medicine, Cleveland, OH 44106.

²³Department of Radiology, University Hospitals of Cleveland, Case Western Reserve University, School of Medicine, Cleveland, OH 44106.

²⁴Department of Radiology, University Hospitals of Cleveland, Case Western Reserve University, School of Medicine, Cleveland, OH 44106.

²⁵Department of Radiology, University Hospitals of Cleveland, Case Western Reserve University, School of Medicine, Cleveland, OH 44106.

²⁶Department of Radiology, University Hospitals of Cleveland, Case Western Reserve University, School of Medicine, Cleveland, OH 44106.

²⁷Department of Radiology, University Hospitals of Cleveland, Case Western Reserve University, School of Medicine, Cleveland, OH 44106.

²⁸Department of Radiology, University Hospitals of Cleveland, Case Western Reserve University, School of Medicine, Cleveland, OH 44106.

²⁹Department of Radiology, University Hospitals of Cleveland, Case Western Reserve University, School of Medicine, Cleveland, OH 44106.

³⁰Department of Radiology, University Hospitals of Cleveland, Case Western Reserve University, School of Medicine, Cleveland, OH 44106.

³¹Department of Radiology, University Hospitals of Cleveland, Case Western Reserve University, School of Medicine, Cleveland, OH 44106.

³²Department of Radiology, University Hospitals of Cleveland, Case Western Reserve University, School of Medicine, Cleveland, OH 44106.

³³Department of Radiology, University Hospitals of Cleveland, Case Western Reserve University, School of Medicine, Cleveland, OH 44106.

³⁴Department of Radiology, University Hospitals of Cleveland, Case Western Reserve University, School of Medicine, Cleveland, OH 44106.

³⁵Department of Radiology, University Hospitals of Cleveland, Case Western Reserve University, School of Medicine, Cleveland, OH 44106.

³⁶Department of Radiology, University Hospitals of Cleveland, Case Western Reserve University, School of Medicine, Cleveland, OH 44106.

³⁷Department of Radiology, University Hospitals of Cleveland, Case Western Reserve University, School of Medicine, Cleveland, OH 44106.

³⁸Department of Radiology, University Hospitals of Cleveland, Case Western Reserve University, School of Medicine, Cleveland, OH 44106.

³⁹Department of Radiology, University Hospitals of Cleveland, Case Western Reserve University, School of Medicine, Cleveland, OH 44106.

⁴⁰Department of Radiology, University Hospitals of Cleveland, Case Western Reserve University, School of Medicine, Cleveland, OH 44106.

⁴¹Department of Radiology, University Hospitals of Cleveland, Case Western Reserve University, School of Medicine, Cleveland, OH 44106.

⁴²Department of Radiology, University Hospitals of Cleveland, Case Western Reserve University, School of Medicine, Cleveland, OH 44106.

⁴³Department of Radiology, University Hospitals of Cleveland, Case Western Reserve University, School of Medicine, Cleveland, OH 44106.

⁴⁴Department of Radiology, University Hospitals of Cleveland, Case Western Reserve University, School of Medicine, Cleveland, OH 44106.

⁴⁵Department of Radiology, University Hospitals of Cleveland, Case Western Reserve University, School of Medicine, Cleveland, OH 44106.

⁴⁶Department of Radiology, University Hospitals of Cleveland, Case Western Reserve University, School of Medicine, Cleveland, OH 44106.

⁴⁷Department of Radiology, University Hospitals of Cleveland, Case Western Reserve University, School of Medicine, Cleveland, OH 44106.

⁴⁸Department of Radiology, University Hospitals of Cleveland, Case Western Reserve University, School of Medicine, Cleveland, OH 44106.

⁴⁹Department of Radiology, University Hospitals of Cleveland, Case Western Reserve University, School of Medicine, Cleveland, OH 44106.

⁵⁰Department of Radiology, University Hospitals of Cleveland, Case Western Reserve University, School of Medicine, Cleveland, OH 44106.

⁵¹Department of Radiology, University Hospitals of Cleveland, Case Western Reserve University, School of Medicine, Cleveland, OH 44106.

⁵²Department of Radiology, University Hospitals of Cleveland, Case Western Reserve University, School of Medicine, Cleveland, OH 44106.

⁵³Department of Radiology, University Hospitals of Cleveland, Case Western Reserve University, School of Medicine, Cleveland, OH 44106.

⁵⁴Department of Radiology, University Hospitals of Cleveland, Case Western Reserve University, School of Medicine, Cleveland, OH 44106.

⁵⁵Department of Radiology, University Hospitals of Cleveland, Case Western Reserve University, School of Medicine, Cleveland, OH 44106.

⁵⁶Department of Radiology, University Hospitals of Cleveland, Case Western Reserve University, School of Medicine, Cleveland, OH 44106.

⁵⁷Department of Radiology, University Hospitals of Cleveland, Case Western Reserve University, School of Medicine, Cleveland, OH 44106.

⁵⁸Department of Radiology, University Hospitals of Cleveland, Case Western Reserve University, School of Medicine, Cleveland, OH 44106.

⁵⁹Department of Radiology, University Hospitals of Cleveland, Case Western Reserve University, School of Medicine, Cleveland, OH 44106.

⁶⁰Department of Radiology, University Hospitals of Cleveland, Case Western Reserve University, School of Medicine, Cleveland, OH 44106.

⁶¹Department of Radiology, University Hospitals of Cleveland, Case Western Reserve University, School of Medicine, Cleveland, OH 44106.

⁶²Department of Radiology, University Hospitals of Cleveland, Case Western Reserve University, School of Medicine, Cleveland, OH 44106.

⁶³Department of Radiology, University Hospitals of Cleveland, Case Western Reserve University, School of Medicine, Cleveland, OH 44106.

⁶⁴Department of Radiology, University Hospitals of Cleveland, Case Western Reserve University, School of Medicine, Cleveland, OH 44106.

⁶⁵Department of Radiology, University Hospitals of Cleveland, Case Western Reserve University, School of Medicine, Cleveland, OH 44106.

⁶⁶Department of Radiology, University Hospitals of Cleveland, Case Western Reserve University, School of Medicine, Cleveland, OH 44106.

⁶⁷Department of Radiology, University Hospitals of Cleveland, Case Western Reserve University, School of Medicine, Cleveland, OH 44106.

⁶⁸Department of Radiology, University Hospitals of Cleveland, Case Western Reserve University, School of Medicine, Cleveland, OH 44106.

⁶⁹Department of Radiology, University Hospitals of Cleveland, Case Western Reserve University, School of Medicine, Cleveland, OH 44106.

⁷⁰Department of Radiology, University Hospitals of Cleveland, Case Western Reserve University, School of Medicine, Cleveland, OH 44106.

⁷¹Department of Radiology, University Hospitals of Cleveland, Case Western Reserve University, School of Medicine, Cleveland, OH 44106.

⁷²Department of Radiology, University Hospitals of Cleveland, Case Western Reserve University, School of Medicine, Cleveland, OH 44106.

⁷³Department of Radiology, University Hospitals of Cleveland, Case Western Reserve University, School of Medicine, Cleveland, OH 44106.

⁷⁴Department of Radiology, University Hospitals of Cleveland, Case Western Reserve University, School of Medicine, Cleveland, OH 44106.

⁷⁵Department of Radiology, University Hospitals of Cleveland, Case Western Reserve University, School of Medicine, Cleveland, OH 44106.

⁷⁶Department of Radiology, University Hospitals of Cleveland, Case Western Reserve University, School of Medicine, Cleveland, OH 44106.

⁷⁷Department of Radiology, University Hospitals of Cleveland, Case Western Reserve University, School of Medicine, Cleveland, OH 44106.

⁷⁸Department of Radiology, University Hospitals of Cleveland, Case Western Reserve University, School of Medicine, Cleveland, OH 44106.

⁷⁹Department of Radiology, University Hospitals of Cleveland, Case Western Reserve University, School of Medicine, Cleveland, OH 44106.

⁸⁰Department of Radiology, University Hospitals of Cleveland, Case Western Reserve University, School of Medicine, Cleveland, OH 44106.

⁸¹Department of Radiology, University Hospitals of Cleveland, Case Western Reserve University, School of Medicine, Cleveland, OH 44106.

⁸²Department of Radiology, University Hospitals of Cleveland, Case Western Reserve University, School of Medicine, Cleveland, OH 44106.

⁸³Department of Radiology, University Hospitals of Cleveland, Case Western Reserve University, School of Medicine, Cleveland, OH 44106.

⁸⁴Department of Radiology, University Hospitals of Cleveland, Case Western Reserve University, School of Medicine, Cleveland, OH 44106.

⁸⁵Department of Radiology, University Hospitals of Cleveland, Case Western Reserve University, School of Medicine, Cleveland, OH 44106.

⁸⁶Department of Radiology, University Hospitals of Cleveland, Case Western Reserve University, School of Medicine, Cleveland, OH 44106.

⁸⁷Department of Radiology, University Hospitals of Cleveland, Case Western Reserve University, School of Medicine, Cleveland, OH 44106.

⁸⁸Department of Radiology, University Hospitals of Cleveland, Case Western Reserve University, School of Medicine, Cleveland, OH 44106.

⁸⁹Department of Radiology, University Hospitals of Cleveland, Case Western Reserve University, School of Medicine, Cleveland, OH 44106.

⁹⁰Department of Radiology, University Hospitals of Cleveland, Case Western Reserve University, School of Medicine, Cleveland, OH 44106.

⁹¹Department of Radiology, University Hospitals of Cleveland, Case Western Reserve University, School of Medicine, Cleveland, OH 44106.

⁹²Department of Radiology, University Hospitals of Cleveland, Case Western Reserve University, School of Medicine, Cleveland, OH 44106.

⁹³Department of Radiology, University Hospitals of Cleveland, Case Western Reserve University, School of Medicine, Cleveland, OH 44106.

⁹⁴Department of Radiology, University Hospitals of Cleveland, Case Western Reserve University, School of Medicine, Cleveland, OH 44106.

⁹⁵Department of Radiology, University Hospitals of Cleveland, Case Western Reserve University, School of Medicine, Cleveland, OH 44106.

⁹⁶Department of Radiology, University Hospitals of Cleveland, Case Western Reserve University, School of Medicine, Cleveland, OH 44106.

⁹⁷Department of Radiology, University Hospitals of Cleveland, Case Western Reserve University, School of Medicine, Cleveland, OH 44106.

⁹⁸Department of Radiology, University Hospitals of Cleveland, Case Western Reserve University, School of Medicine, Cleveland, OH 44106.

⁹⁹Department of Radiology, University Hospitals of Cleveland, Case Western Reserve University, School of Medicine, Cleveland, OH 44106.

¹⁰⁰Department of Radiology, University Hospitals of Cleveland, Case Western Reserve University, School of Medicine, Cleveland, OH 44106.