



Discover Generics

Cost-Effective CT & MRI Contrast Agents



WATCH VIDEO

AJNR

CT Measurements of Cranial Growth: Microcephaly

Francis J. Hahn, Wei-Kom Chu and Richard D. Torkelson

AJNR Am J Neuroradiol 1984, 5 (2) 159-160

<http://www.ajnr.org/content/5/2/159>

This information is current as
of June 25, 2025.

CT Measurements of Cranial Growth: Microcephaly

Francis J. Hahn¹
Wei-Kom Chu¹
Richard D. Torkelson²

Computed tomographic (CT) head scans were measured to determine the cranial dimensions of four children with microcephaly. These measurements were compared with cranial dimensions of normal children. CT proved to be useful in determining the developmental status of children with neurologic problems relative to their normal counterparts on the basis of cranial dimensions.

Normal cranial size as determined from computed tomographic (CT) scans for subjects of different ages has been described [1]. We submit four clinical cases whose proven microcephaly further validates these published values. The cranial area and dimensions measured on CT scans correlate well with published head circumference growth charts obtained by measuring maximal cranial circumferences with tape measures [2-10].

Materials and Methods

CT head scans were obtained with a GE 8800 scanner using a 9.6 sec, high-resolution mode. A standardized position with an approximate 5°-10° tilt from the canthomeatal line was used. The midventricular head section that demonstrated the largest size of the frontal horns of the lateral ventricles was selected for evaluation of head size. Using the built-in cursor, the edge of the outer cranium was traced and the enclosed cranial area was calculated by the computer. In addition, the maximum anteroposterior and lateral diameters of the cranium were also measured by the computed or grid measurement or both. The same window setting (level at 35 and width 100) was used for screen viewing and filming.

Case Reports

Case 1

A 13-month-old girl was diagnosed at age 3 weeks as having congenital brain infection of uncertain etiology. She was mentally retarded and had a seizure disorder. Her head circumference was 37.7 cm, less than the third percentile for her age, and was at the 50th percentile for 1½ months of age [2]. CT (fig. 1) showed diffuse periventricular calcifications associated with severe ventriculomegaly and the thickening of the calvarium. Her head was microcephalic, as determined by calculated head area (89 cm²), a value less than the fifth percentile for her age, and at the 50th percentile for age 2 months. The product was 124 cm² (12.6 × 9.8 cm), again less than the fifth percentile for her age and at the 50th percentile for 2 months of age. The probable radiographic diagnosis was toxoplasmosis, but viral infectious diseases could not be excluded.

Case 2

A 2-year-old girl was considered small for gestational age at birth. She did well for the first 3 months of life, at which time she developed fever, seizures, and vomiting. Bilateral subdural hematomas were found at another institution; their etiology was never established. Subsequently, she showed marked psychomotor retardation, and her seizures were very difficult to control, despite numerous anticonvulsants. CT (fig. 2) showed marked ventriculomegaly

This article appears in the March/April 1984 issue of *AJNR* and the June 1984 issue of *AJR*.

Received September 8, 1982; accepted after revision September 30, 1983.

¹ Department of Radiology, University of Nebraska Medical Center, 42d & Dewey Ave., Omaha, NE 68105. Address reprint requests to F. J. Hahn.

² Department of Neurology, University of Nebraska Medical Center, Omaha, NE 68105.

AJNR 5:159-160, March/April 1984
0195-6108/84:0502-0159 \$00.00
© American Roentgen Ray Society

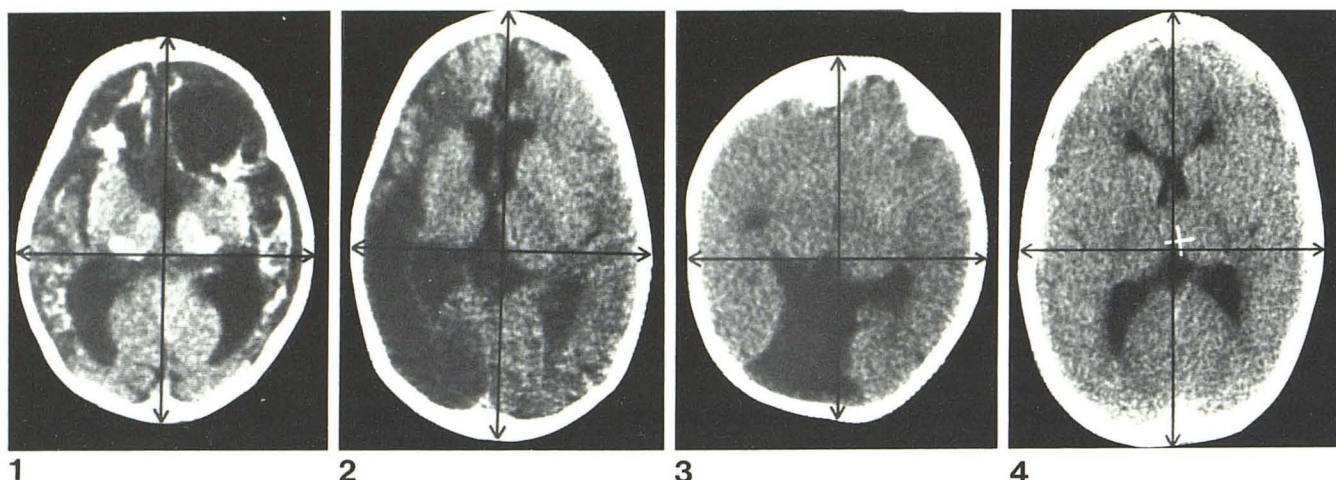

Fig. 1.—Case 1, 13-month-old girl with congenital brain infection, diffuse periventricular calcifications, ventriculomegaly, and thickened calvarium. Cranial product and area are 124 cm² and 89 cm², respectively.

Fig. 2.—Case 2, 2-year-old boy with posttraumatic microcephaly and marked diffuse brain atrophy. Product and cranial area are 136 cm² and 106 cm² respectively.

Fig. 3.—Case 3, 1-year-old girl with diagnosis of congenital microcephaly. Product and cranial area are 123 cm² and 97.2 cm², respectively.

Fig. 4.—Case 4, 12-year-old boy with severe mental retardation and microcephaly. Product measurement is 201 cm² and cranial area is 154 cm².

and right cerebral atrophy with probable old infarction of the right temporooccipital region. There was diffuse thickening of the calvarium. Her head circumference measured 29.8 cm, less than the third percentile for her age and at the 50th percentile for age 3 months [2]. Her head area was 106 cm², less than the fifth percentile for age and in the 50th percentile for 3 months of age. Her product was 136 cm² (14 × 9.7 cm), again less than the fifth percentile for her age and at the 50th percentile for 3½ months of age.

Case 3

A 1-year-old girl was noted at birth to have a cleft palate, microcephaly, syndactyly of her second toes, and a number of other minor dysmorphic features in her face. She later developed diabetes insipidus. Chromosome studies were normal. Her head circumference measured 37 cm, less than the third percentile for her age and in the 50th percentile for age 1½ months [2]. CT (fig. 3) showed a developmental anomaly of the frontal horns of the lateral ventricles and hypoplasia of both occipital lobes. Her head area was 97.2 cm², less than the fifth percentile for her age and in the 50th percentile for age 2½ months. The product was 123 cm² (12.2 × 10.1 cm), again less than the fifth percentile and at the 50th percentile for 3 months of age.

Case 4

A 12-year-old severely retarded boy was admitted because of persistent vomiting. Both he and his similarly institutionalized sister had physical features of the Smith-Lemli-Opitz syndrome and an identical chromosomal abnormality (addition to chromosome 22). His head was microcephalic, with a measured circumference of 47.8 cm, less than the third percentile for his age and at the 50th percentile for 16 months of age [2]. The head area and product (fig. 4) were 154 cm² and 201 cm² (17.0 × 11.8 cm), respectively. Both measurements are less than the fifth percentile for his age and at the 50th percentile for 18 months of age.

Discussion

Although CT scans of the head have been shown to be of great value in diagnosing childhood neurologic problems, their effectiveness in assessing the normality of cranial sizes has not been emphasized. Before the availability of modern CT scanners, the automatic measurement of cranial size was not easily achievable. The evaluation of growth status of the cranium by radiologists was limited and always depended on the reported head circumference measured by clinicians.

Modern scanners, with their built-in cursor ability to measure distances and areas, provide an opportunity for those who review CT scans to determine cranial sizes directly from the scans. Problems of the brain associated with cranial dimensions, such as microcrania, can therefore be assessed easily from CT scans. Cases 1 and 2 demonstrated microcephaly, severe brain atrophy, and ventriculomegaly. These symptoms suggest that brain growth was retarded or arrested after trauma or infection. The patterns of brain growth can thus be estimated by CT head scans. The cranial growth pattern assessed by CT head areas correlates well with the head circumference assessed via tape measurement. Hence, the CT measured head area should be useful and can be used as a supplementary tool for measurements of head circumference.

REFERENCES

1. Hahn FJY, Chu WK, Cheung JY. CT measurement of cranial growth: normal subjects. *AJNR* 1984;5:155-157
2. Eichorn DH, Bayley N. Growth in head circumference from birth through young adulthood. *Child Dev* 1962;33:257-271
3. Nelhaus G. Head circumference from birth to eighteen years. *Pediatrics* 1968;41:106-114
4. Pryor HB. Charts of normal body measurements and revised width-weight tables in graphic form. *J Pediatr* 1966;68:615-631
5. Owen GM. The assessment and recording of measurements of growth of children: a report of a small conference. *Pediatrics* 1973;51:461-466
6. McCammon RW. *Human growth and development*. Springfield, IL: Thomas, 1970
7. Marks HG, Boms P, Steg NL, Stine SB, Stroud HH, Zates TS. Catch-up brain growth—demonstration by CAT scan. *J Pediatr* 1978;93:254-256
8. Sher PK, Brown SB. A longitudinal study of head growth in preterm infants. II: Differentiation between "catch-up" head-growth and early infantile hydrocephalus. *Develop Med Child Neurol* 1975;17:711-718
9. Sher PK, Brown SB. A longitudinal study of head growth in preterm infants. I: Normal rates of head growth. *Develop Med Child Neurol* 1975;17:705-710
10. O'Connell EJ, Feldt RH, Stickler GB. Head circumference, mental retardation, and growth failure. *Pediatrics* 1965;36:62-66