



Discover Generics

Cost-Effective CT & MRI Contrast Agents



FRESENIUS
KABI

[VIEW CATALOG](#)

AJNR

This information is current as
of September 7, 2025.

Unusual Extensive T1 Hyperintense Signals on MR Imaging in Neurocysticercosis

P. Lalitha and B. Reddy

AJNR Am J Neuroradiol published online 26 November
2009

<http://www.ajnr.org/content/early/2009/11/26/ajnr.A1956.citation>

Unusual Extensive T1 Hyperintense Signals on MR Imaging in Neurocysticercosis

Neurocysticercosis (NCC) is a common cause of morbidity in many developing countries and a common cause of seizure disorder in children and adults. The 4 stages of NCC are vesicular, vesicular colloidal, granular nodular, and nodular calcified.¹ The appearance on MR imaging would depend on the stage of the disease. Most commonly, NCC presents as isohypointense lesions on T1-weighted MR imaging. To our knowledge, extensive hyperintense signals on T1-weighted images have not been described for NCC.

A young man 22 years of age presented with headache on and off for 5–6 months. There was no history of seizures, which was also very unusual in his case. Plain and contrast MR imaging of the brain was performed. T1-weighted images revealed multiple hyperintense foci of varying sizes, in bilateral cerebral, cerebellar hemispheres and the brain stem (Fig 1). The T1 hyperintense signals were thicker in the right cerebellar hemisphere (Fig 2). Multiple other lesions were revealed on gradient images, which were not demonstrated on routine MR images. These multiple extensive T1 hyperintense signals were confirmed to be calcifications on CT, which was performed subsequent to the MR imaging. Few of the T1 hyperintense lesions showed mild enhancement on contrast administration.

The MR imaging appearance and contrast characteristics would depend on the stage of the parasitic cyst. The unusual appearance of such extensive T1 hyperintense signals, as seen in our patient, has not been described earlier and is probably due to calcifications, which are known to appear hyperintense on T1-weighted MR imaging.^{2,3} The reason for calcifications demonstrating T1 hyperintense signals has not been clearly elucidated.² These signals in calcifications are probably due to shortening of the T1 relaxation time, due to the paramagnetic effect of calcium on adjacent water.² The degree of T1 shortening is larger with a larger area of calcification. Calcifications may also appear hyperintense on the T1-weighted images if they contain other paramagnetic elements like manganese or iron.² Such extensive T1 hyperintense calcifications with blooming on gradient images must not be mistaken for multiple bleeds.

References

1. Osborne AG. *Diagnostic Neuroradiology: The Requisites*. St Louis: Mosby; 2003:709–12.
2. Tawil MI, Wilson JP, Wright NB. Intracranial lithography? *Br J Radiol* 2002;75:563–64.
3. Dell LA, Brown MS, Orrison WW, et al. Physiologic intracranial calcification with hyperintensity on MR imaging: case report and experimental model. *AJNR Am J Neuroradiol* 1988;9:1145–48.

P. Lalitha
B. Reddy

Department of Radiology
Focus Diagnostics
Hyderabad, India

DOI 10.3174/ajnr.A1956

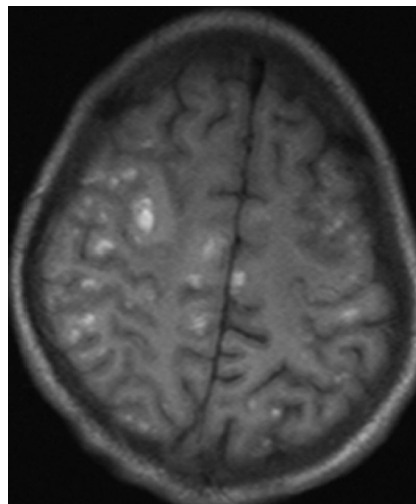

Fig 1. Plain T1-weighted image reveals small hyperintense foci in the bilateral cerebral hemispheres.

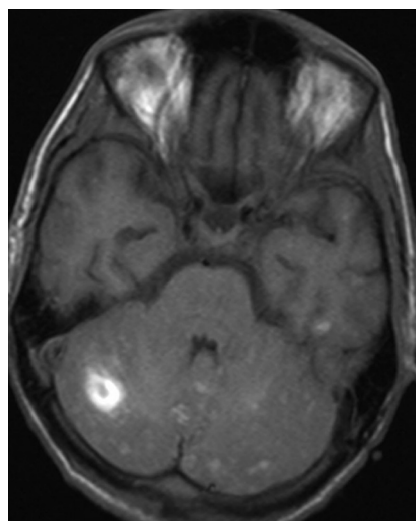

Fig 2. Plain T1-weighted image reveals hyperintense signals in both cerebellar hemispheres, thicker on the right side.