



Get Clarity On Generics

Cost-Effective CT & MRI Contrast Agents

**FRESENIUS
KABI**

[WATCH VIDEO](#)

AJNR

Quantitative Analysis of Punctate White Matter Lesions in Neonates Using Quantitative Susceptibility Mapping and R2* Relaxation

Y. Zhang, A. Rauscher, C. Kames and A.M. Weber

This information is current as of August 9, 2025.

AJNR Am J Neuroradiol published online 20 June 2019
<http://www.ajnr.org/content/early/2019/06/20/ajnr.A6114>

Quantitative Analysis of Punctate White Matter Lesions in Neonates Using Quantitative Susceptibility Mapping and R2* Relaxation

Y. Zhang, A. Rauscher, C. Kames, and A.M. Weber

ABSTRACT

BACKGROUND AND PURPOSE: It is difficult to distinguish punctate white matter lesions from focal hemorrhagic lesions in neonates on conventional MR imaging because both kinds of lesions show increased signal intensity on T1-weighted images and, frequently, decreased signal intensity on T2-weighted images. Our aim was to distinguish punctate white matter lesions and focal hemorrhagic lesions using quantitative measures.

MATERIALS AND METHODS: In the current study, we acquired multiecho gradient recalled-echo MR imaging data from 24 neonates with hypoxic-ischemic encephalopathy and postprocessed them as R2* relaxation maps and quantitative susceptibility maps. Seven subjects who were found to have multifocal punctate white matter lesions and/or focal hemorrhagic lesions on R2* maps were included (mean gestational age at birth, 33 ± 4.28 weeks; mean gestational age at scanning, 38 ± 2 weeks). Manually drawing ROIs on R2* maps, we measured R2* and magnetic susceptibility values of the lesions, along with white matter regions within the corpus callosum as healthy comparison tissue.

RESULTS: R2* and magnetic susceptibility values were both found to easily distinguish punctate white matter lesions, focal hemorrhagic lesions, and healthy white matter tissue from each other ($P < .05$), with a large Hedge g . R2* and magnetic susceptibility values were significantly increased in focal hemorrhagic lesions compared with punctate white matter lesions and healthy white matter tissue. Punctate white matter lesions were also found to have significantly increased values over healthy white matter tissue.

CONCLUSIONS: R2* and quantitative susceptibility maps can be used to help clinicians distinguish and measure focal hemorrhages, punctate white matter lesions, and healthy white matter tissue.

ABBREVIATIONS: GRE = gradient recalled-echo; PWML = punctate white matter lesion; QSM = quantitative susceptibility mapping

With benefits that come with improved neonatal intensive care, an increasing number of preterm neonates are surviving with reduced cystic periventricular leukomalacia and periventricular hemorrhagic infarction, which can be diagnosed by sonography.^{1,2} However, developmental outcomes following preterm birth remain poor, with 5%–10% having major motor def-

icits and more than half developing cognitive, behavioral, and social difficulties later in life.^{3,4}

Noncystic punctate white matter lesions (PWMLs) are detected by MR imaging in one-third of preterm neonates and are not accurately detected by sonography.^{5–9} Histologic and MR imaging studies suggest that PWMLs have intense macrophage and microglial infiltration and reduced astroglia, which coincide with microscopic necrosis and early gliosis.^{10,11} Whether these multifocal PWMLs in neonatal brain injuries are associated with neurodevelopmental outcomes is still a matter of debate.^{12–15}

The etiology of PWMLs remains unclear. Only sporadic reports exist of neonates presenting with perinatal asphyxia^{16–18} or convulsions¹⁹ accompanied by similar white matter lesions. Cornette et al¹⁵ reported the MR imaging characteristics and neurodevelopmental outcomes of PWMLs in a large cohort of preterm and term neonates and found that these lesions were pre-

Received December 14, 2018; accepted after revision April 29, 2019.

From the Department of Radiology (Y.Z.) and Ministry of Education Key Laboratory of Child Development and Disorders (Y.Z.), Children's Hospital of Chongqing Medical University, Chongqing, P.R. China; Key Laboratory of Pediatrics in Chongqing (Y.Z.), Chongqing, P.R. China; Chongqing International Science and Technology Cooperation Center for Child Development and Disorders (Y.Z.), Chongqing, P.R. China; and Division of Neurology (A.R., A.M.W.), Department of Pediatrics, University of British Columbia MRI Research Centre (A.R., A.M.W., C.K.), and Departments of Radiology, (A.R.) and Physics and Astronomy (C.K.), University of British Columbia, Vancouver, British Columbia, Canada.

Please address correspondence to Alexander Mark Weber, PhD, MSc, UBC MRI Research Centre, University of British Columbia, M10-Purdy Pavilion, 2221 Westbrook Mall, Vancouver, BC V6T 2B5; e-mail: alex.weber@ubc.ca; @rauscherMRI

<http://dx.doi.org/10.3174/ajnr.A6114>

dominantly associated with preterm birth but could also be seen in term infants.

PWMLs were defined as foci of T1- and T2-weighted hypointensity with no evidence of cystic degeneration.^{8,20} Previous MR imaging studies investigating PWMLs have been based on T1-weighted images, which have primarily evaluated the lesions by their number, diameter, and location.^{13,20,21} A grading system on MR imaging was developed to classify white matter abnormalities as normal (no periventricular white matter lesions), minimal (≤ 3 areas of T1-weighted signal abnormalities measuring < 2 mm), moderate (> 3 areas of T1-weighted signal abnormalities or areas measuring < 2 mm but $< 5\%$ of the hemisphere involved), and severe (T1-weighted signal abnormalities involving $> 5\%$ of the hemisphere).^{8,13} The degree of signal intensity of these lesions, however, is underestimated, which, in turn, is likely to result in a misdiagnosis of the degree of injury. On the other hand, it is difficult to distinguish PWMLs from focal hemorrhage on conventional MR imaging because both kinds of lesions show increased signal intensity on T1-weighted images and frequently decreased signal on T2-weighted images.^{22,23} Accurate predictive tools are essential for clinicians to identify and quantify brain injury and provide early interventions to improve clinical outcomes of these neonates.²¹

R2* mapping is a semiquantitative technique derived from multiecho gradient recalled-echo (GRE) MR imaging scans. R2* values are influenced by iron and myelin content and are relatively easy to calculate.²⁴ Quantitative susceptibility mapping (QSM), on the other hand, is a newer technique and can be derived from the same scan as R2* (or from a more common single-echo GRE scan) but which fully quantifies magnetic susceptibility using the phase data of the scan.²⁵ QSM has, until recently, been difficult to calculate, due to the ill-posed inverse field-to-susceptibility problem. In the current study, we acquired multiecho GRE scans in both preterm and term neonates to investigate PWML injuries with R2* and QSM maps. We hypothesized that these GRE-based MR imaging maps would allow us to distinguish PWMLs from hemorrhagic lesions with higher precision than conventional MR imaging scans.

MATERIALS AND METHODS

Patients

Between January 2017 and January 2018, preterm and term neonates with a clinical history of perinatal asphyxia and hypoxic-ischemic encephalopathy who transferred to the Children's Hospital of Chongqing Medical University intensive care nursery were approached for enrollment in a study evaluating the detection of brain injury by MR imaging. The institutional review board of Children's Hospital of Chongqing Medical University approved the study protocol, and informed consent was obtained from the parents. In total, 24 neonates were initially examined. The diagnostic criteria for PWMLs was foci of T1- and T2-weighted hypointensity with no evidence of cystic degeneration.^{8,20} Patients with T1 and T2 abnormalities were identified by 2 pediatric radiologists as part of the routine radiologic assessment, and any discrepancies were resolved through consensus. Eight neonates were found to

have multifocal PWMLs and/or focal hemorrhagic lesions and were included for further study.

MR Imaging Acquisition

Brain MR images were obtained on a 3T system (Achieva; Philips Healthcare, Best, the Netherlands) using an 8-channel sensitivity encoding head coil. Data for R2* mapping and QSM were collected using a 3D GRE sequence with 5 echoes (TR = 30 ms, TE₁ = 4.5 ms, echo spacing = 5.5 ms, $\alpha = 17^\circ$, FOV = $196 \times 154 \times 103$ mm³, acquired voxel size = $0.50 \times 0.75 \times 1.0$ mm³, reconstructed voxel size = $0.5 \times 0.5 \times 0.5$ mm³).²⁶ Other scans included the following: inversion recovery turbo spin-echo T1-weighting (TR/TI = 7000/600 ms, TE = 15 ms, slice thickness = 5 mm, FOV = $160 \times 151 \times 98$ mm³, acquisition matrix = 220×163); and turbo spin-echo T2-weighting (TR = 5000 ms, TE = 100 ms, slice thickness = 5 mm, FOV = $160 \times 149 \times 98$ mm³, acquisition matrix = 332×205). Total acquisition time was 9 minutes 39 seconds.

MR Image Analysis

R2* maps were calculated from the multi-GRE scans by fitting a monoexponential function to the magnitude signal decay in each voxel. QSM images of all 5 echoes were postprocessed from the phase data. Phase unwrapping was achieved using a 3D Laplacian algorithm,²⁷ while the background field was removed using the variable-kernel sophisticated harmonic artifact reduction for phase method.²⁸ Last, a Gaussian filter ($\sigma = 0.5$) was applied to the normalized field maps to smooth out high-frequency errors originating from the reconstruction steps before the inversion. A 2-step dipole inversion algorithm²⁹ was used to solve the dipole inversion problem. Finally, QSM images were then averaged across the third, fourth, and fifth echoes.

Authors Y.Z. and A.R. drew the ROIs independently. Neonates with scans with high motion or image artifacts were excluded. 3D ROIs encompassing PWMLs and focal hemorrhagic lesions were defined manually on consecutive slices of the R2* maps. Three ROIs of each subject were defined within the corpus callosum as normal white matter. For each ROI, the R2* and magnetic susceptibility values were measured.

Statistical Analysis

Statistical analysis was performed using R statistical and computing software (<http://www.r-project.org>). To assess interrater reliability, we calculated a 1-way intraclass correlation coefficient from the full set of R2* and QSM values obtained from the 2 different observers' ROIs. Due to the small sample size, a non-parametric Kruskal-Wallis rank sum test was used to test differences of R2* and magnetic susceptibility values among the different tissue types. Post hoc Dunn tests were performed with Holm-Bonferroni correction for multiple comparisons to test differences among the different tissue types (Tables 1 and 2). The Hedge g was used to estimate effect size.

RESULTS

In total, 8 subjects were found to have multifocal PWMLs and/or focal hemorrhagic lesions on R2* maps, with 1 patient with large

MR imaging artifacts being excluded. This resulted in 7 subjects being used (mean gestational age at birth, 33 ± 4.28 weeks; mean gestational age at scanning, 38 ± 2 weeks). Of these 7 subjects, 5 were preterm (Table 3).

In all, 18 PWMLs, 9 focal hemorrhagic lesions, and 21 normal white matter ROIs (3 ROIs within the corpus callosum of each subject) were identified in the 7 subjects we examined (Table 3 and Fig 1). PWMLs in preterm infants are usually linearly organized along the periventricular white matter. The PWMLs in term infants and focal hemorrhagic lesions are relatively isolated in the white matter.

The interclass correlation coefficient for the values obtained from the 2 observers' ROIs was calculated to be 0.98, which is defined as excellent by Koo and Li.³⁰

The $R2^*$ and magnetic susceptibility values for the 3 tissue types for each subject are shown in Fig 2. $R2^*$ and magnetic susceptibility boxplots are shown in Fig 3. The means and SDs of $R2^*$ and magnetic susceptibility values of the ROIs within the corpus callosum, PWMLs, and focal hemorrhagic lesions are listed in Table 4. The $R2^*$ and magnetic susceptibility values were found to be significantly different ($P < .05$), with a large Hedge g , among all 3 regions.

DISCUSSION

Paramagnetic hemorrhagic products substantially increase $R2^*$ relaxation rates and magnetic susceptibility.^{31,32} In our study, we have shown that $R2^*$ and magnetic susceptibility values of focal hemorrhagic lesions were significantly increased compared with PWMLs. Due to the magnetic susceptibility effect, signal increases indicating hemorrhage on $R2^*$

maps appear to be larger compared with the actual hyperintense signal area on T1-weighted images. In follow-up studies, hemorrhagic lesions can be absorbed and no longer seen on conventional scans, whereas PWMLs, which may represent early gliosis and evolve into early glial scars, can still be present.²² In a previous study, some PWMLs on T1-weighted scans of preterm neonates were absent or decreased near term-equivalent age, whereas others were worse on follow-up scans.²³ Thus, changes in $R2^*$ and magnetic susceptibility may provide a biomarker of PWML progression.

Previous MR imaging studies have been based on T1-weighted images evaluating PWMLs by features such as the number, diameter, and location of lesions.^{13,20,21} The signal intensity of these lesions, however, is likely underestimated¹³⁻¹⁵; this underestimation may result in a misdiagnosis of injury. For example, while Jeon et al¹² found that punctate lesions were significant predictors of cerebral palsy and Miller et al¹³ found that punctate lesions predicted a higher risk of neurodevelopmental disabilities, Dyet et al¹⁴ found that there were no significant differences in developmental outcomes between infants with and without PWMLs. Furthermore, Cornette et al¹⁵ found that isolated punctate lesions might imply a good prognosis because most subjects had a normal neurodevelopmental outcome at 29.5 months of age. It is difficult to distinguish PWMLs from focal hemorrhagic lesions on conventional MR imaging because both kinds of lesions show increased signal intensity on T1-weighted images and frequently decreased signal on T2-weighted images.^{22,23}

From the results we obtained, $R2^*$ and magnetic susceptibility values were able to easily distinguish healthy WM, PWMLs, and focal hemorrhagic lesions from each other. The $R2^*$ and magnetic susceptibility values of the PWMLs ranged from 9.76 to 17.06 Hz and from 0.002 to 0.035 ppm, respectively, which may be caused by the different disease stage and injury degree. The $R2^*$ and susceptibility values of the focal hemorrhagic lesions showed an even greater range, from 30.42 to 65.94 Hz and from 0.085 to 0.209 ppm, respectively. A large sample size and follow-up of the neonates is in progress, and it will be of interest to see whether there is a difference in outcome in those neonates with different $R2^*$ and magnetic susceptibility values of PWMLs.

While both $R2^*$ and QSM show great promise in measuring and differentiating PWMLs and focal hemorrhagic lesions, methodologic pros and cons should be weighed and discussed. $R2^*$ has historically been easier to postprocess because it requires simpler and fewer steps than QSM. Recently, however, QSM is becoming more mainstream, with wide dissemination possibly becoming feasible in the very near future.³³ $R2^*$, unlike QSM, may have

confounding factors such as fat, fibrosis, and edema³³ and saturation and blooming artifacts. For instance, QSM, compared with $R2^*$, has been shown to be more sensitive in identifying increased nigral iron in patients with Parkinson disease compared with healthy controls,³⁴ to have a superior contrast-to-noise ratio in locating and identifying the subthalamic nuclei,³⁵ and to be better at determining iron concentration of

Table 1: $R2^*$ —Dunn Kruskal-Wallis multiple comparisons^a

Comparison	Z	P.unadj	P.adj
CC FH	-5.88	4.05e-09	1.21e-08
CC PWML	-4.24	2.19e-05	4.38e-05
FH PWML	2.40	1.64e-02	1.64e-02

Note:—P.unadj indicates unadjusted P values; P.adj, adjusted P values; CC, corpus callosum; FH, focal hemorrhagic lesion.

^a P values were adjusted using the Bonferroni-Holm correction for multiple comparisons.

Table 2: QSM—Dunn Kruskal-Wallis multiple comparisons^a

Comparison	Z	P.unadj	P.adj
CC FH	-5.70	1.19e-08	3.58e-08
CC PWML	-3.75	1.75e-04	3.50e-04
FH PWML	2.61	9.04e-03	9.04e-03

Note:—P.unadj indicates unadjusted P values; P.adj, adjusted P values; CC, corpus callosum; FH, focal hemorrhagic lesion.

^a P values were adjusted using the Bonferroni-Holm correction for multiple comparisons.

Table 3: Clinical data and MR imaging findings in the study population

No.	GA (Birth) (wk)	BW (g)	Apgar	Sex	Scan Age (wk)	PWML	FH	IVH
1	39	3750	7	Male	41	2	2	Yes
2	38	3645	7	Male	40	4	2	Yes
3	31	1508	4	Female	37	8	0	No
4	28	1210	6	Female	37	2	1	Yes
5	29	1100	8	Female	35	2	0	No
6	35	2770	9	Male	38	0	2	No
7	34	1425	7	Female	38	0	2	No

Note:—GA indicates gestational age; BW, birth weight; Apgar, Apgar score (5 minutes); IVH, presence of intraventricular hemorrhage; FH, focal hemorrhagic lesion.

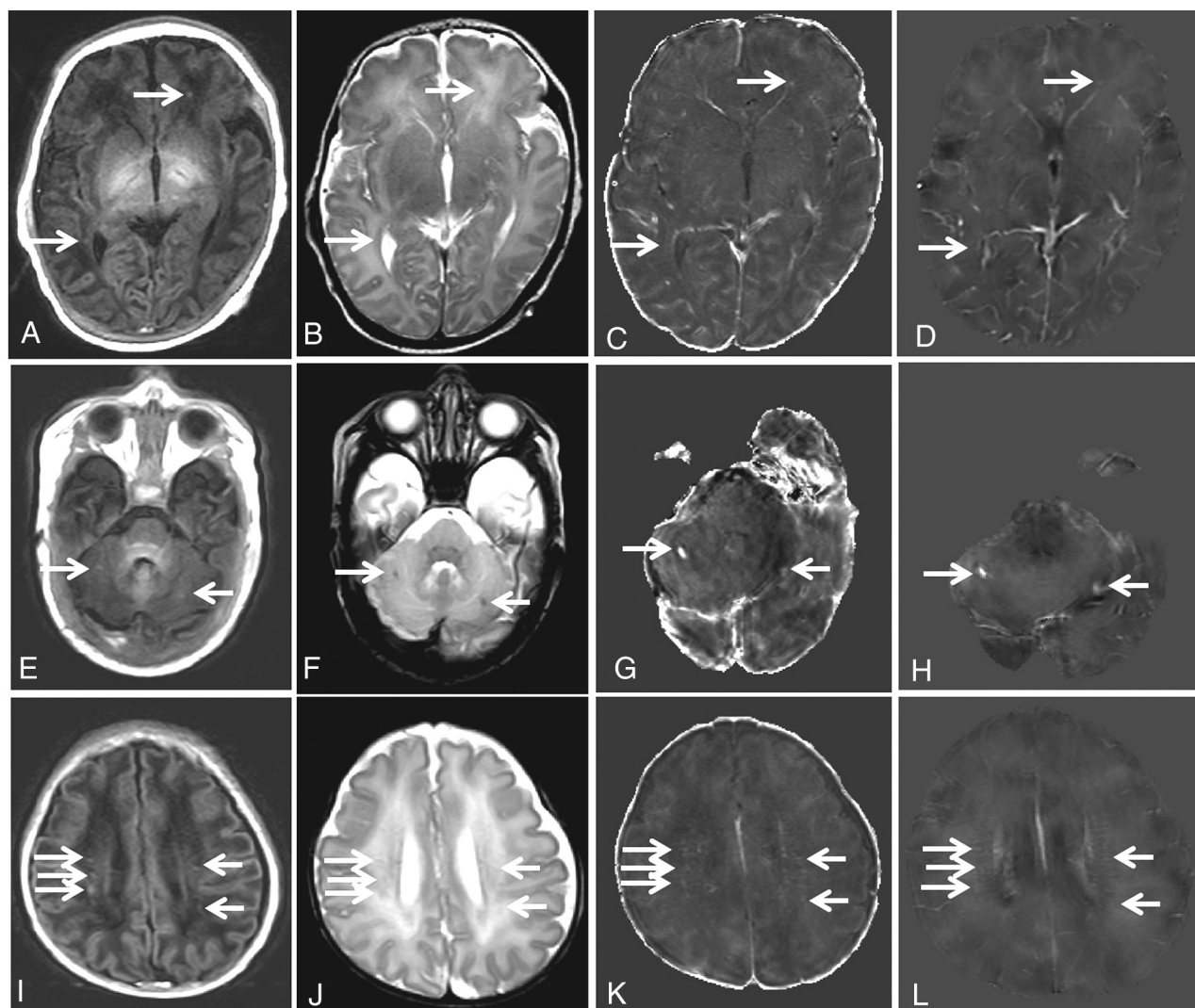

FIG 1. A–D, Punctate white matter lesions in a term neonate born at 38 weeks' gestational age, scanned at 40 weeks' gestational age (corresponding to case 2 in Table 3). A, T1-weighted axial image shows isolated high-intensity spots (arrows) corresponding to punctate white matter lesions in the white matter of the left frontal lobe and right posterior periventricular white matter. B, Corresponding T2-weighted axial image. Low-intensity spots (arrows) correspond to punctate lesions. C, R2* shows high signal in the punctate white matter lesions (arrows). D, QSM shows high signal at the punctate white matter lesions (arrows). E–H, Focal hemorrhagic lesions in a preterm neonate born at 35 weeks' gestational age, scanned at 38 weeks' gestational age (corresponding to case 6 in Table 3). E, T1-weighted axial image shows isolated high-intensity spots (arrows) corresponding to focal hemorrhagic lesions in the bilateral cerebellar hemispheres. F, Corresponding T2-weighted axial image. Low-intensity spots (arrows) correspond to focal hemorrhagic lesions. G and H, R2* and QSM, respectively, show very high signal at the focal hemorrhagic lesions (arrows), indicative of paramagnetic hemorrhagic products. I–L, Punctate white matter lesions in a preterm neonate born at 31 weeks' gestational age, scanned at 37 weeks' gestational age (corresponding to case 3 in Table 3). T1-weighted axial image (I), T2-weighted axial image (J), R2* (K), and QSM (L) through the body of the lateral ventricles show more punctate white matter lesions than the above term neonates in the 2 hemispheres (arrows). Lesions are linearly organized in the periventricular white matter.

various tissues, such as the liver, heart, and brain.^{33,36} On the other hand, our data suggest that R2* best distinguishes healthy white matter and PWMLs (see subject 7 in Fig 2 and the boxplots in Fig 3).

While QSM studies have often used well-characterized tissue as a reference to scale susceptibility values, such as CSF in the ventricles, recent studies have reported insignificant differences between raw and reference-normalized QSM.³⁷ To avoid making basic assumptions inherent in normalization, we decided to report raw values here.

Histologic and MR imaging studies suggest that PWMLs result in intense macrophage and microglial infiltration and reduced astroglia, which coincide with microscopic necrosis and early gliosis.^{10,11}

What components in these lesions lead to faster T2* signal decay and increased magnetic susceptibility? Is there an increase in iron content within PWMLs?³⁸ More histopathologic studies would be welcome. While iron can also be expected to be present in macrophages as hemosiderin deposits in the PWMLs, the lesions classified as focal hemorrhage might, as well, arise from a PWML, which has been hemorrhagically transformed. Of course, many focal hemorrhagic lesions are expected to be excluded from being falsely identified as PWMLs, but there might be an unknown proportion of actual PWMLs that have transformed hemorrhagically and are excluded from being further analyzed as PWMLs though they might be relevant according to disease outcome.

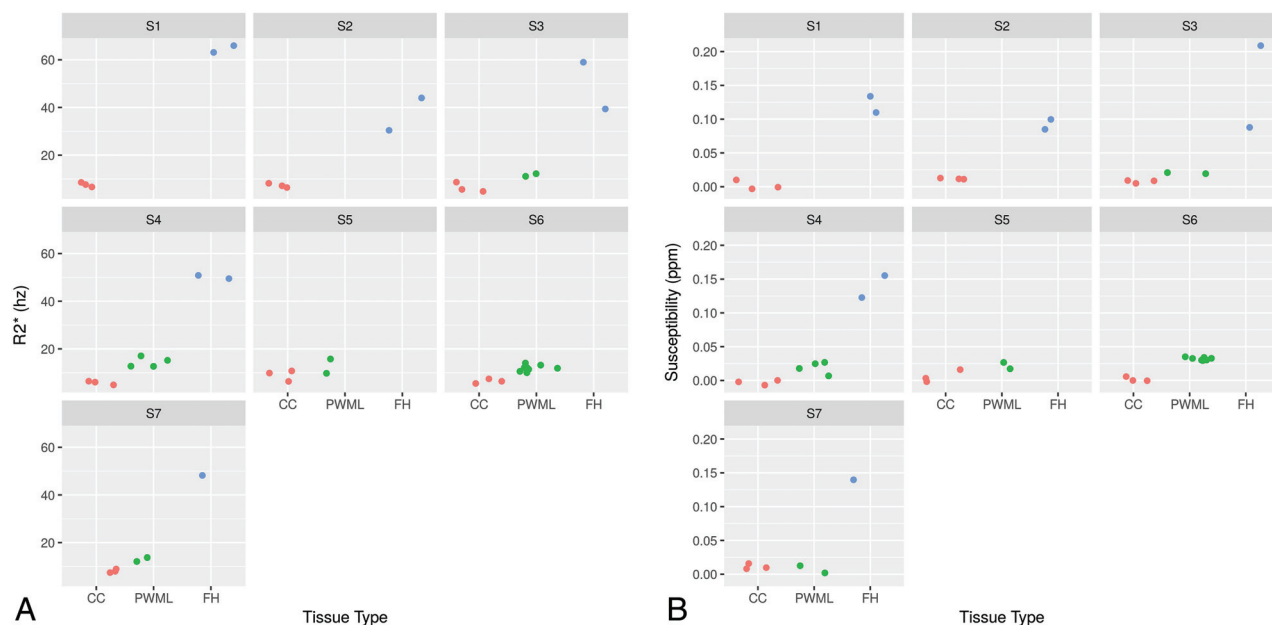

FIG 2. The $R2^*$ (A) and susceptibility (B) values for the 3 tissue/lesion types for each subject (S1–S7).

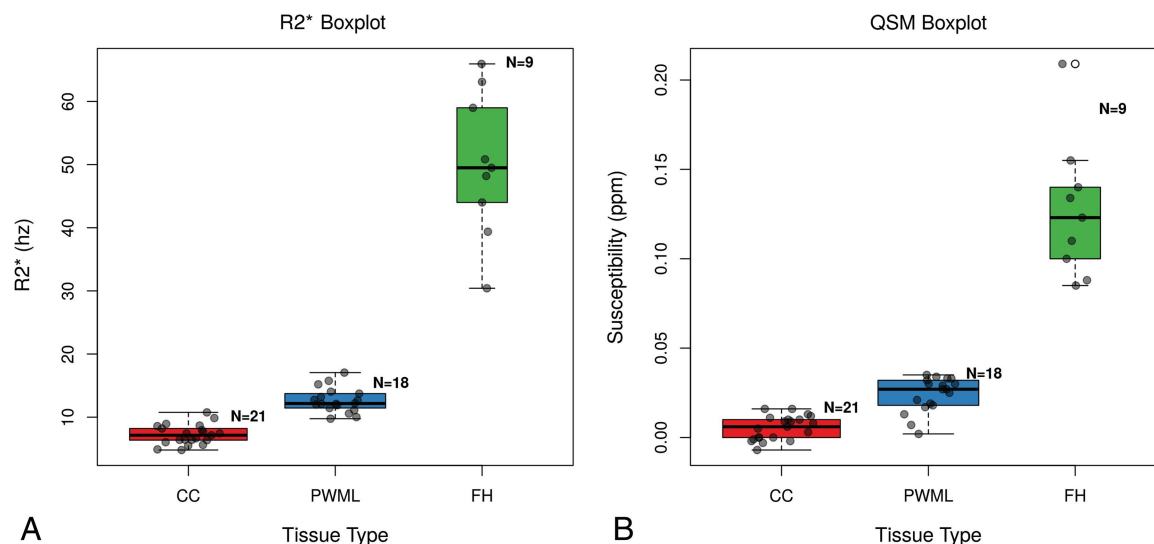

FIG 3. Boxplots of $R2^*$ (A) and susceptibility (B) values for the 3 tissue/lesion types.

Table 4: The mean and SD of $R2^*$ and susceptibility in 3 groups

ROIs	CC	PWMLs	FH
$R2^*$ (Hz)	7.23 ± 1.57	12.65 ± 1.94	50.04 ± 11.42
Susceptibility (ppm)	0.0054 ± 0.0067	0.024 ± 0.010	0.127 ± 0.039

Note:—CC indicates corpus callosum; FH, focal hemorrhagic lesion.

CONCLUSIONS

$R2^*$ relaxation and QSM can be used to distinguish PWMLs from focal hemorrhagic lesions and may be used as quantitative predictive tools to evaluate the correlation between PWMLs and neurodevelopmental outcomes in future studies.

REFERENCES

- Horbar JD, Badger GJ, Carpenter JH, et al; Members of the Vermont Oxford Network. Trends in mortality and morbidity for very low birth weight infants, 1991–1999. *Pediatrics* 2002;110(1 Pt 1):143–51 [CrossRef Medline](#)
- van den Hout BM, de Vries LS, Meiners LC, et al. Visual perceptual impairment in children at 5 years of age with perinatal haemorrhagic or ischaemic brain damage in relation to cerebral magnetic resonance imaging. *Brain Dev* 2004;26:251–61 [CrossRef Medline](#)
- Grunau RE, Whitfield MF, Davis C. Pattern of learning disabilities in children with extremely low birth weight and broadly average intelligence. *Arch Pediatr Adolesc Med* 2002;156:615–20 [CrossRef Medline](#)
- Hamrick SE, Miller SP, Leonard C, et al. Trends in severe brain injury and neurodevelopmental outcome in premature newborn infants: the role of cystic periventricular leukomalacia. *J Pediatr* 2004;145:593–99 [CrossRef Medline](#)
- Maalouf EF, Duggan PJ, Counsell SJ, et al. Comparison of findings on cranial ultrasound and magnetic resonance imaging in preterm infants. *Pediatrics* 2001;107:719–27 [CrossRef Medline](#)
- Inder TE, Anderson NJ, Spencer C, et al. White matter injury in the premature infant: a comparison between serial cranial sonographic and MR findings at term. *AJNR Am J Neuroradiol* 2003;24:805–09 [Medline](#)

7. Inder TE, Wells SJ, Mogridge NB, et al. Defining the nature of the cerebral abnormalities in the premature infant: a qualitative magnetic resonance imaging study. *J Pediatr* 2003;143:171–79 CrossRef Medline
8. Miller SP, Cuzzio CC, Goldstein RB, et al. Comparing the diagnosis of white matter injury in premature newborns with serial MR imaging and transfontanel ultrasonography findings. *AJNR Am J Neuroradiol* 2003;24:1661–69 Medline
9. Debillon T, N'Guyen S, Muet A, et al. Limitations of ultrasonography for diagnosing white matter damage in preterm infants. *Arch Dis Child Fetal Neonatal Ed* 2003;88:F275–79 CrossRef Medline
10. Schouman-Claeys E, Henry-Feugas MC, Roset F, et al. Periventricular leukomalacia: correlation between MR imaging and autopsy findings during the first 2 months of life. *Radiology* 1993;189:59–64 CrossRef Medline
11. Riddle A, Dean J, Buser JR, et al. Histopathological correlates of magnetic resonance imaging-defined chronic perinatal white matter injury. *Ann Neurol* 2011;70:493–507 CrossRef Medline
12. Jeon TY, Kim JH, Yoo SY, et al. Neurodevelopmental outcomes in preterm infants: comparison of infants with and without diffuse excessive high signal intensity on MR images at near-term-equivalent age. *Radiology* 2012;263:518–26 CrossRef Medline
13. Miller SP, Ferriero DM, Leonard C, et al. Early brain injury in premature newborns detected with magnetic resonance imaging is associated with adverse early neurodevelopmental outcome. *J Pediatr* 2005;147:609–16 CrossRef Medline
14. Dyet LE, Kennea N, Counsell SJ, et al. Natural history of brain lesions in extremely preterm infants studied with serial magnetic resonance imaging from birth and neurodevelopmental assessment. *Pediatrics* 2006;118:536–48 CrossRef Medline
15. Cornette LG, Tanner SF, Ramenghi LA, et al. Magnetic resonance imaging of the infant brain: anatomical characteristics and clinical significance of punctate lesions. *Arch Dis Child Fetal Neonatal Ed* 2002;86:F171–77 CrossRef Medline
16. Keeney SE, Adcock EW, McArdle CB. Prospective observations of 100 high-risk neonates by high-field (1.5 Tesla) magnetic resonance imaging of the central nervous system, II: lesions associated with hypoxic-ischemic encephalopathy. *Pediatrics* 1991;87:431–38 Medline
17. Baenziger O, Martin E, Steinlin M, et al. Early pattern recognition in severe perinatal asphyxia: a prospective MRI study. *Neuroradiology* 1993;35:437–42 CrossRef Medline
18. Battin MR, Maalouf EF, Counsell SJ, et al. Magnetic resonance imaging of the brain in very preterm infants: visualization of the germinal matrix, early myelination, and cortical folding. *Pediatrics* 1998;101:957–62 CrossRef Medline
19. Mercuri E, Rutherford M, Cowan F, et al. Early prognostic indicators of outcome in infants with neonatal cerebral infarction: a clinical, electroencephalogram, and magnetic resonance imaging study. *Pediatrics* 1999;103:39–46 CrossRef Medline
20. Ramenghi LA, Fumagalli M, Righini A, et al. Magnetic resonance imaging assessment of brain maturation in preterm neonates with punctate white matter lesions. *Neuroradiology* 2007;49:161–67 CrossRef Medline
21. Cheng I, Miller SP, Duerden EG, et al. Stochastic process for white matter injury detection in preterm neonates. *Neuroimage Clin* 2015;7:622–30 CrossRef Medline
22. Niwa T, de Vries LS, Benders MJ, et al. Punctate white matter lesions in infants: new insights using susceptibility-weighted imaging. *Neuroradiology* 2011;53:669–79 CrossRef Medline
23. Gano D, Andersen SK, Partridge JC, et al. Diminished white matter injury over time in a cohort of premature newborns. *J Pediatr* 2015;166:39–43 CrossRef Medline
24. Yablonskiy DA, Haacke EM. Theory of NMR signal behavior in magnetically inhomogeneous tissues: the static dephasing regime. *Magn Reson Med* 1994;32:749–63 CrossRef Medline
25. Deistung A, Schweser F, Reichenbach JR. Overview of quantitative susceptibility mapping. *NMR Biomed* 2017;30 CrossRef Medline
26. Denk C, Rauscher A. Susceptibility weighted imaging with multiple echoes. *J Magn Reson Imaging* 2010;31:185–91 CrossRef Medline
27. Schofield MA, Zhu Y. Fast phase unwrapping algorithm for interferometric applications. *Opt Lett* 2003;28:1194–96 CrossRef Medline
28. Li W, Wu B, Liu C. Quantitative susceptibility mapping of human brain reflects spatial variation in tissue composition. *Neuroimage* 2011;55:1645–56 CrossRef Medline
29. Kames C, Wiggermann V, Rauscher A. Rapid two-step dipole inversion for susceptibility mapping with sparsity priors. *Neuroimage* 2018;167:276–83 CrossRef Medline
30. Koo TK, Li MY. A guideline of selecting and reporting intraclass correlation coefficients for reliability research. *J Chiropr Med* 2016;15:155–63 CrossRef Medline
31. Mori N, Miki Y, Kikuta K, et al. Microbleeds in moyamoya disease: susceptibility-weighted imaging versus T2*-weighted imaging at 3 Tesla. *Invest Radiol* 2008;43:574–79 CrossRef Medline
32. Nandigam RN, Viswanathan A, Delgado P, et al. MR imaging detection of cerebral microbleeds: effect of susceptibility-weighted imaging, section thickness, and field strength. *AJNR Am J Neuroradiol* 2009;30:338–43 CrossRef Medline
33. Wang Y, Spincemille P, Liu Z, et al. Clinical quantitative susceptibility mapping (QSM): biometal imaging and its emerging roles in patient care. *J Magn Reson Imaging* 2017;46:951–71 CrossRef Medline
34. Barbosa JH, Santos AC, Tumas V, et al. Quantifying brain iron deposition in patients with Parkinson's disease using quantitative susceptibility mapping, R2 and R2*. *Magn Reson Imaging* 2015;33:559–65 CrossRef Medline
35. Liu T, Eskreis-Winkler S, Schweitzer AD, et al. Improved subthalamic nucleus depiction with quantitative susceptibility mapping. *Radiology* 2013;269:216–23 CrossRef Medline
36. Sharma SD, Fischer R, Schoennagel BP, et al. MRI-based quantitative susceptibility mapping (QSM) and R2* mapping of liver iron overload: comparison with SQUID-based biomagnetic liver susceptometry. *Magn Reson Med* 2017;78:264–70 CrossRef Medline
37. Acosta-Cabronero J, Betts MJ, Cardenas-Blanco A, et al. In vivo MRI mapping of brain iron deposition across the adult lifespan. *J Neurosci* 2016;36:364–74 CrossRef Medline
38. Meguro R, Asano Y, Odagiri S, et al. Cellular and subcellular localizations of nonheme ferric and ferrous iron in the rat brain: a light and electron microscopic study by the perfusion-Perls and -Turnbull methods. *Arch Histol Cytol* 2008;71:205–22 CrossRef Medline