



Get Clarity On Generics

Cost-Effective CT & MRI Contrast Agents

**FRESENIUS
KABI**

[WATCH VIDEO](#)

AJNR

This information is current as
of August 13, 2025.

Quantitative T1 ρ MRI of the Head and Neck Discriminates Carcinoma and Benign Hyperplasia in the Nasopharynx

Q.Y.H. Ai, W. Chen, T.Y. So, W.K.J. Lam, B. Jiang, D.M.C. Poon, S. Qamar, F.K.F. Mo, T. Blu, Q. Chan, B.B.Y. Ma, E.P. Hui, K.C.A. Chan and A.D. King

AJNR Am J Neuroradiol published online 29 October 2020
<http://www.ajnr.org/content/early/2020/10/29/ajnr.A6828>

Quantitative T1 ρ MRI of the Head and Neck Discriminates Carcinoma and Benign Hyperplasia in the Nasopharynx

Q.Y.H. Ai, W. Chen, T.Y. So, W.K.J. Lam, B. Jiang, D.M.C. Poon, S. Qamar, F.K.F. Mo, T. Blu, Q. Chan, B.B.Y. Ma, E.P. Hui, K.C.A. Chan, and A.D. King



ABSTRACT

BACKGROUND AND PURPOSE: T1 ρ imaging is a new quantitative MR imaging pulse sequence with the potential to discriminate between malignant and benign tissue. In this study, we evaluated the capability of T1 ρ imaging to characterize tissue by applying T1 ρ imaging to malignant and benign tissue in the nasopharynx and to normal tissue in the head and neck.

MATERIALS AND METHODS: Participants with undifferentiated nasopharyngeal carcinoma and benign hyperplasia of the nasopharynx prospectively underwent T1 ρ imaging. T1 ρ measurements obtained from the histogram analysis for nasopharyngeal carcinoma in 43 participants were compared with those for benign hyperplasia and for normal tissue (brain, muscle, and parotid glands) in 41 participants using the Mann-Whitney *U* test. The area under the curve of significant T1 ρ measurements was calculated and compared using receiver operating characteristic analysis and the Delong test, respectively. A *P* < .05 indicated statistical significance.

RESULTS: There were significant differences in T1 ρ measurements between nasopharyngeal carcinoma and benign hyperplasia and between nasopharyngeal carcinoma and normal tissue (all, *P* < .05). Compared with benign hyperplasia, nasopharyngeal carcinoma showed a lower T1 ρ mean (62.14 versus 65.45 $\times$ ms), SD (12.60 versus 17.73 $\times$ ms), and skewness (0.61 versus 0.76) (all *P* < .05), but no difference in kurtosis (*P* = .18). The T1 ρ SD showed the highest area under the curve of 0.95 compared with the T1 ρ mean (area under the curve = 0.72) and T1 ρ skewness (area under the curve = 0.72) for discriminating nasopharyngeal carcinoma and benign hyperplasia (all, *P* < .05).

CONCLUSIONS: Quantitative T1 ρ imaging has the potential to discriminate malignant from benign and normal tissue in the head and neck.

ABBREVIATIONS: AHP = adiabatic half passage; AUC = area under the curve; NPC = nasopharyngeal carcinoma; rAHP = reverse adiabatic half passage; TSL = time of spin-lock; PSNR = peak signal-to-noise ratio

The spin-lattice relaxation time in the rotating frame known as T1 ρ is sensitive to biologic processes associated with alterations in the macromolecular content of tissue. Quantitative T1 ρ imaging has been used to study normal tissue and nonmalignant diseases in cartilage, discs, and ligaments,¹⁻³ brain,⁴⁻⁷ liver,^{8,9} heart,¹⁰ muscles,¹¹ and parotid glands.¹¹⁻¹³ However, T1 ρ imaging also has the potential to characterize benign and malignant processes, but only a few studies have preliminarily evaluated T1 ρ for human cancer

imaging. These studies showed differences of T1 ρ values between high- and low-grade gliomas¹⁴ and between benign and malignant tissue in the brain,^{15,16} breast,¹⁷ and prostate.¹⁸

We are interested in quantitative MR imaging sequences that can be used to discriminate nasopharyngeal carcinoma (NPC) from benign hyperplasia in the nasopharynx because these entities may overlap on anatomic MR imaging sequences.^{19,20} Our hypothesis is that the T1 ρ value of malignancy is different from that of benign tissue and can be used to discriminate these 2 entities. In this preliminary study, we also applied T1 ρ imaging to a

Received January 16, 2020; accepted after revision August 7.

From the Department of Imaging and Interventional Radiology (Q.Y.H.A., W.C., T.Y.S., B.J., S.Q., A.D.K.), Li Ka Shing Institute of Health Sciences (W.K.J.L., D.M.C.P., B.B.Y.M., E.P.H., K.C.A.C.), Department of Clinical Oncology (D.M.C.P., F.K.F.M., B.B.Y.M., E.P.H.), State Key Laboratory in Oncology in South China, Sir Y.K. Pao Centre for Cancer, The Chinese University of Hong Kong, Prince of Wales Hospital, Hong Kong, SAR; State Key Laboratory of Translational Oncology (W.K.J.L., D.M.C.P., F.K.F.M., B.B.Y.M., E.P.H., K.C.A.C.) and Department of Electrical Engineering (T.B.), The Chinese University of Hong Kong, Hong Kong, SAR; Department of Chemical Pathology (W.K.J.L., K.C.A.C.), State Key Laboratory in Oncology in South China, Li Ka Shing Institute of Health Sciences, The Chinese University of Hong Kong, Shatin, New Territories, Hong Kong, SAR; and Philips Healthcare (Q.C.), Hong Kong, SAR.

Paper previously presented, in part, at: European Society Head and Neck Society Refresh, October 3–5, 2019; Sicily, Italy.

Please address correspondence to Weitian Chen, PhD, Department of Imaging and Interventional Radiology, Faculty of Medicine, The Chinese University of Hong Kong, Prince of Wales Hospital, 30-32 Ngan Shing St, Shatin, New Territories, Hong Kong, SAR; e-mail: wtchen@cuhk.edu.hk

Indicates article with supplemental on-line tables.

<http://dx.doi.org/10.3174/ajnr.A6828>

range of normal tissue in the head and neck (brain, pterygoid muscle, and parotid gland) to compare the $T1\rho$ values of normal tissue with those of NPC.

MATERIALS AND METHODS

Participants

This prospective study was performed with local institutional board approval. Written informed consent was obtained from ethnically Chinese participants who underwent MR imaging between September 2018 and August 2019 in the Prince of Wales Hospital, Hong Kong, SAR.

Participants with NPC had newly diagnosed biopsy-proved undifferentiated carcinoma and a primary tumor of >5 mm. The primary tumor was staged according to the 8th edition of the *AJCC Cancer Staging Manual*.²¹ Participants with benign hyperplasia had been referred for MR imaging for suspected NPC because of persistently raised plasma Epstein-Barr virus DNA and benign hyperplasia of >5 mm on MR imaging without evidence of NPC on MR imaging, endoscopic examination, and clinical follow-up at a minimum of 6 months.

MR Imaging Acquisition

MR imaging was performed with an Achieva TX 3T scanner (Philips Healthcare). $T1\rho$ imaging was performed using an adiabatic continuous wave constant amplitude spin-lock approach,²² followed by a single-shot turbo spin-echo acquisition. Fat signal was suppressed using spectral attenuated inversion recovery. The spin-lock radiofrequency pulse cluster consisted of a constant amplitude spin-lock radiofrequency pulse sandwiched by an adiabatic half passage (AHP) and a reverse adiabatic half passage (rAHP). Hyperbolic secant pulses were used as the AHP and rAHP with the B_1 amplitude of the AHP and rAHP set equal to that of the spin-lock radiofrequency pulse.^{22,23} Details of the pulse sequence are reported previously,²⁴ but in summary, the imaging parameters were the following: TR/TE, 2500/15 ms; FOV, 230×216 mm; resolution, 1.2×1.2 mm; section thickness, 4 mm; number of slices, 9; sensitivity encoding factor, 2; AHP and rAHP duration, 25 ms; maximum amplitude of frequency waveform modulation of the AHP and rAHP, 400 Hz; coefficient factor β for AHP and rAHP, 4; frequency of spin-lock, 400 Hz; and time of spin-lock (TSL), 0, 10, 30, 55, and 90 ms. The total $T1\rho$ imaging scan time was 1 minute 50 seconds.

Anatomic MR imaging consisted of a minimum of the following: 1) an axial fat-suppressed T2-weighted turbo spin-echo sequence (TR/TE, 4000/80 ms; FOV, 230×230 mm; section thickness, 4 mm; echo-train length, 15–17; sensitivity encoding factor, 1; number of signals acquired, 2); and 2) an axial T1-weighted turbo spin-echo sequence (TR/TE, 500/10 ms; FOV, 230×230 mm; section thickness, 4 mm; echo-train length, 4; sensitivity encoding factor, 1; number of signals acquired, 2). The patients with NPC were also scanned using a T1-weighted turbo spin-echo sequence following a bolus injection of 0.1 mmol of gadoteric acid (Dotarem; Guerbet) per kilogram of body weight.

Imaging Analysis

$T1\rho$ images were reconstructed at a matrix size of 288×288 . These images were used for $T1\rho$ quantification using an in-house Matlab (MathWorks) program. The images were smoothed by a

sliding 2×2 window throughout the image before quantification. At each pixel, the image intensity was fitted to the relaxation model $y = A \times \exp\left(-\frac{TSL}{T1\rho}\right) + B$ to calculate the $T1\rho$ value, where A and B are 2 unknown constants. We used a variant of the dichotomy method²⁵ to fit the data to this relaxation model to quantify $T1\rho$ values. For on-resonance spin-lock, the B term is positive. This condition was incorporated into the fitting algorithm to improve fitting accuracy. The peak signal-to-noise ratio (PSNR) was calculated to evaluate the goodness of fit. The definition of PSNR is

$$\text{PSNR} = 10 \times \log_{10} \left(\frac{N \times \max_i (y_i - \bar{y})^2}{\sum_{i=1}^N (y_i - \hat{y}_i)^2} \right),$$

where y_i , $\bar{y}$, N , and $\hat{y}_i$ are the raw data, their mean, their number, and their fitted values, respectively. Criteria were set to exclude pixels with obvious errors or possible unreliable fitting results. A pixel was excluded from final analysis if it had a PSNR of < 30 or an extreme $T1\rho$ value (< 15 ms or > 200 ms).

The walls and/or adenoid of benign hyperplasia (Fig 1A) and the primary NPC (Fig 1B) were contoured manually, excluding obvious necrotic, cystic, or hemorrhagic areas, with reference to the corresponding anatomic images (Fig 1C, -D). The normal brain (cerebellum), muscle (lateral pterygoid muscle), and parotid gland were also manually contoured in 41 participants with benign hyperplasia. Contouring was performed by a researcher with 5 years' experience in MR imaging of NPC and repeated after an interval of 2 weeks (observer 1) and by a diagnostic radiologist with 1-year postfellowship experience in head and neck imaging (observer 2). The mean, SD, skewness, and kurtosis were calculated from the histogram of the $T1\rho$ map (Fig 1E, -F).

Statistical Analysis

$T1\rho$ measurements of NPC were compared with those of benign hyperplasia in the nasopharynx and with those of normal tissue using the Mann-Whitney U test. Subgroup analysis was performed to assess the differences in $T1\rho$ measurements between stage T1 NPC and stage T2–4 NPC using the Mann-Whitney U test. Receiver operating characteristic curve analysis and area under the curve (AUC) calculations of statistically significant $T1\rho$ measurements were used to identify the optimal thresholds for discriminating NPC and benign hyperplasia by maximizing the sensitivity plus specificity; the statistically significant of these optimal thresholds was re-evaluated with the χ^2 test. The sensitivity, specificity, positive predictive value, negative predictive value, and accuracy of the optimal thresholds were calculated, and the AUCs were compared using the DeLong test.²⁶ Differences in the $T1\rho$ measurements of normal brain and muscle and the parotid gland were compared using the analysis of variance test, and for statistically significant differences, the Fisher least significant difference test was then used for post hoc multiple comparisons. These analyses used the average values of the measurements obtained from the 2 observers.

Intraclass correlation coefficients with 95% confidence intervals were calculated to assess the intra- and interobserver agreement for $T1\rho$ measurements. Intraclass correlation coefficients of ≤ 0.20 , 0.21–0.40, 0.41–0.60, 0.61–0.80, and 0.81–1.00 indicated slight, fair, moderate, substantial, and almost perfect agreement, respectively.²⁷ All of the statistical tests were 2-sided, and a P value

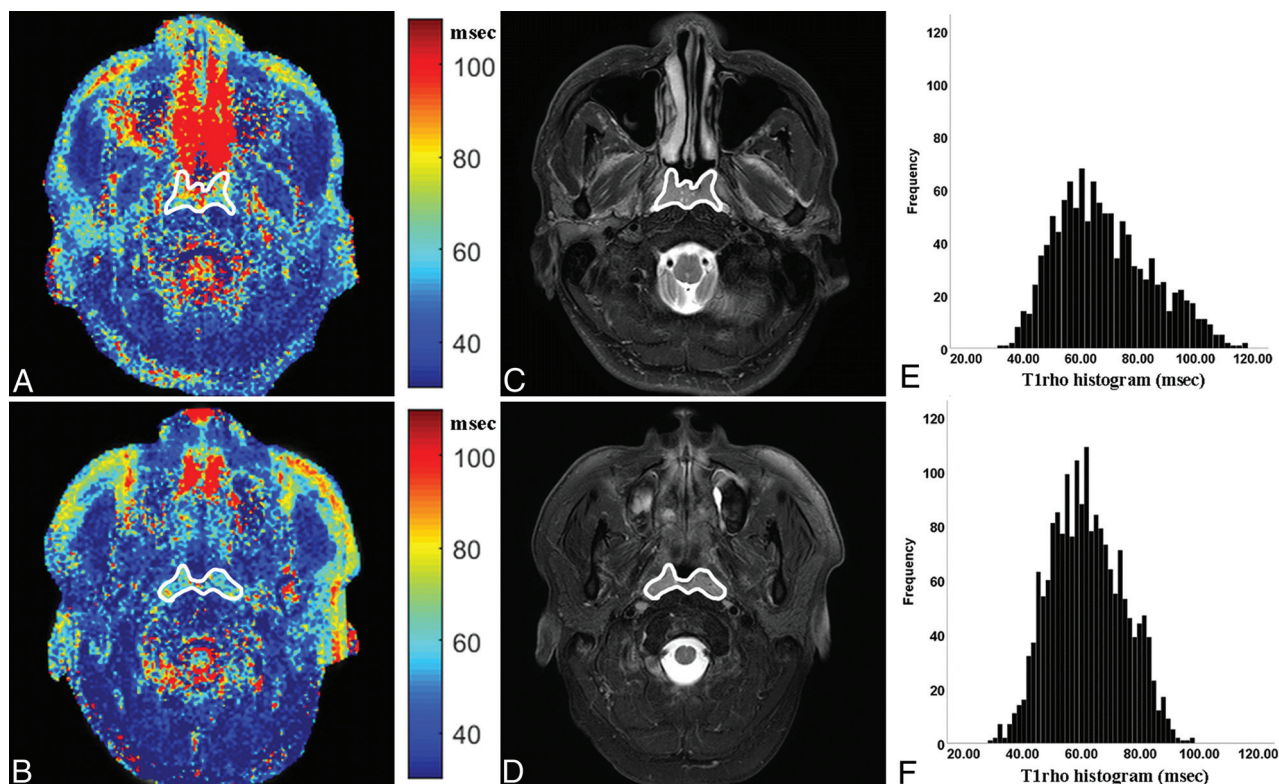

FIG 1. The T1rho maps (A and B) and histograms (C and D) of a participant with benign hyperplasia (A and C) and a participant with NPC (B and D), respectively. Compared with participant with benign hyperplasia, the participant with NPC had a lower T1rho mean (70.92 versus 61.96 ms), T1rho SD (16.75 versus 13.30 ms), and T1rho skewness (0.62 versus 0.47).

Table 1: Characteristics of 43 participants with NPC and 41 participants with benign hyperplasia in the nasopharynx

Clinical Characteristics	Patients with NPC (n = 43)	Patients with Benign Hyperplasia (n = 41)
Age (yr)		
Median	53 (33–83) ^a	54 (41–66) ^a
Mean ± SD	54.5 ± 10.5	53.6 ± 6.9
Sex		
Men	31	41
Women	12	0
Primary tumor invasion		
Deep invasion absent (stage T1)	14	NA
Deep invasion present (stages T2–4)	29	NA

Note:—NA indicates not applicable.

^a Data in parentheses indicate the range.

< .05 was considered a statistically significant difference. Analyses were performed using MedCalc statistical software (Version 14.8.1; MedCalc Software) and SPSS (Version 25.0; IBM).

RESULTS

Participants

Forty-three participants with NPC and 41 participants with benign hyperplasia were recruited for analysis. The characteristics of each group are shown in Table 1. NPCs were staged to T1, T2, T3, and T4 in 14, 12, 12, and 5 participants, respectively. Participants with benign hyperplasia showed no evidence of NPC at follow-up (median, 15.0 months; range, 7.5–19.4 months).

T1ρ Imaging in Normal Tissue, NPC, and Benign Hyperplasia in the Head and Neck

T1ρ measurements of NPC, benign hyperplasia, and normal tissue (brain, muscle, and parotid gland) are shown in On-line Table 1. Compared with benign hyperplasia, the T1ρ mean, SD, and skewness of NPC were lower (all, $P < .01$) (On-line Table 1 and Fig 2A–C), but there was no difference in kurtosis ($P = .18$) (On-line Table 1 and Fig 2D). T1ρ maps with the contours and histograms of a participant with benign hyperplasia and

NPC are shown in Fig 1. There were no differences in T1ρ mean, SD, skewness, and kurtosis between stage T1 and T2–T4 NPCs (all, $P > .05$) (Table 2). Compared with normal tissue, the T1ρ means of NPC were lower than those of brain and higher than those of muscle and the parotid gland (all, $P < .001$), and the T1ρ SD of NPC was higher than all 3 normal tissues (all $P < .001$) (On-line Table 1). For the normal tissues, differences in T1ρ measurements between any of the 2 normal tissues were statistically significant (all, $P < .05$).

The intra- and interobserver agreement for T1ρ measurements is shown in On-line Table 2. The highest intra- and interobserver agreement was found for the T1ρ mean (intraclass correlation coefficients = 0.99 and 0.99, respectively) and for the

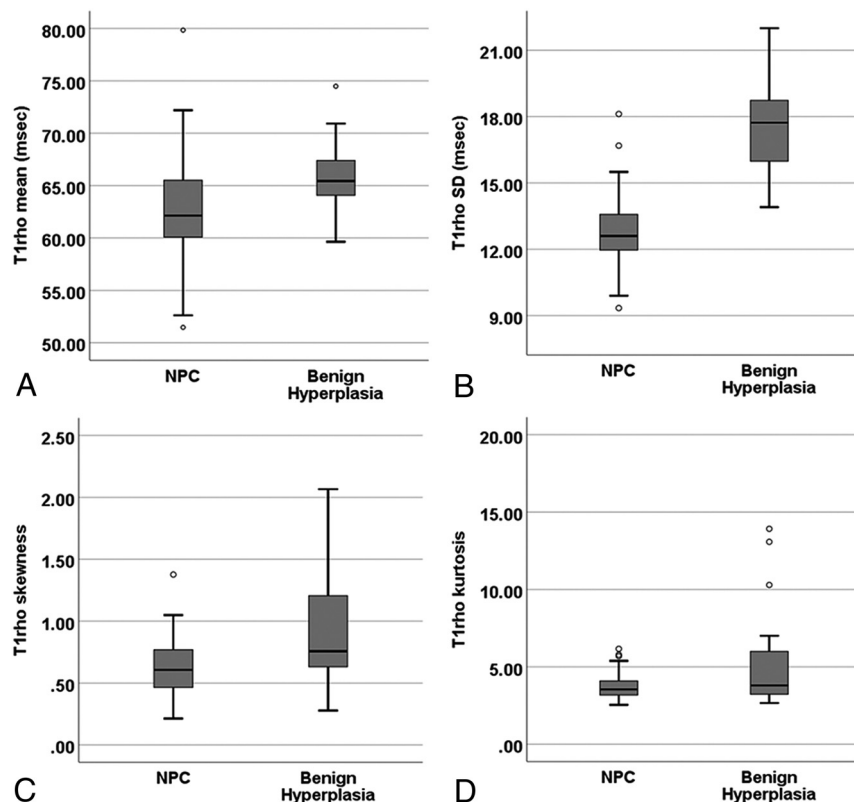

FIG 2. Boxplots of the T1rho mean (A), T1rho SD (B), T1rho skewness (C), and T1rho kurtosis (D) in participants with benign hyperplasia and NPC. Boundaries of boxes closest to and furthest from 0 ms indicate the 25th and 75th percentiles, respectively. The line within each box indicates median values. Error bars indicate the smallest and largest values within 1.5 box lengths of the 25th and 75th percentiles. Individual points indicate outliers. Compared with participants with benign hyperplasia, participants with NPC had a lower T1rho mean (A), T1rho SD (B), and T1rho skewness (C) (all, $P < .01$). There were no differences between the 2 groups for T1rho kurtosis (D) ($P = .18$).

Table 2: T1rho measurements in stage T1 and T2–4 NPC^a

T1rho Measurements	Stage T1 NPCs (n = 14)	Stage T2–4 NPCs (n = 29)	P Value
Mean (ms)	61.94 (59.18–64.51)	62.14 (60.23–66.56)	.31
SD (ms)	12.48 (11.75–14.21)	12.62 (11.91–13.88)	.92
Skewness	0.59 (0.39–0.78)	0.61 (0.48–0.77)	.57
Kurtosis	3.10 (2.89–3.92)	3.38 (3.02–4.16)	.08

^aData are median values; data in parentheses are interquartile range. P values < .05 indicate statistical significance.

Table 3: Diagnostic performance of T1rho imaging for detecting malignancy of NPC from nasopharyngeal benign hyperplasia^a

	T1rho Mean	T1rho SD	T1rho Skewness
AUC	0.72 (0.60–0.81)	0.95 (0.88–0.99)	0.72 (0.61–0.81)
P value	.001	.001	.001
Threshold	$\leq 62.70 \times \text{ms}$	$\leq 14.50 \times \text{ms}$	≤ 0.57
Sensitivity (%)	58.1	88.4	48.8
Specificity (%)	90.2	95.1	90.2
PPV (%)	86.2	95.0	84.0
NPV (%)	67.3	88.6	62.7
Accuracy (%)	73.8	91.7	69.0

Note:—PPV indicates positive predictive value; NPV, negative predictive value

^aUnless otherwise indicated, data in parentheses are 95% confidence intervals. P values < .05 indicate statistical significance.

T1rho SD (intraclass correlation coefficients = 0.98 and 0.96, respectively).

Diagnostic Performance of T1rho Measurements for Discriminating NPC and Benign Hyperplasia

The AUC, optimal threshold, and diagnostic performance of statistically significant T1rho measurements for discriminating between NPC and benign hyperplasia are shown in Table 3. The T1rho SD showed the highest AUC of 0.95 compared with the T1rho mean (AUC = 0.72) and T1rho skewness (AUC = 0.72) (all, $P < .001$, Table 3 and Fig 3). The T1rho SD of ≤ 14.50 ms achieves a sensitivity of 88.4%, specificity of 95.1%, positive predictive value of 95.0%, negative predictive value of 88.6%, and accuracy of 91.7% for discriminating NPC from benign hyperplasia.

DISCUSSION

In this preliminary study, we evaluated the capability of this new quantitative T1rho MR imaging sequence for head and neck cancer imaging to discriminate malignant tissue, specifically NPC from benign tissue in the nasopharynx and from surrounding normal tissue. In keeping with a previous study published in 1998,¹¹ the T1rho mean varied between different normal tissues, being higher in brain, followed by in the parotid gland and muscle. Compared with these normal tissues, the T1rho mean of NPC was lower than that of the brain but higher than that of the parotid gland and muscle. Moreover, the T1rho mean of NPC was statistically significantly lower than that of the benign hyperplasia. Factors in the head and neck that influence T1rho values are unclear, but previous phantom and in vivo musculoskeletal studies have reported that the T1rho value is negatively associated with the macromolecule content and positively associated with water content.^{28–30} Therefore, the overexpression of macromolecular proteins could be contributing to the low T1rho mean values in NPC, while higher water content in the inflammation could be contributing to the high mean T1rho values in benign hyperplasia.

We further analyzed measurements other than the T1rho mean from the

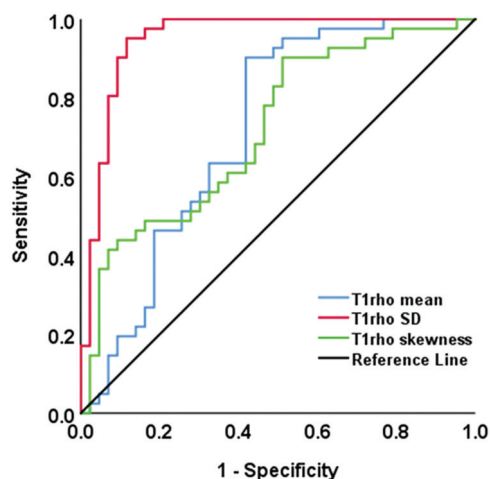

FIG 3. The receiver operating characteristic curves of T1rho mean (blue curve), T1rho SD (red curve), and T1rho skewness (green curve) for discriminating NPC and benign hyperplasia in the nasopharynx. The T1rho SD showed the highest AUC of 0.95 compared with the T1rho mean (AUC = 0.72) and T1rho skewness (AUC = 0.72) ($P < .05$) for distinguishing NPC from benign hyperplasia.

T1 ρ histogram and found that T1 ρ SD and skewness were lower in NPC than in benign hyperplasia, with low values indicating NPC but higher values being unable to discriminate these 2 entities. Of all these measurements, the SD achieved the highest AUC. The lower T1 ρ SD in NPC compared with benign hyperplasia suggests that this cancer is less heterogeneous than inflammation. The use of the optimal T1 ρ SD showed a high positive predictive value, suggesting that the potential role of T1 ρ imaging could be to minimize false-positive findings and hence reduce the number of patients referred unnecessarily for further examinations. The intraclass correlation coefficients were high for all T1 ρ measurements with the exception of kurtosis, which had a low intraclass correlation coefficient and was the only T1 ρ measurement that did not show a difference between the 2 groups.

A potential future role for T1 ρ imaging in the nasopharynx is for MR imaging screening of NPC. MR imaging detects 10%–17% more NPCs than an endoscopic examination,^{31–33} but discrimination of early-stage NPCs is confined to the nasopharynx (stage T1), and benign hyperplasia can be problematic on anatomic-based MR imaging sequences when the cancer involves both sides of the nasopharynx symmetrically.^{19,20,34} The results of the current study are encouraging because we found differences in T1 ρ measurements between NPC and benign hyperplasia. Furthermore, there were no differences in the T1 ρ values of stage T1 and T2–4 NPCs, so it is probable that these results could be applied to a screening population with early-stage disease. However, future studies are needed to validate the findings, evaluate optimal thresholds, and determine whether T1 ρ imaging can improve on the diagnostic performance of anatomic MR imaging sequences in NPC detection.

One advantage of using T1 ρ imaging in MR imaging screening is that it does not require extra hardware or an intravenous injection of contrast. These advantages also apply to diffusion-weighted imaging, which is another functional MR imaging sequence that has shown promise in the discrimination of malignant and benign tissue

in the head and neck.^{35–37} However, susceptibility artifacts can limit the application of diffusion-weighted imaging.³⁵ This image distortion can be mitigated by a fast spin-echo acquisition, but this results in significant loss of signal-to-noise-ratio efficiency compared with an echo-planar imaging acquisition, often leading to a longer scan time. On the other hand, there is less image distortion from B₀ field inhomogeneities in T1 ρ imaging. This is achieved using an adiabatic continuous wave constant amplitude spin-lock to ensure that all spins are well-locked along the effective spin-lock field, even in the presence of B₁ radiofrequency and B₀ field inhomogeneities.^{22,23}

This study had several limitations. First, it did not correlate T1 ρ imaging with biologic characteristics, so the underlying biologic factors contributing to the T1 ρ values in the head and neck remain unclear. Second, most participants with NPC referred to MR imaging for staging had already undergone a nasopharyngeal biopsy. This scenario is unavoidable, but to minimize the potential influence of a biopsy on the T1 ρ measurement, any foci of hemorrhage were excluded when contouring the primary tumor. Third, while obvious cysts can be excluded from the contoured region, very small cysts of 1–2 mm, which are more commonly seen in benign hyperplasia, cannot be excluded from the analysis. Fourth, this study did not analyze the reproducibility of T1 ρ imaging in the head and neck, but previous studies have reported high reproducibility of T1 ρ imaging in other tissue.^{38,39} Furthermore, with an adiabatic continuous wave constant amplitude spin-lock, the spins are locked at a tilted angle from the transverse plane during the spin-lock, which results in T1 contamination of the T1 ρ measurements.²³ The level of T1 contamination depends on the B₀ field inhomogeneities and the B₁ amplitude of the spin-lock radiofrequency pulse or the frequency of the spin-lock. In our previous study,²³ we reported that the maximum error of T1 ρ quantification due to this effect is within 4% at a frequency of spin-lock of 500 Hz and a maximum B₀ field inhomogeneity of 100 Hz, but the maximum error at this site is unknown.

CONCLUSIONS

There are quantitative differences in the T1 ρ measurements of normal, malignant, and benign tissue in the head and neck. T1 ρ imaging, therefore, has the potential to be used to identify malignant tumors. This is a new area for cancer research, and further studies are needed to validate these findings.

Disclosures: Weitian Chen—UNRELATED: Employment: The Chinese University of Hong Kong; Grants/Grants Pending: The Chinese University of Hong Kong*; Patents (Planned, Pending or Issued): a pending US patent and a pending Chinese patent, W. Chen and B. Jiang; System and Method for Continuous Wave Constant Amplitude On-Resonance and Off-resonance Spin-Lock for Magnetic Resonance Imaging, US 15/663,254, US patent, pending; CN 201710649663.X, pending, Comments: no money received.; OTHER RELATIONSHIPS: I am a shareholder of the company Illuminatio Medical Technology limited. Wai Kei Jacky Lam—UNRELATED: Patents (Planned, Pending or Issued): patent on clinical applications of circulating DNA*; Stock/Stock Options: Grail. Queenie Chan—UNRELATED: Employment: Queenie Chan is an employee of Philips Healthcare, but she had no control over inclusion of any data or information that might have presented a conflict of interest. There are no actual or potential conflicts of interest to declare in relation to this article. Edwin P. Hui—UNRELATED: Consultancy: Merck Sharp & Dohme, Comments: Advisory Board; Payment for Lectures Including Service on Speakers Bureau: Merck Sharp & Dohme, Merck Serono, Comments: speakers honoraria. K. C. Allen Chan—RELATED: Consulting Fee or Honorarium: Grail; UNRELATED: Board Membership: Take2, DRA; Consultancy: Grail; Grants/Grants Pending: Grail, Cirina*;

Patents (Planned, Pending or Issued): I am an inventor of over 70 patents; parts of the portfolio have been licensed to Illumina, Grail, Xcelom, DRA; *Royalties*: Grail, Sequenom, Illumina, Take2, Xcelom; *Stock/Stock Options*: Grail, DRA, Take2; *Travel/Accommodations/Meeting Expenses Unrelated to Activities Listed*: Bio-Rad Laboratories. *Money paid to the institution.

REFERENCES

- Regatte RR, Akella SV, Wheaton AJ, et al. **3D-T1 ρ -relaxation mapping of articular cartilage: in vivo assessment of early degenerative changes in symptomatic osteoarthritic subjects.** *Acad Radiol* 2004;11:741–49 [CrossRef Medline](#)
- Wang YX, Zhao F, Griffith JF, et al. **T1 ρ and T2 relaxation times for lumbar disc degeneration: an in vivo comparative study at 3.0-Tesla MRI.** *Eur Radiol* 2013;23:228–34 [CrossRef Medline](#)
- Li X, Kuo D, Theologis A, et al. **Cartilage in anterior cruciate ligament-reconstructed knees: MR imaging T1 ρ and T2: initial experience with 1-year follow-up.** *Radiology* 2011;258:505–14 [CrossRef Medline](#)
- Haris M, Singh A, Cai K, et al. **T1 ρ (T 1 ρ) MR imaging in Alzheimer' disease and Parkinson's disease with and without dementia.** *J Neurol* 2011;258:380–05 [CrossRef Medline](#)
- Magnotta VA, Heo HY, Dlouhy BJ, et al. **Detecting activity-evoked pH changes in human brain.** *Proc Natl Acad Sci U S A* 2012;109:8270–73 [CrossRef Medline](#)
- Haris M, McArdle E, Fenty M, et al. **Early marker for Alzheimer's disease: hippocampus T1 ρ (T 1 ρ) estimation.** *J Magn Reson Imaging* 2009;29:1008–12 [CrossRef Medline](#)
- Nestrasil I, Michaeli S, Liimatainen T, et al. **T1 ρ and T2 ρ MRI in the evaluation of Parkinson's disease.** *J Neurol* 2010;257:964–68 [CrossRef Medline](#)
- Wang YX, Yuan J, Chu ES, et al. **T1 ρ MR imaging is sensitive to evaluate liver fibrosis: an experimental study in a rat biliary duct ligation model.** *Radiology* 2011;259:712–19 [CrossRef Medline](#)
- Allkemper T, Sagmeister F, Cicinnati V, et al. **Evaluation of fibrotic liver disease with whole-liver t1 ρ MR imaging: a feasibility study at 1.5 T.** *Radiology* 2014;271:408–15 [CrossRef Medline](#)
- Muthupillai R, Flamm SD, Wilson JM, et al. **Acute myocardial infarction: tissue characterization with T1 ρ -weighted MR imaging: initial experience.** *Radiology* 2004;232:606–10 [CrossRef Medline](#)
- Markkola AT, Aronen HJ, Ramadan UA, et al. **Determination of T1 ρ values for head and neck tissue at 0.1 T: a comparison to T1 and T2 relaxation times.** *Magn Reson Imaging* 1998;16:377–83 [CrossRef Medline](#)
- Zhou N, Chu C, Dou X, et al. **Early changes of irradiated parotid glands evaluated by T1 ρ -weighted imaging: a pilot study.** *J Comput Assist Tomogr* 2017;41:472–76 [CrossRef Medline](#)
- Chu C, Zhou N, Zhang H, et al. **Use of T1 ρ MR imaging in Sjögren's syndrome with normal appearing parotid glands: initial findings.** *J Magn Reson Imaging* 2017;45:1005–12 [CrossRef Medline](#)
- Cao M, Ding W, Han X, et al. **Brain T1 ρ mapping for grading and IDH1 gene mutation detection of gliomas: a preliminary study.** *J Neurooncol* 2019;141:245–52 [CrossRef Medline](#)
- Aronen HJ, Abo Ramadan U, Peltonen TK, et al. **3D spin-lock imaging of human gliomas.** *Magn Reson Imaging* 1999;17:1001–10 [CrossRef Medline](#)
- Villanueva-Meyer JE, Barajas RF, Mabray MC, et al. **Differentiation of brain tumor-related edema based on 3D T1 ρ imaging.** *Eur J Radiol* 2017;91:88–92 [CrossRef Medline](#)
- Santyr GE, Henkelman RM, Bronskill MJ. **Spin locking for magnetic resonance imaging with application to human breast.** *Magn Reson Med* 1989;12:25–37 [CrossRef Medline](#)
- Jambor I, Pesola M, Taimen P, et al. **Rotating frame relaxation imaging of prostate cancer: repeatability, cancer detection, and Gleason score prediction.** *Magn Reson Med* 2016;75:337–44 [CrossRef Medline](#)
- King AD, Wong LY, Law BK, et al. **MR imaging criteria for the detection of nasopharyngeal carcinoma: discrimination of early-stage primary tumors from benign hyperplasia.** *AJNR Am J Neuroradiol* 2018;39:515–23 [CrossRef Medline](#)
- Wang ML, Wei XE, Yu MM, et al. **Value of contrast-enhanced MRI in the differentiation between nasopharyngeal lymphoid hyperplasia and T1 stage nasopharyngeal carcinoma.** *Radiology Med* 2017;122:743–51 [CrossRef Medline](#)
- Amin MB, American Joint Committee on Cancer *AJCC Cancer Staging Manual*. 8th ed. Springer-Verlag; 2017
- Jiang B, Chen W. **On-resonance and off-resonance continuous wave constant amplitude spin-lock and T1 ρ quantification in the presence of B1 and B0 inhomogeneities.** *NMR Biomed* 2018;31:1–17 [CrossRef Medline](#)
- Chen W. **Artifacts correction for T1 ρ imaging with constant amplitude spin-lock.** *J Magn Reson* 2017;274:13–23 [CrossRef Medline](#)
- Chen W, Chan Q, Wang YX. **Breath-hold black blood quantitative T1 ρ imaging of liver using single shot fast spin echo acquisition.** *Quant Imaging Med Surg* 2016;6:168–77 [CrossRef Medline](#)
- Wilde DJ. *Optimum Seeking Methods*. Prentice Hal; 1964
- Delong ER, Delong DN, Clarke-Pearson DL. **Comparing the areas under two or more correlated receiver operating characteristic curves: a nonparametric approach.** *Biometrics* 1988;44:837–45 [Medline](#)
- Kundel HL, Polansky M. **Measurement of observer agreement.** *Radiology* 2003;228:303–08 [CrossRef Medline](#)
- Ali SO, Fessas P, Kaggie JD, et al. **Evaluation of the sensitivity of R 1 ρ MRI to pH and macromolecular density.** *Magn Reson Imaging* 2019;58:156–61 [CrossRef Medline](#)
- Hatcher CC, Collins AT, Kim SY, et al. **Relationship between T1 ρ magnetic resonance imaging, synovial fluid biomarkers, and the biochemical and biomechanical properties of cartilage.** *J Biomech* 2017;55:18–26 [CrossRef Medline](#)
- Paul CP, Smit TH, Graaf MD, et al. **Quantitative MRI in early intervertebral disc degeneration: T1 ρ correlates better than T2 and ADC with biomechanics, histology and matrix content.** *PLoS One* 2018;13:e0191442 [CrossRef Medline](#)
- King AD, Vlantis AC, Bhatia KS, et al. **Primary nasopharyngeal carcinoma: diagnostic accuracy of MR imaging versus that of endoscopy and endoscopic biopsy.** *Radiology* 2011;258:531–37 [CrossRef Medline](#)
- King AD, Vlantis AC, Yuen TW, et al. **Detection of nasopharyngeal carcinoma by MR imaging: diagnostic accuracy of MRI compared with endoscopy and endoscopic biopsy based on long-term follow-up.** *AJNR Am J Neuroradiol* 2015;36:2380–85 [CrossRef Medline](#)
- King AD, Woo JK, Ai QY, et al. **Complementary roles of MRI and endoscopic examination in the early detection of nasopharyngeal carcinoma.** *Ann Oncol* 2019;30:977–82 [CrossRef Medline](#)
- King AD, Woo JK, Ai QY, et al. **Early detection of cancer: Evaluation of MR imaging grading systems in patients with suspected nasopharyngeal carcinoma.** *AJNR Am J Neuroradiol* 2020;41:515–20 [CrossRef Medline](#)
- Thoeny HC, De Keyser F, King AD. **Diffusion-weighted MR imaging in the head and neck.** *Radiology* 2012;263:19–32 [CrossRef Medline](#)
- Noij DP, Martens RM, Marcus JT, et al. **Intravoxel incoherent motion magnetic resonance imaging in head and neck cancer: a systematic review of the diagnostic and prognostic value.** *Oral Oncol* 2017;68:81–91 [CrossRef Medline](#)
- Ai QY, King AD, Chan JSM, et al. **Distinguishing early-stage nasopharyngeal carcinoma from benign hyperplasia using intravoxel incoherent motion diffusion-weighted MRI.** *Eur Radiol* 2019;29:5627–34 [CrossRef Medline](#)
- Wang YX, Deng M, Lo GG, et al. **Breath-hold black-blood T1 ρ mapping improves liver T1 ρ quantification in healthy volunteers.** *Acta radiol* 2018;59:257–65 [CrossRef Medline](#)
- Nemeth A, Di Marco L, Boutitie F, et al. **Reproducibility of in vivo magnetic resonance imaging T 1 rho and T 2 relaxation time measurements of hip cartilage at 3.0T in healthy volunteers.** *J Magn Reson Imaging* 2018;47:1022–33 [CrossRef Medline](#)