



Get Clarity On Generics

Cost-Effective CT & MRI Contrast Agents

**FRESENIUS
KABI**

[WATCH VIDEO](#)

AJNR

Characterization of Restenosis following Carotid Endarterectomy Using Contrast-Enhanced Vessel Wall MR Imaging

W. Yang, B.A. Wasserman, H. Yang, L. Liu, G. Orman, J.
Intrapiromkul, H.H. Trout and Y. Qiao

This information is current as
of August 27, 2025.

AJNR Am J Neuroradiol published online 17 February 2022
<http://www.ajnr.org/content/early/2022/02/17/ajnr.A7423>

Characterization of Restenosis following Carotid Endarterectomy Using Contrast-Enhanced Vessel Wall MR Imaging

W. Yang, B.A. Wasserman, H. Yang, L. Liu, G. Orman, J. Intrapirromkul, H.H. Trout, and Y. Qiao



ABSTRACT

BACKGROUND AND PURPOSE: Restenosis is an important determinant of the long-term efficacy of carotid endarterectomy. Our aim was to assess the role of high-resolution vessel wall MR imaging for characterizing restenosis after carotid endarterectomy.

MATERIALS AND METHODS: Patients who underwent vessel wall MR imaging after carotid endarterectomy were included in this study. Restenotic lesions were classified as myointimal hyperplasia or recurrent atherosclerotic plaques based on MR imaging features of lesion compositions. Imaging characteristics of myointimal hyperplasia were compared with those of normal post-carotid endarterectomy and recurrent plaque groups. Recurrent plaques were matched with primary plaques by categories of stenosis, and differences in plaque features were compared between the 2 groups.

RESULTS: Twenty-two recurrent lesions from 18 patients (14 unilateral and 4 bilateral) were classified as myointimal hyperplasia or recurrent plaque. Myointimal hyperplasia showed no difference in enhancement compared with normal post-carotid endarterectomy vessels (5 unilateral) but showed stronger enhancement than recurrent plaques (80.10% [SD, 42.42%] versus 56.74% [SD, 46.54%], $P = .042$). A multivariate logistic regression model of plaque-feature detection in recurrent plaques compared with primary plaques adjusted for maximum wall thickness revealed that recurrent plaques were longer (OR, 4.27; 95% CI, 1.32–13.85; $P = .015$) and more likely to involve a flow divider and side walls (OR, 6.96; 95% CI, 1.37–35.28; $P = .019$). Recurrent plaques had a higher prevalence of intraplaque hemorrhage (61.5% versus 30.8%, $P = .048$) by a χ^2 test, but compositional differences were not significant in the multivariate model.

CONCLUSIONS: Vessel wall MR imaging can distinguish recurrent plaques from myointimal hyperplasia and reveal features that may differ between primary and recurrent plaques, highlighting its value for evaluating patients with carotid restenosis.

ABBREVIATIONS: CEA = carotid endarterectomy; CCA = common carotid artery; IPH = intraplaque hemorrhage; MH = myointimal hyperplasia; VWMRI = vessel wall MR imaging

Stroke-risk reduction by carotid endarterectomy (CEA) remains the standard-of-care treatment for high-grade stenosis,^{1,2} and postsurgical restenosis is an important determinant of its long-term efficacy, affecting 1%–36% of patients who undergo CEA.^{3–5} Histologic studies revealed that recurrent carotid stenosis is mainly attributed to myointimal hyperplasia (MH) in the early postoperative period (within 2 years) and

recurrent atherosclerosis thereafter.^{6,7} Although MH occurs more commonly early on, time intervals are broad, with substantial overlap with recurrent atherosclerosis.⁸

Recurrent plaque and MH have distinct pathologic compositions that may help guide management strategies. MH varies little in composition along the wall, consisting of mainly smooth-muscle cells and collagen.⁹ These lesions are not prone to ulcerate or progress to hemorrhage and embolism, so repeat CEA for MH may have less benefit than for recurrent plaque. Noninvasive surveillance may be preferable for these patients if they remain asymptomatic and without high-grade stenosis.¹⁰ In contrast, recurrent plaque may be prone to embolization and incident cerebrovascular events if high-risk features such as lipid cores or intraplaque hemorrhage (IPH) are present, necessitating surgical management.¹⁰ Therefore, preoperative characterization of carotid restenosis is necessary for determining the optimal therapeutic approach.

Received April 29, 2021; accepted after revision December 9.

From The Russell H. Morgan Department of Radiology and Radiological Sciences (W.Y., B.A.W., L.L., J.I., Y.Q.), The Johns Hopkins Hospital, Baltimore, Maryland; Department of Radiology (H.Y.), Shandong Provincial Hospital Affiliated to Shandong First Medical University, Jinan, Shandong, China; Department of Radiology (G.O.), Texas Children's Hospital, Houston, Texas; and Department of Surgery (H.H.T.), Suburban Hospital, Bethesda, Maryland.

Please address correspondence to Ye Qiao, PhD, The Russell H. Morgan Department of Radiology and Radiological Science, Johns Hopkins University School of Medicine, 600 N. Wolfe St, Baltimore, MD, 21287; e-mail: yqiao4@jhmi.edu; @qiaoyale; @WassermanBruce

Indicates article with online supplemental data.

<http://dx.doi.org/10.3174/ajnr.A7423>

Risk assessment of carotid atherosclerotic plaque based on its composition characterization is well-established using high-resolution vessel wall MR imaging (VWMRI).¹¹⁻¹³ Histologic studies have demonstrated differences in composition between recurrent post-CEA plaque versus primary atherosclerotic lesions.⁹ The ability to identify unique compositional features of recurrent plaques may help drive therapies for these lesions. Our aim was the following: 1) to identify the distinct imaging appearances of recurrent lesions following CEA using VWMRI, and 2) to compare the imaging features of recurrent plaques with those of primary asymptomatic plaques.

MATERIALS AND METHODS

Study Population

We retrospectively included patients who underwent VWMRI after CEA at Johns Hopkins Hospital from 2008 to 2018. Reasons for patient referrals for VWMRI included the following: 1) post-CEA restenosis detected on routine sonography, MRA, or CTA; 2) post-CEA follow-up evaluation; and 3) evaluation of contralateral carotid stenosis in patients with a history of CEA. Patients with primary asymptomatic carotid plaques matched by category of stenosis (<50%, 50%–69%, 70%–99%) were included for comparisons. The institutional review board approved this Health Insurance Portability and Accountability Act–compliant study and provided an exemption to allow the inclusion of de-identified data for patients from whom we did not receive written consent.

Imaging Protocol

All patients underwent a contrast-enhanced VWMRI examination on a 3T MR imaging scanner (Achieva; Philips Healthcare) using an 8-channel phased-array carotid coil (Chenguang Medical Technologies Co). A standard VWMRI protocol was used for all examinations, which included pre- and postcontrast T1-weighted VWMRI and 3D TOF-MRA sequences.¹⁴ The 3D TOF-MRA sequence was used to localize the carotid bifurcations (acquired resolution, $0.55 \times 0.55 \times 1.1$ mm³), and VWMRI was acquired using a 2D electrocardiogram-gated double inversion recovery turbo spin-echo sequence with the following parameters: TR/TE/echo-train length, 1 RR/9 ms/10; FOV, 140×105 mm; matrix, 400×300 ; section thickness, 2 mm; in-plane resolution, 0.35×0.35 mm². Serial VWMRI slices were acquired perpendicular to the carotid lesion with 1 or 2 additional slices showing lesion-free segments. An additional 2D VWMRI was acquired if the lesion was too long to be covered by 11 slices. VWMRI was repeated 5 minutes after the intravenous injection of gadobutrol (Gadavist; Bayer Schering Pharma; 0.1 mmol/kg).

Image Analysis

Lesion Classification. All VWMRI and MRA images were de-identified and interpreted by 2 experienced readers (Y.Q. and G.O., with 15 and 3 years of experience in carotid plaque imaging, respectively) who were blinded to the clinical and surgical history. A carotid lesion was defined as wall thickening with or without luminal narrowing. Readers were provided precontrast MR images (ie, TOF-MRA and VWMRI sequences) to determine the presence of carotid lesions and their types (ie, MH or atherosclerosis). MH consists almost entirely of smooth-muscle cells and

an extracellular matrix and typically appears as concentric, whereas atherosclerotic lesions are characterized by lipid accumulation, abundant collagen, IPH, and calcium deposits and are eccentric.^{9,15} Therefore, on the basis of the established VWMRI features of various lesion compositions,^{14,16,17} a lesion was considered MH if it had concentric wall thickening and homogeneous signal intensity, with luminal stenosis identified on VWMRI and TOF-MRA. A lesion was considered atherosclerotic plaque if it had eccentric wall thickening and heterogeneous signal intensity with or without luminal stenosis. Endarterectomized vessels with no luminal stenosis or eccentric wall thickening were defined as normal post-CEA vessels.

Plaque Characterization. For each identified carotid plaque, readers were allowed to view the postcontrast VWMRI to characterize its components (ie, lipid core, fibrous cap, calcification, IPH, and ulceration) on the basis of previously established criteria (Online Supplemental Data).^{14,17,18} Adventitial enhancement was categorized for primary and recurrent plaques as described previously: 0, no enhancement; 1, enhancement of <50% of the outer wall circumference; and 2, enhancement of >50% of the outer wall circumference.¹⁴ The circumferential location of the plaque was recorded (ie, along the flow divider, opposite the flow divider, or on the sidewalls) (Online Supplemental Data).

Quantitative Measurements. Quantitative analyses were performed using VesselMass software (Leiden University Medical Center) based on previously described methods.¹⁹ The lumen and outer wall contours were manually traced on 3 continuous slices with maximal wall thickening on pre- and postcontrast VWMRI. The maximum wall thickness on the 3 postcontrast images was obtained. Plaque contrast enhancement was computed as the relative change in signal intensities from the pre- to postcontrast VWMRI. Signal intensities were standardized using spinal cord signal intensity if included in the image or noise contour mean, as previously described.²⁰ The detailed quantitative measurements are shown in the Online Supplemental Data. The remodeling ratio was calculated as the outer wall area at the maximal stenotic site relative to the outer wall area at the reference site. For primary plaques, the nearest distal plaque-free segment was used as a reference. For recurrent plaques, to account for the influence of patches, the reference segment was measured at the nearest distal plaque-free segment if the plaque was within the surgical margin or at the most distal segment within the surgical margin if the plaque was beyond the surgical margin. Lesion length was measured on TOF-MRA by referencing VWMRI scans that showed the margin of the lesion. Carotid stenosis was measured on TOF-MRA according to the NASCET criteria.²

Statistical Analysis

Data were analyzed using STATA 14.0 (StataCorp). Continuous variables were compared using either the Student *t* test or the Mann-Whitney nonparametric test. Categorical variables (frequency of occurrences) were compared using χ^2 tests. Multivariate logistic regression (adjusted for maximum wall thickness) was used to identify which imaging characteristics were associated with recurrent plaques. A *P* value < .05 was considered statistically significant.

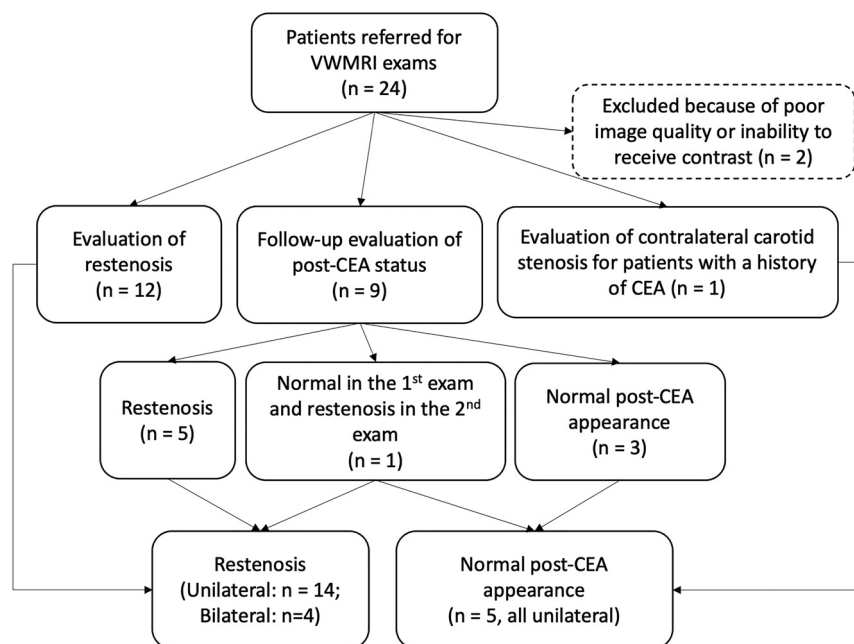

FIG 1. Flow chart of patient inclusion. The flow chart details referral reasons and exclusion criteria for patients with VWMRI examinations. N indicates number of patients.

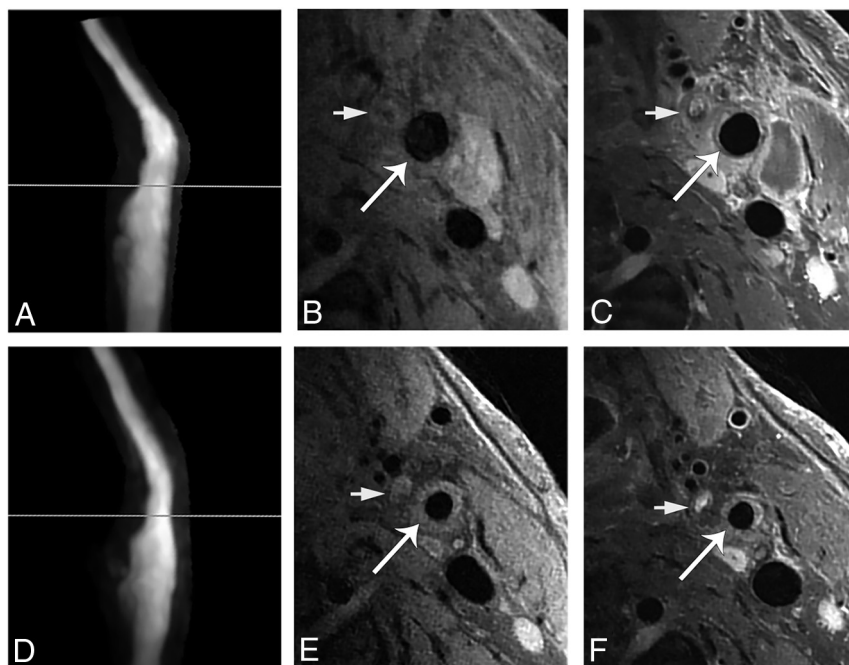

FIG 2. Progression from normal post-CEA appearance to MH. TOF-MRA (A) of a post-CEA carotid artery shows an expected vessel geometry 2 months after the operation. Pre- (B) and post-contrast (C) VWMRI acquired at the proximal ICA (indicated by white line in A) shows vessel wall enhancement but no abnormal wall thickening of the proximal ICA (long arrows). TOF-MRA acquired 10 months after CEA (D) shows luminal stenosis. Pre- (E) and postcontrast (F) VWMRIs acquired at the same location (indicated by white line in D) show circumferential wall thickening with mild, homogeneous enhancement compatible with MH (long arrows). Short arrows in B, C, E, and F indicate the external carotid artery. VWMRIs were acquired using an electrocardiogram-gated double inversion recovery turbo spin-echo sequence (TR/TE/echo-train, 1 RR/9 ms/10; resolution, $0.35 \times 0.35 \times 2 \text{ mm}^3$).

RESULTS

Patient Recruitment

A total of 24 patients were referred for VWMRI after CEA (Fig 1). All CEAs were performed using the patch as the closure technique. Two patients were excluded because of poor image quality or an inability to receive contrast. In the remaining 22 patients (mean age, 72.2 [SD, 11.0] years, 15 men), 18 had restenosis (14 unilateral and 4 bilateral) and 4 had a unilateral normal post-CEA appearance. For the normal post-CEA group, we also included 1 patient who had normal findings on the first examination and returned with unilateral restenosis (Fig 2). All lesions were asymptomatic.

Classification of Carotid Artery Restenosis

A total of 22 restenotic lesions were identified in the 18 patients, in whom 9 lesions (40.9%) were concentric and predominantly homogeneous, suggestive of MH (Fig 3). The median interval from the operation to VWMRI scans for MH was 0.9 years (interquartile range, 0.8–1.6 years; ranging from 0.5 to 10.0 years). The other 13 lesions (59.1%) showed recurrent plaques that were eccentric and heterogeneous (Fig 4). The intervals from the operation to VWMRI scans for recurrent plaques (7.8 years; interquartile range, 2.8–9.3 years; ranging from 0.6 to 16.2 years) were longer than those of the MH group ($P = .027$). MH showed higher enhancement compared with recurrent plaques (80.10% [SD, 42.42%] versus 56.74% [SD, 46.54%], $P = .042$). Of the 9 MH lesions, 2 (22.2%) had 50%–69% stenosis and 2 (22.2%) had 70%–99% stenosis. In comparison, 3 of 13 (23.1%) recurrent plaques showed 50%–69% stenosis, and 5 (38.5%) showed 70%–99% stenosis. There was no difference in the degree of luminal stenosis between the MH and recurrent plaque groups (41% versus 55%, $P = .252$).

Comparison of MH with Normal Post-CEA Vessels

Five carotid arteries had a normal appearance following CEA, with a median interval from CEA to VWMRI of 0.6 years (interquartile range, 0.1–

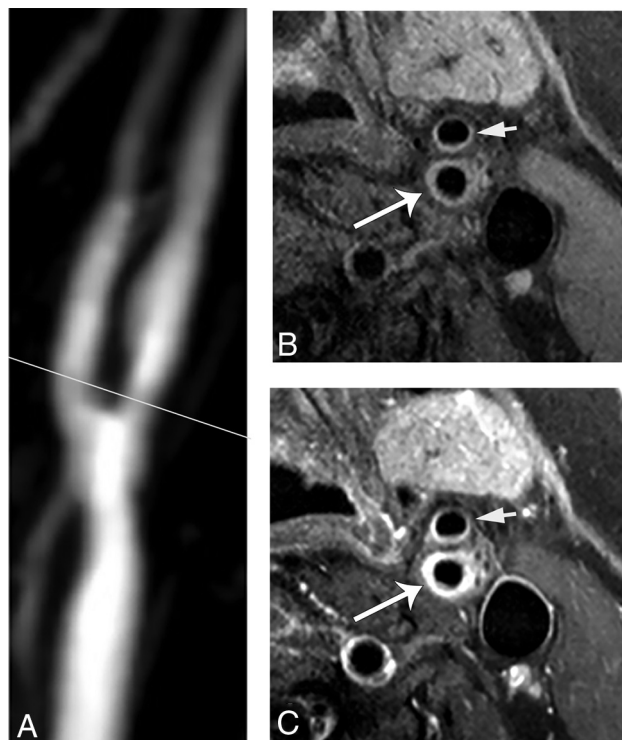

FIG 3. Representative images of MH. TOF-MRA (A) shows restenosis post-CEA extending from proximal to distal to the carotid bifurcation. Precontrast VWMRI (B) at the level of proximal ICA (indicated by white line in A) shows concentric homogeneous wall thickening (long arrow), indicative of MH. The lesion is enhanced on postcontrast VWMRI (C, long arrow). Short arrows in B and C indicate the external carotid artery. VWMRIs were acquired using an electrocardiogram-gated double inversion recovery turbo spin-echo sequence (TR/TE/echo-train, 1 RR/9 ms/10; resolution, $0.35 \times 0.35 \times 2 \text{ mm}^3$).

3.0 years; ranging from 0.1 to 5.0 years). For the 9 vessels with MH, the mean length was 2.37 (SD, 1.19) cm and 6 (66.7%) showed both common carotid artery (CCA) and ICA involvement. The other 3 (33.3%) were limited to the CCA. No difference in enhancement was detected between normal post-CEA vessels and MH (mean, 82.97% [SD, 36.22%] versus 80.06% [SD, 42.42%], $P = .824$).

Comparison of Recurrent Plaques with Primary Atherosclerotic Plaques

Thirty-nine asymptomatic primary plaques from 38 patients showing heterogeneous signal intensity on precontrast images were matched with recurrent plaques by stenosis, so the percentages of each stenosis category were equally represented in the recurrent and primary plaque groups (<50% stenosis, 38.5%; 50%–69% stenosis, 30.8%; 70%–99% stenosis, 30.8%). Table 1 compares clinical and imaging characteristics between recurrent and primary plaques. Compared with primary plaques, recurrent plaques had a higher prevalence of IPH (61.5% versus 30.8%, $P = .048$). Recurrent plaques were much longer than primary plaques (mean, 2.26 [SD, 1.12] versus 1.47 [SD, 0.54], $P = .001$) along the long axis of the vessel. Seven of 9 (77.8%) recurrent plaques extended from the CCA to the proximal ICA. While most primary plaques were located opposite the flow divider (79.5%), recurrent plaques were

more frequently distributed along flow divider or sidewalls (69.2%, $P = .002$), predominantly involving the flow divider (53.8%). Otherwise, recurrent plaques did not show significant differences in clinical risk factors (hypertension, hyperlipidemia, diabetes), the presence of plaque components (ie, lipid, fibrous cap, calcium, ulceration), remodeling ratio, or categories of adventitial enhancement compared with primary plaques.

The multivariate logistic regression analysis, including all characteristics found to be significantly different between primary and recurrent plaques, confirmed that lesion length (OR, 4.27; 95% CI, 1.32–13.85; $P = .015$) and involvement of the flow divider or sidewalls (OR, 6.96; 95% CI, 1.37–35.28; $P = .019$) were associated with recurrent plaques, after adjusting for maximum wall thickness (Table 2).

DISCUSSION

We have shown increased contrast enhancement in MH compared with recurrent plaques using contrast-enhanced VWMRI. Compared with primary plaques, recurrent plaques had a potentially higher prevalence of IPH and more often involvement of the flow divider and side walls. This finding may highlight the importance of VWMRI for the evaluation of carotid restenosis.

Restenosis is a wound-healing process, in which inflammation plays a critical role in linking early vascular injury to neointimal proliferation and vascular narrowing.⁵ Contrast enhancement has been confirmed to be associated with inflammatory cells, neovessels, and fibrous tissue;^{21,22} thus, the greater contrast enhancement observed in the MH compared with recurrent plaques may reflect the stronger inflammatory response to the vascular injury and the greater contrast infiltration within the proliferated smooth-muscle cells and loose extracellular matrix in the MH. Furthermore, we observed no difference in contrast enhancement between MH and normal post-CEA vessels, suggesting that the inflammatory process begins immediately after blood-flow restoration following CEA when the involved vessels remain normal in appearance.²³ Additionally, no difference in luminal stenosis was detected between MH and recurrent plaques, highlighting the importance of VWMRI in characterizing wall pathology of carotid restenosis. As demonstrated previously, recurrent plaque may have more embolic potential than MH and often necessitates surgical management,¹⁰ so the differentiation of recurrent plaque from MH on VWMRI may be valuable in clinical practice.

MH and atherosclerosis are often thought to occur at different time points following CEA, with MH typically occurring within 2 years and atherosclerosis taking longer to develop. However, a broad spectrum of changes can occur simultaneously, ranging from intimal thickening, atherosclerotic plaques to complex lesions with MH interspersed in the deep intima of atherosclerosis.⁸ In this study, we identified a case with MH diagnosed 10 years following CEA and a recurrent plaque that formed 7 months after CEA.

Despite sharing similar plaque components, recurrent plaques have been shown to be distinguishable from primary plaques on histology.^{9,24,25} Unlike primary plaques that consist of ordered plaque components (ie, a central necrotic core beneath a fibrous cap), recurrent plaque components are arranged in a less ordered manner. The necrotic core is superficial and not covered by a layer of collagen; and the thrombus is often deeply contained in

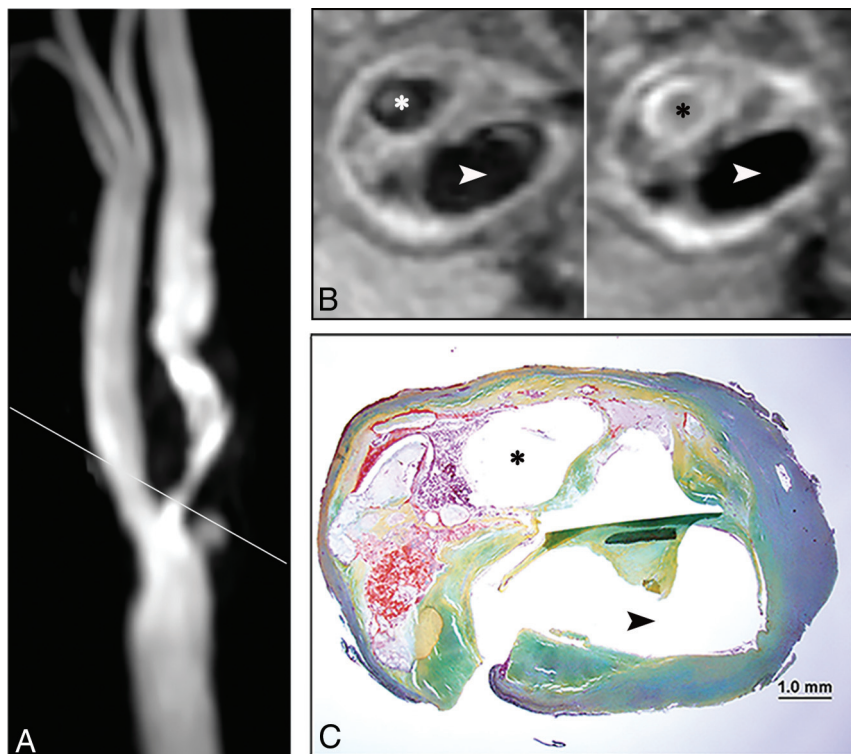

FIG 4. Representative images of recurrent plaque. TOF-MRA (A) shows high-grade restenosis of the carotid bulb. The white line indicates the location of VWMRIs. Pre- (B, left image) and corresponding postcontrast (B, right image) VWMRIs show enhancing eccentric wall thickening with ulceration (asterisks), suggestive of a recurrent plaque. The corresponding specimen sections stained with MOVAT (C) confirm the diagnosis of recurrent plaque. The asterisk indicates ulceration. The arrowheads in B and C indicate the lumen. VWMRIs were acquired using an electrocardiogram-gated double inversion recovery turbo spin-echo sequence (TR/TE/echo-train, 1 RR/9 ms/10; resolution, $0.35 \times 0.35 \times 2 \text{ mm}^3$).

the lesion rather than attached to the wall as a mural thrombus as detected in primary plaques.⁹ However, the aforementioned differentiation is not easily attainable on VWMRI because the imaging resolution is insufficient to allow the identification of a thin fibrous cap. A pathologic study demonstrated that IPH was an important feature that differentiated primary and recurrent plaques and reported 90% prevalence of IPH in recurrent lesions, much higher than in primary plaques (40%).²⁴ IPH in primary plaques has been proved to be an important indicator of vulnerable plaques and is associated with a higher rate of stroke.^{14,26} A higher prevalence of IPH was more often found in recurrent plaques than in primary plaques in our study, implying that recurrent plaques may convey a higher stroke risk. However, the difference in IPH between the 2 groups did not reach significance in the multivariate regression, likely due to the small sample size in our study. Larger studies are needed to more confidently assess the prevalence of IPH in recurrent plaques and its association with the risk of further ischemic events. In contrast to our study, a prior VWMRI study reported a higher

Table 1: Comparison of clinical and imaging characteristics between recurrent and matched primary plaques^a

	Recurrent Plaques	Primary Plaques	P Value
Patient characteristics ^b			
Age	75.8 (SD, 9.5)	74.3 (SD, 11.4)	.736
Male	6 (60.0%)	25 (68.8%)	.727
Hypertension	9 (90.0%)	29 (76.3%)	.664
Hyperlipidemia	8 (80.0%)	23 (60.5%)	.459
Diabetes	0 (0.0%)	7 (18.4%)	.318
Plaque characteristics ^c			
Plaque components			
Lipid core	12 (92.3%)	32 (82.1%)	.662
Fibrous cap	12 (92.3%)	32 (82.1%)	.662
Calcification	9 (69.2%)	31 (79.5%)	.466
IPH	8 (61.5%)	12 (30.8%)	.048 ^d
Ulceration	8 (61.5%)	20 (51.3%)	.521
Maximum wall thickness (mm)	4.12 (SD, 1.74)	4.41 (SD, 1.50)	.562
Remodeling ratio	1.57 (SD, 0.57)	1.49 (SD, 0.50)	.662
Lesion length (cm)	2.26 (SD, 1.12)	1.47 (SD, 0.54)	.001 ^d
Adventitial enhancement			.358
Category 0	5 (38.5%)	7 (17.9%)	
Category 1	3 (23.1%)	14 (35.9%)	
Category 2	5 (38.5%)	18 (46.2%)	
Plaque position			
Opposite flow divider	4 (30.8%)	31 (79.5%)	.002 ^d
Along flow divider/sidewalls	9 (69.2%)	8 (20.5%)	

^a Data are presented as mean (SD) or number (percentage).

^b Number of patients in the recurrent plaque group and primary plaque group are 10 and 38, respectively.

^c Number of plaques in the recurrent plaque group and primary plaque group are 13 and 39, respectively.

^d $P < .05$

Table 2: Multivariate logistic regression model for plaque-feature detection in recurrent plaques compared with primary plaques

Characteristics	Multivariate		
	OR	95% CI	P
Presence of IPH	1.63	0.36–7.47	.528
Plaque position			
Along flow divider/sidewalls vs opposite flow divider	6.96	1.37–35.28	.019 ^a
Plaque length ^b	4.27	1.32–13.85	.015 ^a
Maximum wall thickness ^b	0.69	0.38–1.24	.210

^aP < .05.^bFor each 1-cm increase in plaque length or 1-mm increase in maximum wall thickness.

prevalence of fibroatheromatous tissue and smooth muscle and less lipid core in restenotic lesions compared with primary plaques,²⁷ but the authors included MH in the restenotic lesion group, which may contribute to the difference in plaque components.

Primary atherosclerosis begins preferentially at the opposite wall of the flow divider, where the vessel wall is exposed to low wall shear stress that favors the formation of atherosclerosis.^{28,29} In contrast, recurrent plaques in our study were more often located at the flow divider or sidewalls, which are less prone to primary plaque formation and may be explained by the altered local hemodynamic characteristics after CEA in the carotid bulb.³⁰ Both MH and recurrent plaques were diffusely distributed along the long axis of the carotid wall and involved both the ICA and CCA. In some cases, the external carotid artery was also involved. This may be attributable to the long extent of the CEA procedure.

There are some limitations to this study. First, due to the difficulty of obtaining restenosis specimens, MH or recurrent plaque was defined on the basis of imaging characteristics and not by histology, except for 1 case of recurrent plaque with a pathologic validation (Fig 4). Second, all CEAs were performed using patches that are suggested to reduce restenosis risk and recurrent stroke in comparison with primary closure by maintaining the arterial lumen diameter after the procedure.³¹ However, it is still unclear how distinct surgical procedures affect the formation and appearance of recurrent lesions, and post-CEA evaluation for other closure techniques (ie, primary closure) is needed for future investigation. Third, a small number of patients were included in the present study, and studies involving larger samples are warranted to validate our findings. Finally, VWMRI examinations were acquired at various time points after CEA due to the nature of clinical referrals, which may influence the imaging comparison between MH and recurrent plaques.

CONCLUSIONS

Contrast-enhanced VWMRI can distinguish primary atherosclerotic plaque from MH, suggesting a potential role for VWMRI in the evaluation of carotid restenosis. It also revealed differences in the distribution of plaque between primary and recurrent lesions and a possible increased frequency of IPH in recurrent lesions, offering some insight into plaque development and risk following CEA, though larger studies are needed for validation.

REFERENCES

- Rothwell PM, Eliasziw M, Gutnikov SA, et al. Analysis of pooled data from the randomised controlled trials of endarterectomy for symptomatic carotid stenosis. *Lancet* 2003;361:107–16 [CrossRef Medline](#)
- Barnett HJ, Taylor DW, Eliasziw M, et al. Benefit of carotid endarterectomy in patients with symptomatic moderate or severe stenosis; North American Symptomatic Carotid Endarterectomy Trial Collaborators. *N Engl J Med* 1998;339:1415–15 [CrossRef Medline](#)
- Kang J, Conrad MF, Patel VI, et al. Clinical and anatomic outcomes after carotid endarterectomy. *J Vasc Surg* 2014;59:944–49 [CrossRef Medline](#)
- Bonati LH, Gregson J, Dobson J, et al. Restenosis and risk of stroke after stenting or endarterectomy for symptomatic carotid stenosis in the International Carotid Stenting Study (ICSS): secondary analysis of a randomised trial. *Lancet Neurol* 2018;17:587–96 [CrossRef Medline](#)
- Stilo F, Montelione N, Calandrelli R, et al. The management of carotid restenosis: a comprehensive review. *Ann Transl Med* 2020;8:1272 [CrossRef Medline](#)
- Johnson CA, Tollefson DF, Olsen SB, et al. The natural history of early recurrent carotid artery stenosis. *Am J Surg* 1999;177:433–36 [CrossRef Medline](#)
- Hellings WE, Moll FL, de Vries JP, et al. Histological characterization of restenotic carotid plaques in relation to recurrence interval and clinical presentation: a cohort study. *Stroke* 2008;39:1029–32 [CrossRef Medline](#)
- Hunter GC. Edgar J. Poth Memorial/WL Gore and Associates, Inc. Lectureship: the clinical and pathological spectrum of recurrent carotid stenosis. *Am J Surg* 1997;174:583–88 [CrossRef Medline](#)
- Virmani R, Ladich ER, Burke AP, et al. Histopathology of carotid atherosclerotic disease. *Neurosurgery* 2006;59:S219–27; discussion S3–13 [CrossRef Medline](#)
- AbuRahma AF, Snodgrass KR, Robinson PA, et al. Safety and durability of redo carotid endarterectomy for recurrent carotid artery stenosis. *Am J Surg* 1994;168:175–78 [CrossRef Medline](#)
- Wasserman BA, Smith WI, Trout HH 3rd, et al. Carotid artery atherosclerosis: in vivo morphologic characterization with gadolinium-enhanced double-oblique MR imaging initial results. *Radiology* 2002;223:566–73 [CrossRef Medline](#)
- Wasserman BA, Wityk RJ, Trout HH 3rd, et al. Low-grade carotid stenosis: looking beyond the lumen with MRI. *Stroke* 2005;36:2504–13 [CrossRef Medline](#)
- Yang WJ, Wong KS, Chen XY. Intracranial atherosclerosis: from microscopy to high-resolution magnetic resonance imaging. *J Stroke* 2017;19:249–60 [CrossRef Medline](#)
- Qiao Y, Etesami M, Astor BC, et al. Carotid plaque neovascularization and hemorrhage detected by MR imaging are associated with recent cerebrovascular ischemic events. *AJNR Am J Neuroradiol* 2012;33:755–60 [CrossRef Medline](#)
- Makihara N, Toyoda K, Uda K, et al. Characteristic sonographic findings of early restenosis after carotid endarterectomy. *J Ultrasound Med* 2008;27:1345–52 [CrossRef Medline](#)
- Wasserman BA. Advanced contrast-enhanced MRI for looking beyond the lumen to predict stroke: building a risk profile for carotid plaque. *Stroke* 2010;41:S12–16 [CrossRef Medline](#)
- Saba L, Yuan C, Hatsukami TS, et al; Vessel Wall Imaging Study Group of the American Society of Neuroradiology. Carotid artery wall imaging: perspective and guidelines from the ASNR Vessel Wall Imaging Study Group and Expert Consensus Recommendations of

- the American Society of Neuroradiology. *AJNR Am J Neuroradiol* 2018;39:E9–31 [CrossRef Medline](#)
18. Wang Z, Lu M, Liu W, et al. Assessment of carotid atherosclerotic disease using three-dimensional cardiovascular magnetic resonance vessel wall imaging: comparison with digital subtraction angiography. *J Cardiovasc Magn Reson* 2020;22:18 [CrossRef Medline](#)
 19. Qiao Y, Guallar E, Suri FK, et al. MR imaging measures of intracranial atherosclerosis in a population-based study. *Radiology* 2016;280:860–68 [CrossRef Medline](#)
 20. Gallo D, Bijari PB, Morbiducci U, et al. Segment-specific associations between local haemodynamic and imaging markers of early atherosclerosis at the carotid artery: an in vivo human study. *J R Soc Interface* 2018;15:2010852 [CrossRef Medline](#)
 21. Yuan C, Kerwin WS, Ferguson MS, et al. Contrast-enhanced high resolution MRI for atherosclerotic carotid artery tissue characterization. *J Magn Reson Imaging* 2002;15:62–67 [CrossRef Medline](#)
 22. Millon A, Boussel L, Brevet M, et al. Clinical and histological significance of gadolinium enhancement in carotid atherosclerotic plaque. *Stroke* 2012;43:3023–28 [CrossRef Medline](#)
 23. Claggett GP. Intimal hyperplasia and restenosis after carotid endarterectomy: research initiatives in vascular surgery. *J Vasc Surg* 1989;10:577–79 [CrossRef](#)
 24. Claggett GP, Robinowitz M, Youkey JR, et al. Morphogenesis and clinicopathologic characteristics of recurrent carotid disease. *J Vasc Surg* 1986;3:10–23 [CrossRef Medline](#)
 25. Virmani R, Kolodgie FD, Burke AP, et al. Lessons from sudden coronary death: a comprehensive morphological classification scheme for atherosclerotic lesions. *Arterioscler Thromb Vasc Biol* 2000;20:1262–75 [CrossRef Medline](#)
 26. Altaf N, MacSweeney ST, Gladman J, et al. Carotid intraplaque hemorrhage predicts recurrent symptoms in patients with high-grade carotid stenosis. *Stroke* 2007;38:1633–35 [CrossRef Medline](#)
 27. Lindsay AC, Biasioli L, Knight S, et al. Non-invasive imaging of carotid arterial restenosis using 3T cardiovascular magnetic resonance. *J Cardiovasc Magn Reson* 2014;16:5 [CrossRef Medline](#)
 28. Fisher M. Stroke: geometry is destiny for carotid atherosclerotic plaques. *Nat Rev Neurol* 2012;8:127–29 [CrossRef Medline](#)
 29. Markl M, Wegent F, Zech T, et al. In vivo wall shear stress distribution in the carotid artery: effect of bifurcation geometry, internal carotid artery stenosis, and recanalization therapy. *Circ Cardiovasc Imaging* 2010;3:647–55 [CrossRef Medline](#)
 30. Harloff A, Berg S, Barker AJ, et al. Wall shear stress distribution at the carotid bifurcation: influence of eversion carotid endarterectomy. *Eur Radiol* 2013;23:3361–69 [CrossRef Medline](#)
 31. Rerkasem K, Rothwell PM. Systematic review of randomized controlled trials of patch angioplasty versus primary closure and different types of patch materials during carotid endarterectomy. *Asian J Surg* 2011;34:32–40 [CrossRef Medline](#)