

Get Clarity On Generics

Cost-Effective CT & MRI Contrast Agents



FRESENIUS
KABI

[WATCH VIDEO](#)

AJNR

Schizencephaly in Hereditary Hemorrhagic Telangiectasia

J.J. Gaines, B.C. Gilbert, J.R. Gossage, W. Parker, A. Reddy and S.E. Forseen

AJNR Am J Neuroradiol published online 20 October 2022
<http://www.ajnr.org/content/early/2022/10/20/ajnr.A7677>

This information is current as
of August 5, 2025.

Schizencephaly in Hereditary Hemorrhagic Telangiectasia

JJ. Gaines, B.C. Gilbert, J.R. Gossage, W. Parker, A. Reddy, and S.E. Forseen



ABSTRACT

BACKGROUND AND PURPOSE: The presence of malformations of cortical development in patients with hereditary hemorrhagic telangiectasia has been reported on previous occasions. We evaluated a sample of adults with hereditary hemorrhagic telangiectasia for the presence of malformations of cortical development, spatial coincidence of malformations of cortical development and AVMs, and the coincidence of brain and pulmonary AVMs.

MATERIALS AND METHODS: A total of 141 patients 18 years of age or older who were referred to the Augusta University hereditary hemorrhagic telangiectasia clinic and underwent brain MR imaging between January 19, 2018, and December 3, 2020, were identified. MR imaging examinations were reviewed retrospectively by 2 experienced neuroradiologists, and the presence of malformations of cortical development and AVMs was confirmed by consensus. Demographic and clinical information was collected for each case, including age, sex, hereditary hemorrhagic telangiectasia status by the Curacao Criteria, mutation type, presence of malformations of cortical development, presence of brain AVMs, presence of pulmonary AVMs, and a history of seizures or learning disabilities.

RESULTS: Five of 141 (3.5%) patients with hereditary hemorrhagic telangiectasia had malformations of cortical development. Two of the 5 patients with polymicrogyria also had closed-lip schizencephaly. One of the patients had a porencephalic cavity partially lined with heterotopic GM. The incidence of spatially coincident polymicrogyria and brain AVMs was 40% (2/5 cases). Of the patients with hereditary hemorrhagic telangiectasia and malformations of cortical development, 4/5 (80%) had pulmonary AVMs and 2/5 (40%) had brain AVMs.

CONCLUSIONS: To our knowledge, we are the first group to report the presence of schizencephaly in patients with hereditary hemorrhagic telangiectasia. The presence of schizencephaly and porencephaly lends support to the hypothesis of regional in utero cerebral hypoxic events as the etiology of malformations of cortical development in hereditary hemorrhagic telangiectasia.

ABBREVIATIONS: HHT = hereditary hemorrhagic telangiectasia; MCD = malformation of cortical development

Hereditary hemorrhagic telangiectasia (HHT), also known as Osler-Weber-Rendu syndrome, is an autosomal dominant disorder that results from mutations in genes related to blood vessel formation. The 2 primary forms of HHT, HHT1 and HHT2, account for up to 85% of HHT diagnoses. HHT1 is caused by mutations of the *ENG* gene (coding for endoglin); and mutations in the *ACVRL1* gene (coding for *ALK1*) result in HHT2. The products of these genes are receptor proteins involved in the

transforming growth factor β signaling pathway. This pathway regulates normal endothelial cell growth, migration, and proliferation. Without functioning endoglin and *ALK1*, vessels form abnormal connections and exhibit a tortuous and leaky endothelium that has a tendency to rupture.¹

Common clinical symptoms of HHT include recurrent nosebleeds and telangiectasias of the hands, face, and oral cavities. HHT exhibits age-related penetrance with more severe symptoms seen later in life. AVMs can be found in pulmonary (40%–60%), hepatic (50%–75%), gastrointestinal (50%–78%), cerebral (10%), and spinal (1%) circulations. Complications related to CNS AVMs can present as headache, seizure, intracranial hemorrhage, or stroke.

Malformations of cortical development (MCDs) are a diverse group of neurodevelopmental disorders. Cortical development is a highly structured process that involves a complex set of precisely timed events. Disruptions in cell proliferation, neuronal

Received May 23, 2022; accepted after revision September 12.

From the Neuroradiology Section (B.C.G., W.P., A.R., S.E.F.), Department of Radiology and Imaging; and Department of Hereditary Hemorrhagic Telangiectasia (J.R.G.), Section of Pulmonary Diseases, Department of Medicine, Medical College of Georgia (J.J.G.) at Augusta University, Augusta, Georgia.

Please address correspondence to Scott E. Forseen, MD, Neuroradiology Section, Department of Radiology and Imaging, Medical College of Georgia at Augusta University, 1120 15th St, Augusta, GA 30912; e-mail: sforseen@augusta.edu

Indicates article with online supplemental data.
<http://dx.doi.org/10.3174/ajnr.A7677>

migration, and postmigrational cortical organization, caused by environmental or genetic factors, can result in MCDs.² The exact mechanisms of MCD formation are largely unknown. The clinical presentation of MCDs is highly variable and ranges from asymptomatic to intellectual disabilities and epilepsy.³ Pathologic findings are equally heterogeneous and may include excessive cortical folding, abnormal cell arrangement, and fusion of gyral surfaces.⁴

Summary of 141 patients

Demographics	Summary
Sex	
Male	36.9%
Female	63.1%
Age (mean) (yr)	45.3
MCD	
Yes	5
No	136
HHT mutation	
Endoglin	35.4%
ALK1 ^a	27.7%
SMAD4 ^a	2.8%
RASA1	0.7%
Negative × 5	15.6%
Unknown/not tested	17.7%
AVMs	
Brain AVM	12.0%
Brain AVM (possible)	2.8%
Pulmonary AVM (macroscopic) ^b	43.3%
Pulmonary AVM (microscopic) ^b	32.6%
Spinal AVM	0.7%
Brain vascular malformations	
Developmental venous anomaly	14.9%
Capillary vascular malformation, definite	1.4%
Capillary vascular malformation, possible	4.3%
Curacao category	
Definite HHT	79.4%
Possible or suspected HHT	12.1%
Probable	4.3%
Unlikely	4.3%

^aALK1 includes 2 variants of unknown significance; SMAD4 includes 1 variant of unknown significance.

^bPulmonary AVMs were defined as macroscopic if they were definitely visible on a CT scan and microscopic if contrast echocardiography showed a Grade 1 or greater delayed shunt and the CT findings were negative.

The presence of MCDs in patients with HHT has been reported on 3 previous occasions, once in a pediatric sample⁵ and twice in adult samples.^{6,7} The prevalence of MCDs in HHT in these studies ranged between 5% and 12%. To date, nearly all of the MCDs reported in patients with HHT have been polymicrogyrias. Unlike polymicrogyrias in general, polymicrogyrias in patients with HHT are largely unilateral, more focal, and rarely associated with symptoms.

Klostranec et al⁷ reported a sample of patients with HHT with MCDs that were spatially coincident with AVMs and proposed a mechanism by which endoglin impairment leads to regional hypoperfusion which, in turn, leads to impairment in neuronal migration and cortical organization. Palagallo et al⁵ reported spatially coincident MCDs and AVMs in one-quarter of their sample. They also found that patients with HHT and MCDs were statistically more likely to have pulmonary and brain AVMs than patients with HHT without MCDs.

In the current study, we evaluated a sample of adults with HHT for the presence of MCDs, spatial coincidence of MCDs and AVMs, and the coincidence of brain and pulmonary AVMs.

MATERIALS AND METHODS

Consent requirements were waived by the internal review board for this retrospective chart review study. A total of 141 patients 18 years of age or older who were referred to the Augusta University HHT clinic and who underwent brain MR imaging between January 19, 2018, and December 3, 2020, were identified. All MR imaging examinations were performed using a 3T field strength and included pre- and postcontrast 3D T1-weighted FSPGR images. MR imaging examinations were reviewed retrospectively by 2 board-certified radiologists who hold Certificates of Added Qualification in Neuroradiology (B.C.G. and S.E.F.) with 7 and 10 years of experience, respectively.

The presence of MCDs and AVMs was confirmed by consensus. MCDs were defined in accordance with Severino et al.⁸ AVMs were defined as a network of dilated vessels (ie, nidus) with dilated feeding arteries and dilated draining veins. The Curacao Criteria were used to diagnose HHT and included the following: 1) spontaneous and recurrent epistaxis, 2) mucocutaneous telangiectasias, 3) visceral AVMs, and 4) HHT diagnosis in a first-degree relative. The diagnosis of HHT was considered “definite” if 3 or 4 of these criteria were met, “possible” if 2 criteria were met, and “unlikely” if <2 criteria were met.⁹

Demographic and clinical information was collected from the medical record for each case, including age, sex, HHT status by the Curacao Criteria, mutation type, presence of MCDs, presence of brain AVMs, presence of pulmonary AVMs (including the presence of macroscopic pulmonary AVMs or a delayed right-to-left shunt on contrast echocardiography), and a history of seizures or learning disabilities. Descriptive

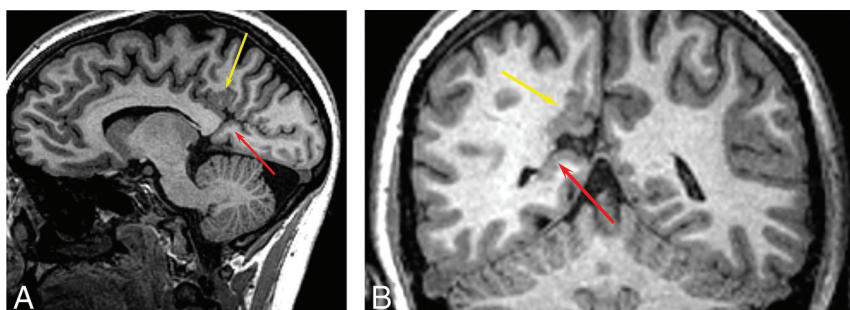

FIG 1. A 26-year-old woman with HHT. Sagittal 3D fast-spoiled gradient recalled imaging demonstrates polymicrogyria involving the right posterior cingulate gyrus (A, yellow arrow). There is an abnormal GM-lined cleft between the calcarine sulcus and the occipital horn of the right lateral ventricle consistent with schizencephaly (A, red arrow). Coronal T1 image shows polymicrogyria (B, yellow arrow) and schizencephaly (B, red arrow).

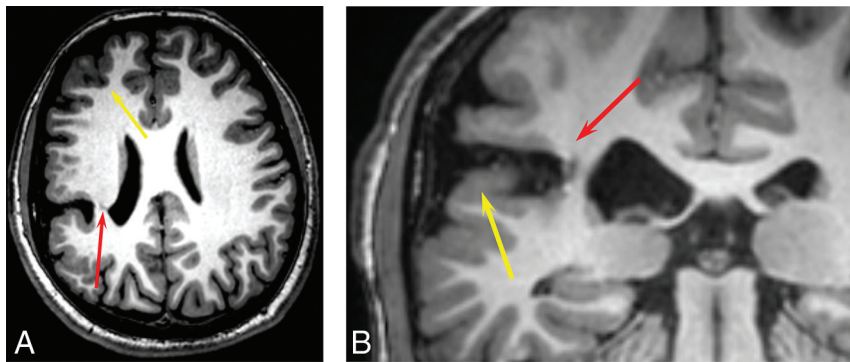

FIG 2. A 20-year-old man with HHT. 3D volume T1 images demonstrate a closed-lip schizencephaly projecting through the right inferior parietal lobe that extends to the lateral margin of the right lateral ventricle at the junction of the posterior body and atrium (A, red arrow). There is polymicrogyria involving the adjacent frontal and parietal cortex (A, yellow arrow). Coronal T1 image shows polymicrogyria (B, yellow arrow) and schizencephaly (B, red arrow).

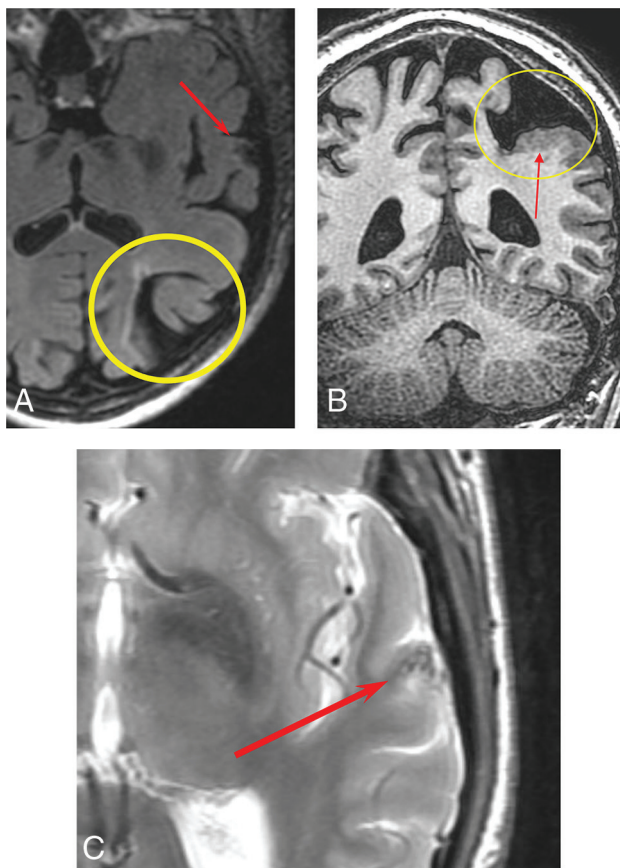

FIG 3. An 80-year-old man with HHT. Axial T2 FLAIR image shows porencephaly with surrounding gliosis (A, yellow circle) and an AVM in the left superior temporal gyrus (A, red arrow). Coronal volume T1 image shows porencephaly (B, yellow circle) partially lined by polymicrogyria (B, red arrow). Axial T2 FSE image shows flow voids associated with a small AVM (C, red arrow).

and inferential statistics were calculated with StatPlus software (<https://statplus.io/>). The Fisher exact test was performed with a threshold of $P < .05$ established for statistical significance.

RESULTS

Patient demographic data are summarized in the Table. Five of 141 (3.5%) patients with HHT had MCDs. Of the 5 patients with HHT with MCDs, all 5 had polymicrogyria. All 4 patients with HHTs with polymicrogyria in whom testing was performed had endoglin mutations. Two of the 5 patients with polymicrogyria also had CSF-containing clefts lined with polymicrogyria (ie, schizencephaly), both of which were of the closed-lip variety (Figs 1 and 2). One of the patients had a porencephalic cavity partially lined with heterotopic GM (Fig 3). The other 2 cases of polymicrogyria included an 18-year-old man (Fig 4) and a 28-year-old man (Fig 5).

The incidence of spatially coincident polymicrogyria and brain AVMs in this sample was 40% (2/5 cases; Figs 3 and 4). Neither of the patients with schizencephaly had a spatially coincident brain AVM. Of the patients with HHT and MCDs, 4/5 (80%) had pulmonary AVMs and 2/5 (40%) had brain AVMs. Summary data for patients with HHT and polymicrogyria are seen in the Online Supplemental Data.

Patients with MCDs were not more likely to have coincident brain AVMs than patients without MCDs. Two of 5 (40%) patients with MCDs had brain AVMs, compared with 17/136 (13%) patients without MCDs ($P = .11$). Patients with MCDs were not more likely to have coincident pulmonary AVMs than patients without MCDs. Four of 5 (80%) patients with MCDs had pulmonary AVMs versus 103/136 (76%) patients without MCDs ($P = 1.0$).

Three of the patients with MCDs reported a history of migraine headaches. Two of the patients with MCDs were asymptomatic. One of the patients with polymicrogyria reported right-handed contracture and weakness. Both patients with schizencephaly reported a history of migraine headaches. None of the patients with MCDs had a history of seizures or learning disabilities.

DISCUSSION

Five of 141 (3.5%) patients in our sample of patients with HHT had MCDs, in the general range of prevalence observed by other authors examining adult patients with HHT.^{6,7} Polymicrogyria was present in all 5 of these patients. A novel finding in our sample was the presence of 2 patients with schizencephaly. To our knowledge, we are the first group to report the presence of schizencephaly in patients with HHT. The clefts were unilateral, lined with polymicrogyria, and closed-lip in morphology. Both patients with schizencephaly had a history of migraine headaches. Neither of these patients had a history of seizures or cognitive disabilities. Schizencephaly is now added to the growing list of MCDs reported in HHT, including polymicrogyria,^{5-7,10-12} nodular GM heterotopia,⁵ and focal cortical dysplasia.⁶

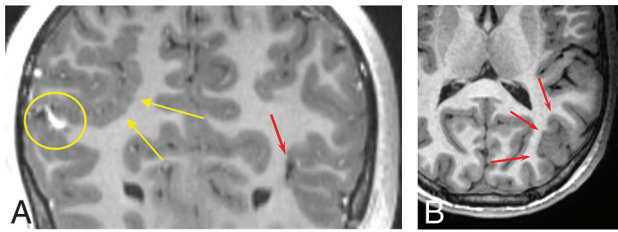

FIG 4. An 18-year-old man with HHT. Coronal 3D T1 postcontrast imaging shows right parietal polymicrogyria (A, yellow arrows), an AVM (A, yellow circle), and a small AVM (A, red arrow). Axial T1 image shows left parietal occipital polymicrogyria (B, red arrows).

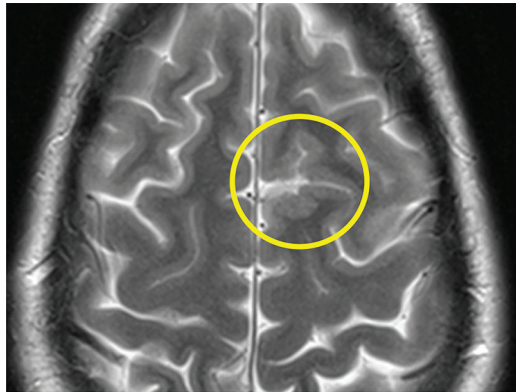

FIG 5. A 28-year-old man with HHT. Axial T2 FSE image shows polymicrogyria in the left superior frontal gyrus (yellow circle).

Polymicrogyria is thought to arise from a brain insult occurring in the late migration to early cortical organizational stages of corticogenesis.^{2,4} All patients with HHT with polymicrogyria reported to date, including our sample, have shown focal polymicrogyria, the pattern most commonly associated with hypoxic events and infections. Generalized polymicrogyria is most commonly associated with congenital cytomegalovirus infection and peroxisomal disorders.¹³ Overall, polymicrogyria is most commonly perisylvian in location and bilateral.⁴ All reported cases of polymicrogyria in HHT to date, including our cases, are unilateral and not strictly perisylvian in location.

Schizencephaly is widely believed to be the result of a destructive lesion, particularly prenatal ischemic injuries.^{4,14-17} Porencephaly and schizencephaly are both considered to result from destructive lesions that occur within different developmental timeframes. If the destructive lesion occurs within 4–6 months' gestation, neuroglial migration is possible and polymicrogyria or GM heterotopia along the margins of the cavity will result. After 6 months' gestation, the involved brain parenchyma is resorbed. Because neuroglial migration is no longer possible, the cavity is not lined with polymicrogyria or GM heterotopia.^{3,16} The presence of patients with MCDs partially outlining porencephalic cavities in the current sample and in a previous report⁵ may indicate that the ischemic events in these patients occurred at the transition between the late migrational and early cortical organizational stages of corticogenesis.

We were not able to replicate an earlier finding of the high rate of spatially coincident MCDs and brain AVMs.⁷ Spatial

coincidence of brain AVMs and MCDs has been described by multiple groups.^{5,10-12} Only 2 of our patients had an AVM spatially related to an MCD. Palagallo et al⁵ reported spatial coincidence of MCDs and AVMs in only 3 of 12 patients. There are many possible explanations for these discrepant findings. First, it is possible that MCDs or AVMs were present but below current MR imaging resolution. Second, although suggestive imaging findings were not present, it is possible that spatially coincident AVMs were present and had spontaneously resolved. Third, spatially coincident AVMs may have not yet developed at the time of imaging. Finally, it is possible that spatial coincidence is an inconsistent finding.

Patients with HHT with MCDs in our sample were not more likely have pulmonary AVMs than patients with HHT without MCDs. As in previous studies, all patients with HHT with MCDs in our sample who were tested had HHT1 and did not have clinically evident seizures or developmental or cognitive disabilities.

Our study has a number of limitations, first and foremost being the retrospective nature of this study. Another limitation is the small sample of patients obtained with this rare disease. Although up-to-date MR imaging protocols for HHT were used throughout the study period, it is possible that additional MCDs and AVMs may not have been detected due to limitations in current MR imaging protocols.

CONCLUSIONS

Our study replicates many of the findings of previous studies showing an association between HHT and MCDs. To our knowledge, we are the first group to report the presence of schizencephaly in patients with HHT. The presence of schizencephaly and porencephaly lends support to the hypothesis of regional in utero cerebral hypoxic events as the etiology of MCDs in HHT.

Disclosure forms provided by the authors are available with the full text and PDF of this article at www.ajnr.org.

REFERENCES

- McDonald J, Wooderchak-Donahue W, VanSant Webb C, et al. **Hereditary hemorrhagic telangiectasia: genetics and molecular diagnostics in a new era.** *Front Genet* 2015;6:1–8 [CrossRef Medline](#)
- Barkovich AJ, Guerrini R, Kuzniecky RI, et al. **A developmental and genetic classification for malformations of cortical development: update 2012.** *Brain* 2012;135:1348–69 [CrossRef Medline](#)
- Raybaud C, Widjaja E. **Development and dysgenesis of the cerebral cortex: malformations of cortical development.** *Neuroimaging Clin N Am* 2011;21:483–543, vii [CrossRef Medline](#)
- Squier W, Jansen A. **Polymicrogyria: pathology, fetal origins and mechanisms.** *Acta Neuropathol Commun* 2014;2:80 [CrossRef Medline](#)
- Palagallo GJ, McWilliams SR, Sekarski LA, et al. **The prevalence of malformations of cortical development in a pediatric hereditary hemorrhagic telangiectasia population.** *AJNR Am J Neuroradiol* 2017;38:383–86 [CrossRef Medline](#)
- Bergerot JF, Dupuis-Girod S, Berthezene Y, et al. **Malformations of cortical development and brain vessels in patients with hereditary haemorrhagic telangiectasia.** In: *Proceedings of the International Hereditary Hemorrhagic Telangiectasia Scientific Conference*, Cork, Ireland; June 12–15, 2013

7. Klostranec JM, Chen L, Mathur S, et al. **A theory for polymicrogyria and brain arteriovenous malformations in HHT.** *Neurology* 2019;92:34–42 [CrossRef Medline](#)
8. Severino M, Geraldo AF, Utz N, et al. **Definitions and classification of malformations of cortical development: practical guidelines.** *Brain* 2020;143:2874–94 [CrossRef Medline](#)
9. Faughnan ME, Mager JJ, Hetts SW, et al. **Second International Guidelines for the Diagnosis and Management of Hereditary Hemorrhagic Telangiectasia.** *Ann Intern Med* 2020;173:989–1001 [CrossRef Medline](#)
10. Abe T, Singer RJ, Marks MP, et al. **Arterial vascular abnormality accompanying cerebral cortical dysplasia.** *AJNR Am J Neuroradiol* 1997;18:144–46 [Medline](#)
11. Shankar JJ, Banerjee ST, Hogan M, et al. **A rare case of cerebral cortical dysplasia with arterial vascular dysplasia.** *Can J Neurol Sci* 2009;36:757–60 [CrossRef Medline](#)
12. Villa D, Cinnante C, Valcamonica G, et al. **Hereditary hemorrhagic telangiectasia associated with cortical development malformation due to a start loss mutation in ENG.** *BMC Neurol* 2020;20:316 [CrossRef Medline](#)
13. Leventer RJ, Jansen A, Pilz DT, et al. **Clinical and imaging heterogeneity of polymicrogyria: a study of 328 patients.** *Brain* 2010;133:1415–27 [CrossRef Medline](#)
14. Curry CJ, Lammer EJ, Nelson V, et al. **Schizencephaly: heterogeneous etiologies in a population of 4 million California births.** *Am J Med Genet A* 2005;137:181–89 [CrossRef Medline](#)
15. Barkovich AJ, Rowley H, Bollen A. **Correlation of prenatal events with the development of polymicrogyria.** *AJNR Am J Neuroradiol* 1995;16:822–27 [Medline](#)
16. Griffiths PD. **Schizencephaly revisited.** *Neuroradiology* 2018;60:945–60 [CrossRef Medline](#)
17. Yakovlev PI, Wadsworth RC. **Schizencephalies; a study of the congenital clefts in the cerebral mantle; clefts with hydrocephalus and lips separated.** *J Neuropathol Exp Neurol* 1946;5:169–206 [CrossRef Medline](#)