



## Get Clarity On Generics

Cost-Effective CT & MRI Contrast Agents



FRESENIUS  
KABI

WATCH VIDEO

# AJNR

## Volumetric Brain MRI Study in Fetuses with Congenital Heart Disease

H. Olshaker, R. Ber, D. Hoffman, E. Derazne, R. Achiron and E. Katorza

*AJNR Am J Neuroradiol* published online 19 April 2018  
<http://www.ajnr.org/content/early/2018/04/19/ajnr.A5628>

This information is current as of August 17, 2025.

# Volumetric Brain MRI Study in Fetuses with Congenital Heart Disease

H. Olshaker, R. Ber, D. Hoffman, E. Derazne, R. Achiron, and E. Katorza

## ABSTRACT

**BACKGROUND AND PURPOSE:** It is well-established that a high prevalence of infants with congenital heart defects surviving to childhood have neurodevelopmental abnormalities. The etiology is not clear. In this study, we aimed to find prenatal neuroanatomic changes in fetuses with congenital heart disease to better understand the pathophysiology behind these sequelae.

**MATERIALS AND METHODS:** A retrospective study of 46 fetal brain MR imaging scans was performed at a tertiary medical center during a 4-year period. Clinical data were collected from electronic medical charts. Volumes of the supratentorial brain, right hemisphere, left hemisphere, and cerebellum were measured using a semiautomated method and were compared with the normal growth percentiles.

**RESULTS:** We found that cerebellar volume and the cerebellar-supratentorial volume ratio were significantly lower among fetuses with congenital heart disease. Supratentorial and hemisphere volumes showed no difference between groups. This difference was not observed in fetuses with septation defects.

**CONCLUSIONS:** Fetuses with congenital heart disease have smaller cerebellar volumes than healthy fetuses. Additional research is needed to assess this finding as a radiologic marker for long-term outcome.

**ABBREVIATIONS:** CHD = congenital heart disease; CV = cerebellar volume; HLHS = hypoplastic left heart syndrome; LHV = left hemisphere volume; ICC = intraclass correlation coefficient; RHV = right hemisphere volume; STV = supratentorial brain volume; TGA = transposition of the great arteries

Congenital heart diseases (CHDs), which affect approximately 0.9% of all births, are abnormalities of the heart present at birth. Once a life-threatening condition, today most CHDs are corrected or palliated in infancy, enabling these children to reach adulthood. However, a considerable proportion of the surviving children show neurodevelopmental abnormalities.<sup>1</sup>

Studies were made to further understand these sequelae and found that neonates with CHD have a high prevalence of anatomic and functional neurologic abnormalities.<sup>2–19</sup> The etiology of the abnormalities is unknown, and it is presumed to be multifactorial, both from a shared genetic background and as a secondary outcome. One of the leading hypotheses is damaged oxygen supply to the brain,<sup>3,5,6,15,18,20</sup> either because of reduced cerebral

oxygen saturation or from the disturbed circulation, both derived from the heart defect.

To investigate this hypothesis, a few biometric studies have been performed. Miller et al<sup>7</sup> used preoperative MR imaging to evaluate and compare several parameters indicative of cerebral maturation and oxidative stress between fetuses with and without hypoplastic left heart syndrome (HLHS) and transposition of the great arteries (TGA). They found significant changes in both CHD groups compared with controls. Also supporting the hypoxemia hypothesis, Mahle et al<sup>4</sup> used MR imaging to show that neonates with a variety of CHDs had ischemic lesions in the form of periventricular leukomalacia and infarcts as well as elevated lactate levels before surgery. Kaltman et al<sup>6</sup> examined the cerebrovascular blood flow in fetuses with right- and left-sided obstructive congenital heart diseases using a Doppler echocardiogram. They showed differences in middle cerebral and umbilical artery resistance in fetuses with CHD compared with normal values. These changes may result from a primary unknown etiology or can represent a functioning autoregulatory mechanism of the brain vasculature reacting to hypoxia.

Our objective was to compare volumetric measurements of different structures in the fetal brain between healthy fetuses and those with CHD using a new 3D MR imaging method. We hy-

Received December 23, 2017; accepted after revision February 14, 2018.

From the Antenatal Diagnostic Unit (H.O., R.B., D.H., R.A., E.K.), Department of Obstetrics and Gynecology, Chaim Sheba Medical Center, Tel-Hashomer, Israel; and Sackler School of Medicine (H.O., R.B., D.H., E.D., R.A., E.K.), Tel Aviv University, Tel Aviv, Israel.

Please address correspondence to Olshaker Hagar, MD, Antenatal Diagnostic Unit, Department of Obstetrics and Gynecology, Chaim Sheba Medical Center, Tel-Hashomer, 52621 Ramat Gan, Israel; e-mail: hagar.olshaker@gmail.com

<http://dx.doi.org/10.3174/ajnr.A5628>



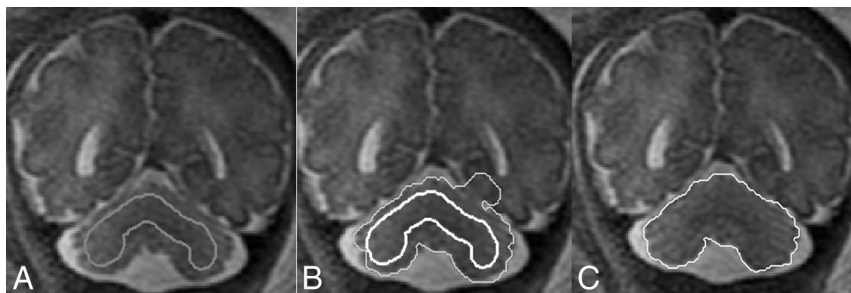

**FIG 1.** A, The initial contour drawn manually on the midcoronal slice. B, Converged contour automatically propagated by a level-set-based active contour algorithm. C, The contour after manual adjustment.

pothesized that brain volume would be smaller in the CHD group compared with healthy controls.

## MATERIALS AND METHODS

### Subjects

The subjects of this retrospective study were women who underwent MR imaging scans in the third trimester of pregnancy for fetal evaluation after a suspected CHD. Scans were obtained between 2011 and 2014 at the tertiary Chaim Sheba medical center. Performing MR imaging is now the routine practice in fetuses with suspected CHD, used for structural and biometric 2D examination of the brain. An estimated diagnosis of CHD was made during pregnancy and was made final after postnatal tests.

The measurements were compared with percentile tables derived from healthy fetuses in a previous study.<sup>21</sup> Measurements and calculation methods in the current and the aforementioned study are identical and are described below.

### MR Imaging

This study was based on the routine fetal MR imaging procedure performed in our institution. Fetal brain MR imaging was performed using a 1.5T system (Optima scanner; GE Healthcare, Milwaukee, Wisconsin). Single-shot fast spin-echo T2-weighted sequences in 3 orthogonal planes were obtained using a half-Fourier technique (NEX = 0.53) with the following parameters: section thickness = 3 or 4 mm, no gap, flexible coil (8-channel cardiac coil). FOV was determined by the size of the fetal head, with a range of 24 × 24 cm to 30 × 30 cm, acquisition time = 40–45 seconds, matrix = 320/224, TE = 90 ms, TR = 1298 ms, pixel bandwidth = 122 Hz/pixel. Specific absorption rate values were between 1.1 and 1.7 W/kg.<sup>22</sup>

### Measurements

All measurements were obtained in the coronal plane. For each fetus, we measured 6 structures: the supratentorial brain, right and left cerebral hemispheres, right and left lateral ventricles, and cerebellum. Of the volumes measured, 5 structures were assessed in the study: supratentorial brain volume (STV), right hemisphere volume (RHV), left hemisphere volume (LHV), cerebellar volume (CV), and the ratio between the cerebellar volume and the supratentorial volume (CV/STV). Measurements were used as follows:

**Supratentorial Brain.** For measurement of the supratentorial brain volume, we included the parenchyma of the frontal, pari-

etal, occipital, and temporal lobes (including the third ventricle) and excluded the lateral ventricles (measured separately and subtracted), brain stem, cerebellum, and fourth ventricle. Anterior, posterior, superior, and lateral boundaries were defined as the outer edge of the cerebral cortex. The inferior border matched the cortex and an imaginary line crossing the brain stem between the edges of the tentorium cerebelli.

**Hemispheres.** The left and right hemisphere volumes were measured separately using the same lateral boundaries with the longitudinal fissure as a medial boundary.

**Cerebellum.** Cerebellar hemispheres were drawn with the cerebellar peduncles and vermis. Brain stem and the fourth ventricle were excluded.

Delineation was made by a semiautomated algorithm implemented using Matlab computing environment (MathWorks, Natick, Massachusetts). In this method, the first step includes tracing the ROI manually in the brain parenchyma of the midcoronal slice through cursor-guided freehand traces. On the basis of the intensity of the pixels included in the initial contour, the contour is then automatically propagated by a level-set-based active contour algorithm until convergence into a new, more accurate contour. The next step is forward and backward propagation, starting at the midcoronal slice, achieving contours automatically for every slice. Each new contour is based on the previous one; with a prefixed downsized volume for every slice. When it is completed, the user can manually adjust the resulted contour to achieve maximal accuracy (Fig 1). The volume is computed as the total number of voxels enclosed by the contours multiplied by the size of the voxel.<sup>21</sup>

The reliability of the semiautomated method was assessed. Interobserver variability was tested comparing measurements of 15 fetuses made by 2 independent observers. Intraobserver variability was checked by 1 observer who measured a sample of 15 fetuses twice. The intraclass correlation coefficient (ICC) was calculated. Medium agreement is defined as  $0.4 < \text{ICC} < 0.6$ ; good agreement, as  $0.6 < \text{ICC} < 0.8$ ; and very good agreement, as  $\text{ICC} > 0.8$ .<sup>14</sup>

### Statistics

Our main purpose was to see whether our sample was different from the normal population. The sample size of 46 was estimated to give a power of 80%, with  $\alpha = .05$ , to assess an average difference of 0.6% between our study groups.

Fetal brain volumes (STV, RHV, LHV, CV, CV/STV) from the CHD group were assigned to percentiles according to the normal fetal brain volume distribution; then, using a *t* test, the mean was compared with a population with a mean of 50. For each structure that was measured, fetuses were also classified into 4 categories according to their percentiles: <15%, 15%–50%, 50%–85%, and >85%. They were then compared with expected values from normal distributions using the  $\chi^2$  test. Statistical

**Table 1: Demographic characteristics of the CHD group**

Characteristic	
Male (No.) (%)	19 (59%)
Gestational age at MRI (wk)	
Median	32.1
Interquartile range	32–34
Gestational age at birth (wk)	
Median	39
Interquartile range	38–40
Mother's age (yr)	
Median	31
Interquartile range	28–34
Birth weight percentile	
Median	46
Interquartile range	31.2–69.7
Birth weight percentile <10th (No.) (%)	3 (6.5%)
Apgar score at 5 min <7 (No.) (%)	5 (11%)

analysis was performed using SPSS Statistics for Windows, Version 23.0 (IBM, Armonk, New York).

To see whether there was a difference among different types of congenital heart defects, we subdivided the group of CHDs into 3 subgroups according to a division by Bruneau in 2008.<sup>23</sup> Thirty-six of 46 fetuses fell into 1 of 3 subcategories: cyanotic heart disease ( $n = 19$ ), left-sided obstruction defects ( $n = 9$ ), and septation defects ( $n = 8$ ). The groups' means were compared to each other and to the normal population using a  $t$  test.

We also addressed the effect of brain pathology on the volume measurements. As described in the "Results" section, some fetuses were diagnosed with various brain pathologies according to the official MR imaging report. To understand whether there is a difference in the measured volumes between fetuses with and without brain pathology, we subdivided the CHD group into 2 subgroups according to the official MR imaging report: group A for fetuses with a diagnosed brain pathology ( $n = 11$ ) and group B for fetuses without one ( $n = 35$ ). For each structure measured, we then performed a comparison between the percentile distributions of the 2 groups using a  $t$  test for equal variances. A result of no difference between the groups would mean that brain pathology has no impact on the volume measurements.

## RESULTS

### Clinical Characteristics of the Study Population

Fifty-six fetuses with CHD were identified; 10 cases were excluded due to lack of sufficient information. Demographic details on the CHD group are shown in Table 1. Of the whole CHD group, 2 pregnancies were terminated due to parental decisions. Nuchal translucency was obtained in 39 of 46 pregnancies (85%) and had abnormal findings in 3 (8%). Thirty-three of 46 (72%) had undergone amniocentesis; one had abnormal findings (3%). One of 46 fetuses (2%) was diagnosed with intrauterine growth restriction on fetal ultrasound. Diagnosis of heart defects was determined according to postnatal imaging for 44 of 46 fetuses and according to the prenatal echocardiography for the 2 pregnancies that were terminated. Diagnoses are shown in Table 2. More than half of the fetuses had >1 defect.

**Table 2: CHD types<sup>a</sup>**

CHD (No.) (%)	
HLHS	4 (8.6%)
AS	1 (2.1%)
COA	3 (6.5%)
Interrupted aortic arch	2 (4.3%)
MS	2 (4.3%)
TOF	3 (6.5%)
Absent pulmonary valve	2 (4.3%)
PS	2 (4.3%)
Tricuspid atresia	1 (2.1%)
Epstein anomaly	1 (2.1%)
TR	8 (17.3%)
TGA	11 (23%)
VSD	16 (34.7%)
ASD	6 (13%)
PI	2 (4.3%)
Fetuses with >1 CHD	24 (52.1%)

**Note:**—AS indicates aortic stenosis; COA, coarctation of the aorta; MS, mitral stenosis; TOF, tetralogy of Fallot; PS, pulmonic stenosis; TR, tricuspid regurgitation; VSD, ventricular septal defect; ASD, atrial septal defect; PI, pulmonary insufficiency.

<sup>a</sup> Defects not specified in this table include but are not limited to partial defects, azygous and vena cava abnormalities, and situs abnormalities. Some fetuses had only one of these defects, and some had combined defects.

**Table 3: Interobserver reliability of measurements expressed as ICCs**

Volume	Interobserver		Intraobserver	
	ICC	95% CI	ICC	95% CI
STV	0.98	0.94–0.99	0.98	0.94–0.99
RHV	0.96	0.96–0.99	0.99	0.98–0.99
LHV	0.61	–0.15–0.87	0.92	0.8–0.97
CV	0.89	0.69–0.97	0.75	0.37–0.9

**Table 4: Fetal brain pathology according to the official MRI report**

Report (No.) (%)	
Pathology	11 (23.9%)
Cortical pathology	4 (9.3%)
Ventricle pathology	5 (10.8%)
Corpus callosum pathology	2 (4.3%)
Extra-axial findings	3 (6.5%)
Unclear findings	1 (2.3%)

### Variability Assessment Results

Estimations are shown in Table 3. Volumetric estimations show between good and very good interobserver and intraobserver reliability.

### Official MR Imaging Report

In 10 of 46 fetuses (22%), brain fetal MR imaging demonstrated variable findings. The brain pathologies are shown in Table 4.

### Volumetric MR Imaging Measurements and Analysis

Analysis of the comparison among different brain structures using a  $t$  test is shown in Table 5. For each brain structure measured, subjects were divided according to their percentiles in relation to the normal distribution. One fetus had STV below the third percentile, 2 had RHV below the third percentile, 2 had LHV below the third percentile, 19 (41%) had CV below the third percentile, and in 21 (46%) fetuses, the CV/STV ratio was below the third percentile. Distributions are shown in Fig 2, and  $\chi^2$   $P$  values are given for each structure. Results show that the cerebellar volume is significantly lower in the CHD group compared with healthy

fetuses ( $P < .005$ , Table 5), as well as the ratio between the cerebellum and the supratentorial brain ( $P < .005$ ). We did not find any differences in other structures measured.

When analyzing the different types of defects, we found a significantly smaller cerebellar volume in the cyanotic heart disease group compared with healthy fetuses and the same for the group of left-sided heart obstruction defects. However, we did not find any difference between the septation defects group and healthy fetuses. This group had defects such as atrial septal defect and ventricular septal defect.

Analysis of the effect of brain pathology on volume measurements was also made. For each structure, we compared the percentile distribution between groups A and B and found no differ-

ence between the groups. We infer that the existence of a brain pathology diagnosis has no impact on those measurements.

## DISCUSSION

In our study, we attempted to investigate brain volume disturbances in fetuses with CHD. While our results do not show lower volumes of the RHV, LHV, and STV among fetuses with CHD, we did find a significant decrease in CV and in CV/STV compared with healthy fetuses. When analyzing the CHD type, we found that this difference did not exist in septal defects.

Our study adds evidence to increasing reports on brain growth and volume disturbances in fetuses with CHD. Limperopoulos et al<sup>11</sup> used 3D MR imaging and MR spectroscopy to compare brain volumes and metabolism between healthy fetuses and those with CHD. They found progressively smaller total brain volumes in the CHD group compared with controls. Masoller et al<sup>17</sup> also studied brain volumes in fetuses with CHD and found a reduction in brain volume compared with fetuses without CHD. Our results are not comparable with theirs because we measured different structures; we divided the total brain volume into supratentorial and infratentorial structures. This division enabled us to reveal

**Table 5: Comparison between the CHD and reference groups using a t test analysis**

	Mean	SD	Significance <sup>a</sup>
STV	48.36	32.87	.73
RHV	52.78	30.54	.53
LHV	54.91	31.13	.29
CV	22.64	29.8	<.05
CV/STV	19.55	27.66	<.05

<sup>a</sup>Two-tailed test value.



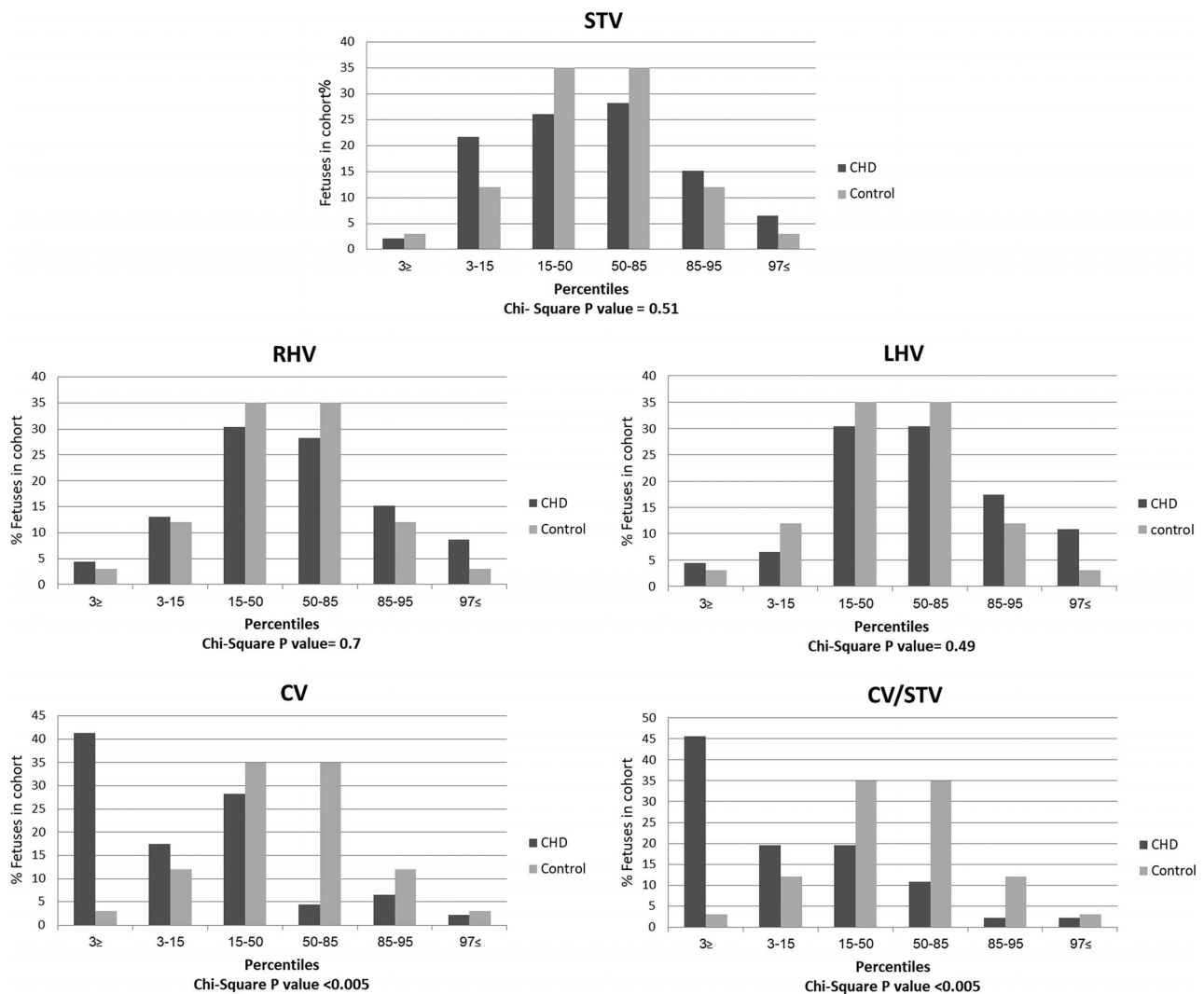

**FIG 2.** Brain volumes of the CHD group distributed by percentiles derived from the reference group: STV, RHV/LHV, and CV.



that in fact, the cerebellum was the major contributor to the significant decrease in volume.

This finding is congruent with the findings of a recent study by Wong et al,<sup>19</sup> who used MR imaging to measure the cerebellum of fetuses with CHD in 3 planes. They found a significant decrease in the sagittal vermis height in the CHD group versus controls. Vermian hypoplasia was also reported by Brossard-Racine et al<sup>24</sup> as one of the possible findings in MR imaging of fetuses with CHD. Zeng et al<sup>16</sup> used ultrasound to evaluate volumes of different structures in the brains of fetuses with CHD. They found a reduction in all brain volumes in fetuses with CHD, yet in their study, the reduction was larger in the frontal lobes than in the cerebellum. Ortinau et al<sup>13</sup> also evaluated different brain structure volumes using 2D measurements in 3 cross-sections. They found that fetuses with CHD had smaller frontal, parietal, cerebellar, and brain stem measurements than healthy controls. In accord with Zeng et al, they also found that the frontal lobes showed the greatest alteration in growth.

Fetal cerebellar volumes were studied in different diseases. A volumetric MR imaging study on fetuses with intrauterine growth restriction demonstrated a reduction in cerebellar volume compared with other brain structures.<sup>22</sup> A cerebellar growth restriction was also demonstrated in preterm fetuses.<sup>25</sup> Most interesting, both of these conditions are associated with hypoxemia.<sup>26,27</sup> Studies in sheep showed that a prolonged period of placental insufficiency, resulting in fetal hypoxemia, can affect the growth of the cerebellum, with a reduction in cell number and size.<sup>28,29</sup> The cerebellum is considered particularly vulnerable to the negative effects of an insult due to its rapid growth during gestation.<sup>30</sup> Cerebellar injury is associated with a broad spectrum of functional neurodevelopmental sequelae, including cognitive, language, behavioral, and social deficits as well as the well-known motor effect attributed to cerebellar injuries.<sup>31</sup> Children with CHD exhibit a range of disabilities in these areas<sup>1</sup>; hence, cerebellar injury is a relatively less recognized but possibly important cause of neurodevelopmental delay in children with CHD.

Another aspect of the contribution of our study is that so far, results on brain volume reduction mainly focused on HLHS and TGA.<sup>2,6,8-10,20</sup> In our study, we demonstrated these effects in various types of CHD because our cohort comprised only 4 cases of HLHS (~9%) and 9 cases of TGA (~20%). Masoller et al<sup>18</sup> addressed this question and compared the fetal neurodevelopment between 2 groups of fetuses with CHD divided according to the expected blood supply to the brain, with group A containing only HLHS, TGA, critical aortic stenosis, and hypoplastic aortic arch. They found that both groups had significant abnormal neurodevelopment (including brain volumes) compared with healthy control fetuses, but a linear tendency across the 3 subgroups was observed, with CHD group A fetuses showing more pronounced differences.<sup>18</sup> When we tried to find differences among the types of CHD, we found that only defects considered mild such as atrial septal defect and ventricular septal defect do not affect the volume, while all the others do.

The presence of preoperative brain abnormalities in fetuses with CHD is well-established, showing disturbances in metabolism, blood flow, growth, and maturation. There is growing evidence that hypoxia is a major mechanism. This theory is based on

the hypothesis that circulatory disturbances, especially occurring in HLHS and TGA, disrupt the oxygen supply to the brain and thus impact its growth and maturation. In healthy neonates, blood is oxygenated in the lungs and flows to the body through the left ventricle and aorta. In certain defects, this circulation is disturbed. For example, in HLHS, blood does not flow to the body through the left ventricle because it is hypoplastic, and in TGA, the left ventricle is connected to the lungs. In both defects, the neonate is dependent on the fetal shunts (foramen ovale, ductus arteriosus, or a ventricular septal defect) and pumps blood to the body using the right ventricle. Under those conditions, tissue oxygen supply is compromised, first due to inefficient circulatory architecture, and secondly due to systemic delivery of deoxygenated blood.

We acknowledge some limitations of this study. First, normal curves were derived from healthy fetuses undergoing MRI for suspected fetal abnormalities, allowing for a possible selection bias in the reference group. Lack of women with healthy pregnancies for reference is a common limitation in this research field.<sup>32,33</sup> Another limitation is a lack of postnatal follow-up to assess whether findings are associated with neurodevelopmental outcomes.

## CONCLUSIONS

We found that fetuses with CHD have smaller CV and CV/STV than healthy fetuses. Although further research is needed to assess the extent of damage among the different CHD types and to investigate the association with neurodevelopmental sequelae, this finding can provide deeper insight into the pathophysiology of the neurodevelopmental sequelae of children with CHD and influence important decision-making.

## REFERENCES

1. Marino BS, Lipkin PH, Newburger JW, et al; American Heart Association Congenital Heart Defects Committee, Council on Cardiovascular Disease in the Young, Council on Cardiovascular Nursing, and Stroke Council. **Neurodevelopmental outcomes in children with congenital heart disease: evaluation and management—a scientific statement from the American Heart Association.** *Circulation* 2012; 126:1143–72 [CrossRef Medline](#)
2. Glauser TA, Rorke LB, Weinberg PM, et al. **Congenital brain anomalies associated with the hypoplastic left heart syndrome.** *Pediatrics* 1990;85:984–90 [Medline](#)
3. Kurth CD, Steven JL, Montenegro LM, et al. **Cerebral oxygen saturation before congenital heart surgery.** *Ann Thorac Surg* 2001;72: 187–92 [CrossRef Medline](#)
4. Mahle WT, Tavani F, Zimmerman RA, et al. **An MRI study of neurological injury before and after congenital heart surgery.** *Circulation* 2002;106:1109–14 [Medline](#)
5. Donofrio MT, Bremer YA, Schieken RM, et al. **Autoregulation of cerebral blood flow in fetuses with congenital heart disease: the brain sparing effect.** *Pediatr Cardiol* 2003;24:436–43 [CrossRef Medline](#)
6. Kaltman JR, Di H, Tian Z, et al. **Impact of congenital heart disease on cerebrovascular blood flow dynamics in the fetus.** *Ultrasound Obstet Gynecol* 2005;25:32–36 [CrossRef Medline](#)
7. Miller SP, McQuillen PS, Hamrick S, et al. **Abnormal brain development in newborns with congenital heart disease.** *N Engl J Med* 2007; 357:1928–38 [CrossRef Medline](#)
8. Shillingford AJ, Ittenbach RF, Marino BS, et al. **Aortic morphometry and microcephaly in hypoplastic left heart syndrome.** *Cardiol Young* 2007;17:189–95 [CrossRef Medline](#)

9. Hinton RB, Andelfinger G, Sekar P, et al. **Prenatal head growth and white matter injury in hypoplastic left heart syndrome.** *Pediatr Res* 2008;64:364–69 [CrossRef Medline](#)
10. Licht DJ, Shera DM, Clancy RR, et al. **Brain maturation is delayed in infants with complex congenital heart defects.** *J Thorac Cardiovasc Surg* 2009;137:529–36; discussion 536–37 [CrossRef Medline](#)
11. Limperopoulos C, Tworetzky W, McElhinney DB, et al. **Brain volume and metabolism in fetuses with congenital heart disease: evaluation with quantitative magnetic resonance imaging and spectroscopy.** *Circulation* 2010;121:26–33 [CrossRef Medline](#)
12. McQuillen PS, Goff DA, Licht DJ. **Effects of congenital heart disease on brain development.** *Prog Pediatr Cardiol* 2010;29:79–85 [CrossRef Medline](#)
13. Ortinau C, Beca J, Lambeth J, et al. **Regional alterations in cerebral growth exist preoperatively in infants with congenital heart disease.** *J Thorac Cardiovasc Surg* 2012;143:1264–70 [CrossRef Medline](#)
14. Dimitropoulos A, McQuillen PS, Sethi V, et al. **Brain injury and development in newborns with critical congenital heart disease.** *Neurology* 2013;81:241–48 [CrossRef Medline](#)
15. Masoller N, Martinez JM, Gómez O, et al. **Evidence of second-trimester changes in head biometry and brain perfusion in fetuses with congenital heart disease.** *Ultrasound Obstet Gynecol* 2014;44:182–87 [CrossRef Medline](#)
16. Zeng S, Zhou QC, Zhou JW, et al. **Volume of intracranial structures on three-dimensional ultrasound in fetuses with congenital heart disease.** *Ultrasound Obstet Gynecol* 2015;46:174–81 [CrossRef Medline](#)
17. Masoller N, Sanz-Cortés M, Crispi F, et al. **Mid-gestation brain Doppler and head biometry in fetuses with congenital heart disease predict abnormal brain development at birth.** *Ultrasound Obstet Gynecol* 2016;47:65–73 [CrossRef Medline](#)
18. Masoller N, Sanz-Cortés M, Crispi F, et al. **Severity of fetal brain abnormalities in congenital heart disease in relation to the main expected pattern of in utero brain blood supply.** *Fetal Diagn Ther* 2016;39:269–78 [CrossRef Medline](#)
19. Wong A, Chavez T, O'Neil S, et al. **Synchronous aberrant cerebellar and opercular development in fetuses and neonates with congenital heart disease: correlation with early communicative neurodevelopmental outcomes, initial experience.** *AJP Rep* 2017;7:e17–27 [CrossRef Medline](#)
20. Sakazaki S, Masutani S, Sugimoto M, et al. **Oxygen supply to the fetal cerebral circulation in hypoplastic left heart syndrome: a simulation study based on the theoretical models of fetal circulation.** *Pediatr Cardiol* 2015;36:677–84 [CrossRef Medline](#)
21. Ber R, Hoffman D, Hoffman C, et al. **Volume of structures in the fetal brain measured with a new semiautomated method.** *AJNR Am J Neuroradiol* 2017;38:2193–98 [CrossRef Medline](#)
22. Polat A, Barlow S, Ber R, et al. **Volumetric MRI study of the intrauterine growth restriction fetal brain.** *Eur Radiol* 2017;27:2110–18 [CrossRef Medline](#)
23. Bruneau BG. **The developmental genetics of congenital heart disease.** *Nature* 2008;451:943–48 [CrossRef Medline](#)
24. Brossard-Racine M, du Plessis AJ, Vezina G, et al. **Prevalence and spectrum of in utero structural brain abnormalities in fetuses with complex congenital heart disease.** *AJNR Am J Neuroradiol* 2014;35:1593–99 [CrossRef Medline](#)
25. Limperopoulos C, Soul JS, Gauvreau K, et al. **Late gestation cerebellar growth is rapid and impeded by premature birth.** *Pediatrics* 2005;115:688–95 [CrossRef Medline](#)
26. du Plessis AJ, Volpe JJ. **Perinatal brain injury in the preterm and term newborn.** *Curr Opin Neurol* 2002;15:151–57 [CrossRef Medline](#)
27. Ferrazzi E, Bulfamante G, Mezzopane R, et al. **Uterine Doppler velocimetry and placental hypoxic-ischemic lesion in pregnancies with fetal intrauterine growth restriction.** *Placenta* 1999;20:389–94 [CrossRef Medline](#)
28. Biran V, Verney C, Ferriero DM. **Perinatal cerebellar injury in human and animal models.** *Neurol Res Int* 2012;2012:858929 [CrossRef Medline](#)
29. Mallard EC, Rees S, Stringer M, et al. **Effects of chronic placental insufficiency on brain development in fetal sheep.** *Pediatr Res* 1998;43:262–70 [Medline](#)
30. Volpe JJ. **Cerebellum of the premature infant: rapidly developing, vulnerable, clinically important.** *J Child Neurol* 2009;24:1085–104 [CrossRef Medline](#)
31. Limperopoulos C, Robertson RL, Sullivan NR, et al. **Cerebellar injury in term infants: clinical characteristics, magnetic resonance imaging findings, and outcome.** *Pediatr Neurol* 2009;41:1–8 [CrossRef Medline](#)
32. Hatab MR, Kamourieh SW, Twickler DM. **MR volume of the fetal cerebellum in relation to growth.** *J Magn Reson Imaging* 2008;27:840–45 [CrossRef Medline](#)
33. Clouchoux C, Kudelski D, Gholipour A, et al. **Quantitative in vivo MRI measurement of cortical development in the fetus.** *Brain Struct Funct* 2012;217:127–39 [CrossRef Medline](#)